Scholars Journal of Medical Case Reports

Sch J Med Case Rep 2015; 3(8):698-700 ©Scholars Academic and Scientific Publishers (SAS Publishers) (An International Publisher for Academic and Scientific Resources) ISSN 2347-6559 (Online) ISSN 2347-9507 (Print)

DOI: 10.36347/sjmcr.2015.v03i08.015

Oxidized Nail Aspiration into The Left Bronchus At Building Worker And Retrieval of The Nail Via Fluoroscopy

Bayram Metin*¹, Sadiye Yolcu², Çigdem Unal Kantekin³, Muhammed Melik Çandar¹
Bozok University Medical Faculty Department of Chest Surgery, Yozgat, Turkey
²Bozok University Medical Faculty Department of Emergency Medicine, Yozgat, Turkey
³Bozok University Medical Faculty Department of Anaesthesiology, Yozgat, Turkey

*Corresponding author

Bayram metin

Email: drbaymet@hotmail.com

Abstract: Foreign body aspiration is a common emergency especially in childhood and constitutes major cause of mortality. It may be asymptomatic or occurs with serious complications and death. We present a 53 year old male building worker who aspirated an oxidized nail accidentally into his left bronchus while working and successfully retrieval of the nail via fluoroscopia. Emergency clinicians should always consider and handle acute foreign body aspirations an emergency and immidiately consultate the patient with surgery clinic for immidiate removal of the foreign body . Fluoroscopy may be beneficial for foreign body aspirations into the bronchus.

Keywords: Foreign body aspiration, emergency, building worker, nail, fluoroscopy, left bronchus.

INTRODUCTION

Foreign body aspirations in the tracheobronchial tree is common in children and rare in adults [1-3]. Especially in pediatric cases, a careful history, accurate diagnosis and initial care, safe retrieval of the foreign body have to be made immidiately [4]. Clinical findings and symtoms may vary according to aspiration material such as fluid or particulate matter into the airways [5]. The most common organic bodies include peanuts, seeds and nuts, blades of grass or bone fragments [6-8]. Nail aspiration is rarely reported in adults [9].

Here we report a build worker male patient who had aspirated a oxidized nail to his left brochus while working and retrieval of the nail via scopia.

CASE REPORT

A 53 year old build worker male patients had aspirated exidized nail 2 hours ago while working and he admitted to government hospital and he was sent to our emergency service. He was holding a nail between his lips and he said it was happened while trying to talk. He has coronary by-pass history and had been smoking 30 pacs/year. His vital signs were; TA:120/80mmHg, HR:86/min, BR:14/min, sPO2:92. His physical examination was normal including thorax oscultation. The radioopaque nail image was seen on his computed tomography (Figure 1A-B). He received tetanous immunisation and profilactic antibiotic at the government hospital's emergency unit. We consultated the patient with chest surgery and the patient underwent to surgical room for retrieval of the nail. After

anaesthesia with propofenon (2mg/kg), 8.5 rigid bronchoscope was used to see the nail. The oxidized metal was seen at the basal subsegment of the left brochus, then the optic part of the device was removed. We reached the metal nail via scopy imaging and retieved it with forceps (Figure 1C-1D). No complications occured after bronchoscopy and the patient was discharged after one hospitalisation day.

DISCUSSION

Foreign body aspirations are almostly seen in right bronchus system (60%), followed by right bronchus (23%), trachea/carina (13%), larynx (%3) and bilateral (%2) [10]. The nail in our patient was in left brochus system.

Some complications may occur during retrieval of airway foreign bodies via bronchoscopy from the tracheobronchial tree [11-13]. Common complications are failure in removing the foreign body, laryngeal edema, pneumothorax, pneumomediastinum, subcutaneous emphysema, tracheotomy or assisted ventilation necessity for laryngeal obstruction or respiratory distress, hypoxic brain events, bradycardia, cardiopulmonary arrest and even death. [11-13]. We removed the forign body from the patient under general anaesthesia, removed the nail via forceps and scopy and no complications occured after the procedure.

Nohara *et al.* reported successful extraction from an airway of foreign bodies metal nails in three cases. Their all patients were carpenters, and similar to

Available Online: https://saspublishers.com/journal/sjmcr/home

our patient they often held nails between their lips. Nail was extracted via forceps in one of their patient, but this technique didn't work within the other one so they extracted it via video-assisted thoracic surgery. The third patient admitted 2 months late with cough and the X-ray revealed a nail in the right hilus and bronchoscopy showed the nail was buried in reactive granulation tissue in the right middle lobe bronchus. After medical treatment for seven days, the granulation tissue and mucosal edema had diminished, they extracted the nail successfully [9].

Similarly, San et al reported a total laryngectomy patient who had been aspirated a nail during stromal care. They removed three nails from the patient [14].

In literature, ratio and report of aspiration of radiopaque foreign bodies such as (screws, nails, needles or pieces of bones) in adults [15].

A careful history, clinical evaluation and radiologic imaging enables determining aspirated foreign body in the majority of cases. Foreign body aspirations may also be seen in healthy adults. Also, even though aspiration almostly seen in right brochus, it shouldn't be forgotten that it could also be seen in left bronchus. The main aim is determining the place of the foreign body and remove it immidiately. And emergency clinicians should elude tetanous immunisation and prophylactic antibiotic drugs for patients who aspirated metal foreign bodies especiall nails because of oxidization risk.

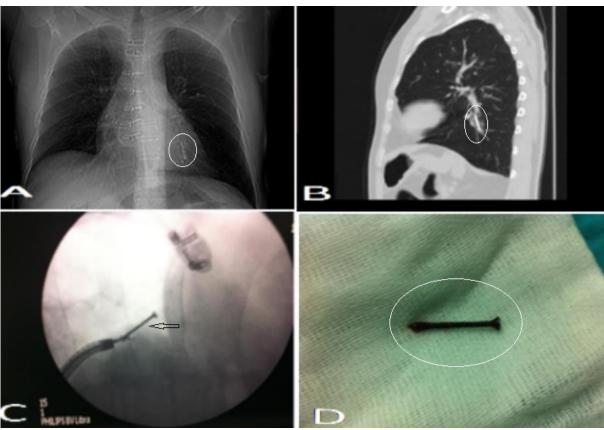

Fig-1: Images of the aspirated nail.

- A: PA Lung Radiography showing the nail in left lung
- B: Computed tomography lateral section showing the nail in the left lung
- C: Scopy image while removing the nail.
- D: Nail image after retrieval.

REFERENCES

- 1. Metrangolo S, Monetti C, Meneghini L; Eight years' experience with foreign-body aspiration in children: What is really important for a timely diagnosis? J Pediatr Surg, 1999; 34(8): 1229–31.
- 2. Limper AH; Prakash UBS. Tracheobronchial foreign bodies in adults. Ann Intern Med, 1990;112(8): 604–9.
- 3. Yilmaz A, Akkaya E, Damadoglu E; Occult bronchial foreign body aspiration in adults: analysis of four cases. Respirology 2004; 9(4): 561-3.
- 4. Jaswal A, Jana U, Maiti PK; Tracheo-Bronchial Foreign Bodies: A Retrospective Study and Review of Literature Indian J Otolaryngol Head Neck Surg, 2014; 66(Suppl 1): 156–60.

- 5. Marom EM, McAdams HP, Erasmus JJ; The many faces of pulmonary aspiration. AJR Am J Roentgenol, 1999; 172(1): 121–8.
- 6. Qureshi S, Mink R; Aspiration of fruit gel snacks. Pediatrics, 2003; 111(3): 687–9.
- 7. Salcedo L; Foreign body aspiration. Anesthesiol Clin North Am, 1998; 16: 885-892.
- 8. Rovin JD, Rodgers BM. Pediatric foreign body aspiration. Pediatr Rev 2000;21(3):86–89
- 9. Nohara J, Lee S, Noguchi T, Sakaguchi Y, Kono T, Terada Y *et al.*; Three cases of removal of intrabronchial metal nails. Nihon Kokyuki Gakkai Zasshi. 2009;47(12):1098-102.
- 10. Eren S, Balcı AE, Dikici B; Foreign body aspiration in children: experience of 1160 cases. Ann Trop Paediatr 2003; 23(1): 31-7.

- 11. Atilla E, Ibrahim K, Nurettin K.; Tracheobronchial foreign bodies: a 10-year experience. Ulus Travma Derg. 2003;9(4): 262–6.
- 12. Dunn GR, Wardrop P, Lo S. Management of suspected foreign body aspiration in children. Clin Otolaryngol Allied Sci. 2002; 27: 384–386.
- 13. Zaytoun GM, Rouadi PW, Baki DH; Endoscopic management of foreign bodies in the tracheobronchial tree: predictive factors for complications. Otolaryngol Head Neck Surg. 2000; 123(3): 311-6.
- 14. San I, Alataş N, Iynen I; An unusual tracheobronchial aspiration in a patient with total laryngectomy. Kulak Burun Bogaz Ihtis Derg. 2002; 9(2): 139-41.
- 15. Wunderlich P, Dietzsch HJ, Leupold W; Acute foreign body aspiration as a respiratory emergency in childhood. Padiatr Padol. 1988;23(3): 223-32.