# **Scholars Journal of Medical Case Reports**

Sch J Med Case Rep 2017; 5(3):202-205 ©Scholars Academic and Scientific Publishers (SAS Publishers) (An International Publisher for Academic and Scientific Resources) ISSN 2347-6559 (Online) ISSN 2347-9507 (Print)

DOI: 10.36347/sjmcr.2017.v05i03.022

# Surgical management of bilateral anterior lenticonus and Giant macular hole in Alport syndrome

Arjun Srirampur<sup>1</sup>, Vishal Ramesh Raval<sup>1</sup>, Avinash Pathengay<sup>2</sup>, Revathy Yerramneni<sup>1</sup> LV Prasad Eye Institute, Vijayawada, Andhra Pradesh, India

### \*Corresponding author

Dr Arjun Srirampur

Email: sarjuneye@gmail.com

**Abstract:** To report a rare case 35 yr old female of Alport syndrome presenting with bilateral anterior lenticonus associated with cataract and giant macular hole, managed surgically with successful outcome.

**Keywords:** Alport syndrome, anterior lenticonus, giant macular hole.

#### INTRODUCTION

Alport syndrome is an inherited disease characterized by progressive renal failure, hearing loss, and ocular abnormalities. It occurs in 1in 5000 to 50,000 live births, can affect both sexes; however, severe disease and increased rate of progression are common in males. The inheritance predominantly X-linked (85%), although it can be autosomal recessive (10%) or autosomal dominant (5%). Mutations in the COL4A5 (X-linked), or COL4A3 and COL4A4 (autosomal recessive) genes result in absence of the collagen IV  $\alpha 3\alpha 4\alpha 5$  network from the basement membranes of the cornea, lens capsule, and retina and are associated with corneal opacities, anterior lenticonus, fleck retinopathy, and temporal retinal thinning. The rarer ophthalmic complications are posterior polymorphous corneal dystrophy and giant macular hole.

Authors' hereby describe a rare presentation of Alport syndrome, with bilateral anterior lenticonus and giant macular holes; managed surgically, with a successful outcome.

#### CASE REPORT

A 35-yr-old female presented with complaints of gradual progressive, painless, decrease in vision in both the eyes since 1 year. She had no significant past ocular history or history of trauma. Her best corrected visual acuity(BCVA), both eyes was counting fingers at 1 meter for distance and near vision <N36. Slit lamp examination showed bilateral anterior lenticonus with anterior sub capsular cataract.(Figure 1 and Figure 2). Fundus examination, both eyes revealed bilateral giant macular holes measuring about 2 disc diameters in size. There was an area of surrounding retinal pigment atrophy around the hole. Optical coherence tomography (OCT) showed bilateral large macular holes with elevated edges, measuring about 3010×1960µ in the

right eye and  $4250 \times 2250 \mu$  in the left eye (Figure 3 and 4). In addition she also had bilateral sensorineural deafness. Nephrology consultation was also seeked

In view of significant cataract and long standing macular hole she underwent combined phacoemulsification with intraocular lens implantation with pars plana vitrectomy, internal limiting membrane peeling and fluid gas exchange in both the eyes. A standard 2.8 mm phacoemulsification through clear corneal incision was performed. Anterior capsulorhexis was made with rhexis holding forceps as the capsule was elastic. The rhexis extended for 2-3 clock hours but was continuous and completed meticulously. Stop and Chop technique was used to remove the nucleus. Automated bimanual aspiration was performed for cortex removal. In the bag fixation of foldable, hydrophilic, acrylic, single piece intraocular lens (RYCFLENS, Biovision limited) implantation was done. A standard 23G three port parsplana vitrectomy was done. After core vitrectomy, triamcinolone assisted posterior vitreous detachment was carried using microvit cutter. The internal limiting membrane was stained using brilliant blue dye and removed subsequently using ILM peeling forceps. At 1 month follow up, early posterior capsular opacification (PCO) was noticed for which she underwent ND: YAG laser capsulotomy (Figure 5). On fundus examination the size of macular hole was small and it showed type 2 closures (figure 6a and 6b) which were confirmed by OCT (Figure 7). The final visual outcome in the right eve was 20/320, N 18 at the end of 1 month. Similar surgery was repeated in the left eye. Capsulorhexis was difficult but was continuous. In the bag fixation of foldable, hydrophilic, acrylic, single piece intraocular lens implantation was performed. ILM peeling posed difficulty in this eye, since it was sticky and came out piece meal. Post-operatively, there was persistence of macular hole with type 2 closure(figure 8a and 8b),

confirmed by OCT(figure 9).The BCVA, left eye, 1 month post-operatively was 20/320, N18 and the IOL was in place with trace PCO(figure 10).

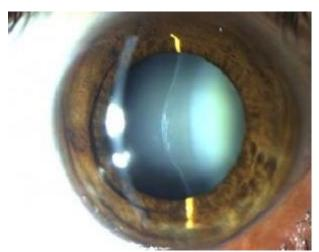

Fig 1: Pre-operative slit lamp photograph of right eye showing anterior lenticonus

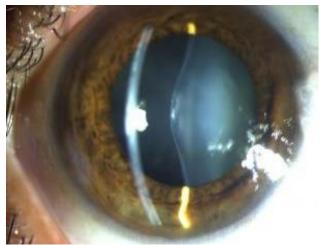

Fig 2: Pre -operative slit lamp photograph of left eye showing anterior lenticonus

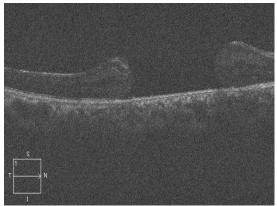

Fig 3: Pre-operative OCT of the Right eye

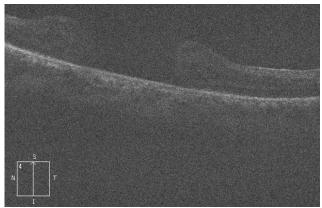

Fig 4:Pre-operative OCT of the left eye

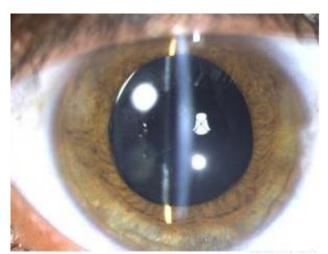

Fig 5:Post-operative slit lamp photograph of Right eye showing Yag opening

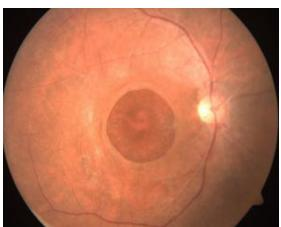

Fig 6a:Post-operative fundus photo of Right eye showing giant macular hole

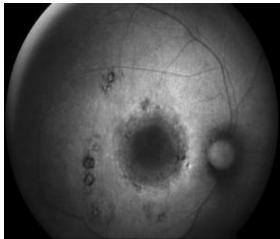

Fig 6b: Post-operative fundus auto fluorescence photo of Right eye showing giant macular hole

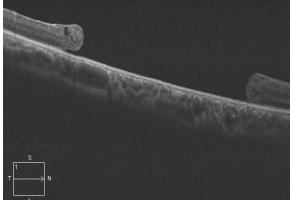

Fig 7: Post-operative OCT of the Right eye showing full thickness giant macular hole

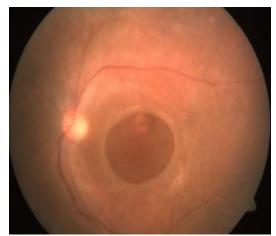

Fig 8a: Post-operative fundus photo of left eye giant macular hole

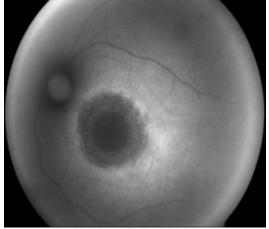

Fig 8b: Post-operative fundus auto fluorescence photo of left eye giant macular hole

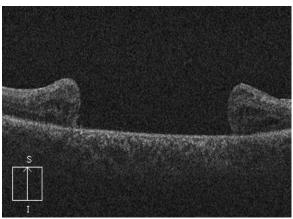

Fig 9: Post-operative OCT of the left eye showing full thickness giant macular hole

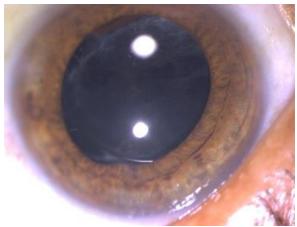

Fig 10: Post-operative slit lamp photograph of left eye

## DISCUSSION

Alports syndrome is characterized by renal failure, hearing loss, lenticonus and retinopathy. The common ocular manifestations are anterior lenticonus and dot fleck retinopathy. Less common manifestations are posterior lenticonus, posterior polymorphous dystrophy and cataract. The formation of lenticonus is due to the defect in type IV collagen which cause partial

dehiscence's in the capsule with fibrillar material. This makes the anterior capsule fragile with progressive thinning and protrusion [1]. The anterior capsule can also be at stress during accommodation and becomes more convex and it may sometimes lead to rupture [2]. In our case, a rare presentation of bilateral giant macular holes is seen. Presence of giant macular holes was previously reported in very few studies [3-5]. The retinal abnormalities result from thinning of the ILM, nerve fiber layer and the RPE basement membrane of Bruch's membrane. This thinning affects the nutrition of the overlying retinal layers and cause overall thinning and development of macular hole [6]. Some authors thought that passage of fluid through abnormal Bruch's membrane and atrophic RPE which led to formation of microcystic centres in the retinal layers. Further disruption of these confluent cysts led to full thickness macular hole [4].

In view of significant lens abnormalities and poor vision early cataract surgery is contemplated for early rehabilitation. A standard phacoemulsification with IOL implantation is considered to be safe in treating lenticonus with cataract [7, 8]. However, in our case, anterior lenticonus, cataract and giant macular hole were simultaneously addressed. Phacoemulsification with IOL implantation along with parsplana vitrectomy and ILM peeling with fluid gas exchange was done. Capsulorhexis was challenging because there was every chance of extension due to thin anterior capsule [9]. Posterior capsular rupture was also common in Alport syndrome [10]. In our case, conventional rhexis starting at the centre of the lens was done. There was enlargement of the rhexis than intended since the capsule was elastic and fragile. We used foldable acrylic IOL to reduce the chance of posterior capsular opacification. Acrylic IOL's were recommended in order to retard PCO formation [7]. But there was early PCO formation in the right eye for which she had to undergo ND: YAG capsulotomy. Macular hole surgery in Alport syndrome is technically difficult and challenging because they are very much different from the idiopathic holes. This is due to the large size of the hole and abnormal behavior of the ILM. The peeling of the ILM in our case was done with difficulty in the right eye and in piece meal in the left eye since it was sticky. In a case report by Miller JJ et al.; surgical difficulty is attributed to abnormal vitreoretinal interface and weakness of basement membrane but they reported a successful closure [11]. In our case the macular hole was large and long standing as the surrounding retina showed atrophic area. The ILM was sticky and difficult to peel. This might be the reason for type 2 closure. We can explain the postoperative prognosis of the macular surgery by the chronicity of the macular hole.

#### **CONCLUSION**

Our case is a rare presentation of Alport syndrome with bilateral giant macular holes and

anterior lenticonus with cataract. It was managed surgically by combined approach addressing the lens and retina with favourable visual outcome. Patients with Alport syndrome and lenticonus should be examined for macular hole and if detected early can be managed timely with good visual outcome.

#### **Disclosure Statement**

The authors declare that there is no conflict of interest regarding the publication of this paper.

#### REFERENCES

- 1. Streeten BW, Robinson MR, Wallace R, Jones DB. Lens capsule abnormalities in Alport's syndrome. Arch Ophthalmol. 1987 Dec; 105(12):1693-7.
- 2. Wilson ME, Trivedi RH, Biber JM, Golub R. Anterior capsule rupture and subsequent cataract formation in Alport syndrome. Journal of American Association for Pediatric Ophthalmology and Strabismus. 2006 Apr 30; 10(2):182-3.
- 3. Mete UÖ, Karaaslan C, Özbilgin MK, Polat S, Tap Ö, Kaya M. Alport's syndrome with bilateral macular hole. Acta ophthalmologica Scandinavica. 1996 Feb 1; 74(1):77-80.
- 4. Gupta V, Kumar N. Bilateral macular holes: an unusual feature of Alport syndrome. Retina. 2002 Aug 1; 22(4):499-501.
- 5. Rahman W, Banerjee S. Giant macular hole in Alport syndrome. Canadian Journal of Ophthalmology/Journal Canadien d'Ophtalmologie. 2007 Apr 1; 42(2):314-5.
- Savige J, Liu J, DeBuc DC, Handa JT, Hageman GS, Wang YY, Parkin JD, Vote B, Fassett R, Sarks S, Colville D. Retinal basement membrane abnormalities and the retinopathy of Alport syndrome. Investigative ophthalmology & visual science. 2010 Mar 1; 51(3):1621-7.
- Zare MA, Rajabi MT, Nili-Ahmadabadi M, Oskouee SJ, Moghimi S. Phacoemulsification and intraocular lens implantation in Alport syndrome with anterior lenticonus. Journal of Cataract & Refractive Surgery. 2007 Jun 30; 33(6):1127-30.
- Gupta A, Babu KR, Srinivasan R, Mohanty D. Clear lens extraction in Alport syndrome with combined anterior and posterior lenticonus or ruptured anterior lens capsule. Journal of Cataract & Refractive Surgery. 2011 Nov 30; 37(11):2075-8.
- 9. Junk AK, Stefani FH, Ludwig K. Bilateral anterior lenticonus: Scheimpflug imaging system documentation and ultrastructural confirmation of Alport syndrome in the lens capsule. Archives of Ophthalmology. 2000 Jul 1; 118(7):895-7.
- 10. Sathish KR, Pai V, Bhatia P, Kakkar G. Spontaeous capsular ruptures in alport syndrome. Annals of ophthalmology. 2001 Jun 1; 33(2):131-5.
- 11. Miller JJ, Rodriguez FJ, Smiddy WE, Rodriguez A. Macular hole surgery in Alport Syndrome. Retinal Cases and Brief Reports. 2007 Jul 1; 1(3):153-5.