Abbreviated Key Title: SAS J Med ISSN 2454-5112 Journal homepage: https://saspublishers.com

Pediatrics

Spontaneous Emphysema, Pneumomediastinum and Pneumopericardium Revealing Unrecognized Inhalation of a Foreign Body

H. Maghtoum^{1*}, S. Benlamkaddem¹, Ma. Berdai¹, M. Harandou¹

¹Pediatric Intensive Care Unit, University Hospital Hassan II, Sidi Mohamed Ben Abdellah University, Fez, Morocco

DOI: 10.36347/sasjm.2024.v10i05.037 | **Received:** 19.04.2024 | **Accepted:** 24.05.2024 | **Published:** 29.05.2024

*Corresponding author: H. Maghtoum

Pediatric Intensive Care Unit, University Hospital Hassan II, Sidi Mohamed Ben Abdellah University, Fez, Morocco

Abstract Case Report

Inhalation of a foreign body is a frequent problem in pediatrics with a very difficult diagnosis in the absence of penetration syndrome. It is a very rare cause of emphysema, moreover the combination of emphysema, pneumomediastinum or pneumopericardium is an exceptional form. We report an unrecognized case of inhalation of a foreign body, a 5-year-old girl was admitted for respiratory distress with diffuse subcutaneous emphysema in the eyelids, face, neck and chest more marked on the left. A chest CT revealed emphysema with pneumomediastinum, pneumopericardium and a focus of LIG condensation. The diagnostic bronchoscopy was performed under general anesthesia. A sunflower seed, landlocked completely obstructing the bronchial lumen was detected and recovered in the left main bronchus. The removal of the foreign body resulted in improvement of the emphysema and the gradual disappearance of symptoms.

Keywords: Foreign body airways, pneumomediastinum, respiratory distress, subcutaneous emphysema.

Copyright © 2024 The Author(s): This is an open-access article distributed under the terms of the Creative Commons Attribution 4.0 International License (CC BY-NC 4.0) which permits unrestricted use, distribution, and reproduction in any medium for non-commercial use provided the original author and source are credited.

1. INTRODUCTION

Inhalation of tracheobronchial foreign bodies is a frequent situation in pediatric emergencies and represents the most feared location due to their morbidity and mortality, particularly in children under three years old.

Penetration syndrome is the key to early diagnosis, however it can go unnoticed and therefore diagnosis can be delayed [1, 2]. Such delay increases the risk of complications; emphysema and subcutaneous pneumomediastinum are rare presentations of foreign body inhalation [3, 4].

We report a case of an unrecognized bronchial foreign body in a 5-year-old girl, revealed by emphysema, pneumediastinum and pneumopericardium.

2. OBSERVATION

A 5 year old girl was admitted to our ward with rapidly worsening facial puffiness. Having a history of influenza-like illness a month ago, fever with cough, the child was treated with macrolide and paracetamol. Ten days later, swelling of the neck appeared. Her attending physician had concluded that she had angioedema and the girl was referred to our hospital.

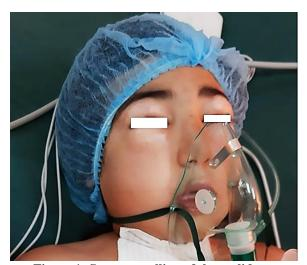

Figure 1: Spongy swelling of the eyelids on admission

The vital parameters at reception were found in a conscious child with significant emphysema of the face and spongy swelling of the eyelids on inspection (Fig 1). Clinical examination revealed diffuse snowy crepitation on palpation of the face, eyelids, neck and chest more marked on the left. There was dyspnea and suprasternal indrawing, bilateral snoring rales on pulmonary auscultation with a respiratory rate of 34 cycles / minute,

arterial oxygen saturation (SaO2) at 95% in ambient air and a fever in the air. 38.9C. Cardiovascular examination was normal with blood pressure (BP) at 11/06 and heart rate at 114 beats/minute. In addition, there was no ascites, edema of the lower limbs, or oliguria.

The chest x-ray confirmed the presence of air in the subcutaneous tissue with pneumomediastinum (Fig 2)

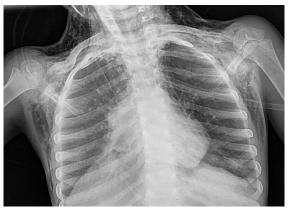

Fig 2: Frontal chest x-ray showing significant subcutaneous emphysema with pneumo-mediastinum

Computed tomography (CT) of the chest revealed the presence of massive subcutaneous emphysema infiltrating the soft tissues of the face and neck (Fig 3). There was also a diffuse and septate pneumomediastinum dissecting the proximal

peribronchovascular spaces more marked on the left side with a pneumopericardium (Fig 4). Furthermore, there was no individualization of foreign body or breach in the tracheobronchial tree.

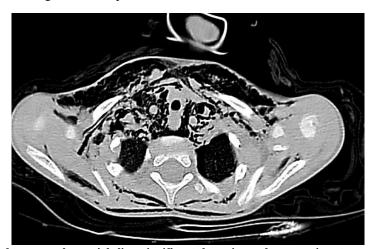

Fig 3: Thoracic computed tomography - axial slice: significant thoracic emphysema. air entrapment in the left pulmonary hemfield, significant pneumo-mediastinum, pneumopericardium

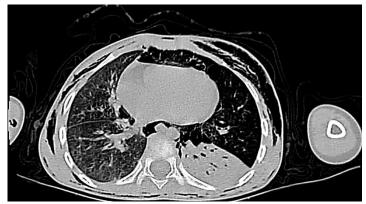

Fig 4: Chest CT scan - axial slice: air entrapment in the large left pulmonary hemfield, pneumo-mediastinum and pneumopericardium with condensation of the left lower lobe

Bronchoscopy was performed under general anesthesia with non-invasive blood pressure monitoring, an electrocardiogram, and pulse oximetry. After pre-oxygenation with inspiratory fraction of oxygen (Fig 2) at 100% for 3 min, a standard induction was performed using propofol at a dose of 2.5 mg/kg, fentanyl at a dose of 1 mcg/kg and rocuronium at a dose of 0.6 mg/kg. Anesthetic maintenance was provided by sevoflurane

with gentle manual ventilation between attempts to extract the foreign body.

Endoscopic exploration showed the presence of a foreign body (sunflower seed) safely recovered (Fig 5), completely obstructing the upper left bronchial lumen with a slightly obstructive granuloma opposite, followed by aspiration of purulent secretions in sheets from the left lower lobe without residual fragment. Endoscopic control was satisfactory.



Fig 5: Foreign body (sunflower seed) removed

At the end of the procedure, waking up consisted of a decurarization by sugammadex at a dose of 4 mg / kg with nasal and oral aspiration soft without bronchial stimulation.

Subsequently, the patient was treated with antibiotic therapy and corticosteroid therapy, the subsequent course was favorable with progressive reduction of emphysema within 48 h without further intervention. On day 3, the chest X-ray revealed no abnormalities (Figure 3) and the child was declared out.

3. DISCUSSION

Inhalation of the foreign body may go unnoticed and the child may present with asthma, bronchiectasis, recurrent pneumonia or hemoptysis without an underlying cause and is often misdiagnosed. Inhaling a body foreign should always be considered in children in the event of sudden onset of respiratory symptoms even in the absence of penetration syndrome.

Snowy crepitations on skin palpation are the key semiologic element in the diagnosis of subcutaneous emphysema. A spongy appearance of the skin can be noted in massive emphysema such as in the eyelids in our observation. The search for a pneumomediastinum is an essential step, the etiological investigation of which is the basis of the treatment. Pneumomediastinum is the

presence of air in the interstices of the mediastinum, which originates primarily from the tracheobronchial tree [5].

The most common causes of pneumomediastinum are pulmonary infections, asthma and any cause of sudden increase in intra-bronchial pressure (closed chest trauma, recurrent vomiting), the possibility of inhaling a foreign body should be considered, especially in children.

Pneumomediastinum and subcutaneous emphysema due to inhalation of foreign body are rare in the pediatric population. A study in Taiwan showed that 81% of spontaneous pneumomediastinum were preceded by cough and 75% by dyspnea. The most common underlying medical causes were asthma (50%) and idiopathic origin (31%) [6].

The main triggering factors in another study, analyzing the etiologies of spontaneous pneumomediastinum in children, were infections (43.2%) and asthma (21%) and only one child had a foreign body inhalation. In a review, Gasser et al. reported that the most common comorbidity in children was asthma (22.2%), bronchospasm (49%), cough (45.6%), vomiting (10.3%) and inhalation foreign body (8.3%) [7].

This respiratory damage following inhalation of a foreign body may be related to the exertion of an expulsive cough, direct trauma to the foreign body, air entrapment or pulmonary emphysema. The clinical presentation varies depending on the intensity and chronicity of the air leak. Early diagnosis associated with aetiologic treatment and measures reducing intrapressure alveolar lead to resorption of pneumomediastinum. In other situations, the air gradually diffuses, and once it reaches the soft tissues, it can dissect the soft parts of the neck and pericardium [8]. Infiltration of these tissues exerts pressure on the vascular structures and upper respiratory tract, constituting all of the severity of subcutaneous emphysema and pneumomediastinum.

The anesthetic management of such a child is a challenge. Muscle relaxation is necessary for bronchoscopy, but intermittent positive pressure ventilation (IPPV) can worsen emphysema by facilitating the entry of air through the ruptured portion of the mucosa into the tissue, although in the literature no case has been published showing a worsening of the condition after IPPV in a patient with FAB.

The IPPV, in the presence of pneumothorax, is not recommended before placing the chest tube. However in other patients, where the cause of emphysema is simply a disruption of the mucosa the authors believe that mild IPPV can be achieved with adequate tidal volume and slight gas leakage [9]. Without IPPV, oxygenation can be obtained by apneic diffusion of oxygen by ventilation using the rigid bronchoscope [10].

4. CONCLUSION

We conclude that cases of FAB that present respiratory distress and ECS without a history of aspiration may be misdiagnosed. The diagnosis of foreign body inhalation is a common problem in the absence of penetration syndrome. Bronchoscopy, a diagnostic and therapeutic procedure, is a challenge for anesthesiologists. IPPV can be used safely during bronchoscopy with caution in the absence of pneumothorax. Removal of the foreign body causes

gradual absorption of air and disappearance of symptoms.

Conflicts of Interest: None.

REFERENCES

- 1. Oğuzkaya, F., Akçalı, Y., Kahraman, C., Bilgin, M., & Şahin, A. (1998). Tracheobronchial foreign body aspirations in childhood: a 10-year experience. *European journal of cardio-thoracic surgery*, 14(4), 388-392.
- 2. Burton, E. M., Riggs, W., Kaufman, R. A., & Houston, C. S. (1989). Pneumomediastinum caused by foreign body aspiration in children. *Pediatric radiology*, 20, 45-47.
- 3. Midulla, F., Guidi, R., Barbato, A., Capocaccia, P., Forenza, N., Marseglia, G., ... & De Benedictis, F. M. (2005). Foreign body aspiration in children. *Pediatrics international*, 47(6), 663-668.
- 4. Findlay, C. A., Morrissey, S., & Paton, J. Y. (2003). Subcutaneous emphysema secondary to foreign-body aspiration. *Pediatric pulmonology*, *36*(1), 81-82.
- 5. Damore, D. T., & Dayan, P. S. (2001). Medical causes of pneumomediastinum in children. *Clinical pediatrics*, 40(2), 87-91.
- 6. Chiu, C. Y., Kin-Sun, W., Yao, T. C., & Jing-Long, H. (2005). Asthmatic versus non-asthmatic spontaneous pneumomediastinum in children. *Asian Pacific Journal of Allergy and Immunology*, 23(1), 19-22.
- 7. Lee, C. Y., Wu, C. C., & Lin, C. Y. (2010). Etiologies of spontaneous pneumomediastinum in children in middle Taiwan. *Pediatric pulmonology*, 45(9), 869-873.
- 8. Cummings, R. G., Wesly, R. L., Adams, D. H., & Lowe, J. E. (1984). Pneumopericardium resulting in cardiac tamponade. *The Annals of Thoracic Surgery*, *37*(6), 511-518.
- 9. Wong, D. T., & McGuire, G. P. (2000). Subcutaneous emphysema following transcricothyroid membrane injection of local anesthetic. *Canadian journal of anaesthesia*, 47, 165-168.
- 10. Ramadan, H. H., Bu-Saba, N., Baraka, A., & Mroueh, S. (1992). Management of an unusual presentation of foreign body aspiration. *The Journal of Laryngology & Otology*, 106(8), 751-752.