# **SAS Journal of Surgery**

Abbreviated Key Title: SAS J Surg ISSN 2454-5104 Journal homepage: <u>https://www.saspublishers.com</u> **∂** OPEN ACCESS

Surgery

# **Exceptional Location of a Pleomorphic Leiosarcoma: Clinical Case**

Amine Kessab<sup>1,3\*</sup>, Akram Traibi<sup>2,3</sup>, Adil Boudhas<sup>1,3</sup>, Fouad Atoini<sup>2,3</sup>, Mohamed Sinaa<sup>1,3</sup>

<sup>1</sup>Department of Pathological Anatomy and Cytology, Moulay Ismail Meknes Military Hospital, CHU Fez, Morocco <sup>2</sup>Thoracic Surgery Department, Moulay Ismail Meknes Military Hospital, CHU Fez, Morocco <sup>3</sup>Sidi Mohamed Ben Abdellah University - Faculty of Medicine, Pharmacy and Dentistry of Fez, Morocco

DOI: 10.36347/sasjs.2024.v10i07.005

| Received: 02.05.2024 | Accepted: 05.06.2024 | Published: 02.07.2024

#### \*Corresponding author: Amine Kessab

Department of Pathological Anatomy and Cytology, Moulay Ismail Meknes Military Hospital, CHU Fez, Morocco

#### Abstract

Case Report

Pleomorphic leiomyosarcoma is a rare entity that is part of the pleomorphic sarcomas with a complex genome with a high metastatic capacity and a usually poor prognosis. The most common location remains the lower extremities but other sites have been reported in the literature, particularly in the chest wall. Leiomyosarcoma (LMS) is an exceptionally rare tumor in the chest wall. Classical LMS may exhibit focal areas of pleomorphic cells; however, the coexistence of a large pleomorphic component allows the tumor to be designated as pleomorphic leiomyosarcoma (PLMS). The first cases of pleomorphic leiomyosarcoma were reported in the literature by Brooks in 1985. The pleomorphic component of these tumors is often heterologous with either cartilaginous differentiation; bony or rhabdomyosarcomatous. Since pleomorphic myogenic sarcomas, including high-grade leiomyosarcomas and rhabdomyosarcomas, have a poorer prognosis hence the importance of an accurate and valid histological diagnosis. The thoracic location of a leiomyosarcoma remains exceptional or even extremely rare and management requires multidisciplinary consultation involving the surgeon; the oncologist and the radiotherapist with additional molecular study to properly detect genetic anomalies in order to consider possible targeted therapy.

Keywords: Sarcoma, Pleomorphic, Thoracic, Surgey, Genomic.

Copyright © 2024 The Author(s): This is an open-access article distributed under the terms of the Creative Commons Attribution 4.0 International License (CC BY-NC 4.0) which permits unrestricted use, distribution, and reproduction in any medium for non-commercial use provided the original author and source are credited.

#### **INTRODUCTION**

Primary leiomyosarcomas originating from the chest wall for approximately 1 to 4% of chest wall soft tissue sarcomas [1, 2]. Pleomorphic leiomyosarcoma is a rare entity that is one of the pleomorphic sarcomas with a complex genome, a high metastatic capacity and a usually poor prognosis [1]. The most common location remains the lower extremities but other sites have been reported in the literature, particularly in the chest wall.

### **OBSERVATION**

This is a 62-year-old patient, who quit smoking a year ago without any other notable history, admitted to consultation for a painless left chest mass measuring 7 cm in long axis with a notion of deterioration in general condition reported for 6 months. Chest computerized tomography (CT) reveals a well-defined mass with an encapsulated appearance at the expense of muscular structures not invading the ribs, with an encapsulated appearance (Figure 1).

A surgical biopsy was done for which the pathological study showed a high-grade sarcomatous process with made of spindle and pleomorphic cells with abundant eosinophilic cytoplasm with polylobed nuclei, sometimes monstrous and dense chromatin with prominent nucleoli. The mitoses are atypical and frequent (Figure 2 and 3), The stroma is fibrous and inflammatory with absence of vascular emboli image.

An immunohistochemical complement was carried out confirming the smooth muscle nature of the tumor cells with diffuse positivity for markers such as desmin, SMA and focal for H caldesmone (Figure 4) which confirmed the diagnosis of a pleomorphic leiomyosarcoma. A surgical excision of the mass was carried out and the surgical specimen was received today at the pathological anatomy department of our structure (Figure 5).

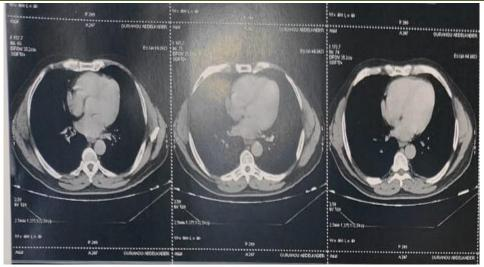

Figure 1: Chest computerized tomography (CT) reveals a well-defined mass with an encapsulated appearance at the expense of muscular structures not invading the ribs

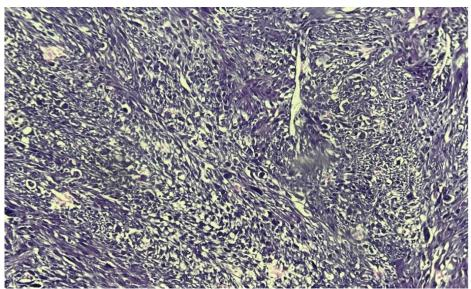

Figure 2: Image showing a high-grade sarcomatous process with made of spindle and pleomorphic cells with abundant eosinophilic cytoplasm with polylobed nuclei

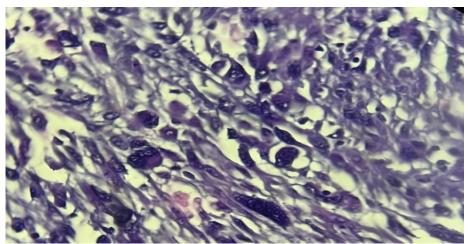

Figure 3: Histological image showing a high-grade sarcomatous process with polylobed nuclei, sometimes monstrous and dense chromatin with prominent nucleoli. The mitoses are atypical and frequent

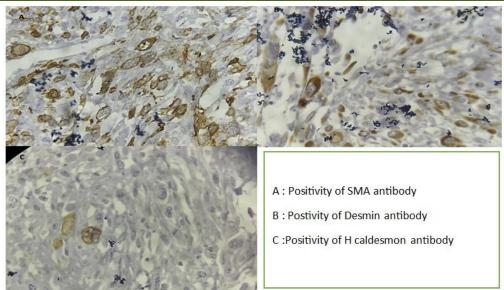

Figure 4: An immunohistochemical complement was carried out confirming the smooth muscle nature of the tumor cells with diffuse positivity for markers such as desmin, SMA and Hcaldesmone

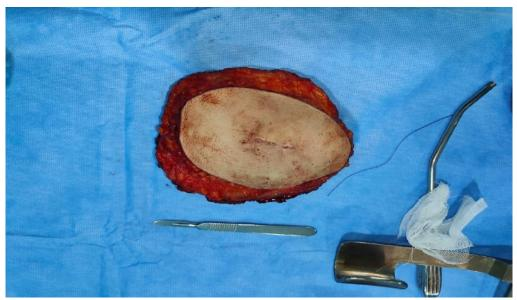

Figure 5: A surgical excision of the mass was carried out and the surgical specimen was received today at the pathological anatomy department of our structure

## **DISCUSSION**

Leiomyosarcoma is a malignant tumor presenting a pure, smooth form with muscular differentiation that accounts for 5-10% of all soft tissue sarcomas. This can occur at any anatomical location, but chest wall leiomyosarcoma is rather unusual [3, 4].

Cellular pleomorphism is defined by a marked variation in the size and shape of the nuclei or even the cytoplasm of tumor cells. Pleomorphism is often worrying but is not always synonymous with malignancy! It is appropriate to confirm the presence of high mitotic activity to confirm malignancy in this context. The diagnostic reasoning must be systematic [5]. Thoracic leiomyosarcomas may cause nonspecific symptoms, such as cough, pain, and shortness of breath, or may be asymptomatic [6]. On CT, they are usually characterized by huge soft tissue masses with heterogeneous enhancement due to bleeding, necrosis and other heterogeneous textures. Larger tumors can also grow against surrounding organs and can sometimes be invasive [7]. Leiomyosarcomas show enhancement on MRI, while they also show elevated FDG uptake on PET-CT [8].

Alternatively, the schwannoma presents a smooth tumor with homogeneous enhancement on CT. Schwannomas may be heterogeneous due to necrosis or hemorrhage within the mass. On MRI, the tumor is isoto hypo-intense, while it is also enhanced with contrast

media on T1WI and is iso- to hyper-intense on T2WI [9]. Administration of gadolinium causes homogeneous enhancement [10] characteristic of schwannoma. Heterogeneity, FDG uptake by PET-CT, and rapid tumor growth were the only findings that raised suspicion of malignancy.

Since pleomorphic myogenic sarcomas, including high-grade myogenic sarcomas, leiomyosarcomas and rhabdomyosarcomas have poorer prognosis than non-myogenic tumors, the accuracy and classification of the myogenic and non-myogenic nature of these sarcomas is clinically significant [11-13]. Approximately one third of pleomorphic are histologically undifferentiated. sarcomas exhibit myogenic differentiation, and most of these will be found to be pleomorphic leiomyosarcomas when the histomorphology is reevaluated and ancillary studies including immunohistochemistry and/or electron microscopy are performed [14].

The optimal treatment of thoracic leiomyosarcoma has not yet been established. However, due to its resistance to chemotherapy and radiotherapy, surgery remains the first-line treatment [15]. The recommended excision range will be similar to other sarcomas. Kawaguchi et al., Reported that a margin of 2 cm is acceptable for bone and soft tissue sarcomas [16], whereas King et al., Advocated that a resection margin of 4 cm results in a higher resection duration at 5 years which is the survival rate of thoracic sarcoma [17]. The latest report by Mesko et al. recommended a margin of 2 cm for low-grade tumors and a margin of 4 cm with R0 resection for high-grade tumors [18].

However, the resection margin depends on the tumor type and anatomical location: high-grade histology is associated with a higher recurrence rate, and complete resection may be difficult when the tumor is in contact with major organs. In this case, despite its highgrade histology, no local recurrence was observed during 5 years of follow-up. It is therefore considered sufficient to remove the tumor with a margin of 2 cm. Adjusting the resection line when checking with a thoracoscope is helpful to obtain an appropriate margin.

## **CONCLUSION**

The thoracic location of a leiomyosarcoma remains exceptional or even extremely rare and management requires multidisciplinary consultation involving the surgeon; the oncologist and the radiotherapist with additional molecular study to properly detect genetic anomalies in order to consider possible targeted therapy.

### **References**

 Gordon, M. S., Hajdu, S. I., Bains, M. S., & Burt, M. E. (1991). Soft tissue sarcomas of the chest wall: Results of surgical resection. *The Journal of*

© 2024 SAS Journal of Surgery | Published by SAS Publishers, India

*Thoracic and Cardiovascular Surgery*, 101(5), 843-854.

- Greager, J. A., Patel, M. K., Briele, H. A., Walker, M. J., Wood, D. K., & Gupta, T. K. D. (1987). Soft tissue sarcomas of the adult thoracic wall. *Cancer*, 59(2), 370-373.
- Fletcher, C. D. M., Bridge, J. A., Hogendoorn, P. C. W., Mertens, F. (2013). WHO Classification of Tumours of Soft Tissue and Bone, 4th edn. Lyon: IARC Press.
- Kim, H. J., Cho, Y. J., Kim, S. H., Rha, S. Y., Ahn, J. B., Yang, W. I., ... & Kim, H. S. (2015). Leiomyosarcoma: investigation of prognostic factors for risk-stratification model. *International journal of clinical oncology*, 20, 1226-1232.
- Uguen, A., Sassolas, B., Mondine, P., Doucet, L., Ginestet, F., Benigni, P., ... & Marcorelles, P. (2016). NRASQ61R and BRAFV600E mutationspecific immunohistochemistry is a helpful tool to diagnose metastatic undifferentiated/dedifferentiated melanomas. *The American Journal of Surgical Pathology*, 40(7), 1004-1005.
- Hirano, H., Kizaki, T., Sashikata, T., Maeda, T., & Yoshii, Y. (2003). Leiomyosarcoma arising from soft tissue tumor of the mediastinum. *Medical Electron Microscopy*, *36*, 52-58.
- Gladish, G. W., Sabloff, B. M., Munden, R. F., Truong, M. T., Erasmus, J. J., & Chasen, M. H. (2002). Primary thoracic sarcomas. *Radiographics*, 22(3), 621-637.
- Macpherson, R. E., Pratap, S., Tyrrell, H., Khonsari, M., Wilson, S., Gibbons, M., ... & Hassan, A. B. (2018). Retrospective audit of 957 consecutive 18 F-FDG PET-CT scans compared to CT and MRI in 493 patients with different histological subtypes of bone and soft tissue sarcoma. *Clinical Sarcoma Research*, 8, 1-12.
- Goldblum, J., Weiss, S., & Folpe, A. L. (2019). Enzinger and Weiss's Soft Tissue Tumors, 7th edn. Ohio: Elsevier, 32–83.
- Jancovic, J., Mazziotta, J. C., & Pomeroy, S. L. (2022). Bradley and Daroff's Neurology in Clinical Practice, 8th edn. Ohio: Elsevier, 496–546.
- Fletcher, C. D., Gustafson, P., Rydholm, A., Willén, H., & Åkerman, M. (2001). Clinicopathologic reevaluation of 100 malignant fibrous histiocytomas: prognostic relevance of subclassification. *Journal of Clinical Oncology*, 19(12), 3045-3050.
- Gaffney, E. F., Dervan, P. A., & Fletcher, C. D. (1993). Pleomorphic rhabdomyosarcoma in adulthood: analysis of 11 cases with definition of diagnostic criteria. *The American journal of* surgical pathology, 17(6), 601-609.
- Furlong, M. A., Mentzel, T., & Fanburg-Smith, J. C. (2001). Pleomorphic rhabdomyosarcoma in adults: a clinicopathologic study of 38 cases with emphasis on morphologic variants and recent skeletal musclespecific markers. *Modern Pathology*, 14(6), 595-603.

- 14. Fletcher, C. D. (1992). Pleomorphic malignant fibrous histiocytoma: fact or fiction?: a critical reappraisal based on 159 tumors diagnosed as pleomorphic sarcoma. *The American journal of surgical pathology*, *16*(3), 213-228.
- Rastrelli, M., Tropea, S., Spina, R., Costa, A., Stramare, R., Mocellin, S., ... & Rossi, C. R. (2017). A case of "en bloc" excision of a chest wall leiomyosarcoma and closure of the defect with noncross-linked collagen matrix (Egis®). *Case Reports in Oncology*, 9(3), 655-660.
- 16. Kawaguchi, N., Ahmed, A. R., Matsumoto, S., Manabe, J., & Matsushita, Y. (2004). The concept

of curative margin in surgery for bone and soft tissue sarcoma. *Clinical Orthopaedics and Related Research*®, *419*, 165-172.

- King, R. M., Pairolero, P. C., Trastek, V. F., Piehler, J. M., Payne, W. S., & Bernatz, P. E. (1986). Primary chest wall tumors: factors affecting survival. *The Annals of thoracic surgery*, 41(6), 597-601.
- Mesko, N. W., Bribriesco, A. C., & Raymond, D. P. (2020). Surgical management of chest wall sarcoma. *Surgical Oncology Clinics*, 29(4), 655-672.