Scholars Journal of Applied Medical Sciences

Abbreviated Key Title: Sch J App Med Sci ISSN 2347-954X (Print) | ISSN 2320-6691 (Online) Journal homepage: <u>https://saspublishers.com</u> **∂** OPEN ACCESS

Pathology

Cytomorphological Study of Hashimoto's Thyroiditis and its Correlation with Thyroid Autoantibody

Dr. Babina Sarangthem^{1*}, Dr. Gayatri Devi Pukhrambam¹, Dr. Mutum Reeta Devi¹

¹Associate Professor, Department of Pathology, Regional Institute of Medical Sciences, Imphal, Manipur – 795001

DOI: <u>10.36347/sjams.2021.v09i12.028</u>

| **Received:** 08.11.2021 | **Accepted:** 16.12.2021 | **Published:** 30.12.2021

*Corresponding author: Dr. Babina Sarangthem

Associate Professor, Department of Pathology, Regional Institute of Medical Sciences, Imphal, Manipur - 795001

Abstract

Original Research Article

Background: Hashimoto's thyroiditis (HT) is the most common type of thyroiditis and is the 2nd most common cause of goiter in iodine deficient areas. The thyroid function may be normal or altered at time of presentation. Anti-Thyroid Peroxidase antibody (Anti TPO) is considered as diagnostic hallmark of HT. On FNAC, Two main cytomorphologic patterns of HT i.e, Classic Hashimoto's thyroiditis (CHT) and Florid lymphocytic thyroiditis (FLT) are seen This study aims to correlate the cytomorphological variants of Hashimoto's thyroiditis with thyroid autoantibody. Materials and methods: This cross sectional study is done for a period of two years starting from August 20018 in the Department of Pathology, Regional Institute of Medical Sciences (RIMS), Imphal. Sixty-five cases of HT diagnosed during the study period are included. The cytological findings, clinical features, serum levels of T₃, T₄, TSH and Antimicrosomal autoantibody (AMA) titre were the study variables. Statistical analysis: All the data were entered in a database programme and analysed statistically. Results and observations: Hashimoto's thyroiditis (HT) constituted 16.5% of the total thyroid aspirates (394) during the study period. The main cytomorphologic variants found are 39 cases of classic Hashimoto's thyroiditis (CHT) (60%) & 26 cases of florid lymphocytic thyroiditis (FLT) (40% The mean age is 33.05 years in HT, 36.1 ± 13.2 years in CHT and 29.5 ± 10.8 years in FLT. Maximum cases presented in euthyroid state (41.5%), hypothyroid (38.6%), subclinical hypothyroid (10.8%) and 9.2% in hyperthyroid state. Anti -TPO antibodies positive in 87.2% of CHT and in 65.4% of FLT and is statistically significant with p value of 0.001. Conclusion: Recognition of cytomorphologic variants of HT is important as they have different clinical presentations and biochemical parameters. Keywords: Hashimoto's thyroiditis, Classic Hashimoto's thyroiditis, Florid lymphocytic thyroiditis, Anti-Thyroid Peroxidase antibody.

Copyright © 2021 The Author(s): This is an open-access article distributed under the terms of the Creative Commons Attribution 4.0 International License (CC BY-NC 4.0) which permits unrestricted use, distribution, and reproduction in any medium for non-commercial use provided the original author and source are credited.

INTRODUCTION

Hashimoto's thyroiditis (HT), an organ specific autoimmune disease, is the most common type of thyroiditis. Important geographical differences exist in age related prevalence and incidence of HT [1]. It is the most common cause of goiter in iodine sufficient areas and 2nd most common in iodine deficient areas [1,2]. Clinically, patients of HT present with varied manifestation and are usually asymtomatic. It is more common in females and peak age of presentation is 45-65 years. The thyroid function may be normal or altered at time of presentation [1,3]. Later on, most patients develop hypothyroidism. In few cases, transient thyrotoxicosis may also be seen. FNAC is cheap, safe, highly accurate and is considered as gold standard for its diagnosis [4-6]. A cytological diagnosis of HT is made on the presence of Hurtle cells and a variable number of lymphoid cells intermingling with the thyroid epithelial cells. Two main cytomorphologic patterns of HT can be seen on cytology smears, classic HT and florid lymphocytic thyroiditis (FLT) [4-6]. Variable cytological features like fire flares/ colloid suds are present in cases of thyrotoxic Hashimoto's thyroiditis. Multinucleated giant cells are seen in 30% and epithelioid cells in 10% of cases [4-7].

Various thyroid autoantibodies mainly antithyroglobulin antibody and anti-thyroid peroxidase antibody (Anti TPO) are elevated in most cases of HT [1,4,8]. They are produced by auto reactive B-cells against the thyroid antigens. They are elevated in most cases of HT and various studies have shown a wide range of significant titre, 65 to 98%. Out of the three auto

| Citation: Babina Sarangthem, Gayatri Devi Pukhrambam, Mutum Reeta Devi. Cytomorphological Study of Hashimoto's | 1934 | | |
|--|------|--|--|
| Thyroiditis and its Correlation with Thyroid Autoantibody. Sch J App Med Sci, 2021 Dec 9(12): 1934-1938. | | | |

antibodies, anti-TPO is the most significant and is considered as diagnostic hallmark of HT [1,2.4].

Thus, FNAC of thyroid gland, estimation of antibody titre, evaluation of thyroid function test helps in confirming a diagnosis of HT. Cytology alone is diagnostic in 91.3% of cases when thyroid auto antibody titre is undetectable or negative and ultrasonographic findings are only suggestive [4,6]. Common sources of error are inadequate sampling and misinterpretation of cytological features of HT [4]. lack of information about the prevalence, mode of clinical presentation, cytomorphlogic pattern and serologic correlation of Hashimoto's thyroiditis in our state has led us to undertake the present study.

MATERIALS AND METHODS

This cross sectional study is done for a period of two years starting from August 2018 in the Department of Pathology, Regional Institute of Medical Sciences (RIMS), Imphal. Approval from the Institutional Ethical Committee (IEC), RIMS, was taken before starting the study. Sixty-five patients diagnosed as Hashimoto's thyroiditis on FNAC are included in the study. The cases were cytomorphologically classified into classic Hashimoto's thyroiditis (CHT) and florid lymphocytic thyroiditis (FLT). Smears showing few lymphocytes in the background were not included in the study [4-6]. The clinical features including signs of hypothyroidism and hyperthyroidism, serum levels of T₃, T₄, TSH and Anti- TPO titre were the other study variables.

Fine needle aspiration was done using a 24 gauge needle and aspirated material was stained with Giemsa

stain and examined under light microscopy. In all cases, estimation of serum levels of T_3 , T_4 , TSH and antimicrosomal autoantibody. The estimation was carried out by immunoenzymetric assay using AccuBindTM ELISA MicroWells kits. Sensivity was 0.04 ng/ml for T3, 0.4μ g/dl for T4, 0.078μ IU/ml for TSH) and 1.5 IU/ml for antimicrosomal antibody (AMA). All the data were entered in a database programme. Chi square test and Fisher's exact test were used for determination of differences in proportion.

RESULTS

Hashimoto's thyroiditis (HT) constituted 16.5% of the total thyroid aspirates (394) during the study period. The main cytomorphologic variants found in the study were 39 cases of classic Hashimoto's thyroiditis (CHT) (60%) & 26 cases of florid lymphocytic thyroiditis (FLT) (40%). The male to female ratio was found to be 1:64.

The age of the patients ranged from 11 years to sixty five years. The mean age was found to be 33.05 years in Hashimoto's thyroiditis. The mean age of presentation in CHT was 36.1 ± 13.2 years and 29.5 ± 10.8 years in FLT. CHT presented at a relatively older age as compared to FLT. This was found to be statistically significant (p=0.039, t=2.1). The most common presenting complaint was a painless thyroid swelling. Others were discomfort in the throat, off and on pain, pain with fever etc. The majority of the patients presented with a firm, diffuse thyroid swelling (81.53%) and with nodular swelling in 18.46%.

The main cytomorphologic features seen in HT and its variants are shown in the following table:

| Cytologic features | СНТ | FLT |
|--------------------|------------|------------|
| Lymphocytes | 39 (100%) | 26 (100%) |
| Follicular cells | 39 (100%) | 26 (100%) |
| Hurthle cells | 39 (100%) | 0 |
| Plasma cells | 35 (89.7%) | 20 (76.9%) |
| Giant cells | 21 (53.8%) | 7 (26.9%) |
| Epithelioid cells | 16 (41.0%) | 10 (38.5%) |
| Granuloma | 8 (20.5%) | 2 (7.7%) |
| Fire flares | 2 (5.1%) | 1 (3.8%) |
| Colloid | 23 | 3 |

 Table 1: Table showing cytological features in different types of HT

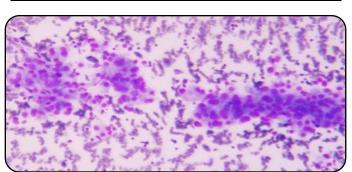

Fig. 1: Aspiration smear of classic Hashimoto's thyroiditis showing Hurthle cells, follicular cells, plasma cell, lymphocytes (Giemsa x100)

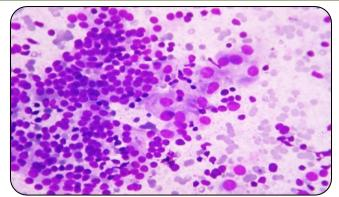

Fig. 2: Aspiration smear showing lymptocytes resembling a reactive lymph node in florid lymphocytic thyroiditis (Giemsax 400)

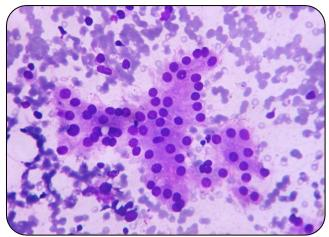

Fig. 3: Aspiration smear showing follicular cells with fire flares (colloid suds) in hashitoxicosis (Giemsa x400)

Thyroid function in Hashimoto's thyroiditis:

we found that maximum number of the patients (27/41.5%) presented in euthyroid state, 25 patients (38.6%) presented in hypothyroid state, 7 (10.8%) in subclinical hypothyroid state and 6 patients (9.2%) in hyperthyroid state. The thyroid function changes seen in variants of HT were analysed and showed the following findings.

| Table-2. Thyroid function in variants of frashimoto's thyroiditis. | | | |
|--|-------------------------------|------------------------------|--|
| Variant of HT | Thyroid function test (TFT) | | |
| | No. of cases with altered TFT | No. of cases with normal TFT | |
| CHT | 28 (71.8%) | 11(28.2%) | |
| FLT | 10 (42.3%) | 16 (61.5%) | |
| $(x^2 = 5.83, p=0.015)$ | | | |

| Table-2: Thyroid function in variants of Hashimoto's | s thyroiditis. |
|--|----------------|
|--|----------------|

The thyroid function changes was associated more with CHT than with FLT which is found to be statistically significant (p value =.015). Majority of patients with CHT presented with alterations in thyroid function test (71.8%) and hypothyroidism is the commonest change seen in these patients (51.3%). Latent hypothyroidism and hyperthyroidism is seen in 10% each. Euthyroid state is seen in 28.2% of CHT. In FLT, majority of patients presented in euthyroid state (61.5%). The remaining cases presented in hypothyroid state (19.2%), latent hypothyroid state (11.5%) and hyperthyroid state (7.7%). The thyroid function changes associated with variants of HT have been found to be statistically significant (p value of 0.015).

The serum Anti thyroid peroxidase autoantibody (Anti-TPO Ab) titre was determined in all the cases and shows the following findings.

| Table 3: Table showing distribution of | | Anti-TPO Ab titre in H | ashimoto's thyroiditis |
|--|--|------------------------|------------------------|
| | | NT C | 0/ |

| Anti TPO Ab | No. of cases | % |
|-----------------------|--------------|--------|
| Positive | 51 | 78.46% |
| Negative | 14 | 21.54% |
| Total no. of cases(n) | 65 | 100% |

| Table 4: Table showing Anti-TPO Ab fittee in variants of HT | | | | |
|---|----------------------------|--|--|--|
| Variant of HT | No. of cases | | | |
| | Positive titre (>40 IU/ml) | Negative titre (<u><</u> 40 IU/ml) | | |
| CHT | 34(52.3%) | 5 | | |
| FLT | 17(26.2%) | 9 | | |
| p=0.001(by Fishers Exact Test) | | | | |

Table 1. Table showing Anti-TPO Ab titre in variants of HT

CHT is found to be more commonly associated with positive titre of Anti TPO Ab than FLT. This finding is found to be highly statistically significant with p value of 0.001.

DISCUSSION

This study was done to correlate the cytomorphologic patterns of Hashimoto's thyroiditis (HT) with the thyroid function test and serum level of anti thyroid peroxidase autoantibody (Anti-TPO Ab). The main morphologic variants of HT seen in the study were classic Hashimoto's thyroiditis (60%) and florid lymphocytic thyroiditis (40%) which is similar to Ahmad F et al., [9]. In this study, Hashimoto's thyroiditis was typed as CHT & FLT based on Orell SR and Jayaram G [4]. However, some authors used the Bhatia A et al., [7] cytological grading based on lymphocytic infiltration. CHT corresponds to grade I & II and FLT corresponds to grade III of Bhatia A et al., grading system [7]. In this grading system, the FLT type was found to be in higher than other workers like IHA et al., (22.6%), Shetty A et al., (8.6%) [10], Singh N et al., (22,7%) [11]. These findings may indicate that these variants of HT represent the spectrum of the disease.

As seen in other thyroid lesions, the female predominance of HT have been documented in all the studies carried out so far by other workers. (by Kumar N *et al.*, [12], Jayaram G *et al.*, [3], Bhatia A *et al.*, [7]). This may be attributed to female hormone oestrogen as in other thyroid lesions compounded by chance

exclusion of male patients in the study. Maximum number of the patients (81.5 %) presented with diffuse thyroid swelling which is similar to that of Bhatia A *et al.*, [7], IHA *et al.*, [8], Shetty A *et al.*, [10], Singh N *et al.*, [11] etc.

The mean age of the patients was found to be 33.05 years which is similar with Bhatia A *et al.*, [7] (34.2 years), Singh N *et al.*, [11] (32.75). The most common age group affected is 2^{nd} - 3^{rd} decade in our study which is similar to most of the studies carried out by other workers.

The thyroid function test and anti-TPO level were compared with other studies as shown in the following table. Hormonal alterations was more common in CHT (71.8%) than in FLT (42.3%), statistically significant, p value of 0.015. Maximum cases in our study presented in euthyroid state which is similar with Ahmed F *et al.*, [9] but in other studies maximum number of cases presented in hypothyroid state. This difference may be due to the patients coming for treatment at a later stage.

The serum anti-TPO Ab titre was elevated in 78.46 % of cases which is similar to that of Singh N *et al.*, [11], Praveen K *et al.*, [13] (78.72 %). Association of positive titre of TPO Ab with CHT (52.3%) more than with FLT (26.2%) was found to be statistically significant (p = 0.001) and similar with Gutteridge and Orell [5]. As CHT represents a late stage of disease, high TPOAb titre was noted more than in FLT.

| Authors | Euthyroid (%) | Subclinical Hypothyroid (%) | Hypothyroid (%) | Hyperthyroid (%) | TPO + |
|------------------------------|------------------|--------------------------------|--------------------|---------------------|---------------------|
| Present study | 41.5 | 10.8 | 38.6 | 9.2 | (%) 78.46 |
| IHA et al., [8] | 16.20 | - | 54.80 | 29.0 | 83.87 |
| Ahmad F et al., [9] | 60.34 | - | 37.93 | 1.72 | 83.33 |
| Shetty A <i>et al.,</i> [10] | 18.9 | 39.6 | 34.6 | 7 | 95.2 |
| Thomas T <i>et al.,</i> [14] | 32.8 | - | 45.8 | 21.4 | 92.3 |
| Singh N <i>et al.</i> , [11] | 37.3 | 19.3 | 38 | 5.3 | 79.3 |

 Table 5: Comparision of thyroid function and anti-TPO in various studies

CONCLUSION

The pattern of Hashimoto's thyroiditis seen in our state is similar with the pattern seen in other parts of India and the world as a whole with few differences. Cytology alone is diagnostic in 91.3% of cases when thyroid auto antibody titre is undetectable and is undetectable and ultrasonographic findings are only suggestive. The variants of HT correlated well with the thyroid function test and serum anti TPO Ab titre. Any patient presenting with a painless, diffuse thyroid swelling irrespective of age and sex should be subjected to FNAC to rule out HT and any associated lesion. Further larger studies need to be taken up in this part of

© 2021 Scholars Journal of Applied Medical Sciences | Published by SAS Publishers, India 1937

the country for understanding this puzzling disease. This will also help in proper management of the patients and will also reduce unwarranted surgical interventions.

REFERENCES

- Maitra A. The Endocrine system. In: Kumar V, Abbas AK, Aster JC, editors. Robbins and Cotran pathologic basis of disease. 9th ed. India: Elsevier; 2015. p. 1086-88.
- Marwaha RK, Garg MK, Nijhavan VS, Dham DN, Dubey R, Amberdar V, et al. Prevalence of chronic lymphocytic thyroiditis in adolescent girls. J Assoc Physicians 1998 Jul; 46(7):606-8.
- 3. Jayaram G, Marwaha RK, Gupta RK, Sharma SK. Cytomorphologic aspects of thyroiditis: a study of 51 cases with functional, immunologic and ultrasonographic data. Acta Cytol 1987 Nov-Dec; 3(6):687-9.
- 4. Orell SR, Jayaram G. Thyroid. In: Orell SR, Sterrett GF, editors. Fine needle aspiration cytology. 5th ed. India: Elsevier; 2012. p. 124-8.
- 5. Gutteridge DH, Orell SR. Non-toxic goiter: diagnostic role of aspiration cytology, antibodies and serum thyrotrophin. Clin Endocrinal (Oxf) 1978 Dec; 9(6):505-14.
- Jayaram G, editor. Atlas and textbook of thyroid cytology. 1st ed India: Arya publications; 2006.
- Bhatia A, Rajwanshi A, Dash JR, Mittal RB, Saxena KA. Lymphocytic thyroiditis: is cytological grading significant? a correlation of grades with clinical,

biochemical, ultrasonographic and radionuclide parameter. Cyto journal. 2007 Apr; 4.

- IHA, Bhardwaj A, Kumar R, Acharya S. Cytomorphological Study of Lymphocytic Thyroiditis: A Correlation between Cytological Grade and Biochemical Parameters. JCDR. 2019;13(6):EC05-9.
- Ahmad F, Kumar A, Khatri J, Mittal A, Awasthi S, Dutta S. Cytological Diagnosis of Hashimoto's Thyroiditis Revealing the Increased Frequency than Expected: A Retrospective Study of 750 Thyroid Aspirates. Int J Med Res Prof. 2016; 2(3):143-6.
- Shetty A, Chowdappa V. Cytomorphological Spectrum of Hashimoto's Thyroiditis and Its Correlation with Hormonal Profile and Hematological Parameters. J Cytol. 2019;36:137-41
- Singh N, Kumar S, Negi VS, Siddaraju N. Cytomorphologic Study of Hashimoto's Thyroiditis and Its Serologic Correlation. Acta Cytologica. 2009; 53(5):507-16.
- 12. Kumar N, Ray C, Jain S. Aspiration cytology of Hashimoto's thyroiditis in an endemic area. Cytopathology 2002 Feb; 13(1):31-9.
- Parveen K, Barua AR, Hossain A, Zaman J, Momen A. Value of FNAC in diagnosis of different types of thyroiditis and its comparison with clinical and biochemical findings. Mymen Singh Hed J 2009 Jul; 18(2): 250-54.
- 14. Thomas T, Sreedharan S, Khadilkar UN, Deviprasad D, Kamath MP, Kiran M et al. Clinical, biochemical and cytomorphologic study on Hashimoto's Thyroiditis. Indian J Med Res. 2014; 140:729-735.