Abbreviated Key Title: SAS J Surg ISSN 2454-5104 Journal homepage: <u>https://www.saspublishers.com</u>

Surgery

Scalp Squamous Cell Carcinoma in A 14 Years Old Child: A Case Report

Dr. L. Idelkheir^{1*}, Dr. Lamalla¹, Dr. Z. Alami¹, Dr. O. Aitbenlaassel¹, Dr. I. Zine-Eddine¹, Dr. K. Benlaaguid¹, Dr. M. Marzak¹, Dr. Jihane Rabii¹, Pr. S. Boukind¹, Pr. Ok El Atiqi¹, Pr. Md Laamrani¹, Pr. Y. Benchamkha¹

¹Plastic Surgery and Burns Department, Mohammed VI University Hospital, Marrakech, Morocco

DOI: https://doi.org/10.36347/sasjs.2025.v11i03.009 | **Received:** 04.03.2024 | **Accepted:** 15.04.2024 | **Published:** 07.03.2025

*Corresponding author: Dr. L. Idelkheir

Plastic Surgery and Burns Department, Mohammed VI University Hospital, Marrakech, Morocco

Abstract Case Report

Scalp tumors are typically benign in adults, but malignant forms, such as squamous cell carcinoma, can be severe due to delayed diagnosis and inadequate management. This article presents a rare case of scalp squamous cell carcinoma in a 14-year-old child, developing on a trichilemmal cyst that had been manipulated with traditional products. Surgical excision confirmed clear margins, followed by a skin graft and oncological management without cervical lymph node dissection. This case highlights the rarity of scalp squamous cell carcinoma in children and the importance of early diagnosis and appropriate treatment.

Keywords: Squamous cell carcinoma, scalp, child, trichilemmal cyst, malignant tumor, surgery, radiotherapy, early diagnosis.

Copyright © 2025 The Author(s): This is an open-access article distributed under the terms of the Creative Commons Attribution 4.0 International License (CC BY-NC 4.0) which permits unrestricted use, distribution, and reproduction in any medium for non-commercial use provided the original author and source are credited.

I. INTRODUCTION

Scalp tumors typically occur in adults and are predominantly benign forms. Squamous cell carcinoma is the most predominant malignant tumor [1, 2]. The high mortality of malignant forms could be explained by delayed diagnosis and poor management [3].

II. OBSERVATION

This is a 14-year-old child, a student, with no particular medical history. He presented with a painful nodule near the occiput, which had been manipulated

with traditional products for 1 year and 4 months prior to admission. The evolution showed a progressive increase in the size of the nodule, leading to a biopsy and excision. The histopathological result confirmed a squamous cell carcinoma on a trichilemmal cyst with vascular emboli. Upon general examination, the patient was conscious and well, with no signs of general health deterioration. Locally, there was an ulcerated and budding lesion near the occiput, superficial and mobile in relation to the deep plane. Examination of the lymph nodes revealed bilateral submandibular lymphadenopathies of juxta-centimetric size, without other associated anomalies.

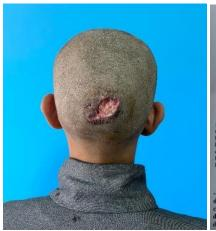



Citation: L. Idelkheir *et al.* Scalp Squamous Cell Carcinoma in A 14 Years Old Child: A Case Report. SAS J Surg, 2025 Mar 11(3): 305-307.

Cervical ultrasound showed infra-centimetric bilateral lymph nodes. A CT scan of the abdomen and pelvis ruled out secondary localization.

A CT-scan of the abdomen and pelvis ruled out secondary localization.

COMPTE RENDU Résultat: Glande thyroïde est de taille normale: LTD: 1.5x1.5x3.6 cm soit un volume de 4.4 cm³. LTG: 1.5x1.2x3.1 cm soit un volume 3 cm³. Elle est de contours réguliers, d'échostructure homogène et normo vascularisée au doppler. Lobes superficiels des glandes parotides et sous maxillaires d'aspect normal. Ganglions cervicaux bilatéraux sous angulomandibulaires, jugulocarotidiens et spinaux de taille infra centimétriques, de forme ovaluire, et à hile graisseux conservé. Au total: Echographie cervicale ne révélant pas d'anomalie notable.

The patient was then scheduled for tumor excision with 1 cm margins on either side, respecting the non-invaded periosteum.

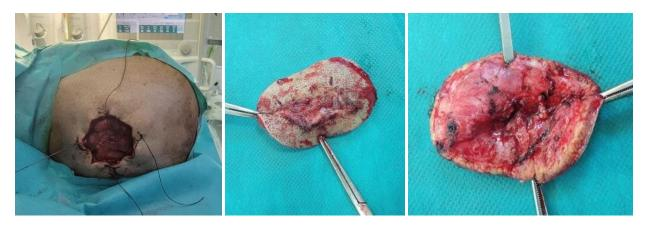

The histopathological result of the operative specimen showed clear margins between 1.3 and 1.6 cm. Subsequently, the child was scheduled for a thin skin

graft to cover the tissue loss and was referred to oncology for radiotherapy without the need for cervical clearance.

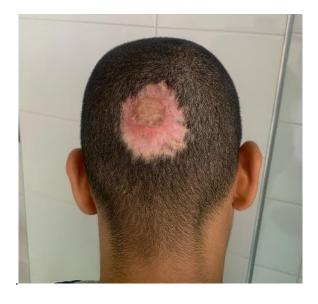

III. DISCUSSION

Squamous cell carcinoma of the scalp in children is a rare but possible condition. Although more common in adults, it can also affect children, usually due to excessive sun exposure or similar risk factors.

The symptoms and treatment of scalp squamous cell carcinoma in children are similar to those observed in adults and depend on the tumor size, location, and stage.

Treatment may include surgery combined with radiotherapy or chemotherapy, followed by regular monitoring. Prevention is also important to reduce the risk of occurrence or recurrence, including sun exposure and monitoring of suspicious lesions [6].

IV. CONCLUSION

Scalp squamous cell carcinoma is seen more commonly in the elderly, but it can occur in children, although rarely. No similar cases were found in the literature, leading to limited discussion and references.

REFERENCES

- 1. Brin, L., Zubair, A. S., & Brewer, J. D. (2014). Optimal management of skin cancer in immunosuppressed patients. *American journal of clinical dermatology*, 15(4), 339-356.
- 2. Yu, S. H., Bordeaux, J. S., & Baron, E. D. (2014). The immune system and skin cancer. *Adv Exp Med Biol*, 810, 182-191.
- 3. Velez, N. F., Karia, P. S., Vartanov, A. R., Davids, M. S., Brown, J. R., & Schmults, C. D. (2014). Association of advanced leukemic stage and skin cancer tumor stage with poor skin cancer outcomes in patients with chronic lymphocytic leukemia. *JAMA dermatology*, 150(3), 280-287.
- 4. Cantwell, M., Hua, T., Pappas, J., & Kipps, T. J. (1997). Acquired CD40-ligand deficiency in chronic lymphocytic leukemia. *Nature medicine*, *3*(9), 984-989.
- 5. Brandt, M. G., & Moore, C. C. (2019). Nonmelanoma skin cancer. *Facial Plast Surg Clin N Am*, 27(1), 1-13.
- 6. Richmond, H. M., Duvic, M., & MacFarlane, D. F. (2010). Primary and metastatic malignant tumors of the scalp: an update. *American journal of clinical dermatology*, *11*, 233-246.