

Strangulated Morgagni Hernia Hiding a Surprise

Azzi Abdenbi^{1*}, Maazour Ossama¹, Soltana Rabie¹, Meqor Ali¹, Jbilou Aymane¹, Aggouri Younes¹, Ait Laalim Said¹

¹Department of Digestive and Oncological Surgery, University Hospital Center, Tangier, Morocco

DOI: <https://doi.org/10.36347/sasjs.2026.v12i06.002>

| Received: 14.03.2025 | Accepted: 16.04.2025 | Published: 05.06.2026

*Corresponding author: Azzi Abdenbi

Department of Digestive and Oncological Surgery, University Hospital Center, Tangier, Morocco

Abstract

Review Article

Morgagni hernia is a rare congenital diaphragmatic hernia, typically diagnosed prenatally or neonatally, but it may occasionally present later in life, in adults, with mild symptoms that can progress to severe complications such as strangulation. We report a rare case of a female patient initially presenting with mild symptoms, such as epigastric pain and mild respiratory discomfort, overlooked until she presented to the emergency department with bowel obstruction. Diagnostic evaluation revealed a strangulated Morgagni hernia containing gastric and colonic contents. Surgical intervention was necessary and revealed an unexpected finding of a gastric tumor invading the transverse colon incarcerated within the diaphragmatic defect. Although the incarcerated structures were viable, this posed a significant therapeutic challenge. The decision was made for en bloc resection with lymph node dissection and diaphragmatic repair by suture. Postoperative recovery was uneventful, with hospital discharge after six days.

Keywords: Morgagni hernia, Strangulated hernia, Gastric tumor, Bowel obstruction.

Copyright © 2026 The Author(s): This is an open-access article distributed under the terms of the Creative Commons Attribution 4.0 International License (CC BY-NC 4.0) which permits unrestricted use, distribution, and reproduction in any medium for non-commercial use provided the original author and source are credited.

INTRODUCTION

Congenital diaphragmatic hernias involve the protrusion of abdominal organs or omental fat into the thoracic cavity through an embryonic defect in one or both diaphragmatic domes. They are typically diagnosed prenatally and rarely in adults.

There are two main types of congenital diaphragmatic hernias: Bochdalek hernia, which is more common and posterolateral, and the Morgagni-Larrey hernia, which is rarer and anterior, representing only 2.6% of all diaphragmatic hernias.

We present an exceptionally rare and interesting case of a gastric tumor revealed by gastrointestinal obstruction due to a strangulated Morgagni hernia.

Patient Information and Clinical Observation

A 67-year-old female patient with no significant medical or surgical history, unaware of any congenital malformation, presented with episodes of exertional dyspnea and retrosternal pain that had been evolving

over five months, for which she never sought medical consultation. The patient was admitted to the emergency department with signs of bowel obstruction, including a 1-day history of inability to pass stools or gas, diffuse abdominal pain, and persistent vomiting without hematemesis or rectal bleeding. Physical examination: The patient was conscious, with vital signs: BP 130/90 mmHg, HR 100 bpm, RR 20 breaths/min, and oxygen saturation 90%. Abdominal examination revealed generalized abdominal distension, diffuse tenderness, and tympanic percussion. Digital rectal examination showed an empty rectal ampulla.

Diagnostic Approach

Laboratory findings: - Hemoglobin: 11 g/dL- WBC: 12,150/mm³- Platelets: 114,000/mm³- Prothrombin time: 77%- CRP: 84 mg/L- Urea: 0.6 g/L- Creatinine: 3 mg/L- Sodium (Na⁺): 142 mmol/L- Potassium (K⁺): 3.3 mmol/L

Abdominal X-ray: Demonstrated hydro-aeric levels consistent with colonic obstruction.



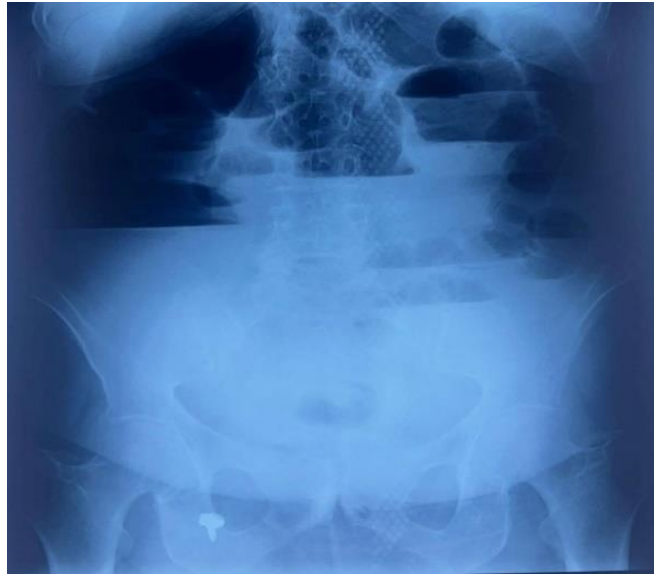

CT Scan: Revealed a diaphragmatic Morgagni hernia containing transverse colon and stomach, signs of colonic distress with pneumatosis intestinalis, and moderate peritoneal effusion



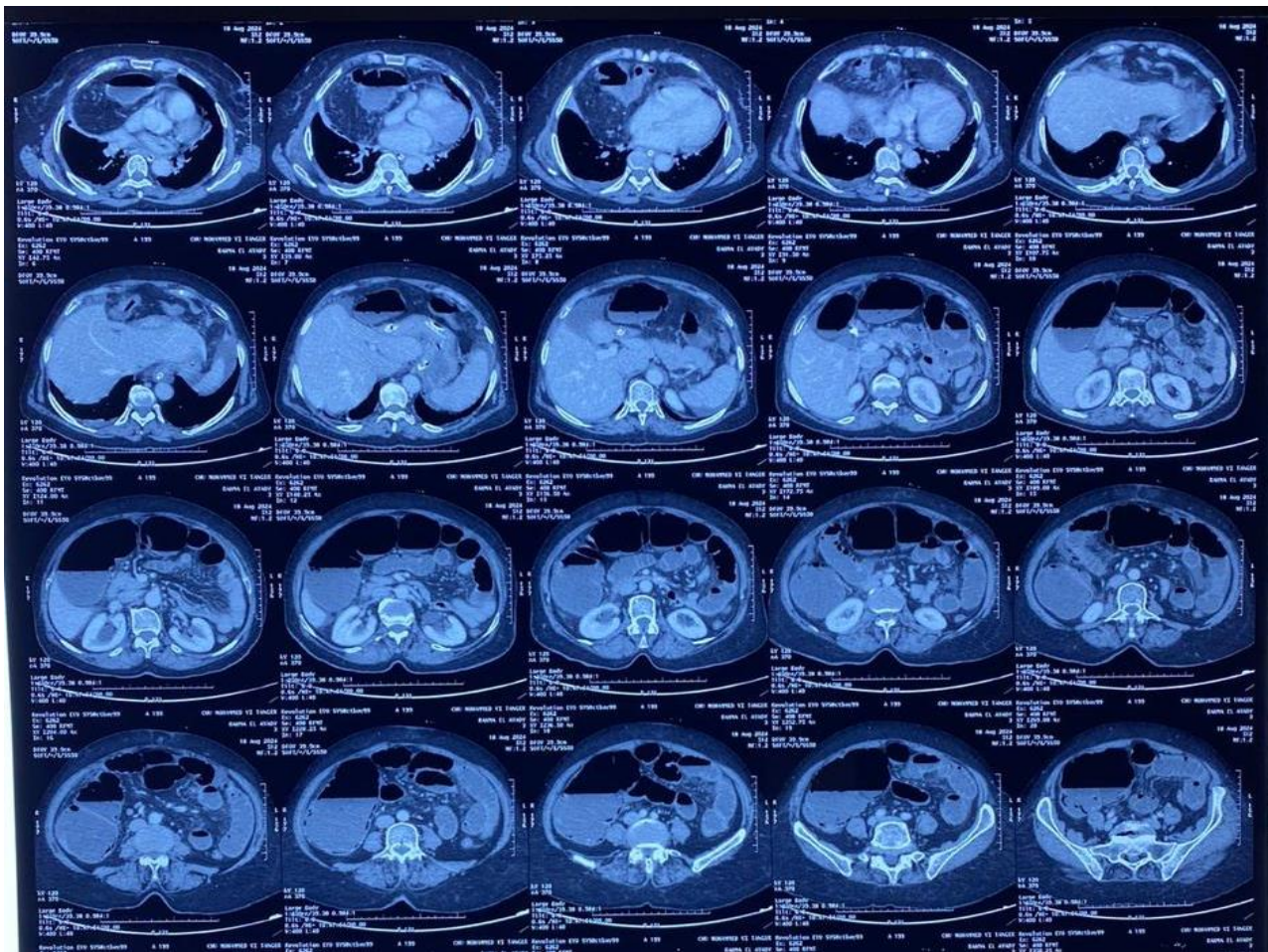

Treatment

The patient underwent stabilization with monitoring, intravenous fluid resuscitation, oxygen therapy, analgesia, antibiotic prophylaxis, and blood preparation. Surgical exploration via midline incision

revealed a strangulated Morgagni diaphragmatic hernia containing gastric, colonic, and omental contents. Upon reduction, an unexpected tumor involving the gastric body and transverse mesocolon was discovered, with viable strangulated bowel segments.



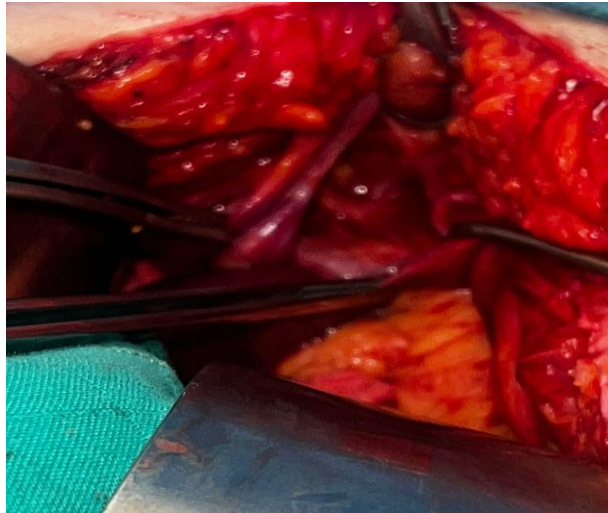

After careful deliberation, a decision was made to treat both conditions simultaneously: - First, an en-bloc resection comprising subtotal gastrectomy, segmental resection of the transverse colon with its mesentery, lymph node dissection (D1.5 gastrectomy),

gastrojejunal anastomosis (Omega loop), and side-to-side colo-colic anastomosis. - Second, diaphragmatic defect closure with interrupted X-shaped Vicryl sutures, without resection of the hernia sac, followed by abdominal drainage placement.



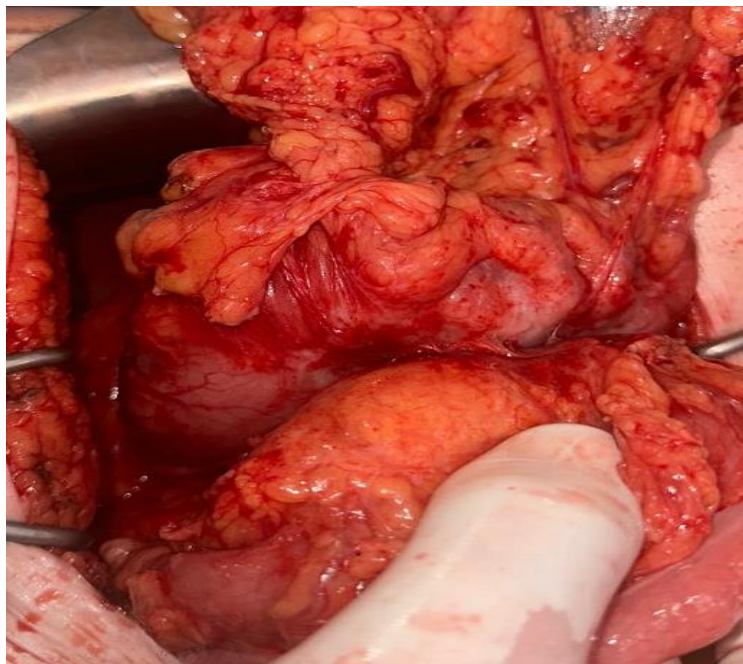

Postoperatively, the patient spent one day in intensive care, then transferred to the surgical ward. Oral feeding resumed on postoperative day 4, and clinical recovery allowed discharge after 6 days.

Follow-up and Results

The patient returned for follow-up one week post-discharge, showing satisfactory clinical improvement. The pathology results confirmed gastric adenocarcinoma invading the transverse colon, with serosal breach and negative results for malignancy in all 18 lymph nodes. The patient was subsequently referred to oncology for chemotherapy.

DISCUSSION

Congenital diaphragmatic hernia is a rare condition resulting from embryonic diaphragm defects, causing abdominal viscera to migrate into the thoracic cavity. Typically diagnosed antenatally or in newborns, it is rarely identified in adults. Adult presentation usually occurs incidentally or with nonspecific symptoms such as respiratory discomfort or epigastric pain, often underestimated until complications arise. The uniqueness of our case lies not only in its rarity as a strangulated gastric but also in the incidental discovery of advanced gastric cancer, unknown even through preoperative imaging. This presented a significant

therapeutic dilemma: whether to treat only the urgent obstruction and subsequently manage the tumor after further investigation or perform immediate oncologic resection.

The courageous decision was to perform a simultaneous oncologic resection and hernia repair, leading to favorable patient outcomes.

CONCLUSION

Morgagni hernia is the rarest form of congenital diaphragmatic hernia, often discovered incidentally in adults through nonspecific symptoms. This case emphasizes the importance of early clinical and diagnostic investigations to prevent severe complications. Additionally, clinicians must remain vigilant, as a Morgagni hernia may conceal other significant pathologies such as cancer.

REFERENCES

1. Praveen Kumar Chandrasekharan, Munmun Rawat. Congenital Diaphragmatic hernia - a review. *Matern Health Neonatol Perinatol*. 2017 Mar 11;3:6. PubMed
2. Emmanuel Sapin. Malformations congénitales de la paroi abdominale de diagnostic anténatal. Monographie du collège national de chirurgie pédiatrique viscérale XXIXe séminaire de chirurgie pédiatrique viscérale. Editeur Sauramps Médical ; 12/2010.
3. Collège de la Haute Autorité de santé. Hernie diaphragmatique congénitale Protocole national de diagnostic et de soins pour les maladies rares. HAS / Service des bonnes pratiques professionnelles / octobre 2012
4. Kukcuolu I, Eroglu A, Karaoglanlu N, Pinar Polat, Ahmet Balik A, Celal Tekinbas. Diagnosis and surgical treatment of Morgagni hernia: report of three cases. *Surg Today*. 2003;33(7):525-528. Google Scholar
5. Murat Kemal Cigdem, Abdurrahman Onen, Selcuk Otcu, Hanifi Okur. Late presentation of bochdalek-type congenital diaphragmatic hernia in children: a 23-year experience at a single center. *Surg Today*. 2007;37(8): 642-5. PubMed
6. Horton JD, Hofmann LJ, Hetz SP. Presentation and management of Morgagni hernias in adults: a review of 298 cases. *Surg Endosc*. 2008 Jun;22(6):1413-20. PubMed | Google Scholar
7. Coste C, Jouvencel P, Debuch C, Argote C, Lavrand F, Feghali H *et al*. Les hernies diaphragmatiques congénitales de révélation tardive : difficultés diagnostiques. *Arch Pédiatrie*. 1^{er} Août 2004;11(8):929-31. Google Scholar
8. Faik M, Halhal A, Oudanane M, Baroudi S, Tounsi A. Hernie Retro-xosto-xiphoidienne de revelation tres tardive. *Médecine du Maghreb*. 1996. n°58. Google Scholar
9. Kherbouche S. Hernie diaphragmatique congénitale (à propos de 07 cas). Université Sidi Mohamed Ben Abdellah, Faculté de Médecine et de Pharmacie, Fès, 20.