## Scholars Academic Journal of Biosciences (SAJB)

Sch. Acad. J. Biosci., 2016; 4(12):1128-1131

©Scholars Academic and Scientific Publisher (An International Publisher for Academic and Scientific Resources) www.saspublishers.com

ISSN 2321-6883 (Online) ISSN 2347-9515 (Print)

DOI: 10.36347/sajb.2016.v04i12.012

Original Research Article

# Extensive Intraductal Component (EIC) Positive Carcinoma of Breast-Four Years' Experience at a Cancer Centre

Dr. Noushad Aryadan<sup>1</sup>, Dr. Sangeetha K Nayanar<sup>1</sup>, Dr. Aswathi Krishnan<sup>1</sup>, Dr. Sithara Aravind<sup>1</sup>, Dr. K.J. Philip<sup>1</sup>, Dr. Adarsh. D<sup>2</sup>, Dr. Joneetha Jones<sup>3</sup>

<sup>1</sup>Department of Oncopathology, <sup>2</sup>Department of Oncosurgery, <sup>3</sup>Department of Radiotherapy Malabar Cancer Centre-Thalassery, Kerala, India

## \*Corresponding author

Dr. Noushad Aryadan

Email: noushadaryadan@gmail.com

**Abstract:** Extensive intraductal component positive carcinoma (EICPC) of breast is a well defined entity. Nevertheless few data exist concerning their characteristics and prognostic behaviour. Our objective was to describe clinicopathological and prognostic features of EICPC. This is a retrospective single centre study. All the 26 patients with a histopathological diagnosis of EICPC listed in our institutional data base during the period of 2013 to 2016 were included in this study. Age of patients ranged from 30 to 67 years with median age of 48 years and 15 patients (58%) were postmenopausal. Most of the cases (69%) were negative for hormone receptor expression (ER, PR) and positive for HER2 (85%). Regarding pathological staging most of the cases were pT1a (58%) and pNo(77%). Invasive component was 10% or less of the total area of tumor in 19 cases (73%). Maximum size of invasive component was 1cm or less for 20 (77%) cases. Surgical margins were free in 24 cases (92%). Mean duration of follow up was 21months and with exception of 1 case, for which we lost follow up, all other cases are under regular follow up and are doing well. **Keywords:** Extensive intraductal component (EIC), Breast carcinoma.

## INTRODUCTION

Carcinoma of the breast is the second most common carcinoma in females in India. It is conventional to subdivide carcinoma of the breast into two main pathologic categories, in situ carcinoma and invasive carcinoma. Ductal Carcinoma in Situ (DCIS) is defined as a proliferation of malignant epithelial cells in parenchymal structures of the breast and is distinguished from invasive carcinoma by the absence of microscopic stromal invasion across the limiting basement membrane. Invasive ductal carcinoma (IDC) is the most common type of malignancy arising from the breast parenchyma, comprising more than 70% of the invasive breast tumors [1]. Examination of invasive carcinoma (IDC) reveals an intraductal component in 50% to 80% of pathologic studies and the assessment of its extent is highly subjective.

Extensive intraductal component positive carinoma (EICPC) is defined as [2]

## Α.

• ≥25% of the area within the invasive carcinoma is ductal carcinoma in situ (DCIS) and

DCIS is also present outside the area of invasive carcinoma

В.

EICPC also include carcinomas in which DCIS is associated with a "small" (approximately 10 mm or less) invasive carcinoma or carcinomas

It has been postulated that in patients with infiltrating ductal breast cancer treated with conservative surgery and radiotherapy, the presence of an extensive intraductal component (EIC) in the initial excision specimen is highly associated with subsequent recurrence. EIC positive carcinomas represent almost 5% of breast cancer, but few data exists concerning their characteristics and prognostic behaviour.

In this study we aim to describe clinicopathological, immunophenotypical hormonal and survival features of EIC positive carcinoma of breast.

## MATERIALS AND METHODS

This is a retrospective single centre study. All patients with a histopathological diagnosis of EIC positive carcinoma of breast listed in our institutional data base during the period of 2013 to 2016 were

included in this study. All the other types of invasive carcinomas with or without in situ component which are not fitting to the definition of EIC positive cancer were excluded.

## OBSERVATIONS AND RESULTS

26 cases of EICPC from 2013 to 2016 were included in the study. Age of patients ranged from 30 to 67 years with median age of 48 years. 15 patients (58%) were postmenopausal. Most common mammogram finding was microcalcification (54%). Majority of the cases were clinical stage T2 (73%) and node negative cN0 (77%).

Table-1: clinical features of EIC positive carcinoma

Clinical features (	n-26)		
Age median, years(min-max)		48.15(30-67)	
Menopausal women		57.7%	
Mammogram	microcalcification	53.8%	
	irregular hypoechoic lesio	n 30.8%	
	irregular spiculation	15.4%	
Clinical stage	cT2	73.1%	
	cT3	23.1%	
	cT1	3.8%	
Clinical node status	cN0	76.9%	
	cN1	23.1%	

23 cases underwent radical surgery while rest 3 underwent conservative surgery. 2 cases received neoadjuvant chemo. The disease was bilateral in one case (synchronus disease). One of the cases was found to be arising from lactating adenoma.

Regarding pathological tumor size 15 cases (58%) were pT1a followed by pT2 (5 cases). 20 (77%) cases were pathologically node negative (pN0).

Invasive component was less than 10% of the total area of the tumor in 24 cases (92%). Maximum size of invasive component was 1cm or less for 20 (77%) cases. In situ component was intermediate to high grade DCIS in almost all cases and solid pattern with comedo type necrosis was the most common pattern observed. Vascular invasion and perineural invasion was seen in one case each.

Table-2: Pathological features of EIC positive carcinoma

Pathological features			Vascular invasion	Absent	25
Pathological tumor size (pT)	pTlmi pTla	2 15(57.7%)		Present	1
	pTlb	2 .	Perineural invasion	Absent	25
	pTlc	2		Present	1
Pathological node status(pN)	pT2 pN0	5 20(76.9%)	Surgical margins	Free of tumor	24
	pNla	3		Involved by the tumor	2
	pN2a	2	Estrogen Receptor(ER)	Positive	8
	pN3a	1		Negative	18
% of invasive component	<5 6-10	19(73%) 5	Progesterone receptor (PR)	Positive	8
	>10	2		Negative	18
% of in situ component	25-50	2	Her2neu	Negative	1
Max. dimension of invasion	>50% 10mm or less	24 24 (92%)		Equivocal	3
Max. Gimension of invasion	>10mm	24 (92 %)		Positive	22

Most of the cases (69%) were negative for hormone receptors expression (ER, PR) and positive for HER2 (85%). Surgical margins were free in 24 cases (92%). Mean duration of follow up was 17 months and

with exception of 1 case, for which we lost follow up, all other cases are under regular follow up and are doing good.

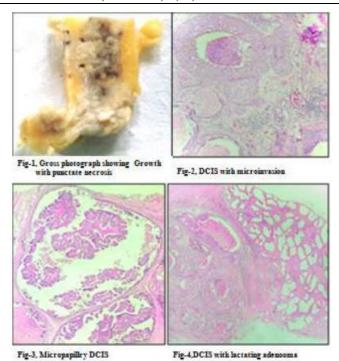

## DISCUSSION

In this study we analyzed 26 cases of EICPC reported from our institution during 2013 to 2016. Median age at diagnosis was 48 years and most of our patients were postmenopausal. This is in contrast to previous studies in which it was found that premenopausal women with invasive breast cancer have a markedly higher rate of tumor with EIC [3].

Most common mammogram finding was microcalcification. Similar results have been reported in previous studies by E.A Healey *et al.* [4].

Majority of our cases were clinically cT2 while pathologically pT1a. This discrepancy is well explained because pathological tumor size is only for invasive component, which was less than 10mm for majority of the cases. Studies have shown that higher tumor stage associated with less pronounced intraductal component.

In situ component was intermediate to high grade DCIS in almost all cases. Though we got all types of intraductal components, solid pattern with comedo type necrosis was the most common pattern observed.

Invasive component was less than 10% of the total area of the tumor and maximum size of invasive component was 1cm or less for majority of cases. That is majority of cases belongs to second part of definition (B) of EICPC.

Lymphnode metastasis was seen only in very few cases. This is as expected because lower the stage

of the disease lesser will be the chance for nodal metastasis and most of our cases were pT1a.

Regarding ER PR and Her2, majority of our cases were ER PR negative and Her2 positive. X Jing *et al.* [5] in their study has shown that there is no major difference in ER positivity between EICPC and other invasive carcinomas. A high concordance of ER PR expression in intraductal and invasive areas was found in our study

It is very difficult to predict patient's prognosis by histological pattern alone because carcinoma of biologically morphologically breast is and The presence of an intraductal heterogeneous. component has been reported to be a very important risk factor for local recurrence after breast conserving therapy. So assessment of marginal intraductal component is crucial in these cases. EIC positive carcinomas are described to be associated with residual islands of intraductal carcinoma in the breast after conservative surgery [6, 7]. The 10-year local recurrence rate was reported to be 33-35% in patients with EIC and 3% to 8% in those without EIC [8-10]. Nevertheless, EIC-positive cancers have been described to be less aggressive, displaying similar rates of contralateral breast cancer and distant metastases than patients with EIC-negative cancers [11, 12]. Surgical margins were tumor free in majority of our cases and with exception of 1 case, for which we lost follow up, all other cases are under regular follow up and are doing good.

## **CONCLUSIONS**

Extensive intraductal component (EIC) positive carcinoma of breast is an uncommon entity with usually low pathological stage, lower rate of lymphnode metastasis, ER, PR negativity and Her2 positivity. Resection margin clearence is always a concern. Prognosis is good if adequate margin clearance is attained during surgery.

## REFERENCES

- Hoda SA, Rosen PP, Brogi E, Koerner FC. Rosen's Diagnosis of Breast Pathology by Needle Core Biopsy. Lippincott Williams & Wilkins; 2016 Dec 19.
- College of American Pathologists (CAP) Protocol for the Examination of Specimens From Patients With Invasive Carcinoma of the Breast. Jan 2016
- 3. Elling D, Vesper AS, Fiedler B, Martin H, Krocker J. Intraductal component in invasive breast cancer: analysis of 250 resected surgical specimens. The Breast. 2001 Oct 31;10(5):405-10.
- 4. Healey EA, Osteen RT, Schnitt SJ, Gelman R, Stomper PC, Connolly JL, Harris JR. Can the clinical and mammographic findings at presentation predict the presence of an extensive intraductal component in early stage breast cancer? International Journal of Radiation Oncology Biology Physics. 1989 Dec 31;17(6):1217-21.
- 5. Jing X, Kakudo K, Murakami M, Nakamura Y, Nakamura M, Yokoi T, OURS S, Sakurai T. Extensive intraductal component (EIC) and estrogen receptor (ER) status in breast cancer. Pathology international. 1998 Jun 1;48(6):440-7.
- Kurtz JM, Jacquemier J, Amalric R, Brandone H, Ayme Y, Hans D, Bressac C, Roth J, Spitalier JM. Risk factors for breast recurrence in premenopausal and postmenopausal patients with ductal cancers treated by conservation therapy. Cancer. 1990 Apr 15:65(8):1867-78.
- Fourquet A, Campana F, Zafrani B, Mosseri V, Vielh P, Durand JC, Vilcoq JR. Prognostic factors of breast recurrence in the conservative management of early breast cancer: a 25-year follow-up. International Journal of Radiation Oncology Biology Physics. 1989 Oct 31;17(4):719-25.
- 8. Van Limbergen E, Van den Bogaert W, van der Schueren E, Rijnders A. Tumor excision and radiotherapy as primary treatment of breast cancer. Analysis of patient and treatment parameters and local control. Radiotherapy and Oncology. 1987 Jan 31:8(1):1-9.
- Yiu CC, Loo WT, Lam CK, Chow LW. Presence of extensive intraductal component in patients undergoing breast conservative surgery predicts presence of residual disease in subsequent

- completion mastectomy. Chinese Medical Journal (English Edition). 2009 Apr 20;122(8):900.
- Krishnan L, Jewell WR, Krishnan EC, Cherian R, Lin F. Breast cancer with extensive intraductal component: treatment with immediate interstitial boost irradiation. Radiology. 1992 Apr;183(1):273-6.
- Veronesi U, Marubini E, Del Vecchio M, Manzari A, Andreola S, Greco M, Luini A, Merson M, Saccozzi R, Rilke F, Salvadori B. Local recurrences and distant metastases after conservative breast cancer treatments: partly independent events. Journal of the National Cancer Institute. 1995 Jan 4;87(1):19-27.
- 12. Touboul E, Buffat L, Belkacémi Y, Lefranc JP, Uzan S, Lhuillier P, Faivre C, Huart J, Lotz JP, Antoine M, Pène F. Local recurrences and distant metastases after breast-conserving surgery and radiation therapy for early breast cancer. International Journal of Radiation Oncology Biology Physics. 1999 Jan 31;43(1):25-38.