SAS Journal of Surgery

Abbreviated Key Title: SAS J Surg ISSN 2454-5104 Journal homepage: <u>https://www.saspublishers.com</u>

Case Report

Cardiovascular Surgery

A Giant Thoracic Aortic Aneurysm Treated by Frozen Elephant Trunk Technique

Ismail Oughebbi^{1*}, Reda Bzikha¹, Mustapha Harandou², Mohamed Messouak²

¹Department of Cardiovascular Surgery, Ghassani Hospital, Fes, Morocco ²Hassan II University Hospital, Faculty of Medicine and Pharmacy of Fez, Sidi Mohammed Ben Abdellah University, Fez, Morocco

DOI: 10.36347/sasjs.2023.v09i03.004

| **Received:** 11.02.2023 | **Accepted:** 16.03.2023 | **Published:** 19.03.2023

*Corresponding author: Ismail Oughebbi

Department of Cardiovascular Surgery, Ghassani Hospital, Fes, Morocco

Abstract

The treatment of complex aortic pathologies involving the ascending aorta, the aortic arch, and the descending aorta continues to be a challenging situation in aortic surgery. The frozen elephant trunk technique has been increasingly used but there still is an ongoing discussion within the surgical community about the optimal indications. We present herein a patient with a complex aortic aneurysm involving all three segments of the thoracic aorta. The device used is a hybrid prosthesis consisting of a proximal woven polyester graft and a distal self-expanding nitinol stent graft, which can be delivered antegrade into the descending aorta.

Keywords: Thoracic aortic aneurysm, frozen elephant trunk technique.

Copyright © 2023 The Author(s): This is an open-access article distributed under the terms of the Creative Commons Attribution 4.0 International License (CC BY-NC 4.0) which permits unrestricted use, distribution, and reproduction in any medium for non-commercial use provided the original author and source are credited.

INTRODUCTION

The surgical management of patients with complex aortic pathologies including the entire thoracic aorta is a challenging situation in aortic surgery. In 1983, Borst [1] described the elephant trunk operation, which facilitated staged surgery on aneurysms involving the aortic arch and the descending aorta. This staged operation has a drawback which is represented by the fact that more than half of the patients did not arrive at the second surgical step, either because they died between the first and the second step or because some patients refused another surgical operation [2, 3]. The frozen elephant trunk (FET) is a newer, hybrid technique combining open and endovascular repair. It is typically performed in a single stage to replace the aortic arch and repair the proximal portion of the descending thoracic aorta.

CASE REPORT

A 45-year-old female patient presenting a giant ascending, arch, and descending aortic aneurysm, 8 years after undergoing mechanical Bentall procedure. This patient had no confirmation of any genetic syndromes. Clinically the patient has chest pain. The echocardiography confirms normal mechanical aortic valve function, and preserved Bentall prosthesis. The computed tomography scan revealed an ascending aortic aneurysm with a maximum diameter of 103mm, an arch aortic aneurysm with a maximum diameter of 97mm, and post isthmus descending aortic aneurysm with a maximum diameter of 56mm. (Figure 1, 2, 3).

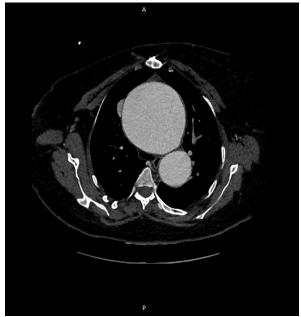

Figure 1: Preoperative thoracic computed tomographic scan, transverse view, (With contrast agent) shows the ascending aortic (maximum diameter of 103mm), and descending aortic aneurysm (Maximum diameter of 56mm).

Citation: Ismail Oughebbi, Reda Bzikha, Mustapha Harandou, Mohamed Messouak. A Giant Thoracic Aortic Aneurysm Treated by Frozen Elephant Trunk Technique. SAS J Surg, 2023 Mar 9(3): 159-161.

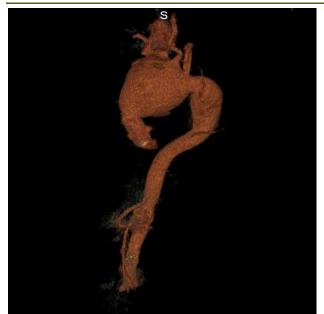

Figure 2: Preoperative computed tomographic scan, sagittal view, (with contrast agent) shows the ascending aortic, arch (maximum diameter of 97mm), and descending aortic aneurysm.

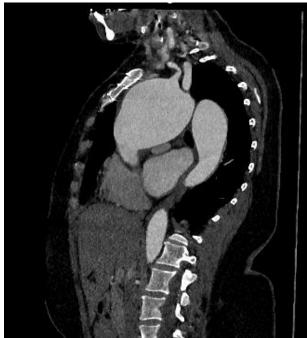

Figure 3: Three-dimensional computed tomographic aortic reconstruction. Shows the giant ascending aortic, arch, and descending aortic aneurysm

Our decision was to proceed a frozen elephant trunk technique using a hybrid prosthesis stent graft. The patient easily weaned from cardiopulmonary bypass and discharged from hospital without sequelae. Postoperative computed tomography scan revealed good result of this procedure (Figure 4, 5).

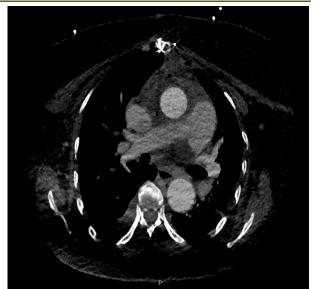

Figure 4: Postoperative thoracic computed tomographic scan, transverse view, (with contrast agent), showing the good result of the procedure of the frozen elephant trunk.

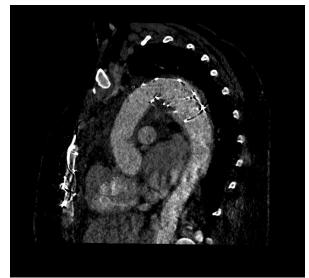

Figure 5: Postoperative computed tomographic scan, sagittal view, (with contrast agent), showing the good result of the procedure of the hybrid prosthesis

DISCUSSION

Giant ascending aortic aneurysms associated with arch and descending aortic aneurysm is rare when it is not associated with any genetic syndrome.

The 2010 ACCF/AHA/AATS/ACR/ASA/SCA /SCAI/SIR/STS/SVM guidelines for the diagnosis and management of patients with Thoracic Aortic Disease, suggest a Class I surgery of the ascending aortic aneurysm (Level of Evidence: C), to avoid dissection, rupture and death for these patients [1]. They suggest also a Class IIa elephant trunk procedure to treat aortic arch and proximal descending thoracic aortic aneurysms (Level of Evidence: B) [4]. The treatment of this complex pathology of the thoracic aorta is simplified by the introduction of a hybrid prosthesis [5].

CONCLUSION

The use of the frozen elephant trunk technique is a feasible and efficient option in the treatment of complex aortic pathologies. These techniques effectively combine surgical and interventional technologies with low perioperative morbidity.

REFERENCES

- Borst, H. G., Walterbusch, G., & Schaps, D. (1983). Extensive Aortic Replacement using "Elephant Trunk" Prosthesis. *Thorac Cardiovasc Surg.*, 31(1), 37–40.
- Shrestha, M., Beckmann, E., Krueger, H., Fleissner, F., Kaufeld, T., Koigeldiyev, N., ... & Martens, A. (2015). The elephant trunk is freezing: the Hannover experience. *The Journal of Thoracic and Cardiovascular Surgery*, *149*(5), 1286-1293. doi: 10.1016/j.jtcvs.2015.01.044.
- Castrovinci, S., Murana, G., De Maat, G. E., Smith, T., Schepens, M. A., Heijmen, R. H., & Morshuis, W. J. (2015). The classic elephant trunk technique for staged thoracic and thoracoabdominal aortic

repair: long-term results. *The Journal of Thoracic and Cardiovascular Surgery*, *149*(2), 416-422. doi: 10.1016/j.jtcvs.2014.09.078.

 Hiratzka, L. F., Bakris, G. L., Beckman, J. A., Bersin, R. M., Carr, V. F., & Casey, D. E. (2010). 2010

ACCF/AHA/AATS/ACR/ASA/SCA/SCAI/SIR/ST S/SVM guidelines for the diagnosis and management of patients with Thoracic Aortic Disease: a report of the American College of Foundation/American Cardiology Heart Association Task Force on Practice Guidelines, American Association for Thoracic Surgery, American College of Radiology, American Stroke Cardiovascular Association. Society of Anesthesiologists, Society for Cardiovascular Angiography and Interventions, Society of Interventional Radiology, Society of Thoracic Surgeons, and Society for Vascular Medicine. Circulation, 121(13), e266-369.

 Di Marco, L., Murana, G., Fiorentino, M., Amodio, C., Mariani, C., Leone, A., ... & Pacini, D. (2019). The frozen elephant trunk surgery: a systematic review analysis. *Indian Journal of Thoracic and Cardiovascular Surgery*, 35(Sppl 2), 118-126.