Sch. J. App. Med. Sci., 2013; 1(6):695-699

©Scholars Academic and Scientific Publisher
(An International Publisher for Academic and Scientific Resources)
www.saspublishers.com
DOI: 10.36347/sjams.2013.v01i06.0010

ISSN 2320-6691 (Online) ISSN 2347-954X (Print)

# Case Report

# **Spectrum of Cholangiocarcinoma**

Katariya Mitesh<sup>1\*</sup>, Athawale Kedar<sup>2</sup>, Lakhkar Dilip<sup>3</sup>

- <sup>1</sup> Resident, Dept of Radiodiagnosis and Imaging, Padmashree Dr. Vithalrao Vikhe Patil Medical College & Hospital, Near Govt. Milk Dairy, Vilad Ghat, Ahmednagar, Maharashtra.
  - <sup>2</sup>Assistant Professor, Dept of Radiodiagnosis and Imaging, Padmashree Dr. Vithalrao Vikhe Patil Medical College & Hospital, Near Govt. Milk Dairy, Vilad Ghat, Ahmednagar, Maharashtra.
- <sup>3</sup>Professor and Head of Department, Dept of Radiodiagnosis and Imaging, Padmashree Dr. Vithalrao Vikhe Patil Medical College & Hospital, Near Govt. Milk Dairy, Vilad Ghat, Ahmednagar, Maharashtra.

## \*Corresponding author

Dr. Katariya Mitesh

Email: mkatariya 1951987@yahoo.com

**Abstract:** We present here 8 cases of cholangiocarcinoma with spectrum of location extending from peripheral, intra hepatic and extra hepatic bile ducts. The tumor can arise from any part of bile duct epithelium i.e. from terminal ductules

to the ampulla of vater and also involve peri biliary glands (intra and extra mural). Cholangiocarcinoma is usually classified as intra hepatic or extra hepatic cholangiocarcinoma. Intrahepatic cholangiocarcinoma is further classified as peri hilar or hilar. Depending upon the locations and size at the time of diagnosis, the clinical and radiological presentation of the tumor vary.

Keywords: Cholangiocarcinoma, intra hepatic, extra hepatic, contrast enhanced CT, MRCP

## INTRODUCTION

Cholangiocarcinoma is an adenocarcinoma type of bile duct epithelium neoplasm. It is the second most common liver cancer after hepatoma. The tumor can arise from any part of bile duct epithelium i.e. from terminal ductules to the ampulla of vater. It may also involve peri biliary glands (intra and extra mural) [1, 2]. Cholangiocarcinoma is usually classified as intra or extra hepatic hepatic cholangiocarcinoma. Intrahepatic cholangiocarcinoma is further classified as peri hilar or hilar [1, 3]. There is association of cholangiocarcinoma with intra hepatic stone disease, choledochal cyst, Caroli disease, clonorchiasis, primary sclerosing cholangitis and inflammatory bowel disease [5]. The tumor is classified as extra hepatic (87-92 %) or intrahepatic (8-13 %) [6]. Depending on the site of origin it presents with wide spectrum of radiologic appearances. The intra hepatic subtype, perihilar is believed to arise peripheral to secondary bifurcation of the left or right hepatic duct and the hilar subtype arises from one of the hepatic ducts or the bifurcation of the common hepatic duct [4].

Peripheral cholangiocarcinoma classically manifests as a large, well-defined hepatic mass with lobulated margins and peripheral rim enhancement at both contrast material—enhanced spiral computed tomography (CT) and dynamic magnetic resonance (MR) imaging [7].

Hilar cholangiocarcinoma typically takes one of three shapes: infiltrative, exophytic, or polypoid. Most extra hepatic cholangiocarcinomas are infiltrative, causing a focal stricture of the bile duct.

# CASE REPORTS CASE 1

A 60 years female patient came with complaints of jaundice and weight loss. CECT of abdomen showed dilated IHBR and proximal CBD due to ill defined mixed density mass in distal CBD. Few metastatic deposits were seen in right lobe of liver.

#### CASE 2

A 55 years male presented with jaundice. CECT of abdomen showed dilated IHBR & hepatic ducts. Hypodense mass was seen in common hepatic duct.

## CASE 3

A 70 years male came with complaints of jaundice and loss of appetite. CECT of abdomen showed dilated IHBR and proximal CBD due to hypodense mass in distal CBD.

## CASE 4

A 64 years female came with complaints of jaundice CECT of abdomen showed dilated IHBR and proximal CBD due to mass in distal CBD near ampulla of vater.

# CASE 5

A 79 years female came with complaints of jaundice and weight loss. CECT of abdomen showed dilated IHBR due to mass in proximal CBD.

## CASE 6

A 64 years male came with complaints of jaundice. CECT of abdomen showed infiltrating mass in peripheral intrahepatic biliary tree with retraction of margins of right lobe of liver.

## **CASE 7**

A 56 years male came with complaints of jaundice& loss of appetite CECT of abdomen showed dilated IHBR and proximal CBD due to mass in distal CBD. **CASE 8** 

A 59 years male patient presented with jaundice. MRCP revealed dilated IHBR and CBD due to abrupt narrowing in midsegment of CBD.

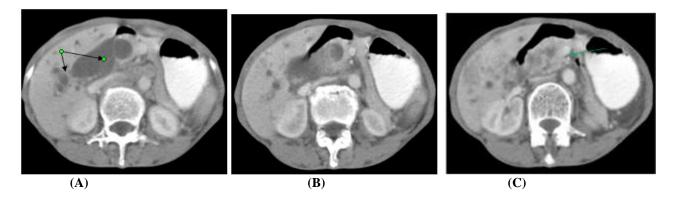

Fig. 1: CASE 1: CECT abdomen image (A) & (B) shows dilated IHBR and proximal CBD (black arrows). Image (C) shows mixed density mass lesion in distal CBD (green arrow).

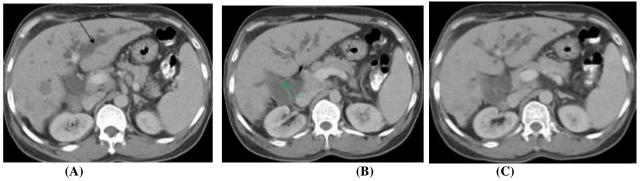

Fig. 2: CASE 2: CECT abdomen image (A) shows dilated IHBR (black arrow). Image (B) shows hypodense mass in common hepatic duct (Green arrow).

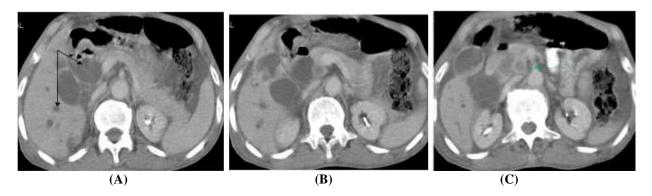

Fig. 3: CASE 3: CECT abdomen image (A) & (B) shows dilated IHBR and proximal CBD (black arrows). Image (C) shows hypodense mass lesion in distal CBD (green arrow).

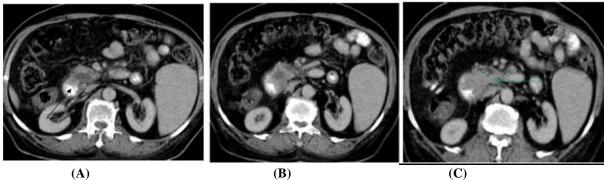

Fig. 4: CASE 4: CECT abdomen image (A), (B) &(C) shows mass in distal CBD (green arrow) near ampulla of vater. Black arrow demonstrates second part of duodenum.

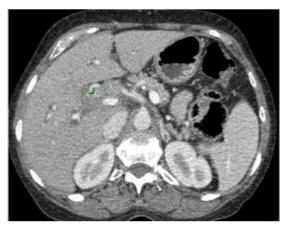

Fig. 5: CASE 5: CECT abdomen image shows mass in proximal CBD (green arrow).

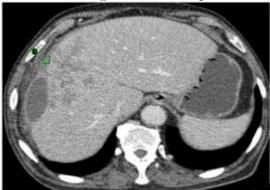

Fig. 6: CASE 6: CECT abdomen image shows infiltrating mass in peripheral intrahepatic biliary tree with retraction of margins of right lobe of liver (green arrow).

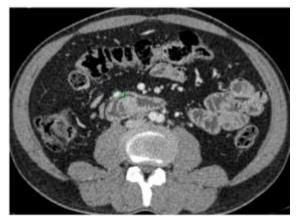

Fig. 7: CASE 7: CECT abdomen image shows hypodense mass in distal CBD (green arrow).

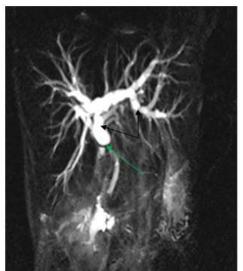

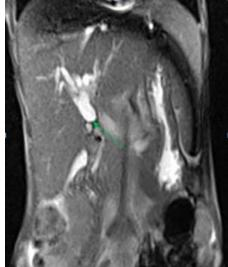

Fig. 8: CASE 8: MRCP revealed dilated IHBR and proximal CBD (black arrows) due to abrupt narrowing in mid segment of CBD (green arrow).

## DISCUSSION

Classification of cholangiocarcinoma is done for understanding of imaging features and giving differential diagnosis. It also helps to understand the progression of disease and planning of surgery. Liver cancer study group of Japan [8] proposed morphological classification and classified cholangiocarcinoma as mass forming, periductal infiltrating and intraductal growth.

Mass forming type presents morphologically as a homogenous mass with irregular margins. The lesion shows irregular peripheral followed by gradual centripetal enhancement. Retraction of liver capsule adjoining the mass is generally seen. Few satellite nodules may be noted. The lesion is associated with dilatation of biliary tree in vicinity of the tumor. Surrounding normal liver parenchyma is compressed and may sometimes give appearance of a peripheral ring [9].Branches of portal vein are often engulfed, but intramural thrombus within the vessel is a rare finding [10-13].

Periductal infiltrating type presents with growth along bile duct without mass formation. It manifests as speculated or branchlike abnormality. Diffuse periductal thickening with enhancing walls is seen as a result of tumor infiltration. Abnormally dilated or narrowed duct and peripheral ductal dilatation is noted as well. This presentation is commonly seen in hilar type of cholangiocarcinoma.

The periductal infiltrating type needs to be differentiated from benign stricture in early stage and from periportal lymphangitic metastasis in late stage. Malignant stricture on CT is long-segment having an irregular margin, asymmetric narrowing of the duct with enhancement. Periductal soft tissue is seen

associated with the stricture along with surrounding enlarged lymph nodes [16, 17].

Intraducta lcholangiocarcinoma has an atypical presentation. The variety of CT appearances are - Diffuse duct dilatation with or without a papillary mass, intraductal polypoid mass within focally dilated duct, intraductal cast like lesion within mildly dilated biliary duct or focal stricture with resultant proximal duct dilatation [14, 15].

#### CONCLUSION

The incidence of cholangiocarcinoma is increasing and it has diverse presentations depending on its type. Hence it is important to characterize the cholangiocarcinoma on basis of imaging findings so as to help in surgical management and predict its extension and prognosis.

## ACKNOWLEDGEMENT

Authors acknowledge the great help received from the scholars whose articles cited and included in references of this manuscript. The authors are also grateful to authors / editors / publishers of all those articles, journals and books from where the literature for this article has been reviewed and discussed. Authors are grateful to editorial board members and team of reviewers who have helped to bring quality to this manuscript.

## REFERENCES

- Nakanuma Y, Minato H, Kida T, Terada T; Pathology of cholangiocellular carcinoma. In Tobe T, Kameda H, Okudaira M, Ohto M, editors; Primary liver cancer in Japan. Tokyo, Japan: Springer-Verlag, 1994: 39-50.
- 2. Callea F, Sergi C, Fabbretti G, Brisigotti M, Cozzutto C, MedicinaD; Precancerous lesions

- of the biliary tree. J Surg Oncol Suppl., 1993; 3:131-133.
- 3. Kim TK, Choi BI, Han JK, Jang HJ, Cho SG, Han MC; Peripheral cholangiocarcinoma of the liver: two-phase spiral CT findings. Radiology, 1997; 204(2): 539-543.
- 4. Liver Cancer Study Group of Japan; The general rules for the clinical and pathological study of primary liver cancer. 4<sup>th</sup> edition, Tokyo, Japan: Kanehara, 2000: 3-23.
- Sherlock S, Dooley J; Disease of the liver and biliary system. 10<sup>th</sup> edition, London, England: Blackwell, 1997: 642-649.
- 6. Nathan H, Pawlik TM; Staging of intrahepatic cholangiocarcinoma. Curr Opin Gastroenterol., 2010; 26(3):269-273.
- Zhang Y, Uchida M, Abe T, Nishimura H, Hayabuchi N, Nakashima Y; Intrahepatic peripheral cholangio carcinoma: comparison of dynamic CT and dynamic MRI. J Comput Assist Tomogr., 1999; 23(5): 670-677.
- 8. Liver Cancer Study Group of Japan; Classification of primary liver cancer. Tokyo, Japan: Kanehara, 1997.
- 9. Wernecke K, Henke L, Vassallo P, von Bassewitz DB, Diederich S, Peters PE et al.; Pathologic explanation for hypoechoic halo seen on sonograms of malignant liver tumors: an in vitro correlative study. AJR Am J Roentgenol., 1992; 159(5): 1011–1016.
- 10. Lim JH; Cholangiocarcinoma: morphologic classification according to growth pattern and

- imaging findings. AJR Am J Roentgenol., 2003; 181(3): 819–827.
- 11. Han JK, Choi BI, Kim AY, An SK, Lee JW, Kim TK et al.; Cholangiocarcinoma: pictorial essay of CT and cholangiographic findings. RadioGraphics, 2002; 22(1): 173–187.
- 12. Ros PR, Buck JL, Goodman ZD, Ros AM, Olmsted WW; Intrahepatic cholangiocarcinoma: radiologic-pathologic correlation. Radiology, 1988; 167(3): 689–693.
- 13. Choi BI, Lee JH, Han MC, Kim SH, Yi JG, Kim CW; Hilarcholangiocarcinoma: comparative study with sonography and CT Radiology, 1989; 172(3): 689–692.
- 14. Lim JH, Park CK; Pathology of cholangiocarcinoma. Abdom Imaging, 2004; 29(5): 540–547.
- 15. Han JK, Lee JM; Intrahepatic intraductal cholangiocarcinoma. Abdom Imaging, 2004; 29(5): 558–564.
- Park MS, Kim TK, Kim KW, Park SW, Lee JK, Kim JS et al.; Differentiation of extrahepatic bile duct cholangiocarcinoma from benign stricture: findings at MRCP versus ERCP. Radiology, 2004; 233(1): 234– 240.
- 17. Patel T; Increasing incidence and mortality of primary intrahepatic cholangiocarcinoma in the United States. Hepatology, 2001; 33(6): 1353–1357.