# **Scholars Journal of Applied Medical Sciences**

Abbreviated Key Title: Sch J App Med Sci ISSN 2347-954X (Print) | ISSN 2320-6691 (Online) Journal homepage: https://saspublishers.com OPEN ACCESS

**Pulmonary Medicine** 

## Pulmonary Hamartoma Mimicking Malignancy in Elderly Male Smoker

Dr. Sejal B. Radia<sup>1</sup>, Dr. Pranay M. Walade<sup>2</sup>, Dr. G. Sravan Kumar<sup>3</sup>, Dr. Nalini Ghanate<sup>4\*</sup>, Dr. Dhanalakshmi<sup>5</sup>, Dr. M. Narender<sup>6</sup>, Dr. Mahboob Khan<sup>7</sup>

<sup>1</sup>Senior Resident, Government General Chest Hospital/OMC, Department of Pulmonary Medicine, Government General Chest Hospital, Allied Hospital of Osmania Medical College, Hyderabad, Telangana, India

<sup>2</sup>Post Graduate, Government General Chest Hospital/OMC, Department of Pulmonary Medicine, Government General Chest Hospital, Allied Hospital of Osmania Medical College, Hyderabad, Telangana, India

<sup>3</sup>Assistant Professor, Government General Chest Hospital/OMC, Department of Pulmonary Medicine, Government General Chest Hospital, Allied Hospital of Osmania Medical College, Hyderabad, Telangana, India

<sup>4</sup>Assistant Professor, Government General Chest Hospital/OMC, Department of Pulmonary Medicine, Government General Chest Hospital, Allied Hospital of Osmania Medical College, Hyderabad, Telangana, India

<sup>5</sup>Associate Professor, Government General Chest Hospital/OMC, Department of Pulmonary Medicine, Government General Chest Hospital, Allied Hospital of Osmania Medical College, Hyderabad, Telangana, India

<sup>6</sup>Professor, Government General Chest Hospital/OMC, Department of Pulmonary Medicine, Government General Chest Hospital, Allied Hospital of Osmania Medical College, Hyderabad, Telangana, India

<sup>7</sup>Professor & HOD, Government General Chest Hospital/OMC, Department of Pulmonary Medicine, Government General Chest Hospital, Allied Hospital of Osmania Medical College, Hyderabad, Telangana, India

**DOI:** 10.36347/sjams.2022.v10i02.001 | **Received:** 23.12.2021 | **Accepted:** 31.01.2022 | **Published:** 04.02.2022

#### \*Corresponding author: Dr. Nalini Ghanate

Assistant Professor, Government General Chest Hospital/OMC, Department of Pulmonary Medicine, Government General Chest Hospital, Allied Hospital of Osmania Medical College, Hyderabad, Telangana, India

Abstract Case Report

Pulmonary hamartomas are most common benign tumor of the lung, accounting for 6% of all solitary pulmonary nodules. Most of them are discovered incidentally and are rarely symptomatic. We report a rare case of hamartoma presenting with features of bronchogenic carcinoma in elderly smoker.

Keywords: Hamartoma, Bronchogenic carcinoma, malformation, smoker.

Copyright © 2022 The Author(s): This is an open-access article distributed under the terms of the Creative Commons Attribution 4.0 International License (CC BY-NC 4.0) which permits unrestricted use, distribution, and reproduction in any medium for non-commercial use provided the original author and source are credited.

### **INTRODUCTION**

Hamartoma is the most common benign lung tumour [1], it measures usually less than 2cms. They are mostly asymptomatic and incidentally found. It can be parenchymal or endobronchial with an incidence of 0.025%-0.32% [2]. They are tumour like malformation due to abnormal mixing or abnormal development of normal tissue components of organ in which they occur. This abnormality is thought to be the result of variations in the quality, arrangement or degree of differentiation of tissues.

#### CASE REPORT

A 65 year old male, with no associated comorbidities presented with complaint of epigastric pain and left sided diffuse chest pain. Patient was being evaluated for acid-peptic disease and cardiac illness.

He had no complaints of shortness of breath, cough, hemoptysis, fever, chest pain, or wheezing. He had a history of pulmonary Tuberculosis 20 years ago, for which he was adequately treated. He was a smoker with 20 pack years and had loss of appetite. He was advised chest X-ray in view of above history prior to upper GI endoscopy which showed right sided lung lesion and was referred to us for further evaluation.

His Chest x-ray revealed a well-defined, homogenous, rounded opacity in the right mid-zone, not obscuring the right heart border (Figure 1 & 2).

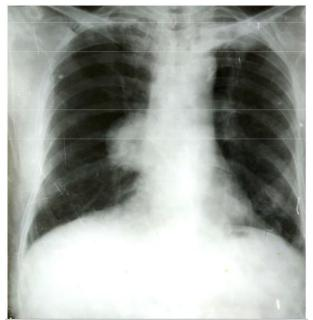

Figure 1: Chest x-ray revealed a well-defined, homogenous, rounded opacity in the right mid-zone

On further interviewing, patient revealed that he was treated for tuberculosis based on chest x-ray and no microbiological confirmation was obtained. Previous records were unavailable.

CT Chest showed bilateral emphysematous changes, bilateral apical pleural thickening with fibrotic

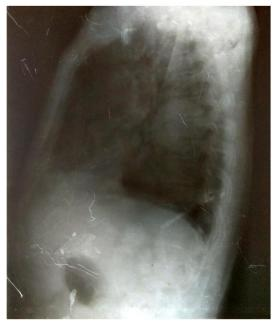

Figure 2

changes ,large thick walled cavity measuring 66x32mm in apicoposterior segment of left upper lobe (maximum wall thickness -13mm), large cystic lesion measuring 51 X 54mm exerting mass effect in superior segment of right lower lobe. Cystic lesion had fluid density with no obvious calcification within (Figure 3 & 4).

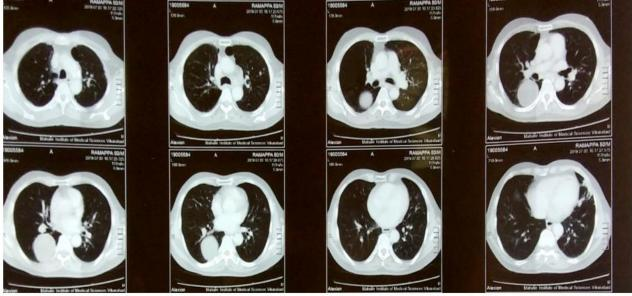

Figure 3: CT scan of chest showed LARGE CYSTIC LESION – 51X54 MM in superior segment of right lower lobe with fluid density without calcification

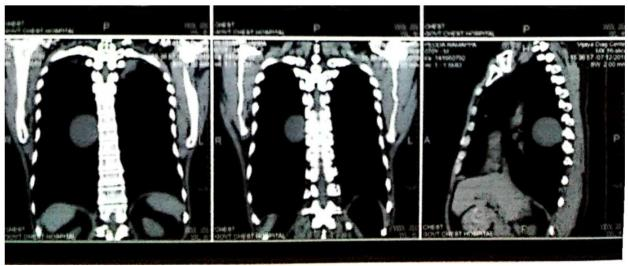

Figure 4: CT Chest showed large cystic lesion measuring in superior segment of right lower lobe

USG chest showed 5x5.5 cm rounded solid hyper-echoic lesion in the right lower lobe. Bronchoscopy revealed no abnormality.

Right postero-lateral thoracotomy was done, and a 5x5 cm rounded mass was excised from the postero- superior segment of right lower lobe. It was found to be lobulated, soft tissue mass, 5cm in diameter, gray-brown in colour with no capsule. Cut section showed nodular surface with areas of dark brown –grey white streaks (Figure 5). Histopathologic examination concluded it to be Pulmonary Hamartoma (Figure 6).

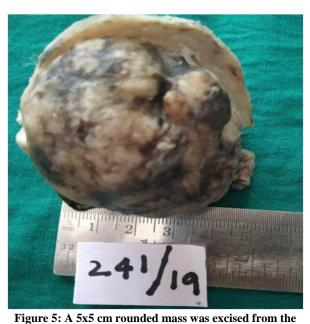

postero- superior segment of right lower lobe

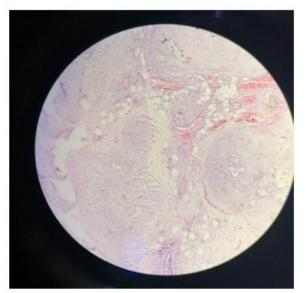

Figure 6: Histopathological examination revealed features suggestive of hamartoma

## **DISCUSSION**

Pulmonary Hamartomas were first described by Albrecht in 1904. Hamartomas also known as mesenchymomas, are composed of a mixture of normal components of lung, that is, bronchial epithelium, cartilage, and mesenchymal connective and fibroblastic tissues [3]. Majority originate in the periphery of lung and are asymptomatic with male preponderance [4]. Very rarely, a hamartoma in lung can present with symptoms such as hemoptysis, cough, or chest pain. Those presenting with the above-mentioned symptoms are either endobronchial (10–20%) or parenchymal (80%) [5]. Parenchymal lesions (80%) range in size from 1 cm to 8 cm in diameter [6] or are so huge that they may have pressure effect on adjacent parenchyma of lung, bronchus, or major vessels.

In present case scenario, elderly smoker who was having chest pain with loss of appetite and well

defined mass lesion on chest x-ray raised a suspicion of bronchogenic carcinoma. Radiologically, Popcorn-like calcification maybe observed in hamartomas [7]. The density of lesion on CT varied which augmented the need for further work-up.

Pulmonary hamartomas have very less malignant potential, and most of them are asymptomatic, but because the differential diagnosis is broad comprising of malignant lesions, accurate diagnosis is of prime importance. And since the hamartomas have a tendency of expansion, recurrence and chance of malignant transformation, surgical resection must be planned. The prognosis is excellent [8].

## **CONCLUSION**

Hamartoma is diagnosed by CT scan, however the final diagnosis can be made based on histopathologic findings only. A solitary pulmonary lesion of more than 2.5 cm or when the possibility of malignancy cannot be excluded, surgical resection is mandatory.

### REFERENCES

1. Amini, B., Huang, S. Y., Tsai, J., Benveniste, M. F., Robledo, H. H., & Lee, E. Y. (2013). Primary lung and large airway neoplasms in children: current imaging evaluation with multidetector

- computed tomography. *Radiologic Clinics*, 51(4), 637-657.
- 2. Hutter, J., Reich-Weinberger, S., Hutarew, G., & Stein, H. J. (2006). Giant pulmonary hamartoma—a rare presentation of a common tumor. *The Annals of thoracic surgery*, 82(2), e5-e7.
- 3. Kim, G. Y., Han, J., Kim, D. H., Kim, J., & Lee, K. S. (2005). Giant cystic chondroid hamartoma. *Journal of Korean medical science*, 20(3), 509-511.
- 4. Gjevre, J. A., Myers, J. L., & Prakash, U. B. (1996, January). Pulmonary hamartomas. In *Mayo Clinic Proceedings* (Vol. 71, No. 1, pp. 14-20). Elsevier.
- Cosio, B. G., Villena, V., Echave-Sustaeta, J., de Miguel, E., Alfaro, J., Hernandez, L., & Sotelo, T. (2002). Endobronchial hamartoma. *Chest*, 122(1), 202-205.
- 6. Ganti, S., Milton, R., Davidson, L., & Anikin, V. (2006). Giant pulmonary hamartoma. *Journal of Cardiothoracic Surgery*, *I*(1), 1-2.
- 7. Borghesi, A., Tironi, A., Benvenuti, M. R., Bertagna, F., De Leonardis, M. C., Pezzotti, S., & Bozzola, G. (2018). Pulmonary hamartoma mimicking a mediastinal cyst-like lesion in a heavy smoker. *Respiratory medicine case reports*, 25, 133-136.
- 8. Guo, W., Zhao, Y. P., Jiang, Y. G., Wang, R. W., & Ma, Z. (2008). Surgical treatment and outcome of pulmonary hamartoma: a retrospective study of 20-year experience. *Journal of Experimental & Clinical Cancer Research*, 27(1), 1-5.