Scholars Journal of Applied Medical Sciences

Abbreviated Key Title: Sch J App Med Sci ISSN 2347-954X (Print) | ISSN 2320-6691 (Online) Journal homepage: <u>https://saspublishers.com</u> OPEN ACCESS

Radiology

Early Pregnancy Ultrasound Assessment of Multiple Pregnancies

Dr. Anjali Gurjar¹, Dr. Akash Chaturvedi^{2*}

¹Consultant Radiologist and Fetal Medicine Specialist ²Resident Radiology

DOI: <u>10.36347/sjams.2023.v11i07.016</u>

| Received: 06.06.2023 | Accepted: 12.07.2023 | Published: 16.07.2023

*Corresponding author: Dr. Akash Chaturvedi Resident Radiology

Abstract

Review Article

As the frequency of multiple pregnancies is increasing, every obstetrician has to know that the correct, accurate, and timely determination of gestational age, chorionicity and amnionicity has significant importance in the management of a multiple pregnancy. Surveillance, complications, outcome, morbidity, and mortality are totally different in a mono-chorionic and a di-chorionic pregnancy. In this study, we will present the sonographic figures that are visualized in the first trimester in a multiple pregnancy and help us define the gestational age, chorionicity and amnionicity. We will classify them into two periods: the early first trimester, including the 10 first weeks of gestation and the late first trimester including the period between the 10th and 14th week of gestation. Finally, we will review some interesting, although infrequent, cases from the literature, showing that pitfalls in the determination of both chorionicity and amnionicity exist and highlighting the importance of being aware of their subsistence.

Keywords: pregnancies, chorionicity and amnionicity, di-chorionic pregnancy, sonographic figures.

Copyright © 2023 The Author(s): This is an open-access article distributed under the terms of the Creative Commons Attribution 4.0 International License (CC BY-NC 4.0) which permits unrestricted use, distribution, and reproduction in any medium for non-commercial use provided the original author and source are credited.

1. INTRODUCTION

It is a well-established fact that multiple pregnancies occur more commonly nowadays than a few decades ago. The progress of reproductive technologies and *in vitro* fertilization has played a major role in this increase. In fact, twins comprise about 3% of all live births in the United States [1].

As we speak about history, the vast majority of multiple pregnancies that occurred in the past were diagnosed during the intrapartum period [2]. Today, as the use of ultrasound has become a routine in daily medical practice, multiple pregnancies are diagnosed in the initial ultrasound scan [3].

Beyond the diagnosis of early multiple pregnancy, ultrasound scan is more than necessary to define chorionicity, amnionicity, and gestational age [4]. In this study, the ultrasound figures that help us determine gestational age, chorionicity, and amnionicity, focused on the 14 first weeks of gestation in multiple pregnancies will be presented to us. We will also focalize the discussion on twin pregnancies, as they comprise >98% of multiple pregnancies and the vast majority of studies today include twin pregnancies [4].

A twin pregnancy can be either dizygotic (twothird of twin pregnancies), in which two different eggs are fertilized by two different sperms, and in this case, the pregnancy is always dichorionic-diamniotic or monozygotic.

A monozygotic pregnancy occurs when an egg is fertilized by one sperm, producing one embryo, which can split any time, more commonly between day 2 and day 13 after fertilization. Chorionicity and amnionicity are differentiated by the timing of embryo splitting.

Table 1: Presents this differentiation and the frequency of each type of a monozygotic pregnancy [3]

Time of embryo splitting (in days)	Chorionicity	Amnionicity	Frequency (%)
2–3	Dichorionic	Diamniotic	30
3–8	Monochorionic	Diamniotic	70
8–13	Monochorionic	Monoamniotic	<1

Citation: Anjali Gurjar & Akash Chaturvedi. Early Pregnancy Ultrasound Assessment of Multiple Pregnancies. Sch J App Med Sci, 2023 Jul 11(7): 1294-1300.

Table 1 how the chorionicity and amnionicity are differentiated by the timing of the embryo splitting in monozygotic twins (Table is modified from Simpson L, 2015 [6]).

2. Defining Gestational Age

The accurate determination of gestational age is critical for pregnancy management as it shows wherever the measurements of the fetus are in line for the estimate gestational age [4].

In addition, a correct pregnancy dating is necessary not only for the appropriate timing for screening and diagnostic testing but also for optimal scheduling of delivery [6]. For women with regular cycles, the date of the last menstrual period is used to estimate gestational age, taking into account the biological variability and correct the cycle length.

For IVF pregnancies, the date of the embryo transfer has been used to define pregnancy dating. The vast majority of authors embraced with multiple pregnancies agree that during the second trimester the evaluation of gestational age is more accurate and it is statistically superior to the second trimester [4].

Moreover, there is an agreement that the parameters and formulas that have been used for dating singleton pregnancies are also accurate for dating multiple pregnancies, since studies in this area include a combination of singleton and multiple pregnancies [7, 8, 9].

In the first trimester—before the 14th week of gestation—crown-rump length (CRL) is the parameter that is used in order to estimate gestational age with 5–7 days of deviation [7, 8, 9]. If there is a doubt about the reliability of the menstrual cycle or if the woman is administrated late for care, a repeat scan in 3–4 weeks can be helpful to determine pregnancy dating [10].

An interesting finding is that if the intertwin discordance in CRL is higher than 10%, the possibility of pregnancy loss, aneuploidy, or congenital anomalies is increased.

In the second trimester, a combination of parameters is used to define pregnancy dating such as abdominal circumference, femur length, and biparietal diameter [8].

3. Defining Chorionicity and Amnionicity

Early and accurate definition of chorionicity and amnionicity has an undeniably determinant role in the management of multiple pregnancies, since chorionicity plays a key role in the appearance of complications: monochorionic-monoamniotic twins present the highest mortality and morbidity. There is no doubt that the continuous surveillance and the timely intervention can optimize the outcome of the pregnancy [4].

The chorionicity and amnionicity is better determined in the first trimester [4]. At this point, we will classify the determination based on gestational age, separated in two periods: the first before the 10th week of gestation and the second that includes the period from week 10 to week 14.

3.1. Before 10 Weeks of Gestation

Three ultrasound findings can help in the detection of chorionicity: These are (1) the number of observable gestational sacs, (2) the number of amniotic sacs within the chorionic cavity, and (3) the number of yolk sacs [4].

3.1.1. Number of Observable Gestational Sacs

The number of the gestational sacs and the number of fetal heartbeats in early multiple pregnancy scan are strongly related with chorionicity: each gestational sac will form a distinct placenta and chorion.

Therefore, visualization of a single gestational sac with two visible heart beats indicates a monochorionic twin pregnancy, while the presentation of two distinctive gestational sacs implies a dichorionic pregnancy (Picture 1).

The number of gestational sacs is the parameter with the highest accuracy to define chorionicity which is extremely close to 100%.

3.1.2. Number of AMNIOTIC SACS within the CHORIONIC CAVITY

Identification of the number of amniotic sacs present in a single gestational sac helps define amnionicity in a monochorionic pregnancy.

Prior to the 10th week of gestation, the amnions grow outward from the embryonic disk and at that age are not big enough to contact each other and create the inter-twin septum [4].

As a result, separate and distinct amnions indicate a di-amniotic twin pregnancy.

The evaluation of the amnion should be done diligently via trans-vaginal ultrasound since the intertwin membrane is extremely thin and it may be invisible via trans-abdominal ultrasound. Even when the separate amnions cannot be visualized via the transvaginal ultrasound, their absence can be confirmed by demonstrating umbilical cord enlargement by using pulsed wave Doppler and identifying two distinct heart rates [3].

In addition, the impossible visualization of the inter-twin membrane may be technical: if the membrane

© 2023 Scholars Journal of Applied Medical Sciences Published by SAS Publishers, India	1295
--	------

is parallel to the ultrasound beam or because the ultrasound gain is low, the membrane may be hard to evaluate. By changing the angle of insonation and increasing gain facilitates visualization this problem can be solved [5].

Another way to confirm amnionicity, wherever there is any doubt about the presence of the inter-twin membrane, is to suggest a small chain of repeat scans [4].

Discontinuity of the membrane and cord enlargement is visualized on the ultrasound scan. Other facts helping in the identification of the membrane rupture are the location of the fetuses in the same side of the wraped membrane, the equal quantity of amniotic fluid in both sides of the dividing membrane in a pregnancy, which was complicated with TTTS, and of course a previous diagnosis of a monochorionicdiamniotic twin pregnancy [5].

3.1.3. Number of Yolk Sacs

Over the past few years, there is an uncertainty regarding the relation between the number of yolk sacs and amnionicity. If there are two yolk sacs present in the extra-embryonic coelom, the pregnancy will be regarded as diamniotic.

However, a single yolk sac cannot set the definitive diagnosis of a monoamniotic pregnancy. This is well- established since it is known that the differentiation of a yolk sac and an amnion occur very close to each other in time, around 6–8 days after fertilization [5].

If a single yolk sac is detected, a repeat first trimester scan is undertaken, or refer to a tertiary center with advanced experience in multiple pregnancies can be helpful [3, 4].

3.2. 10th-14th week of Gestation

As the pregnancy continues, the ultrasound signs that help in the determination of chorionicity and amnionicity are changing: gestational sacs are now fused and the intertwin membrane is formed. As a result, four other ultrasound figures set the diagnosis of chorionicity and amnionicity. These are: (1) sex discordance, (2) distinct placentas number, (3) intertwin membrane characteristics and (4) chorionic peak sign— $(\lambda' sign.)$

3.2.1. Sex Discordance

If a male and a female foetus are identified in the late first or early second trimester, a dichorionic twin pregnancy is the rule. However, gender discordance is the biggest pitfall for the diagnosis of chronicity. Discordant foetal sex phenotype can be present in mono-chorionic twins, leading to a false diagnosis of dichorionic twins.

If we want to take our example even forward, post-zygotic nondisjunction after the anaphase lag can lead to mosaicism in the monozygotic twins leading to two embryos with a variety of proportion of 45,XO and 46,XY cells. The phenotype of this individual will correspond to the amount of cells having the abnormal karyotype.

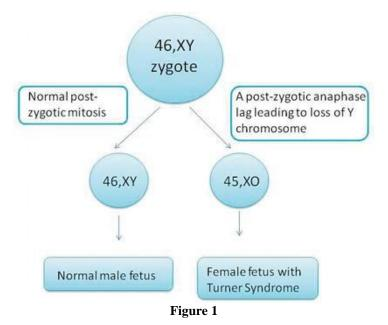

Post zygotic anaphase lag causing sex discordance due to loss of Y chromosome in one of the foetuses

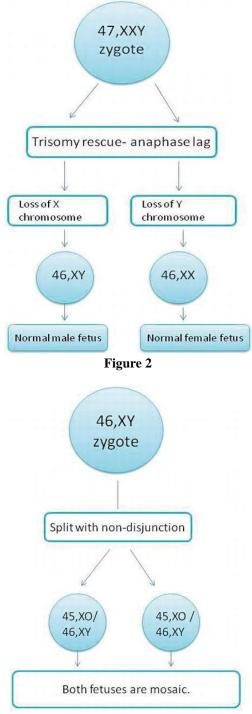

Figure 3: Trisomy rescue

Postzygotic Nondisjunction Leading to both Fetuses with Gonadal Mosaicism

Sex discordance in monozygotic twins can also be caused by a trisomic 47,XXY zygote. A process known as trisomy rescue can lead to either the production of a normal 46,XY male foetus (loss of X chromosome) or a normal 46,XX female foetus (loss of Y chromosome). Hence, this mechanism causes the production of two euploidsfetuses from a trisomic zygote. In addition, confusion might be caused if a 46,XY zygote splits with nondisjunction of the Y chromosome, producing a male foetus with a 47,XYY karyotype and a female foetus with a 45,XO karyotype, Turner syndrome, and female sex phenotype. Anjali Gurjar & Akash Chaturvedi; Sch J App Med Sci, Jul, 2023; 11(7): 1294-1300

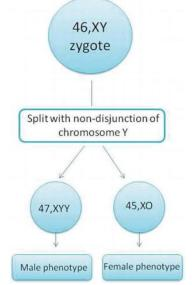

Figure 4: Non-disjunction of chromosome Y

Beyond sex chromosome abnormalities, sex discordance may be the result of epigenetic single gene defects in only one of the monozygotic twins, effecting testis-determining genes such as SOX9 which inhibits the expression of SRY gene [5].

Sex discordance may be caused by malformed genitalia unrelated to chromosomal or genetic disorders. It is well established that a mono-chorionic twin pregnancy is complicated frequently with selective growth restriction, and hypospadias is a known complication of IUGR.

As a result, blood chimerism of two populations of blood cells will be present in both fetuses. This mechanism is present more frequently in pregnancies carried out from ART because of the disruption of the zonapellucida and spatial proximity of multiple embryos.

Dizygotic twins forming a mono-chorionic placenta have significant importance because these twins are genetically and phenotypically normal and they have to be distinguished from the pathological sex discordance [5].

3.2.2. Number of Distinct Placentas

It is logical that the visualization of two separate placental masses confirms di-chorionicity as a single placenta identifies mono-chorionicity [4]. Careful ultrasound evaluation has to be done in order to define the presence of a single placenta or two placentas in abutment.

As the pattern above, mono-chorionic twins may form a bipartite placenta. This sonographic finding is visible in 3% of mono-chorionic twin pregnancies. As a result, two separated placental masses are present with two nearly equal-sized placental lobes, which can be totally separated or connected by chorionlaeve.

Thus, this leads to the conclusion that if an ostensibly di-chorionic pregnancy is complicated with TTTS, the diagnosis of a mono-chorionic pregnancy with bipartite placenta has to be considered [4].

3.2.3. Inter-Twin Membrane Characteristics

The inter-twin membrane of a di-chorionic pregnancy comprises three layers of three membranes: amnion- chorion-amnion, as the mono-chorionic pregnancy consists only two layers of amnion. Therefore, inter-twin membrane in a di-chorionic pregnancy is thicker and more echogenic than the intertwin membrane in mono-chorionic pregnancies.

Measuring the thickness of the membrane can help us define chorionicity: a membrane thicker than 2 mm indicates dichorionicity (positive predictive value: 95%), and if the membrane is thinner than 2 mm, the possibility of mono-chorionic pregnancy is about 90% [4].

The inter-twin membrane has to be carefully detected and if it cannot be visualized, a trans-vaginal ultrasound scan has to be performed, to set the definitive diagnosis of mono-amniotic pregnancy [4]. When a single placental mass is visualized and chorionicity is identified as mono-chorionic, evaluation of the inter-twin membrane characteristics is the key to determine amnionicity.

The most significant sonographic figure that demonstrates mono-amniocity is the demonstration of cord enlargement from the placental or umbilical origin and it is identified easier via color Doppler. Other important findings intimating mono-amnionicity are the entanglement of limbs or observation of a limb circumscribing the other, the failure to find the membrane between the two cord insertions in the placenta [4], and the short inter-cord distance [5].

However, inter-twin membrane thickness difference between monochorionic and dichorionic pregnancy decreases during gestation [6]. In addition, the measurement of the thickness of the membrane is not widely accepted since this parameter can be affected by many factors such as the position and the quality of the probe, and as a result, it has poor reproducibility [7].

This septum is not the intertwin membrane and does not include the layer of chorion between the layers of amnion.

3.2.4. The chorionic peak sign—the "λ" sign

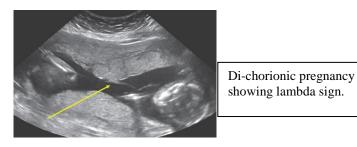

The chorionic peak sign or the " λ " sign supports strongly dichorionicity, with an accuracy of 99% [5]. It shows a projecting zone of tissue which is as echogenic as the placenta; it has a triangular shape in cross-section; and it is wider at the chorionic surface of the placenta, extending into, and tapering to a point within, the inter-twin membrane.

The absence of the " λ " sign or the presence of "T" sign indicates mono-chorionicity. The "T" sign represents the two opposing amnions "standing" at the base of the inter-twin membrane.

The chorionic peak sign is ideally evaluated during the late first trimester or the very early second trimester, as in second trimester, it is more difficult to be visualized and it might be disappeared at 16–20 weeks of gestation, leading to a false negative " λ " sign.

Therefore, the same inter-twin membrane has parts with two layers of amnions and parts with three layers: amnion-chorion-amnion. This situation shows the importance of scanning the whole insertion of the intertwin membrane in early ultrasound assessment of multiple pregnancy.

In some cases and despite the best possible ultrasound assessment, chorionicity is impossible to be defined. In these situations, the pregnancy has to be considered as mono-chorionic. Therefore, surveillance has to be as close as in mono-chorionic pregnancies [5], and this is discussed below.

4. Surveillance

Surveillance in multiple pregnancies has a significant importance, as it plays the major role in the detection of complications that are associated with a high-risk pregnancy, and it is well known that multiple

pregnancy is a classic example of a high-risk pregnancy.

However, the appropriate frequency of the ultrasound assessment in both di-chorionic and monochorionic pregnancies, which provides the best balance between cost and effectiveness, is not be established and worldwide accepted [8].

4.1. Dichorionic Pregnancies

Finberg *et al.*, suggested repeat scans every 4– 6 weeks for non-complicated di-chorionic pregnancies. However, in current daily medical routine, surveillance is closer: follow-up ultrasound assessments are performed every 3–4 weeks [7].

But, if a complication is suspected, and more specifically when CRL, estimated fetal weight or amniotic fluid volume are different between the two foetuses, routine scans have to be repeated every 2 weeks, or within a week.

4.2. Mono-Chorionic Pregnancies

It is a well-established fact that surveillance in mono-chorionic pregnancies has to be closer in relation to a dichorionic pregnancy. Finberg *et al.*, recommended ultrasound monitoring for noncomplicated mono-chorionic twins every 3–4 weeks.

As the pattern mentioned previously, nowadays, routine scans are performed more frequently: they are performed every 2–3 weeks, starting from the gestational age of 16 weeks. Finally, in some cases, surveillance is even closer: a follow-up scan can be repeated every 2 weeks.

The parameters that are necessary to be evaluated in these follow-up scans are estimated fetal weight and fetal biometry, amniotic fluid volume, and Doppler assessment of the umbilical artery.

5. CONCLUSION

There is no doubt that multiple pregnancies are now more frequent than a few years before, due to the spreading of artificial reproductive technologies.

Determination of gestational age, chorionicity, and amnionicity has to be done as soon as possible and ideally in the first trimester of the pregnancy, as the accuracy of the determining sonographic figures is extremely close to 100%, in contrast to the definition in the second trimester whose accuracy is slightly decreased.

Last but not least, timely determination of both chorionicity and amnionicity can optimize the outcome of the pregnancy, as the correct and early intervention or a refer to a tertiary center could be really valuable.

REFERENCES

- Martin, J. A., Hamilton, B. E., & Osterman, M. J. (2012). Three decades of twin births in the United States, 1980-2009. NCHS Data Brief, 80, 1-8.
- Kurtz, G. R., Keating, W. J., & Loftus, J. B. (1995). Twin pregnancy and delivery: Analysis of 500 twin pregnancies. *Obstetrics and Gynecology*, 6, 370-378.
- Glanc, P., Nyberg, D. A., Khati, N. J., Deshmukh, S. P., Dudiak, K. M., Henrichsen, T. L., Poder, L., Shipp, T. D., Simpson, L., Weber, T. M., & Zelop, C. M. (2017). ACR Appropriateness

- Criteria[®] Multiple Gestations. *Journal of American College of Radiology, 14*(11), S476-S489.
- 4. Morin, L., & Lim, K. (2011). Ultrasound in twin pregnancies. *Journal of Obstetrics and Gynaecology Canada*, 33(6), 643-656.
- Lu, J., Cheng, Y. K. Y., Ting, Y. H., Law, K. M., & Leung, T. Y. (2018). Pitfalls in assessing chorioamnionicity: Novel observations and literature review. *American Journal of Obstetrics* and Gynecology, 219(3), 242-254. DOI: 10.1016/j.ajog.2018.02.010
- Simpson, L. (2015). What you need to know when managing twins: 10 key facts. *Obstetrics and Gynecology Clinics of North America*, 42(2), 225-239.
- Kalish, R. B., Thaler, H. T., Chasen, S. T., Gupta, M., Berman, S. J., Rosenwaks, Z., & Chervenak, F. A. (2004). First-and second-trimester ultrasound assessment of gestational age. *American journal of obstetrics and gynecology*, 191(3), 975-978.
- Tunon, K., Eik-Nes, S. H., Grøttum, P., Von Düring, V., & Kahn, J. A. (2000). Gestational age in pregnancies conceived after in vitro fertilization: a comparison between age assessed from oocyte retrieval, crown-rump length and biparietal diameter. *Ultrasound in Obstetrics and Gynecology*, 15(1), 41-46.
- 9. Wisser, J., Dirschedl, P., & Krone, S. (1994). Estimation of gestational age by transvaginalsonographic measurement of greatest embryonic length in dated human embryos. *Ultrasound in Obstetrics & Gynecology*, 4, 457-462.
- 10. Simpson, L. (2013). Ultrasound in Twins: Dichorionic and Monochorionic. Seminars in Perinatology, 37(5), 348-358.