Scholars Journal of Applied Medical Sciences

Abbreviated Key Title: Sch J App Med Sci ISSN 2347-954X (Print) | ISSN 2320-6691 (Online) Journal homepage: <u>https://saspublishers.com</u> **∂** OPEN ACCESS

Otolaryngology

Correlation of Ultrasound Guided (USG) Fine Needle Aspiration Cytology (FNAC) With Postoperative Histopathology in the Diagnosis of Thyroid Swelling

Dr. Md. Mostafijur Rahman^{1*}, Dr. Saad Sultan², Dr. Md. Ariful Islam³, Dr. Abdul Quddus⁴, Kamrul Hasan Tarafder⁵

¹Medical Officer & Assistant Surgeon, Government Republic of Bangladesh, Pabna, Bangladesh
²Senior Consultant, ENT & Head-Neck Cancer Hospital & Institute, Dhaka, Bangladesh
³Indoor Medical Officer, Department of Otolaryngology, Dhaka Medical College & Hospital, Dhaka, Bangladesh
⁴Assistant Register, Department of Otolaryngology, Dhaka Medical College & Hospital, Dhaka, Bangladesh
⁵Professor, Department of Otolaryngology, Bangabandhu Sheikh Mujib Medical University, Dhaka, Bangladesh

DOI: <u>10.36347/sjams.2024.v12i05.005</u>

| Received: 25.12.2023 | Accepted: 31.01.2024 | Published: 08.05.2024

*Corresponding author: Dr. Md. Mostafijur Rahman Medical Officer & Assistant Surgeon, Government Republic of Bangladesh, Pabna, Bangladesh

Abstract

Original Research Article

Background: Thyroid swelling is a common problem in Bangladesh. Early and systematic evaluation of a nodular thyroid swelling is necessary as it is a frequent presentation of thyroid neoplasia. USG Guided Fine needle aspiration cytology (FNAC) is one of the diagnostic tools for early evaluation of thyroid nodules. USG Guided FNAC is considered as a cost-effective, simple, minimally invasive and easily repeatable procedure for preoperative screening in the diagnosis for most of the thyroid lesions. The objective of this study is to determine the sensitivity and specificity of USG Guided fine needle aspiration cytology (FNAC) and compare the efficacy with histopathology in diagnosis of thyroid swellings. *Objective:* To evaluate the sensitivity and specificity of USG Guided fine needle aspiration cytology (FNAC) and histopathology for the diagnosis of thyroid swelling. Method: This Observational Prospective Study was performed in the department of Otolaryngology & Head Neck Surgery, Dhaka Medical College Hospital. Dhaka over 6 month's duration from January 2019-June 2019. Total 50 patients with thyroid swelling was selected after taking informed written consent and fulfilling the inclusion criteria. Smears was taken by standard procedure and then was stained with papanicolaou stain and haematoxylin and eosine stain. The smears was classified into categories like benign, indeterminate, malignant and unsatisfactory. Sensitivity, specificity, positive and negative predictive value and accuracy of USG Guided FNAC was calculated and compared to already available data. Appropriate statistical analysis was done to make comparison between final histopathological findings with initial USG Guided FNAC findings. *Result:* During the study period a total 73 were found eligible for USG Guided FNAC. Most of the patients (52%) were from 20-39 years age group. Among them 67.12% were female and rest (32.87%) were male. In this government hospital 75.34% were from low income group. According to the findings of USG Guided FNAC nearly half (43.83%) of the patient had Multinodular goiter, Followed by colloid goiter (16.43%). Only 18(24.66%) Patients had carcinoma. From histopathological diagnosis, 55 patient had benign lesion and 18 patients had carcinoma. So the efficacy of USG Guided FNAC of diagnostic tool of solitary thyroid nodule where the sensitivity, specificity, PPV, NPV, PLR, NLR of USG Guided FNAC were 94.73%, 100%, 100%, 98.18%, 0 and 0.052 respectively. Conclusion: This study revealed that this minimal invasive procedure USG Guided (FNAC) had the highest level of specificity which is 100%. The hypothesis of the study was that USG Guided FNAC is the most useful preoperative diagnostic tool in thyroid swelling diagnosis. In this study sensitivity of USG Guided FNAC was found to be 94.73%. Thus we can suggest that in maximum cases the diagnosis is accurate.

Keywords: Swelling, USG Guided FNAC, Histopatholgy, Benign, Malignant.

Copyright © 2024 The Author(s): This is an open-access article distributed under the terms of the Creative Commons Attribution 4.0 International License (CC BY-NC 4.0) which permits unrestricted use, distribution, and reproduction in any medium for non-commercial use provided the original author and source are credited.

INTRODUCTION

Thyroid Swelling is defined as any kind of abnormal growth that causes mass in thyroid, [1] which is more common in aged women, people with iodine deficiency, people with radiation contact and in the people with family history of thyroid disease [2]. Diet containing goitrogenic material also increases the risk of formation of thyroid Swelling [3].

Prevalence of thyroid Swelling is 4% to 7% of the adult population [4]. However fewer than 5% of adult thyroid Swellings are malignant [5].

Citation: Md. Mostafijur Rahman, Saad Sultan, Ariful Islam, Abdul Quddus Shohas, Kamrul Hasan Tarafder. Correlation of Ultrasound Guided (USG) Fine Needle Aspiration Cytology (FNAC) With Postoperative Histopathology in the Diagnosis of Thyroid Swelling. Sch J App Med Sci, 2024 May 12(5): 531-538.

The highest prevalence of thyroid Swelling in Bangladesh is in the district of Jamalpur & Rangpur; the range varies from 21-30% [6] Nodular thyroid disease is more prevalent than diffuse goiter. In s report from thyroid clinic, BSMMU, Dhaka, 32.67% of all thyroid patients had solitary Swellings [6].

The usual presentation of thyroid disease is swelling, pressure symptoms or signs of toxicity [7]. In presence of malignancy and invasion to neighbouring organs like trachea, larynx, oesophagus, recurrent laryngeal nerve, pain symptoms at inferior and anterior neck region cough or dyspnea, dysphasia or odynophagia are found [8].

However fewer than 5% of adult thyroid are malignant [9]. But several clinical criteria might provide a clue to the nature of thyroid Swelling. Solitary Swelling, in general, are more likely to be neoplastic than are multiple Swellings; Swellings in younger patients are more likely to be neoplastic than are those in older patents; Swelling in males are more likely to be neoplastic than are those in families; A history of radiation treatment to the head and neck region is associated with an increased incidence of thyroid malignancy, nodules that take up radioactive iodine in imaging students (hot nodules) are more likely to be benign than malignant.

The vast majority of these Nodules are nonneoplastic lesions or benign neoplastic. It is preferred to operate only on those patients with suspicion of cancer, thereby avoiding unnecessary surgery and possible injury to the recurrent laryngeal nerve, hypoparathyroidism and thyroid hormone dependence in patients with benign thyroid nodule. However the distinction of these benign lesions from a malignant nodule can't be based reliably on the clinical presentation alone [10-12].

Presently available tools to know the nature of thyroid Nodule are thyroid function tests, thyroid antibody titers, isotope scans, ultrasonography and FNAC [13]. USG Guided FNAC is an integral part of selected patient management but comprises only part of overall evaluation [14].

The radio-nucleotide scan and ultrasound examination were used to evaluate thyroid nodule but those were only suggestive of malignancy and not diagnostic. Finally the performance of USG Guided FNAC test with such here needles made the procedure acceptable [15].

USG Guided FNAC has the ability to determine the nature of the lesion preoperatively and is considered as the "gold standard" diagnostic test for the evaluation of thyroid nodule [16,17]. Moreover USG Guided FNAC has some other advantages which are summed up in the acronym SAFE i.e. it is Simple, Accurate, Fast, Economic and indeed safe, performed on an outpatient. This technique has the best safety record for a histopathology diagnosis. In contrast surgical biopsy has potential risks associated with anesthesia and surgery, alone with the additional time required for healing [18].

There are few limitations of this method. It is very difficult to diagnose various types of thyroid pathology with USG Guided FNAC. The problems of interpretation are largely due to the small amount of cellular material available for examination and the loss result of aspiration [19].

For this reason USG Guided FNAC has now became the prime investigation in the assessment of the patient with a thyroid Nodule and is employed routinely. It is capable of providing critical information which is obtainable by any other investigations short of surgical resection. The availability of FNAC has eliminated the requirement for isotope scanning and ultrasonography. There are substantial financial savings. USG Guided FNAC is a minimally invasive procedure for preoperative assessment of patients with a thyroid swelling.

USG Guided FNAC has high sensitivity in picking up malignancy in thyroid and also has high diagnostic accuracy in the evaluation of other thyroid lesions. The present study was aimed to compare USG Guided FNAC with histopathology in thyroid nodule diagnosis.

OBJECTIVE

To evaluate the sensitivity and specificity of USG Guided fine needle aspiration cytology (FNAC) and histopathology for the diagnosis of thyroid nodule.

MATERIALS AND METHODS

This Observational Prospective Study was performed in the department of Otolaryngology & Head Neck Surgery, Dhaka Medical College Hospital. Dhaka over 6 months duration from January 2019-June 2019. Random sampling method was followed. Total 73 patients with thyroid swelling was selected after taking informed written consent and fulfilling the inclusion criteria. Smears was taken by standard procedure and then was stained with papanicolaou stain and haematoxylin and eosine stain. The smears was classified into categories like benign, indeterminate, malignant and unsatisfactory. Sensitivity, specificity, positive and negative predictive value and accuracy of USG Guided FNAC was calculated and compared to already available data. Appropriate statistical analysis was done to make comparison between final histopathological findings with initial USG Guided FNAC findings. After

compilation of data they were arranged and presented in simple ways in tablets, graphs and figures. Data were analyzed with help of SPSS-22 for windows.

Ethical Issues

- Ethical clearance for the study was taken from the institutional Review Board and concerned authority of DMCH.
- Permission for the study was taken from the concerned department from where we have collected our study subjects.
- The entire study subjects were thoroughly about the nature, purpose and implications of the study, as well as entire spectrum of benefits and risks of the study.
- Interests of the subjects were not compromised to safeguard their rights and health.
- All study subjects were assured of adequate treatment of any complication developed in relation to the study purpose.
- Subjects were assured about their confidentiality and freedom to withdrawn them from the study anytime.
- Written consent of all the study were free of duress and without exploiting any weakness of the subjects.

- Pre tested questionnaire will be filled up based on the history given.
- Clinical examination of patient.
- Thyroid profile
- Routine investigations
- Ultrasound of the neck.
- Fine needle aspiration cytology with hypodermic needle of 21-24 gauge in department of Pathology, Dhaka Medical College, Dhaka.
- Indirect laryngoscopy will be done to rule out a symptomatic paralysis of vocal cords & also for medico legal purpose.
- Surgery and collection of specimen will be conducted at the Department of ENT and Head-Neck Surgery, Dhaka Medical College Hospital, Dhaka as per the diagnosis made.
- Histopathology of resected specimen at the Department of Pathology, Dhaka Medical College, Dhaka.
- USG Guided FNAC will be compared with post operative histopathology to determine the accuracy.
- Age sex distribution, symptomatology.

Results

Table- 1 shows that out of 73 patients 28.76 % patients were from 30-39 years age group whereas 23.28 % were from 20-29 years age group. 19 - 65 years with a mean of 35.36 ± 11.86 .

Age group (in years) Frequency (%) < 20 12 (16.43 %) 20-29 17 (23.28 %) 30-39 21 (28.76 %) 40-49 14 (19.17 %) 50-59 5 (6.84 %) ≥ 60 4 (5.47%) $35.36 \pm 11.8\overline{6}$ Mean age (in year) Age range (in years) 19-65

Table-1: Distribution of patients according to age (n=73)

50-59 5(6.84%)

Figure-1: Shows that out of 73 patients 49(67.12%) were female and rest 24(32.87%) were male. The male to female ratio was 1:2.04.

Study Procedure

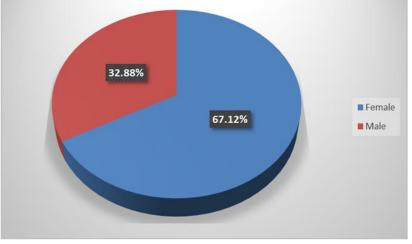

Figure-1: Distribution of patients according to sex (n=73)

Table-2 shows the overall cytology of the sample population. Nearly half (43.83%) of the patients had Multinodular goiter, Followed by colloid goiter

(16.43%). Only 18 patients (24.66%) were diagnosed as carcinoma.

FNAC diagnosis (n=73)	Frequency (%)
Multinodular goiter	32 (43.83%)
Colloid goiter	12 (16.43)
Colloid cyst	2 (2.74%)
Hashimoto's thyroiditis	
With MNG	2 (2.74%)
Without MNG2	2 (2.74%)
Follicular adenoma	5 (6.85%)
Follicular variant of papillary carcinoma	7 (9.59%)
Papillary Carcinoma	11 (15.07%)

Table-3: shows that out of 55 benign finding of USG Guided FNAC only 1 was turned into malignancy

after histopathology, otherwise all results of USG Guided FNAC were accurate as like as histo-diagnosis.

Diagnosis	USG Guided FNAC finding (n=73)	Histopathology diagnosis		
		Benign	Malignant	
Benign	55	54	1	
Malignant	18	00	18	
Total	73	54	19	

Table 4 shows the efficacy of USG Guided FNAC of the diagnostic tool of solitary thyroid nodules where the sensitivity, specificity, PPV, NPV, PLR, NLR of FNAC were 94.73%, 100%, 100%, 98.18%, 0 and 0.052 respectively.

Table-4: Distribution of efficacy of USG Guided FNAC (n=73)	Table-4: Distribution	of efficacy	of USG G	Guided FNAC	(n=73)
---	-----------------------	-------------	----------	-------------	--------

Tuble 4. Distribution of enfeacy of 050 Guided 11(110 (ii=75)				
		Malignancy	Non- malignant	Total
	Malignancy	18	0	18
FNAC		(True positive)	(False positive)	
	Non- malignant	1	54	55
	_	(False negative)	(True negative)	
Total		19	54	73`

Here non-malignant cases includes benign, suspicious etc. True Positive Sensitivity of USG Guided FNAC = $\frac{1100 + 0510 \text{ vc}}{\text{True Positive} + \text{False Negative}} \times 100$ $= \frac{18}{18+1} \times 100$ = 94.73% Specificity of USG Guided FNAC = $\frac{\text{True Negative}}{\text{True Negative} + \text{FalsePositive}} \times 100$ $=\frac{54}{54+0}\times 100$ = 100%True Positive $-\times 100$ Positive predictive value = True Positive + False positive (PPV) of USG Guided FNAC = $\frac{18}{18+0} \times 100$ = 100Negative predictive value $= \frac{\frac{54}{54+1} \times 100}{98.18}$ of (NPV) sensitivity Positive likelihood ratio = $\frac{100 - \text{Specificity}}{400 - \text{Specificity}} = \frac{94.73}{100 - 100} \times 100$ (PLR) of USG Guided FNAC = = 0 100-Sencitvity Negative likelihood ratio = Specificity (NLR) of USG Guided FNAC = $\frac{100-94.73}{100} \times 100$ = 0.052

DISCUSSION

Thyroid swellings are common entities that a thyroid surgeon must evaluate. Swellings are found through physical examination, or incidentally through imaging modalities performed for other reasons. The majority of thyroid swellings are benign, but they warrant surgical excision when they are large enough to be symptomatic or if there is concern for malignancy. Ultrasound is the primary study by which the thyroid gland is imaged.

USG Guided Fine needle aspiration cytology is regarded as the gold standard initial investigation in the diagnosis of thyroid swellings [46]. The technique is safe simple and quick with a low complication rate and helps to select people preoperatively for surgery. Carcinoma of the thyroid is the most common malignancy of endocrine system comprises 0.6% and 1.6% of all cases of malignant neoplasm in men and women respectively.

In the present study, the patients ranged from 19 - 65 years with a mean of 35.36 ± 11.86 years. This age range and mean incidence is slightly lower as compared with previous studies [47]. We found that majority of patients in our study (48%) were in their third to fourth decade of life while in the study by Dorairajan and Jayashree 44% were in the third decade of life [45]. In this study, out of 73 patients 49(67.13%) were female and rest 24(32.87%) were male. The male to female ratio was 1:2.04. Another study by Md. Shafiqul Islam, [6] most of the patients were between 21 to 40 years age group (60%). Mean age 37.70, (SD±10.05) years. Lower limit of age was 18 years and the highest age was 60 years. Twenty six (28.88%) male and sixty four (71.12%) female. Representing Male: Female 1:2.46 [6]. So, the previous study results agreed with our study.

In a similar study at Bihar, USG Guided FNAC was done in 178 patients with thyroid swelling and they found colloid goitre in 75.84% cases, and Thyroiditis in 8.43% cases [48]. whereas in our study multinodular &

colloid goiter was found in 60.265 and 5.5% respectively which is nearly similar to their finding.

In a another study of USG Guided FNAC finding of thyroid swelling in a large study group over 5 years shows that, Malignancy was found only in 128 cases out of 1488 cases, that is 7.8%. In our study we found 24.66% malignancy – which is much higher than their findings.

The sensitivity of USG Guided FNAC in our study was 94.73% while the specificity was 100% as all malignancies reported of USG Guided FNAC were confirmed by final histopathological evaluation. The sensitivity and specificity of USG Guided FNAC were 71.43% and 100% respectively according to Alta villa *et al.*, [49] 78% and 100% respectively according to Alta rikabi *et al.*, [50] 98% and 99% according to Goellner *et al.*, [51].

In previous study, Chin-En Tseng *et al.*, showed sensitivity is 81%, specificity is 98.7%, positive predictive value is 94.4%, negative predictive value is 95%. In our study sensitivity is 94.73%, specificity is 100%, negative predictive value is 98.18% thus the result of that previous study is slightly lower as compared to our study.

In another previous study, Gupta *et al.*, stated that sensitivity specificity, accuracy, false positive rate, false negative rate, positive predictive value, and negative predictive value of USG Guided FNAC to be 80%, 95%, 92%, 5%, 205, 80%, and 95% respectively. But, in our study sensitivity is 94.73%, specificity is 100%, positive predictive value is 100%, negative predictive value is 98.18% thus the result of that previous study is also slightly lower as compared to our study.

In previous study, in the journal of Egyptian national cancer institute Sharma *et al.*, showed sensitivity is 49.5%, specificity is 96% which slightly lower than our study as previously mentioned; positively predictive value is 84,6% which is slightly lower than our study as previously mentioned; negative predictive is 98.6% that is similar to study.

In previous study, Al-Rakabi *et al.*, showed sensitivity is 78.1%, negative predictive value is 93% which slightly lower than our study; specificity and positive predictive value is 100% that is the similar study.

Various Factors contribute to this wide range of sensitivity and specificity. It depends on the adequacy of samples, technique of sample collection, and the experience of the pathologist interpreting the smears, presence of overlapping cytological findings between some benign and malignant thyroid lesions. USG Guided FNAC has an overall accuracy rate of around 90-100% in the detection of thyroid malignancy [52].

Accuracy of USG Guided FNAC was 99% in our study, wherever in various other studies it varied from 79% to 98%, depending on the experience of the person performing USG Guided FNAC and the experience of the cytologist interpreting the cytology findings [49].

CONCLUSION

The study tried to find out the accuracy of USG Guided the Needle Aspiration Cytology (FNAC) in thyroid swelling diagnosis. The study revealed that this minimal invasive procedure had the highest level of specificity which is 100%. The hypothesis of the study was that USG Guided FNAC is the most useful preoperative diagnostic tool in thyroid swelling diagnosis. In this study sensitivity of USG Guided FNAC was found to be 94.73%. Thus we can suggest that in maximum cases the diagnosis is accurate. From the above discussion we can assumed that USG Guided FNAC is the most useful preoperative diagnostic tool for thyroid swelling diagnosis.

References

- 1. Abed, M. F., Rad, F. S., & Abed, P. F. (2013). Determining sonographic and needle aspiration accuracy, in thyroid nodules diagnose in patients. *Bull Env Pharmacol Life Sci*, 2(6), 45-50.
- Agrawal, R., Saxena, M., & Kumar, P. (2015). A study of fine needle aspiration cytology of thyroid lesions with histopathological correlation. *Indian J Pathol Oncol*, 2(2), 277-83.
- 3. Chandrasekaran, M., & Himagirish, R. (2012). Correlation of fine needle aspiration and final histopathology in thyroid disease: a series of 702 patients managed in an endocrine surgical unit. *Online Journal of Otolaryngology*, 2(3), 85.
- El Hennawy, H. M., Zaid, H. A., Mujeeb, I. B., El Kahlout, E. A., & Bedair, E. S. (2013). Accuracy of Fine Needle Aspiration Cytology of Solitary Thyroid Nodules in Tertiary versus Community Hospital. Surgical Science, 4(11), 494.
- Gupta, A., Tan, B. S., Venkatanarasimha, N., Too, C. W., Bakar, R. A., Lo, R., ... & Tay, K. H. (2015, March). Accuracy of Ultrasound (US) Guided Fine Needle Aspiration Cytology (FNAC) of Thyroid Nodules–An Institutional Audit. European Congress of Radiology-ECR 2015.
- Islam, M. S., Siddiquee, B. H., Akhtar, N., Salam, K. S., & Aktaruzzaman, M. (2010). Comparative study of FNAC and histopathology in the diagnosis of thyroid swelling. *Bangladesh Journal of Otorhinolaryngology*, *16*(1), 35-43.
- Nasuti, J. F., Gupta, P. K., & Baloch, Z. W. (2002). Diagnostic value and cost-effectiveness of on-site evaluation of fine-needle aspiration specimens:

review of 5,688 cases. *Diagnostic cytopathology*, 27(1), 1-4.

- Gul, K., Ersoy, R., Dirikoc, A., Korukluoglu, B., Ersoy, P. E., Aydin, R., ... & Cakir, B. (2009). Ultrasonographic evaluation of thyroid nodules: comparison of ultrasonographic, cytological, and histopathological findings. *Endocrine*, *36*, 464-472.
- Mittal, A., Ahmad, F., Dutta, S., Nizammudin, S., Awasthi, S., Kumar, A., & Vyas, P. (2015). Use and accuracy of fine needle aspiration cytology in thyroid lesion: our experience in a tertiary teaching hospital in North India. *International Journal of Scientific Study*, 3(2), 95-100.
- BALOCH, Z. W., SACK, M. J., YU, G. H., LIVOLSI, V. A., & GUPTA, P. K. (1998). Fineneedle aspiration of thyroid: an institutional experience. *Thyroid*, 8(7), 565-569.
- Caraway, N. P., Sneige, N., & Samaan, N. A. (1993). Diagnostic pitfalls in thyroid fine-needle aspiration: a review of 394 cases. *Diagnostic cytopathology*, 9(3), 345-350.
- Gharib, H. (1994, January). Fine-needle aspiration biopsy of thyroid nodules: advantages, limitations, and effect. In *Mayo Clinic Proceedings* (Vol. 69, No. 1, pp. 44-49). Elsevier.
- Zantour, B., Guilhaume, B., Tissier, F., Louvel, A., Jeunemaitre, X., Gimenez-Roqueplo, A. P., & Bertagna, X. (2004). A thyroid nodule revealing a paraganglioma in a patient with a new germline mutation in the succinate dehydrogenase B gene. *European Journal of Endocrinology*, 151(4), 433-438.
- Bhatti, S. U. Z., Malook, M. S. U., Zulqarnain, M. A., & Saeed, A. (2010). Diagnostic accuracy of fine needle aspiration cytology in thyroid nodules. *Pakistan Journal of Medical & Health Sciences*, 4(3), 245-47.
- Taddesse, A., & Yaqub, A. (2011). Clinical, sonographic and cytological evaluation of small versus large thyroid nodules. *JPMA. The Journal of the Pakistan Medical Association*, 61(5), 466-469.
- Ikram, M., Hyder, J., Muzaffar, S., & Hasan, S. H. (1999). Fine Needle Aspiration cytology (FNAC) in the management of thyroid pathology-the Aga Khan University Hospital experience. *Journal of the Pakistan Medical Association*, 49(6), 133.
- 17. Mazzaferri, E. L. (1993). Management of a solitary thyroid nodule. *New England Journal of Medicine*, 328(8), 553-559.
- Ullah, S., Mumtaz, N., & Khan, A. (2004). Role of Fine Needle Aspiration Cytology (FNAC) in the Daignosis of Thyroid Swellings. *Journal of Postgraduate Medical Institute*, 18(2).
- RAZA, S., RAZA, H., SAEED, Z., & Ahmed, M. (2006). FNAC in the management of solitary thyroid nodule. *The Professional Medical Journal*, *13*(04), 596-603.
- Baloch, Z. W., Fleisher, S., LiVolsi, V. A., & Gupta, P. K. (2002). Diagnosis of "follicular neoplasm": a gray zone in thyroid fine-needle aspiration cytology. *Diagnostic cytopathology*, 26(1), 41-44.

- 21. Alonso, N., Lucas, A., Salinas, I., Castella, E., & Sanmartí, A. (2003). Frozen section in a cytological diagnosis of thyroid follicular neoplasm. *The Laryngoscope*, *113*(3), 563-566.
- Castro, M. R., & Gharib, H. (2003). Thyroid fineneedle aspiration biopsy: progress, practice, and pitfalls. *Endocrine practice*, 9(2), 128-136.
- Goldstein, R. E., Netterville, J. L., Burkey, B., & Johnson, J. E. (2002). Implications of follicular neoplasms, atypia, and lesions suspicious for malignancy diagnosed by fine-needle aspiration of thyroid nodules. *Annals of surgery*, 235(5), 656.
- 24. Kumar, A., Bhadouriya, S. K. S., Narain, P., Chauhan, J. P. S., Bharti, B., & Singh, J. (2017). Comparative study of FNAC and histopathology of thyroid swellings, diagnostic accuracy and role in its management. *Int J Otorhinolaryngol Head Neck Surg*, *3*(4), 885-92.
- 25. Arul, P., & Masilamani, S. (2015). A correlative study of solitary thyroid nodules using the bethesda system for reporting thyroid cytopathology. *Journal of Cancer Research and Therapeutics*, 11(3).
- 26. Bhat, M. C., Kaluskar, V. J., Singh, R. R., & Yadav, R. R. Role of FNAC in Thyroid Diseases.
- Amrikachi, M., Ramzy, I., Rubenfeld, S., & Wheeler, T. M. (2001). Accuracy of fine-needle aspiration of thyroid: a review of 6226 cases and correlation with surgical or clinical outcome. *Archives of pathology & laboratory medicine*, 125(4), 484-488.
- Pacini, F., Schlumberger, M., Dralle, H., Elisei, R., Smit, J. W., & Wiersinga, W. (2006). European consensus for the management of patients with differentiated thyroid carcinoma of the follicular epithelium. *European journal of endocrinology*, 154(6), 787-803.
- 29. Wong, C. K., & Wheeler, M. H. (2000). Thyroid nodules: rational management. *World journal of surgery*, *24*, 934-941.
- Papini, E., Guglielmi, R., Bianchini, A., Crescenzi, A., Taccogna, S., Nardi, F., ... & Pacella, C. M. (2002). Risk of malignancy in nonpalpable thyroid nodules: predictive value of ultrasound and color-Doppler features. *The Journal of Clinical Endocrinology & Metabolism*, 87(5), 1941-1946.
- McCartney, C. R., & Stukenborg, G. J. (2008). Decision analysis of discordant thyroid nodule biopsy guideline criteria. *The Journal of Clinical Endocrinology & Metabolism*, 93(8), 3037-3044.
- 32. Moon, W. J., Baek, J. H., Jung, S. L., Kim, D. W., Kim, E. K., Kim, J. Y., ... & Park, S. W. (2011). Ultrasonography and the ultrasound-based management of thyroid nodules: consensus statement and recommendations. *Korean journal of radiology*, 12(1), 1-14.
- Baloch, Z. W., LiVolsi, V. A., Asa, S. L., Rosai, J., Merino, M. J., Randolph, G., ... & Frable, W. J. (2008). Diagnostic terminology and morphologic criteria for cytologic diagnosis of thyroid lesions: a synopsis of the

© 2024 Scholars Journal of Applied Medical Sciences | Published by SAS Publishers, India

National Cancer Institute Thyroid Fine-Needle Aspiration State of the Science Conference. *Diagnostic cytopathology*, *36*(6), 425-437.

- 34. GHARIB, H., GOELLNER, J. R., ZINSMEISTER, A. R., GRANT, C. S., & VAN HEERDEN, J. A. (1984). Fine-needle aspiration biopsy of the thyroid: the problem of suspicious cytologic findings. *Annals* of internal medicine, 101(1), 25-28.
- 35. Gharib, H., & Goellner, J. R. (1993). Fine-needle aspiration biopsy of the thyroid: an appraisal. *Annals of internal medicine*, *118*(4), 282-289.
- Gharib, H., & Goellner, J. R. (1995). Fine-needle aspiration biopsy of thyroid nodules. *Endocrine* practice, 1(6), 410-417.
- Chow, L. S., Gharib, H., Goellner, J. R., & van Heerden, J. A. (2001). Nondiagnostic thyroid fineneedle aspiration cytology: management dilemmas. *Thyroid*, 11(12), 1147-1151.
- Gharib, H., Papini, E., Paschke, R., Duick, D. S., Valcavi, R., Hegedüs, L., ... & AACE/AME/ETA Task Force on Thyroid Nodules. (2010). Associazione Medici Endocrinologi, and European Thyroid Association medical guidelines for clinical practice for the diagnosis and management of thyroid nodules. *Endocr Pract*, 16(Suppl 1), 1-43.
- Koss, L. G., Woyke, S., & Olszewski, W. (1992). Aspiration biopsy: cytologic interpretation and histologic bases. In Aspiration biopsy: cytologic interpretation and histologic bases (pp. xvi-742).
- 40. Pitman, M. B., Abele, J., Ali, S. Z., Duick, D., Elsheikh, T. M., Jeffrey, R. B., ... & Scoutt, L. (2008). Techniques for thyroid FNA: a synopsis of the national cancer institute thyroid fine-needle aspiration state of the science conference. *Diagnostic cytopathology*, 36(6), 407-424.
- Zajdela, A., Maublanc, D., Schlienger, P., & Haye, C. (1986). Cytologic diagnosis of orbital and periorbital palpable tumors using fine-needle sampling without aspiration. *Diagnostic Cytopathology*, 2(1), 17-20.
- Cajulis, R. S., & Sneige, N. (1993). Objective comparison of cellular yield in fine-needle biopsy of lymph nodes with and without aspiration. *Diagnostic cytopathology*, 9(1), 43-45.

- 43. Rizvi, S. A., Husain, M., Khan, S., & Mohsin, M. (2005). A comparative study of fine needle aspiration cytology versus non-aspiration technique in thyroid lesions. *The surgeon*, *3*(4), 273-276.
- 44. Pothier, D. D., & Narula, A. A. (2006). Should we apply suction during fine needle cytology of thyroid lesions? A systematic review and meta-analysis. *The Annals of The Royal College of Surgeons of England*, 88(7), 643-645.
- 45. Demay, R. Chapter 14. The art and science of cytopathology Chicago, IL: American Society of Clinical Pathology. 1995:580.
- 46. Čáp, Ryška, Řehořková, Hovorková, Kerekes, & Pohnětalová. (1999). Sensitivity and specificity of the fine needle aspiration biopsy of the thyroid: clinical point of view. *Clinical endocrinology*, 51(4), 509-515.
- Morgan, J. L., Serpell, J. W., & Cheng, M. S. (2003). Fine-needle aspiration cytology of thyroid nodules: how useful is it?. *ANZ Journal of Surgery*, 73(7), 480-483.
- 48. Sengupta, A., Pal, R., Kar, S., Zaman, F. A., Sengupta, S., & Pal, S. (2011). Fine needle aspiration cytology as the primary diagnostic tool in thyroid enlargement. *Journal of natural science*, *biology, and medicine*, 2(1), 113.
- Altavilla, G., Pascale, M., & Nenci, I. (1990). Fine needle aspiration cytology of thyroid gland diseases. *Acta cytologica*, 34(2), 251-256.
- 50. Al-Rikabi, A. C., Al-Omran, M., Cheema, M., El-Khwsky, F., & Al-Nuaim, A. (1998). Pattern of thyroid lesions and role of fine needle aspiration cytology (FNA) in the management of thyroid enlargement: a retrospective study from a teaching hospital in Riyadh. *Apmis*, 106(7-12), 1069-1074.
- Goellner, J. R., Gharib, H., Grant, C. S., & Johnson, D. A. (1987). Fine needle aspiration cytology of the thyroid, 1980 to 1986. *Acta cytologica*, *31*(5), 587-590.
- 52. MuddeGowda, P. H., Lingegowda, J. B., Hiremath, S. S., Kishanprasad, H. L., Ramaswamy, A. S., & Aravinda, P. ASPIRATION BIOPSY CYTOLOGY OF SOLITARY THYROID NODULE. *National Journal of Basic Medical Sciences*, 150.

© 2024 Scholars Journal of Applied Medical Sciences | Published by SAS Publishers, India