Scholars Journal of Applied Medical Sciences (SJAMS)

Sch. J. App. Med. Sci., 2014; 2(5F):1929-1935

©Scholars Academic and Scientific Publisher (An International Publisher for Academic and Scientific Resources) www.saspublishers.com **DOI:** 10.36347/sjams.2014.v02i05.087

Review Article

ISSN 2320-6691 (Online) ISSN 2347-954X (Print)

An Overview of Diabetes Insipidus in Childhood: Perspectives of Aetiology, Diagnosis and Management

Ali Abdu N Al Haboob¹, Nasir A. M. Al-Jurayyan², MD, Rushaid N.A Al-Jurayyan³, Hessah, M.N. Al Otaibi⁴, Amir M. I. Babiker⁵

¹Assistant Professor and Consultant Pediatric Intensivist, Department of Paediatrics,

²Professor and Consultant Pediatric Endocrinologist, ⁴Consultant Paediatric Endocrinologist, ⁵Assistant Professor and Consultant Endocrinologist, Division of Paediatric Endocrinology,

³Lecturer in Radiology, Department of Radiology and Medical Imaging,

College of Medicine and King Khalid University Hospital (KKUH) King Saud University, Riyadh, Saudi Arabia

*Corresponding author

Dr. Amir Babiker Email: amibabiker@ksu.edu.sa, babikeramir@googlemail.com

Abstract: Pediatric diabetes insipidus is a rare, but serious disease, as it can result in a life-threatening electrolyte and fluid imbalance. An overview of diabetes insipidus in children and infants to highlight the etiology, diagnosis and management, is presented here to familiarize general pediatricians and endocrine trainees who deal with this rare but potentially fatal disorder with its aetiology, diagnosis and management.

Keywords: Pediatrics, Diabetes, insipidus, central, nephrogenic.

INTRODUCTION

Diabetes is a Greek word meaning "siphon". It is derived from the verb diabaine, which means "to stand with legs apart, as in urination, or to go through. Insipidus is a Latin word meaning "without taste". In contrast to diabetes mellitus (DM), which involves the excretion of sweet urine, diabetes insipidus (DI) involves passing urine that is tasteless because of its relatively low sodium content [1]. DI is a rare, but serious disorder, that can be life threatening as it causes fluid imbalance that results in severe dehydration and electrolyte abnormalities [2].

DI is characterized by polydipsia, polyuria, hypernatremia and dehydration [1-5]. There are different types of DI; the most common type is the neurological form, called central diabetes insipidus (CDI), which involves a deficiency of arginine vasopressin (AVP) or also known as antidiuretics hormone (ADH). CDI has several other names in literature. It is also known as pituitary, hypothalamic, neurohypophyseal or neurogenic DI. The second common type of DI is the nephrogenic diabetes insipidus (NDI), which is due to resistance of the renal tubules to ADH. NDI can be primary (idiopathic) or secondary, caused by drugs or chronic disorders, such as renal failure, sickle cell or polycystic kidney diseases [1-16].

PATHOPHYSIOLOGY

Secretion of Arginine vasopressin (ADH) occurs in the posterior pituitary gland and is regulated at the para-ventricular and supra-optic nuclei, which sense the changes in osmolality (Figure 1) [17]. Destruction of para-ventricular and supra-optic nuclei of the posterior pituitary by a tumor or surgery results in decreased ADH secretion and CDI. Alternatively, CDI may be idiopathic or inherited as either autosomal dominant or autosomal recessive trait in the locus 20p13 [18-23].

Arginine vasopressin (ADH) is transported for the hypothalamus through the neural component of the pituitary stalk and stored in the nerve terminals in the posterior pituitary. ADH is usually transported in the blood to receptor sites on the baso-lateral surface of the collecting duct membrane. Activation of the ADH receptor increases cyclic adenosine monophosphate (cAMP) production through a G protein adenylate cyclase coupling, and stimulates protein kinase A; leading to increased recycling of the protein aquaporin in the plasma membrane, which enhances water entry into the cell from the lumen. Absence of ADH receptor does not allow the process to take place, causing inhibition of water intake and polyuria. Alternatively, defective or absent aquaporin impairs the process in the absence of normal arginine vasopressin receptor (AVPR2 or V2 receptor) [24-26].

ND1 arises from a defect or absent receptor site at the cortical collecting duct segment of the nephron (X-linked, vasopressin V2 receptor deficiency of locus Xq28) or of a defective or absent aquaporin, the probe that transport water at the collecting duct (autosomal recessive, locus 12q13, with several mutations being associated with ND1 [28-30]. The Xlinked variety of ND1 accounts for about 90% of such cases [27-29].

Polyuria and polyuria with dilute urine, hypernatremia and dehydrated are the hallmark of DI in infants and children. There are three common conditions that give rise to polydipsia and polyuria in these patients. The commonest is CDI, related to a deficiency of vasopressin, and less common is NDI, including X-linked recessive, autosomal recessive, and autosomal dominant types due to renal resistance to vasopressin. Finally, these symptoms can also occur in some compulsive water-drinking (CWD) patients who demonstrate physiologic inhibition of vasopressin secretion [1-3].

The incidence of DI in general population is 3 in 100,000, with a higher incidence among males (60%) [2]. X-linked NDI is very rare, with AVPR2 gene mutations among males estimated to be 4 in 1,000,000 [2]. The incidence of compulsive water drinker is unknown, but it seems to be that there is a female predisposition (80%) [2]. Although, the CWD commonly presents in the third decade of life, cases have been described in patients from 8-18 years of age [2].

Table 1 - Main etiological causes of polyuria in children

| Increased solute-load like diabetes mellitus |
|--|
| Central (neurogenic) |
| Diabetes Insipidus (vasopressin deficiency) |
| Acquired (more common) |
| Primary tumours or metastesis: germinoma, cranio-pharyngioma, glioma |
| Infectious/infiltrative lesions e.g. histiocytosis |
| Meningitis (encephalitis) |
| Congenital (less common) |
| AVP-NPH gene defect |
| Familial, autosomal dominant, autosomal recessive |
| Congenital anatomic defects |
| Agenesis of corpus callosum |
| Septo-optic-dysplasia |
| Familial pituitary hypoplasia |
| Nephrogenic diabetes insipidus (vasopressin resistant) |
| Acquired –drugs e.g. lithium, amphotericin B, methicillin and rifampin |
| Congenital – renal failure, X-linked, autosomal recessive and dormant |
| Primary polydipsia |
| Psychogenic – compulsive water drinking |
| Dipsogenic – defect thirst mechanism |
| |

Table 2 - Clinical characteristics of patient presenting with central and nephrogenic diabetes insipidus

| | Central diabetes insipidus | Nephrogenic diabetes insipidus | |
|-----------------------|--|--|--|
| Age at presentation | Infancy between 5-6 years rarely adulthood | Antenatal hydramnios, neonatal age, early infancy | |
| Incidence | Rare | Common | |
| Etiology | Often acquired | Mostly acquired | |
| Mode of inheritance | AD/AR | X-linked/AD/AR | |
| Gene | AVPNP11, WFSI | AVPR2 AQD2 | |
| Clinical presentation | Marked thirst | Severe thirst | |
| _ | Growth failure | Failure to thrive | |
| | | Growth failure | |
| | | Mental retardation | |

AD - Autosomal Dominant

AR - Autosomal Recessive

| Drug | Duration of action | Anti-diuretics | Route | | |
|------------------------------|--------------------|--|--|--|--|
| Aqueous Arginine-vasopressin | 5-10 min | Most potent | Intravenous infusion | | |
| Lysine vasopressin | 2-8 hours | 20 times less than Pitressin (Aquous vasopressin) | Subcutaneous | | |
| Desmopressin nasal solution | 8-12 hours | 20 times less than Pitressin | Intranasal | | |
| Desmopressin nasal spray | 8-12 hours | 20 times less than Pitressin | Nasal insufflation | | |
| Desmopressin oral tablets | 8-12 hours | 20 times less than Pitressin | Oral | | |
| Desmopressin parenteral | 8-12 hours | 20 times less than Pitressin | Intravenous, subcutaneous intramuscular | | |
| Vasopressin tannate in oil | 24-72 hours | 20 times less than Pitressin | Intramuscular | | |

Table 3 - Vasopressin and vasopressin analogues

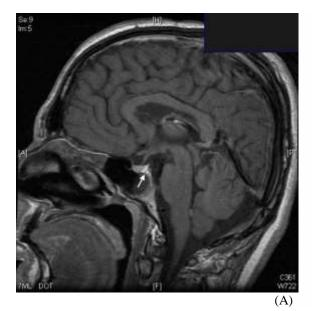

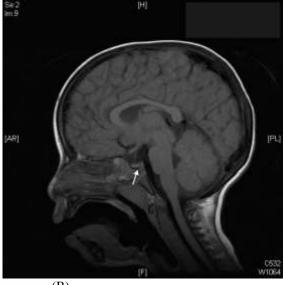



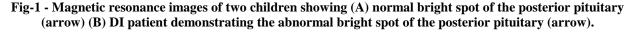

DIAGNOSIS

Diagnosis of DI can be difficult, as the nonspecific symptoms of excessive crying, poor feeding, failure to thrive and irritability, are common in infants. Therefore, high index of suspicion is necessary. In addition to a complete medical history and physical examination, including the child's daily fluid intake, dietary intake, medication and bowel and bladder (voiding) habits, the diagnostic procedure may include: assessing the urine specific gravity of the first morning sample can be helpful. Diluted urine with a relatively high serum sodium concentration and osmolality effectively establish the diagnosis. The serum sodium level may be as high as 170 mmol/L (170 mEq/L), with the serum osmolality greater than 760 mosmol/kg. In doubtful cases, an accurate 24-hour urine collection is important to confirm polyuria in the first place. Serum potassium, and calcium concentrations are important to exclude the possibility of polyuria secondary to hypokalemia or hypercalcaemia; both can interfere with renal concentrating mechanisms [1-3].

The definitive diagnostic study is water deprivation test (WDT), which can be used both to confirm the diagnosis and distinguish between CDI and NDI on the basis of response to vasopressin analogue. The test should be performed by an experienced individual and under close supervision [1-3]. The normal response to dehydration or desmopressin includes urine osmolality greater than 450 mosml/kg, urine to serum osmolality ratio of 1.5 or higher, and an increase in urine to serum osmolality of 1 or more from baseline. A normal response to dehydration would be observed in CWD and to vasopressin analogue in CDI, but not in NDI, which is due to renal tubular unresponsiveness to vasopressin.

However, patients with CWD may have limited ability to concentrate urine and both of CDI and NDI may be partial, therefore a diagnostic confusion may arise between these conditions may arise as all may be capable of producing a similar rise in urine osmolality during WDT [31-33]. The hypertonic saline test offers an alternative approach to WDT in diagnosing DI and differentiating it from other polyuric states such a challenging situation. It is based on defining the relation between serum osmolality and plasma AVP concentrations. The test is well established in adults, with some limitations of reporting experience of its use in children [34,35]. Mohn A et al. from UK reported using this test in five children (11 months to 18 years) who had diagnostic problems [36]. The WDT was equivocal or impractical; and inappropriately low ADH concentration was demonstrated in the presence of an adequate plasma osmolality in 2 patients in their report [36]. The hypertonic saline test was easy to perform, well tolerated by the patients, and was diagnostic in all cases [36]. In this test, continuous Intravenous saline (0.85 mmol/l) are administered at a rate of (0.05 ml/kg/min) through an indwelling catheter for up to a maximum of 3 hours, or until a plasma osmolality of 300 mosmol/kg is achieved and blood samples are taken 30 minutes before and at 30 minute intervals from the start of the test measuring plasma sodium, ADH concentrations, and osmolality as well as urine samples before the start of the test and at 60 minute intervals, where possible, for measurement of urinary sodium and osmolality [36]. Thirst behaviour and blood pressure should also be recorded at 30minute intervals throughout [36].

NDI can be secondary, which is more common, or primary. The acquired form can be secondary to drugs like lithium, amphotericin B, methicillin and rifampin or due to renal disorders. The congenital forms, which are less common but very severe and difficult to treat, are the X-linked, autosomal recessive and autosomal dominant forms (Table 2).

MRI pituitary and hypothalamus is an important tool for the assessment of the cause of CDI, and should always be performed after gadolinium injection, to check for abnormal enhancement within the stalk (Figure 1). The patient should also be well hydrated as the intensity of the posterior pituitary bright signal is inversely related to the degree of hydration. MRI findings have been heterogeneous and the most common feature is the absence of posterior pituitary bright signal in T_1 weighted (contrast-enhancement) images (Figure 1). However, in familial CDI, when evaluated during infancy or early childhood, and chronic hypernatraemia the bright signal may remain

visible [30, 37,38]. The diagnostic value of the size of the adeno-hypophysis and pituitary stalk thickness (PST) are of paramount importance. PST is observed in almost one third of children with CDI and may be the first sign of germinoma (15%) or of stalk infiltration, as in Langerhans-cell histiocytosis (15%). Spontaneous regression of PST has been observed. Changes in the size of PST and in the size of the adenohypophyses are observed during the first 2-3 years and remain unchanged thereafter [39,40].

Renal Ultrasonography helps ruling out primary renal disorders like polycystic renal disease and ureteric obstruction. Massive hydronephrosis and mega ureter are seen in children with polyuria-polydipsia of long standing duration. Gene testing for familial forms of CDI and NDI are now available [35].

MANAGEMENT

The first step in DI management starts with patient's education about the disease and its The therapeutic goals are primarily management. reducing polyuria and decreasing thirst, so that the patient is able to grow adequately and maintain a normal life-style. This can be achieved through several strategies; a free access to water; patients with DI can drink enough fluid to replace their urine losses. When oral intake is inadequate and hypernatremia is present, replace losses with dextrose and water or intravenous hypo-osmolar fluids with respect to patient's serum osmolality [1,2,4]. You should not administer sterile water without dextrose IV, as it can cause hemolysis [36-38]. To avoid hyperglycemia, volume overload, and overtly rapid correction of hypernatremia, the fluid replacement should be provided slowly aiming to reduce serum sodium by 0.5 mmol/L (0.5 mEq/L) every hour. Careful monitoring in intensive care settings should be provided.

Dietary management aims to optimize free water excretion. Modification in the diet is helpful in decreasing solute load to renal and has been shown to be useful especially in NDI. Diet with low sodium (1 mmol/kg/day), low protein intake of 2 g/kg/day with high calories food providing a high caloric value which is also essential for growth and development. Longstanding excess fluid intake may cause hydronephrosis and hydro ureter and may also lead to fluorosis if the fluoride content of the water is high [39]. Renal ultrasound should be performed from periodically; as such complications are associated also with vasopressin resistance.

Vasopressin and its analogues (Table 3) should also be used in treating CDI, and remains the main stay of management. There is a large variability in action among the individuals and hence the duration between doses needs to be determined in each patient [40-43]. Certain precautions should be taken for known patients or suspected ones for hypopituitarism going undergoing surgery, considering hormonal replacement therapy such as corticosteroid, vasopressin and adequate fluids. As a practical consideration, any patient with post-operative anterior pituitary insufficiency should receive corticosteroid replacement therapy. Decreased bone mineral density has been reported in children with CDI; and significant improvement in bone mineral density was observed after treatment with oral alendronate [44].

NDI is difficult to treat and cannot be effectively treated with desmopressin. Hydrochlorothiazide in a dose of 2-4 mg/kg/day in divided doses could be used to ameliorate the sodium and water loss in the urine in addition to other general measures [35]. Amelioride given additionally or alone; and it has similar effect but is useful in preventing hypocalcaemia.

CONCLUSION

DI is not that uncommon pediatric disorder. The clinical presentation varies with age of onset and underlying cause. Water deprivation test is useful in establishing the diagnosis, when it is not typical, and help in differentiating between the various causes; however, it should be performed under close supervision by an experienced team familiar with the test. Management of DI is essentially planned to treat the underlying cause. Desmopressin is the drug of choice, and the oral formulation is more preferred.

Acknowledgement

The authors would like to thank Ms. Loida M. Sese for secretarial assistance and extend their thanks to the College of Medicine Research Centre, Deanship of Scientific Research, King Saud University, Riyadh, Saudi Arabia for funding this work. The authors also appreciate with thanks the review of the manuscript by our colleague Dr. Stenvert L.S. Drop, MD, PhD; Professor (em) pediatric endocrinology, Sophia Children's Hospital/ErasmusMC, Rotterdam, the Netherlands

REFERENCES

- 1. Chan JCM, Kemp S, Roth KS, Wilson TA; Pediatric diabetes Insipidus. Medescape 2013.
- 2. Saborio P, Tipton GA, Chan JCM. Diabetes Insipidus. Pediatric in Review 2000; 21:122-129.
- Ghiradello S, Garre ML, Rossi A, Maghnie M; The diagnosis of children with central diabetes insipidus. J Pediatr Endocrinol Metab 2007; 20:359-75.
- Di Largi N, Napoli F, Allergi A, Oliveri I, Bertteli C, Gallizia A, Rossi A, Maghnie M; Diabetes Insipidus, diagnosis and management. Horm Res Pediatr 2012; 77:69-84.
- 5. Al Jurayyan NAM; The posterior pituitary gland In El Zouki A, Harfi H, Nazer H, eds; Textbook of

Clinical Pediatrics. Lippincott William and Wilkins, Philadelphia, USA 2001; pp1282-1284.

- Robinson A, Verbalis J; Posterior pituitary In: Williams Textbook of Endocrinology Ed 11. Edited by Kranenberg H, Saunders El Sevier Philadelphia, 2008; pp 263-87.
- Maghnie M, Ghirardello S, De Bellis A, di Lorgi N, Ambrosini C, Secco A, De Amici M, Tinelli C, Bellastella A, Lorini R; Idiopathic central diabetes insipidus and young adults is commonly associated with vasopressin-cell antibodies and markers of auto toxicity. Clin endocrinol (Oxf) 2006; 65(4):470-8.
- Bajpai A, Kabra M, Menon PS; Central diabetes insipidus: clinical profile and factors indicating organic etiology in children. Indian Pediatr 2008; 45(6):463-8.
- Garofeann CG, Weir M, Rosas-Arellano MP, Causes of reversible nephrogenic diabetes insipidus: a systemic review. Am J Kidney Dis 2005;45(4):626-37.
- Maghnie M, Cosi G, Genovese E, et al; Central diabetes insipidus in children and young adults. N Engl J Med 2000;343(14):998-1007.
- Babey M, Kopp P, Roberttisem GL; Familial forms of diabetes insipidus: clinical and molecular characteristics. Nat Rev Endocrinol 2011; 7(12):701-14.
- 12. Bockenhauer D, Van't-Hoff W, Dattani M, et al. Secondary nephrogenic diabetes insipidus as a complication of inherited renal diseases. Nephron Physiol 2011; 116(4):23-9.
- 13. Catli G, Abaci A, Demir K, Ulusoy E, Altincik A, Buyukgebiz A, Bober E; Clinical profile and etiologies of children with central diabetes insipidus in a single center experience from Turkey. J Pediatr Endocrinol Metab 2012; 25(5-6): 499-502.
- 14. Bockenhaues D, Van't Hoff W, Dattani M. Lehnhardt A, Subtirelu M, Hildebrand F, et al.; Sceondary nephrogenic diabetes insipidus as a complication of inherited renal diseases. Nephron Physiol 2010; 116(4); 23-9.
- 15. Robertson GL; Diabetes Insipidus. Endocrinol Metab Clin North Am 1995; 24:549-72.
- Kohn B, Nirman ME, Feldman H, Their SO, Singer I; Hysterical polydipsia (compulsive water drinking) in children. Am J Dis Child 1976; 130(2):210-212.
- Section 4: Homeostasis and Higher Brain Functions, Chapter: Hypothalamic Control of Pituitary Hormone [Internet]. In: Neuroscience on line, an electronic textbook of neurosciences. Department of Neurobiology and Anatomy. University of Texas Medical School at Houston. [Updated, cited 2014 May 30]. Available from: http://neuroscience.uth.tmc.edu/s4/chapter02.html
- 18. Al Agha AE, Thomsett MJ, Ratcliffe JE, Cotterill AM, Batch JA; Acquired central diabetes insipidus

in children: a 12-year-old Brisbane experience. J Pediatr Child Health 2001;17(2):172-5.

- Maghnie M, Cosi G, Genovese E; Central diabetes insipidus in children and young adults. N engl J Med 2000; 343(14):998-1007.
- 20. Mohamed S, Osman A, Al Jurayyan N, Al Nemri A, Salih M; Congenital toxoplasmosis presenting as central diabetes insipidus in an infant: a case report. BMC 2014; 7:184-88.
- 21. Masera N, Grant DB, Stanhope R, Preece MA; Diabetes insipidus with impaired osmoregulation in Septon-optic dysplasia and agenesis of corpus callosum. Arch Dis Childhood 1994; 70:51-6.
- 22. Defoer F, Mahler C, Dua G, Appel B; Posttraumatic diabetes insipidus. Acta Anaesthesiol Belg 1987; 38:397-402.
- 23. Hadjizacharia P, Beale ED, Inabak Chan LS, Demetriades D; Acute diabetes insipidus in severe head injury: a prospective study. J Am Coll Surg 2008; 207(4):477-84.
- 24. Mulders SM, Bichet DG, Rijss JP, et al.; An aquaporin-2 water channel mutant which causes autosomal dominant nephrogenic diabetes insipidus is retained in the Golgi Complex. J Clin Invest 1998; 102(1):57-66.
- Moses AM, Sangani G, Miller JL; Proposed cause of marked vasopressin resistance in a female with X-linked recessive V2 receptor abnormalities. J Clin Endocrinol Metab 1995; 80:1184-8.
- 26. Siggaard C, Christensen JH, Corydon TJ, et al. ; Expression of three diferent mutations in arginine vasopressin gene suggests genotype-phenotype correlation in familial neuro-hypophyseal diabetes insipidus kindreds. Clin Endocrinol (Oxf) 2005; 63:207-16.
- 27. Friedman E, Bale AE, Carson E, et al.; Nephrogenic diabetes insipidus: an X-chromosome liked dominant inheritance pattern with a vasopressin type 2 receptor gene that is structurally normal. Proc Natl Acad Sci USA 1994; 91(18):8457-61.
- Faerch M, Christensen JH, Corydon TJ, et al.; Partial nephrogenic diabetes insipidus caused by a novel mutation in the AVPR2 gene. Clin Endocrinol (Oxf) 2008; 68(3):395-403.
- Wildin RS, Antush MJ, Bennett RL; Heterogenous AVPR2 gene mutations in congenital nephrogenic diabetes insipidus. Am J Hum Genet 1994; 55(2):266-77.
- Maghnie M, di Lorgi N, Bernascont S; Genetic forms of central diabetes insipidus In: Deal Ceditors London, Rimedica: MRI in congenital hypopituitarism 2007; pp 99-101.
- Miller M, Dalakos T, Moses AM, Fellerman H, Streeten DHP;Recognition of partial defects in antidiuretic hormone secretion. Ann Intern Med, 1970; 73:721–729.
- 32. Robertson GL; Differential diagnosis of polyuria. Annu Rev Med, 1988; 39:425–442.

- Baylis PH, Thompson CJ; Osmoregulation of vasopressin secretion and thirst in health and disease. Clin Endocrinol (Oxford), 1988; 29:549– 576.
- Moses AM, Streeten DHP; Differentiation of polyuric states by measurement of responses to changes in plasma osmolality induced by hypertonic saline infusion. Am J Med, 1967; 42:368–377.
- 35. Baylis PH, Robertson GL;Plasma vasopressin response to hypertonic saline infusion to assess posterior pituitary function. J R Soc Med , 1980;73:255–260.
- 36. Angelika Mohn, Carlo L Acerini, Timothy D Cheetham, Stafford L Lightman, David B Dunger; Hypertonic saline test for the investigation of posterior pituitary function. Arch Dis Child, 1998;79:431-434
- Alter CA, Bilaniuk LT; Utility of magnetic resonance imaging in the evaluation of the child with central diabetes insipidus. J Peidatr Endocrinol Metab, 2002; 5:681-7.
- Tiern R, Kucharczyk J, Kucharczyk W; MR Imaging of the brain in patients with diabetes insipidus. AJNR AM J Neuroradiol, 1991; 12:533-42.
- Leger J, Velasquez A, Garel C, Hassan M, Czernchow P; Thickened pituitary stalk on magnetic resonance ima ging in children with central diabetes insipidus. J Clin Endocrinol Metab, 1999; 84:1954-60.
- Czernichow P, Garel C, Leger J; Thickened pituitary stalk on magnetic resonance imaging in children with diabetes insipidus. Horm Res, 2000; 53 (Supplement 3): 61-4.
- Mishra G, Chandrashekhar SR. Management of Diabetes Insipidus in Children. Indian J Endocrinol Metab 2011; 15 (Supplement):S180-87.
- Ranadive SA, Rosenthal SM; Pediatric disorders of water balance. Endocrinol Metab Clin North Am, 2009; 38:663-72.
- 43. Seow VK, Thomsett MJ; Dental fluorosis as a complication of hereditary diabetes insipidus studies of six affected patients. Pediatr Dent, 1994; 16:128-32.
- 44. Rivkees SA, Dunbar N, Wilson TA; The management of central diabetes insipidus in infancy, desmopressin, low renal solute load formula, thiazide diuretics. J Pediatr Endocrinol Metab, 2007; 20:459-69.
- 45. Blalock JT, Gerron G, Quiter E, Rudman D; Role of diet in the management of vasopressinresponsive and resistant diabetes Insipidus. Am J Clin Nutr, 1977;30:1070–6.
- 46. Lam KS, Wat MS, Choi KL, JP TP Pang RW, Kumama CR; Pharmacokinetics, pharmacodynamics, long-term efficacy, and safety of oral 1- deamino-8-D-arginine vasopressin in adult patients with central diabetes insipidus. Br J Clin Pharmacol, 1996; 42:379-85.

- 47. Blanco EJ, Lane AHH, Aijaz N, Blumberg D, Wilson TA; Use of subcutaneous DDAVP in infants with central diabetes insipidus. J Pediatr Endocrinol Metab, 2006; 19:919-25
- Cunnah D, Ross G, Besser GM; Management of cranial diabetes insipidus with oral desmopressin (DDAVP). Clin Endocrinol (Oxf), 1986; 24:253-7.
- 49. Varide-Walle J, Stockner M, Raes A, Norgaard JP; Desmopressin 30 years in clinical use: a safety review. Curr Drug Saf, 2007; 2:232-238.
- 50. Wise-Faberowski L, Soriano SG, Ferrari L; Perioperative management of diabetes in children. J Neurosurg Anesthesiol ,2004;16:14-22.