## **Scholars Journal of Applied Medical Sciences (SJAMS)**

Sch. J. App. Med. Sci., 2015; 3(2D):821-824

©Scholars Academic and Scientific Publisher (An International Publisher for Academic and Scientific Resources) www.saspublishers.com

# **Research Article**

ISSN 2320-6691 (Online) ISSN 2347-954X (Print)

DOI: 10.36347/sjams.2015.v03i02.057

# Diagnosis of Malaria by OptiMal Immuno-Chromatographic Antigen and Microscopy: A Comparison

Garuda Rama

Associate Professor, Department of Paediatrics, Konaseema Institute of Medical Sciences, Amalapuram, Andhra Pradesh, Pin-533021, India

\*Corresponding author

Garuda Rama Email: garudarama@yahoo.co.uk

**Abstract:** The objective of the study was to compare OptiMAL test method with conventional microscopy for the detection of Malaria. 150 patients below the age of 15 years who were clinically suspected to be suffering from Malaria from July'14 - Feb'15 were studied. OptiMAL test and Light microscopic examination of thick and thin blood films were done and the results compared. Out of 150 suspected cases of malaria 80 patients (46 falc, 34 viv) were positive with microscopy while only 76 patients (43 falc, 33 viv) were positive with OptiMAL. The sensitivity and specificity for *Plasmodium falciparum* was 93.47%, and 98.57%, and for *Plasmodium vivax* 97.05% and 100%. OptiMal test is simple, effective and rapid diagnostic test which can be used with or without traditional blood film examination for detection of both *P. vivax* and *P. falciparum*.

Keywords: OptiMAL test method, Conventional microscopy, Plasmodium falciparum, Plasmodium vivax.

### INTRODUCTION

Rapid accurate diagnosis is necessary for effective management of malaria and prevention of rampant drug resistance [1-3]. Modern methods include fluorescent microscopy, PCR, molecular methods and laser desorption mass spectrometry, flow cytometry and serology antibody detection and were limited due to need for complex apparatus, unavailability, high cost and lack of specificity and sensitivity [1, 4]. Light microscopic examination, an old gold standard technique can provide good sensitivity and specificity [5, 6] but It is laborious, requires trained personnel, time taking resulting in delay of treatment, sometimes difficult to detect P. falciparum if sequestered and may not be available in rural areas [5]. Diagnosis by clinical syndrome alone is not reliable needs proper rapid diagnosis close to sensitivity of microscopy. Thus the evolution of rapid diagnostic tests which include older ones using histidine-rich protein 2 antigen (HRP-2) secreted by P. falciparum alone such as Para Sight F test, ICT Malaria PF test to more recent OptiMal which detects parasite specific lactate dehydrogenase (pLDH), a specific glycolytic enzyme secreted by viable parasites of all plasmodia species [1, 4]. Many studies have shown that rapid diagnostic test detects malaria in 10-15 minutes, can be done at bed side, is simple, doesn't require skilled personnel and is highly specific. The only limitation is lesser sensitivity when the parasite density is <100parasites/ul [1, 4]. PLDH persists for only 7-10 days compared to HRP-2 which

persists for prolonged periods of 7-28 days. Hence the OptiMAL has also been used to monitor treatment outcome [3, 4]. The OptiMAL test has been shown to be better than the HRP-2 tests as it detects all species of plasmodia and can be used for monitoring treatment [3, 4].

#### MATERIALS AND METHODS

This study was conducted during July '14 to Feb '15, on a series of 150 patients under the age of 15 yrs. These patients were clinically suspected of having malaria when fever with at least two findings of pallor, splenomegaly, jaundice and convulsions, were present. Blood samples were collected in potassium EDTA and thick and thin smear blood films made. They were stained with Giemsa stain and examined for malarial parasite by light microscopy. All these blood samples OptiMAL were also tested with the immunochromatographic test for pLDH. The pLDH first binds to a gold labeled antibody particle and this complex migrates to the test strip which is captured by an immobilized second antibody forming an Ab-Ag-Ab at reaction site. This test was interpreted as follows:

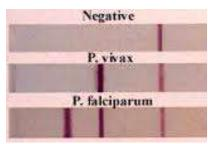

- When one control and two test bands appeared, the test was considered positive for *P. falciparum*.
- When one control and one test band appeared, the test was considered positive for *P. vivax*.
- When only control band and no test band appeared, the test was considered negative.

#### RESULTS

All 150 patients were tested for malarial parasite by microscopy and OptiMAL method. With microscopy 80 patients (53.33%) were positive (46 falc. and 34 viv). Correspondingly, in the OptiMal test, 76 patients (50.66%) were positive (43 falc. and 33 viv.) (Table 1).

In 80 proved cases of malaria 24 were in 1-5 years age, 25 were in 6-10 years of age and 31 were in 11-15 years of age. In our study there were 46(57.5%) males and 34(42.5%) were females (Table 2).

All patients with malaria had fever (100%). 58 patients (72.5%) had Splenomegaly, 45 (56.25%) had pallor, 22 (27.5%) had jaundice and 10 (12.5%) had convulsions (Table 4).

The blood film examination identified three *P. falciparum* and one *P. vivax* which were missed by optiMAL method and the reason could be low parasite density. OptiMAL had sensitivities of 93.47% and 97.05% when compared to blood film for identification of *P. falciparum* and *P. vivax* infections. OptiMAL method detected one patient with *P. falciparum* which was missed by microscopy and the reason could be sequestration of the parasites. OptiMAL had specificity of 98.57% and 100% when compared to blood film for identification of *P. falciparum* and *P. vivax* (Table 5).

Table 1: Malarial par	asite detection by m	nicroscopy and optimal
-----------------------	----------------------	------------------------

Findings	Microscopy	OptiMAL
Total Positive	80	76
Plasmodium falciparum	46	43
Plasmodium vivax	34	33
Negative	70	73

Table 2: Age	distribution among m	alaria positive cases
--------------	----------------------	-----------------------

Age in Years	No.	%
1-5	24	30.0
6-10	25	31.25
11-15	31	38.75
Total	80	100.0

Table 3: Sex distribution among the proved malarial cases

57.5
42.5
100.0

#### Table 4: Clinical Findings in Malaria positive cases

Clinical finding	No.	%
Fever	80	100
Splenomegaly	58	72.5
Pallor	45	56.25
Jaundice	22	27.5
Convulsions	10	12.5

#### Table 5: Performance comparison of OptiMal method with Microscopy

Optimal vs Microsc	Plasmodium	Plasmodium vivax
	falciparum	
True positive	43	33
False positive	1	0
False negative	3	1
Sensivity (%)	93.47	97.05
Specificity (%)	98.57	100

#### DISCUSSION

Rapid accurate diagnosis of malaria is necessary for proper management, control of malaria and prevention of resistance, resulting in development of various methods to replace conventional microscopy [1-3]. The most promising new malarial diagnostics are the serological dip stick tests [5]. HRP 2 antigen detection tests detects only *P. falciparum* only and can't be used for monitoring treatment response where as OptiMAL detects all species of plasmodia species and can be used for monitoring treatment outcome [3, 4]. So this study was done to compare OptiMAL with conventional microscopy.

In our study of 80 proved malaria cases 46 were males and 34 were females. There were 24 patients in group of 1-5 years, 25 patients in 6-11 years and 31 patients in 11-15 years. All patients had fever, 72.5% had splenomegaly, 56.25% had pallor, 27.5% had jaundice and 12.5% had convulsions.

Out of 150 clinically suspected cases of malaria, microscopy showed 80 positive cases of malaria (46pf, 34pv), where as OptiMal test was positive for 76 cases (43pf, 33pv). Three cases of *P*.

falciparum and one case of P. vivax were not detected by this method and the probable cause could be due to insufficient enzyme production at lower parasitemia below the **OptiMAL** test detection level (<100parasites/ul) [1, 4, 5]. The other possible cause is, these patients may have received antimalarial drugs for fever prior to testing [5]. Optimal detects pLDH which is produced only by living parasites, the blood samples judged negative may have been dead parasites and not yet cleared from the host detected positive by microscopy [1, 4, 5].

One blood sample in which OptiMAL detected P.falciparum was found to be negative by microscopy may be due to the fact that P.falciparum can sometimes be sequestered and may not be present in circulating blood [5].

Our study showed 93.47% and 97.05% sensitivity for *P. falciparum* and *P. vivax* respectively, 98.57% and 100% specificity for *P. falciparum* and *P. vivax* respectively, correlating with many studies who had sensitivity of > 85% and specificity of >95% [5, 7-10, 11] except by Mason *et al.* [12] study who had very low sensitivity of 47% may be due to field study.

Table 0. Comparsion of our study which other similar studies				
Study	P.F Sensitivity %	P.F Specificity %	P.V Sensivity %	P.V Specificity %
Present study	93.47	98.57	97.05	100
Chayan [3]	88.4	96	96.8	99.2
Palmer [7]	88	99.9	94	100
Iqbal [8]	87	99	79	97
Mishra [9]	96	100	100	100
JC Mouatcho [10]	93.2	98.5	78.9-98.8	98.5
Mason [11]	42.6	97	47	96.9
Ferro [12]	90.6	98.6	96.5	97.6

Table 6: Comparsion of our study wioth other similar studies

## CONCLUSION

The results of this study further substantiated that OptiMAL test is an effective, simple and sensitive diagnostic test for both *P. falciparum* and *P. vivax* in countries where both species are present. The sensitivity of this test is close to microscopic examination of blood smear and does not require skilled personnel, detects all Plasmodium species and can be used to monitor the efficacy of drug therapy since it detects pLDH produced only by living parasites. Though the cost of OptiMAL test is high when compared to microscopy which may prevent its routine use, it is an useful adjunct in diagnosing early in emergency situations, so that treatment is not delayed in places where experienced microscopy is not available and in hospitals where work load is high that could delay the results.

#### REFERENCES

 Murray CK, Bell D, Gasser RA, Wongsrichanalai C; Rapid Diagnostic testing for Malaria. Tropical medicine and International Health, 2003; 8(10): 876-883.

- Wongsrichanalai C, Barcus MJ, Muth S, Sutamihardja A, Wernsdorfer WA; A review of malaria diagnostic tools: Microscopy and rapid diagnostic test (RDT). American J of Tropical Medicine and Hygiene, 2007; 77(6): 119-127.
- Gogtay NJ, Dalvi SS, Rajgor D, Chogle AR, Karnad DR, Ramdas M; Diagnostic and prognostic utility of rapid strip (OptiMal and Paracheck) versus conventional smear microscopy in adult patients of acute, uncomplicated P. falciparum malaria in Mumbai, India. J Assoc Physicians India, 2003; 51: 762-765.
- 4. Moody A; Rapid diagnostic tests for malaria parasites. Clin Microbiol Rev., 2002; 15(1): 66-78.
- Chayani N, Das B, Sur M, Bajoria S; Comparison of parasite lactate dehydrogenase based immunochromatographic antigen detection assay (optiMAL) with microscopy for detection of malaria parasites. Indian Journal of Medical Microbiology, 2004; 22 (2): 104-106.
- 6. Cooke AH, Chiodini PL, Doherty T, Moody AH, Rites J, Pinder M; Comparison of a Parasite Lactate Dehydrogenase based Immunochromatographic

Antigen detection assay (OPtiMAL) with microscopy for the detection of malaria parasites in human blood samples. American J Trop Med Hyg., 1999; 60:173-176.

- Palmer CJ, Bonilla JA, Bruckner DA, Barnett ED, Miller NS, Haseeb MA *et al.*; Multicentre study to evaluate the optimal test for rapid diagnosis of malaria in US hospitals J Clin Microbiol., 2003; 41(11): 5178–5182.
- Iqbal J, Khalid N, Hira PR; Comparison of two commercial assays with expert microscopy for confirmation of symptomatically diagnosed malaria. J Clin Microbiol., 2002; 40(12): 4675-4678.
- 9. Lt Col Mishra MN, Sung Capt Mishra RN; Immunochromatographic methods in malaria diagnosis. MJAFI 2007; 63: 127-129.
- Mouatcho JC, Goldring JP; Malarial rapid diagnostic tests; challenges and prospects. J Med Microbiol., 2013; 62(Pt 10):1491-1505.
- 11. Ferro BE, González IJ, de Carvajal F, Palma GI, Saravia NG; Performance of optiMAL in diagnosis of *Plasmodium vivax* and *Plasmodium falciparum* infections in a Malaria Referral Center in Colombia. Memorias de Instituto Oswaldo Cruz, 2002; 97(5): 731-735.
- 12. Mason DP, Kawamoto F, Lin K, Laoboonchai A, Wongsrichanalai C; A comparison of two rapid field immunochromatographic tests to expert microscopy in the diagnosis of malaria. Acta Trop., 2002; 82(1): 51-59.