Scholars Journal of Applied Medical Sciences (SJAMS)

Sch. J. App. Med. Sci., 2015; 3(3F):1426-1428

©Scholars Academic and Scientific Publisher (An International Publisher for Academic and Scientific Resources) www.saspublishers.com ISSN 2320-6691 (Online) ISSN 2347-954X (Print)

DOI: 10.36347/sjams.2015.v03i03.079

Case Report

Eccrine Syringofibroadenoma- A Very Rare Entity in Dermatopathology: Case Report

Das Dipkana¹, Saha Subhasish¹, G V R N Krishnakanth², Rao Sheshagiri T³, Veeragandham Satyanarayana⁴
¹Assistant Professor, ²Associate Professor, ³Professor, ⁴Professor & HOD, Department of Pathology, Kamineni Institute of Medical sciences, Nalgonda-508254, India

*Corresponding author

Dr. Dipkana Das

Email: dipkana@gmail.com

Abstract: Eccrine syringofibroadenoma is a very rare tumor in dermatopathology. It was first described by Mascaro in 1963. Patients usually present with solitary, hyperkeratotic, nodular plaque, which may be several centimetres in diameter, on external surface of the body. Hereby we report a case of 41 years male patient presented with a scalp swelling of 9 months duration which was measuring about 2.5X1.5X1cm and a clinical diagnosis of 'Fibroma' was made and excision biopsy was performed, histopathologically diagnosed as 'Eccrine Syringofibroadenoma' based on the criteria proposed in Lever's histopathology of skin. It is a rare benign eccrine tumor with anastomosing strands and fibrovascular myxoid stroma, but rarity of the tumor favours documentation in literature.

Keywords: Eccrine syringofibroadenoma, Fibroma, Acrosyringeal cells

INTRODUCTION

Eccrine syringofibroadenoma is a very rare tumor in dermatopathology [1]. It was first described by Mascaro in 1963 [2]. Patients usually presents with solitary, hyperkeratotic, nodular plaque [3], which may be several centimetres in diameter [4].

Multiple lesions of syringofibroadenoma may be referred as syringofibroadenomatosis [5]. Other name of this lesion is acrosvringeal adenomatosis [6]. The most common clinical presentation is solitary, often verrucous papules or nodules. Rarely it may present as disseminated lesions. Eccrine syringofibroadenomatosis has been associated with some other entities like inflammatory and neoplastic conditions including bullous pemphigoid, lichen planus, ulcers, squamous cell carcinoma, sebaceous naevus, and chronic lymphoedema. On the basis of the presence of fibrous stroma, some authors consider syringofibroadenoma as a hyperplasia rather than a neoplasia. It may be associated with inherited palmo-plantar keratodermas including hidrotic ectodermal dysplasia known as Schöpf- Schultz-Passarge syndrome an autosomal dominant syndrome, whose genetic aberration has been localized to chromosome 13q [7].

CASE REPORT

We reported a case of 41 years male patient presented with a scalp swelling of 9 months duration which was measuring about 3X1.5X1cm and a clinical diagnosis of 'Fibroma' was made and excision biopsy

was performed, histopathologically diagnosed as 'Eccrine Syringofibroadenoma'. There is no other similar lesion elsewhere in the body or any of the family members. There is no history of systemic diseases like diabetes mellitus. Cutaneous examination revealed single, nodular, flesh-colored nodule associated with crusting. On gross examinations single greyish white firm tissue mass measuring 2.5 X 1.5 X 1 cm, cut section shows grey white irregular areas of tumor mass (Fig. 1).

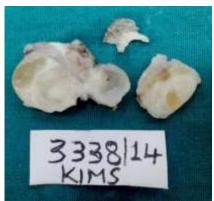

Fig. 1: Grey white tumor mass with area of myxoid changes

Multiple sections studied show anastomosing epithelial cords of acrosyringeal cells embedded in fibrovascular myxoid stroma. Cords of acrosyringeal cells at places show formation of lumina and some clear cell changes are observed in epithelial cords. Stroma shows mild to moderate infiltration of lymphocytes and plasma cells (Fig. 2, 3).

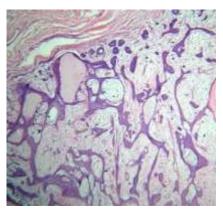

Fig. 2: Show anastomosing epithelial cords of acrosyringeal cells embedded in fibrovascular myxoid stroma (H & E X 100)

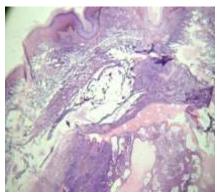

Fig. 3: Show epidermis, acrosyringeal cells & stroma with lymphocyte, plasma cell infiltration (H & E X 40)

DISCUSSION

Eccrine syringofibroadenoma is an uncommon tumor of eccrine glands that was first described by Mascaro in 1963 [1, 2]. Eccrine syringofibroadenoma usually manifests as a solitary nodule on the extremities of elderly [3, 8]. Other sites include the face, trunk and rarely the nails. Clinical findings have been reported to be variable. It ranges from solitary nodules to multiple papules, nodules, and plaques [2, 8, 9].

Starink classified syringofibroadenoma into four clinical subtypes: (a) multiple eccrine syringofibroadenoma associated with hidrotic ectodermal dysplasia, (b) multiple eccrine syringofibroadenoma without associated cutaneous features, unilateral (c) linear eccrine syringofibroadenoma (d) solitary eccrine syringofibroadenoma, and French subsequently proposed the fifth subtype, reactive eccrine syringofibroadenoma [10].

The diagnosis is performed by its characteristic histopathological features. The histopathological

features typically exhibit proliferation of anastomosing strands and cords of monomorphous epithelial cells in reticular pattern with eccrine duct formations embedded in a fibrovascular myxoid stroma. The differential diagnosis includes eccrine poroma, acrosyringeal nevus, syringofibroepithelial carcinoma, fibroepithelial tumor of Pinkus (Variety of BCC), tumor of the follicular infundibulum, papillary eccrine adenoma, pseudoepitheliomatous hyperplasia, squamous cell carcinoma, reticulated seborrheic keratosis and artifacts of histologic processing [8, 11].

In case of acrosyringeal nevus strong PAS positivity and plasma cell infiltrate are distinguishing features, whereas in eccrine poroma, tumour shows a more uniform small epithelial cell proliferation with vertical thick strands of cells extending into the dermis. In syringofibroadenocarcinoma there is an area of transformation where a malignant phenotype emerges displaying cytological atypia. Fibroepithelial tumor of Pinkus shows focal changes typical of basal cell carcinoma with peripheral palisading and clefting artefact and loose fibrous stroma [12].

CONCLUSION

Eccrine syringofibroadenoma has a complete benign course and rarely associated with chronic ulcer. The suggested pathogenesis of this tumor includes repeated eccrine duct trauma resulting in eccrine duct remodelling and repair. Solitary lesions are cured by complete excision, while the treatment of multiple lesions is dependent on the size and location of the tumor. There is a focal area of squamous metaplasia or malignant transformation like squamous cell carcinoma is also reported. However, close observation and follow-up may be an alternative to early excision, especially when complete excision is difficult due to involvement of larger areas.

REFERENCES

- 1. Komine M, Hattori N, Tamaki K; Eccrine syringofibroadenoma (Mascaro): an immunohistochemical study. Am J Dermatopathol., 2000; 22(2):171-5.
- Mascaro JM; Considerations on fibroepithelial tumors. Exocrine syringofibradenoma. Ann Dermatol Syphiligr. (Paris), 1963; 90: 143–153.
- 3. Ishida-Yamamoto A, Iizuka H; Eccrine syringofibroadenoma (Mascaro). An ultrastructural and immunohistochemical study. Am J Dermatopathol., 1996;18(2): 207–211
- 4. Hurt MA, Igra-Serfaty H, Stevens CS; Eccrine syringofibroadenoma (Mascaro). Arch Dermatol., 1990; 126: 945-949.
- WHO Classification of tumours; Syringofibroadenoma. Available from http://www.pubcan.org/icdotopo.php?id=4166

- Hara K, Mizuno E, Nitta Y, Ikeya T; Acrosyringeal adenomatosis (eccrine syringofibroadenoma of Mascaro). A case report and review of the literature. Am J Dermatopathol., 1992; 14(4): 328-339.
- Mcniff J, McCalmont TH, Requena L, Sangueza OP, VassalloC, Rosso R et al.; Benign tumours with apocrine and eccrine differentiation. In LeBoit PE editor; Pathology and Genetics of Skin Tumours. IARC, 2006: 142.
- 8. Cho E, Lee JD, Cho SH; A Case of Reactive Eccrine Syringofibroadenoma. Ann Dermatol., 2011; 23(1): 70–72.
- 9. Takeda H, Mitsuhashi Y, Hayashi M, Kondo S; Eccrine syringofibroadenoma: case report and review of the literature. J Eur Acad Dermatol Venereol., 2000; 15(2): 147-49.
- 10. Starink TM; Multiple lesions representing a new cutaneous marker of the Schopf syndrome, and solitary nonhereditary tumors. J Am Acad Dermatol., 1997; 36(4): 569-576.
- 11. Mattoch IW, Pham N, Robbins JB, Bogomilsky J, Tandon M, Kohler S; Reactive eccrine syringofibroadenoma arising in peristomal skin: An unusual presentation of a rare lesion. J Am Acad Dermatol., 2008; 58(4): 691–696.
- 12. DermNet NZ; Syringofibroadenoma pathology. http://www.dermnetnz.org/pathology/syringofi broadenoma-path.html