## Scholars Journal of Applied Medical Sciences (SJAMS)

Sch. J. App. Med. Sci., 2015; 3(8A):2779-2782 ©Scholars Academic and Scientific Publisher (An International Publisher for Academic and Scientific Resources) www.saspublishers.com

# **Case Report**

## A case of Cardiac arrest following Synthetic Marijuana (K2) Use

**Pramod Theetha Kariyanna<sup>1</sup>, De-Ann Williams<sup>1</sup>, Arismendy Nunez<sup>2</sup>, Muhammad Ihsan<sup>2</sup>, Apoorva Jayarangaiah <sup>3</sup>** <sup>1</sup>Department of Internal Medicine, State University of New York, Downstate Medical Center, Brooklyn, New York,

U.S.A-11203

<sup>2</sup>Division of cardiology, Department of Internal Medicine, State University of New York, Downstate Medical Center, Brooklyn, New York, U.S.A-11203

<sup>3</sup>Department of Internal Medicine, Marshfield Clinic, St.Joseph Hospital, Marshfield, Wisconsin, U.S.A-54449

## \*Corresponding author

Pramod Theetha Kariyanna Email: <u>drtkpram@gmail.com</u>

**Abstract:** Increasing use of synthetic cannabinoids has been noted in the recent years across the United States of America. The cardiovascular effects of synthetic cannabinoids are not well established. Bradycardia, tachycardia and postural hypotension following synthetic marijuana use have been reported. Various mechanisms are attributed in myocardial infarctions associated with the use of marijuana. Cases of acute myocardial infarction following synthetic marijuana use have been reported in the term of the best of our knowledge this is the second ever reported case of cardiac arrest associated with synthetic marijuana use. **Keywords:** Cardiac arrest, synthetic cannabinoids, K2 use, marijuana

## INTRODUCTION

Synthetic cannabinoids (SCs) are increasingly being reported as the drug of abuse in the United States of America and it is the second most common drug of abuse among teenagers [1]. Tachycardia, bradycardia, hypertension and postural hypotension are the most common cardiovascular manifestation of SC's [2]. We here present a case of cardiac arrest following K2 use in a patient with no previous history of coronary artery disease.

## CASE REPORT

A 52 year old male patient with a past medical history of alcohol dependence, heroin abuse, opiate abuse and hepatitis C developed severe agitation following K2 use, for which he received midazolam en route to hospital. Upon arrival to hospital patient was agitated but subsequently became unresponsive, bradycardic, hypotensive and bradypnic. He was subsequently found to be pulse less, cardiac monitor revealed asystole; cardiopulmonary resuscitation (CPR) was initiated during which patient received epinephrine, sodium bicarbonate and calcium. Return of spontaneous circulation (ROSC) was noted after 15 minutes into CPR. Constrictive pericarditis was ruled out with echocardiography. Patient was intubated, normal saline and dopamine infusion were initiated through femoral central venous catheter. Electrocardiogram obtained after ROSC revealed atrial fibrillation with a rate of 81-

181 beats per min, antero-lateral infarct, repolarization abnormality in inferior leads and prolonged QT interval (Figure 1).Labs obtained following ROSC indicated acute kidney injury and severe metabolic acidosis with a pH of 6.82 and a serum bicarbonate level of 4 meg/dl. Urine toxicology was negative for barbiturates, benzodiazepines, cannabinoids, cocaine, methadone and opiates. JHW 0 18 N(4 OH-Pentyl) metabolites, JHW 0 18 N(5 OH-Pentyl) metabolites, JHW 0 73 N(3 OH-Butyl) metabolites, JHW 0 73 N(4 OH-Butyl) metabolites, AM 2201 M(4 OH-Pentyl) metabolites , JHW 019 N(5 OH-Hexyl) metabolites, and JHW 250 N(4 OH-Pentyl) metabolites were negative (reporting limit 0.5 ng/ml). Computer tomography of head without contrast revealed loss of grey-white differentiation indicating global anoxic injury to brain. A transthoracic echocardiogram revealed mild left ventricular dilation with a reduced ejection fraction of 40-45% and milddiffuse hypo kinesis of with regional variability not corresponding to coronary artery distribution. He subsequently developed myoclonus secondary to ischemic hypoxic encephalopathy. Myoclonus was managed with levetiracetam and phenytoin. Hospital course was further complicated by sepsis which was medically managed. Goals of care were discussed with family; tracheostomy was performed for ventilation and percutaneous endoscopic gastrectomy (PEG) tube was placed to provide enteral nutrition. Patient's family consented for do not resuscitate orders. After medical

ISSN 2320-6691 (Online) ISSN 2347-954X (Print)

DOI: 10.36347/sjams.2015.v03i08.009

stabilization he was discharged for a long term care

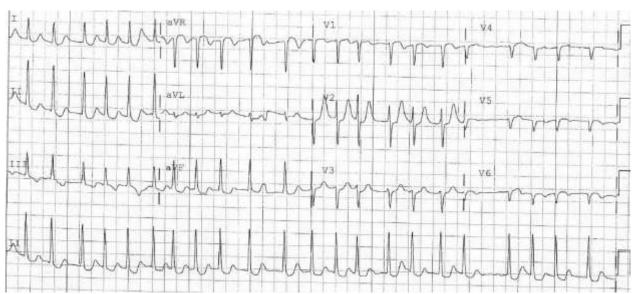

facility.

Fig-1: EKG obtained after ROSC showing atrial fibrillation with a rate of 81-181 beats per min, anterolateral infarct, repolarization abnormality in inferior leads and prolonged QT interval

#### DISCUSSION

Synthetic cannabinoids (SC's), commonly known as synthetic marijuana, spice, K2, black magic or crazy clown is increasingly being abused and is the second most abused drug among high school students [1, 3]. Since 1960 analogs of  $\triangle 9$ - tetra hydrocannabinol ( $\triangle$ 9- THC) were developed which include HU-210, JWH-018, JWH-073, JWH-398, JWH-250CP47, 497 and others. SC's are structurally unrelated to  $\triangle 9$ - THC and are mostly marketed through head shops and internet. Inter-brand and intrabrand variations in SC content are well documented. SC's are blended with plant ingredients such as Indian Warrior, Lion's Tail, Bay bean, Blue Lotus and Vanilla honey etc. The toxicology of these plants is yet to be understood [4]. SC's are cannabinoid receptor (CB1 and CB2) agonist, but their action is not entirely characterized. Some SC's have higher potency, affinity [5], longer half life [6], produces active metabolites [7] and may cause tachyphylaxis [8].

CB1 receptors are found on cardiomyocytes and mediate coronary vasodilation; CB2 receptors are expressed on cardiomyocytes, coronary endothelium and smooth muscles. CB2 receptors play a role against ischemic-reperfusion injury by decreasing endothelial cell activation and suppression of various inflammatory markers and cytokines, and decreases recruitment of inflammatory cells [9]. Jarai *et al.*; have reported an endothelial receptor distinct from CB1 and CB2 [10]. Cardiovascular effects of smoked marijuana are well characterized. Dose dependent increase in heart rate , blood pressure and postural hypotension has been reported. Increase carboxy hemoglobin levels, increased activity of factor VII and increased platelet activity possibly contribute dyssynchrony between to myocardial oxygen demand and supply; this has been attributed as the cause of marijuana associated myocardial infarctions. Vulnerable plaque disruption may happen secondary to hemodynamic changes induced by marijuana smoking. Such unstable plaques may subsequently become thrombosed [2]. Marijuana induced reversible slow coronary flow in the absence of atheromatous lesion is recognized [11] and such slow coronary flow has been attributed to ventricular tachycardia [12]. Excessive sympathoadrenal discharges associated with marijuana smoking [13] could possibly increase risk for arrhythmogenesis. CB1 receptors have been shown to promote oxidative stress and cell death in human cardiomyocytes [14]. The risk of developing myocardial infarction is 4.8 times higher with marijuana use [15]. The risk of sudden cardiac death with marijuana use is rare [16, 17]. The long term effect of smoking in the pathogenesis marijuana of atherosclerosis is yet to be studied.

Cases of myocardial infarction associated with SC's are rare (table 1). SC's are stronger agonists of CB1 and CB2, hence above mechanisms may possibly contribute to myocardial ischemia [9-17]. Action and direct toxic effect of SC's and herbal contents on cardiomyocytes, autonomic nervous system, and intracardiac neurons warrants investigations. The clustering of SC induced myocardial infarction cases in the adolescent age group is indication of widespread use of SC's in this population across the United States of America [18-20]. Data on effect of marijuana and SCs on ionic channels are largely lacking. Al Kury et al.; in their rat cardiomyocytes documented the inhibitory effect of endogenous cannabinoid-an

andamide on sodium channels and L-type calcium channels which was independent of CB1 and CB2 activation [21]. Foadi *et al.;* showed sodium channel inhibition by SC Ajulemic acid [22]. Krylatov *et al.;* demonstrated CB1 receptor mediated negative chronotropic effect of SC HU-210 [23].

Ibrahim et al reported the first case of cardiac arrest following SC use in a 56 year old patient with hypertension, dyslipidemia, coronary artery disease and myocardial infarction with previous four vessel bypass surgery [24]. The case we present here is a case of cardiac arrest following K2 use in a patient with no previous cardiovascular risk factor. Urine screen was negative metabolites of few SC tested, however this is insufficient to rule out SC use as previously reported case of STEMI following SC use failed to reveal Sc in urine toxicology [1]. The SC screening failed to reveal the culprit compound. This is possibly because of the various SC's compounds available, intra-band variation and inter-brand variation in SC's compositions. Betaagonist contaminants in SC brands may further contribute clinical presentation in SC abuse [25]. Physicians across the U.S.A should keep their suspicion low and must enquire about SC abuse in patient who present to emergency room with symptoms suspicious of SC abuse.

Serial number	Author and year of report	Case report from	Age of the patient	Electrocardiography (EKG)	Coronary vasculature
1	Mir <i>et al.;</i> 2011 [18]	Texas, U.S.A	16 years	ST segment elevation in infero-lateral leads	Normal
2	Mir <i>et al.;</i> , 2011 [18]	Texas, U.S.A	16 years	ST segment elevation in infero-lateral leads	Normal
3	Mir <i>et al.;</i> 2011 [18]	Texas, U.S.A	16 years	ST segment elevation in infero-lateral leads	
4	Ugan Atik <i>et al.;</i> 2015 [19]	Istanbul, Turkey	16 years	ST segment elevation in inferior leads	Normal
5	Sherpa <i>et al.;</i> 2015 [20]	Maryland , U.S.A	45 years	ST segment elevation in infero-lateral leads	
6	Clark <i>et al.;</i> 2015 [21]	Washingt on.D.C, U.S.A	15 years	T wave inversion in inferior leads followed by ST-T wave elevation in precordial leads, T wave inversion in lead III	
7	Clark <i>et al.;</i> 2015 [21]	Washingt on.D.C, U.S.A	16 years	ST elevation consider anterolateral injury or acute infarct, T wave inversion more evident in inferior leads	
8	Clark <i>et al.;</i> 2015 [21]	Washingt on.D.C, U.S.A	17 years	ST elevation; consider anterolateral injury or infarct, ST more elevated in V2-V3	

Table 1: Reported cases of myocardial infarction associated with synthetic cannabinoid use

#### CONCLUSION

Cardiac arrest and acute myocardial infarction are rare manifestations of SC use. For now, history remains the key in diagnosis of SC abuse. The toxicology tests for SC are not widely available and when available intra-bran and inter-brand variations may fail such tests which are designed to test only a few SC compounds. Research to understand effects of marijuana and SC on cardiac physiology demands attention from the scientific community.

#### Acknowledgement

We are grateful for the help rendered by Abhishek Sharma, M.D. and Sheshashree Seshadri, M.D., in editing of the manuscript.

#### REFERENCES

- 1. National Institute of Health, the Science of Drug Abuse and Addiction, "Spice ("Synthetic Marijuana")", December 2012. https://www.drugabuse.gov/publications/drugfacts/ k2spice-synthetic-marijuana
- Mittleman M, Lewis R, Maclure M, Sherwood JB, Muller JE; "Clinical Investigation and Reports Triggering Myocardial Infarction by Marijuana", Circulation, 2001; 103: 2805-2809.
- Drug of Abuse, DEA resource guide, "K2/Spice", 2015. http://www.dea.gov/pr/multimedialibrary/publications/drug\_of\_abuse.pdf

- Vardakou I, Pistos C, Spilliopoulou.Ch; "Spice drugs as a new trend: mode of action, identification and legislation", Toxicology letters, 2005; 197(3):157-162.
- 5. Huffman JW, Padgett LW; "Recent developments in the medicinal chemistry of cannabimimetic indoles, pyrroles and indenes", Current Medicinal Chemistry, 2005; 12(12): 1395-1411.
- Brents LK, Reichard EE, Zimmerman SM, Moran JH, Fantegrossi WE, Prather PL; "Phase 1 hydroxylated metabolites of the K2 synthetic cannabinoid JWH-018 retain in vitro and in vivo cannabinoid 1 receptor affinity and activity", PLOS One, 2011; 6(7): e21917.
- Brents LK, Gallus-Zawada A, Radominska-Pandya, Vasiljevik T, Prisinzano TE, Fantegrossi WE, Moran JH, Prather PL; Monohydroxylated metabolites of the K2 synthetic cannabinoid JWH-073 retain intermediate to high cannabinoid 1 receptor (CB1R) affinity and exhibit neutral antagonist to partial agonist activity, Biochemical Pharmacology, 2012; 83(7): 952–961.
- 8. Wells DL, Ott CA; "The "new" marijuana", The Annals of Pharmacotherapy, 2011: 45(3): 414-417.
- Pacher P, Mukhopadhyay P, Rajesh M, Grzegorz G, Sándor B, Kunos G; "Modulation of the Endo cannabinoid System in Cardiovascular Disease Therapeutic Potential and Limitations", Hypertension, 2008; 52(4): 601–607.
- Jarai Z, Wagner JA, Varga K, Lake KD, Compton DR, Martin BR, *et al.*;"Cannabinoid-induced mesenteric vasodilation through an endothelial site distinct from CB1 or CB2 receptors" Proceedings of the National Academy of Science of the U.S.A., November 1999; 96(24):14136–14141.
- 11. Karabulut A, Cakmak M ST; segment elevation myocardial infarction due to slow coronary flow occurring after cannabis consumption. Kardiologia Polska, 2010; 68(11): 1266-1268.
- 12. Rezkalla SH, Sharma P, Kloner RA; Coronary noflow and ventricular tachycardia associated with habitual marijuana use, Annals of Emergency Medicine, 2003; 42(3): 365-369.
- 13. GashA, Karliner JS, Janowsky D, Lake CR; Effects of Smoking Marihuana on Left Ventricular Performance and Plasma Nor epinephrine: Studies in Normal Men, Annals of Internal Medicine, 1978; 89: 448-452.
- 14. Mukhopadhyay P, Rajesh M, Batkai S, Patel V, Kashiwaya Y, Liaudet L *et al.;* CB1 cannabinoid receptors promote oxidative stress and cell death in murine models of doxorubicin-induced cardiomyopathy and in human cardiomyocytes, Cardiovascular Research, 2010; 85(4): 773–784.
- 15. Pacher P, Mukhopadhyay P, Rajesh M, Godlewski G, Bátkai S, Kunos G; Modulation of the Endo cannabinoid System in Cardiovascular Disease:

Therapeutic Potential and Limitations, Hypertension, 2008; 52(4): 601–607.

- 16. Thomas G, Kloner.R, Rezkalla S; Adverse Cardiovascular, Cerebrovascular, and Peripheral Vascular Effects of Marijuana Inhalation: What Cardiologists Need to Know, The American Journal of Cardiology, 2014; 113 (1):187-190.
- 17. Bachs L, Morlans H; Acute cardiovascular fatalities following cannabis use, Forensic Science International, 2001; 124(2-3): 200-203.
- Mir A, Obafemi A, Young A, Colin K; Myocardial infarction associated with use of the synthetic cannabinoid K2, Pediatrics, 2011; 128(6):1622-1627.
- 19. Atik S, Dedeoglu R, Varol F, Cam H, Eroglu AG, Saltik L; Cardiovascular side effects related with use of synthetic cannabinoids "bonzai": two case reports, Turk Pediatric Arsivi, 2015; 50(1): 61–64.
- 20. Clark B, Georgetkutty J, Berul Cl; Myocardial Ischemia Secondary to Synthetic Cannabinoid (K2) Use in Pediatric Patients, the Journal of Pediatrics, 2015; 163(3): 757-761.
- 21. Al Kury LT, Voitychuk OI, Yang KS, Thayyullathil FT, Doroshenko P, Ramez AM *et al.;* Effects of the endogenous cannabinoid an andamide on voltage-dependent sodium and calcium channels in rat ventricular myocytes, British Journal of Pharmacology, 2014; 171 (14): 3485–3498.
- Nilufa F, Christian B, Pilawski I; Inhibition of Voltage-Gated Na+ Channels by Synthetic Cannabinoid Ajulemic Acid, Official Journal of the International Anesthesia Research Society, 2014; 118 (6): 1239-1245.
- 23. Krylatov AV, Maslov LN, Ermakov S, Lasukova OV, EI B, Crawford D, Pertwee RG; Significance of cardiac cannabinoid receptors in regulation of cardiac rhythm, myocardial contractility, and electro physiologic processes in heart, Biology Bulletin, 2007; 34 (1): 28-35.
- 24. Ibrahim S, Al-Saffar F, Wannenburg T; A Unique Case of Cardiac Arrest following K2 Abuse, Case Reports in Cardiology, 2014, Vol. 2014, Article ID 120607.
- 25. Lisi DM; Patient May be Using Synthetic Cannabinoids More than You Think, Journal of Emergency Medical Services, 2014.