Scholars Journal of Applied Medical Sciences (SJAMS)

Sch. J. App. Med. Sci., 2016; 4(3C):793-797 ©Scholars Academic and Scientific Publisher (An International Publisher for Academic and Scientific Resources) www.saspublishers.com

Original Research Article

ISSN 2320-6691 (Online) ISSN 2347-954X (Print)

Evaluation of Prognostic significance of TF, and β3 integrin by using **Immunoflourecent staining method**

Ibrahim Abdulmajeed Altamemi

Department of Microbiology, College of Medicine, Al-Qadisyia University, Iraq

*Corresponding author

Ibrahim Abdulmajeed Altamemi Email: ibrahim.altamemi@gmail.com

Abstract: Angiogenesis, the formation of new blood vessels from pre-existing ones, is enhanced in various pathological conditions including rheumatoid arthritis, diabetic retinopathy, and cancer development. Angiogenic processes are regulated by both growth factors, and adhesion molecules, such as integrin. Current study was aimed to investigate predictive role of β3 integrin and TF protein expression in colorectal adenocarcinoma sample from Iraqi patients, through linking its expression with tumor histopathological variables (stage, grade, grade, and lymph node involvement), by using immunoflourecent staining method. Study done on 40 colorectal cancer samples and their respective resection margins. Current study found that the expression rate of integrin β 3 and TF score were significantly higher in patients than in control group, (P<0.001; P<0.001)respectively, I Moreover, when CRC samples breakdown according to histopathological variables present study demonstrated that both of integrin $\beta 3$ and TF count showed significant correlation with tumor stage (P<0.05 and P<0.05), grade (P<0.05, and P<0.05), and L.N involvement (P<0.05, and P<0.05) respectively. From above results one can conclude that high expression of β 3 integrin and TF are associated with poor prognosis, and may play a crucial role in invasion and metastasis of colorectal carcinoma. Therefore, they may consider as a prognostic biomarkers and novel molecular therapeutic targets.

Keywords: Angiogenesis, growth factors, β 3 integrin, TF protein.

INTRODUCTION:

Pathogenesis of human malignancies is tightly linked with the vascular system and at a number of 'strategically' important levels [1]. In this regard, two processes stand out as particularly ubiquitous and important: formation of new blood vessels (tumour angiogenesis) and activation of the coagulation system (coagulopathy), [2].

Integrin is a transmembrane glycoproteins composed of non-covalently associated α - and β -chains which recognize proteins of the extracellular matrix (ECM). The importance of $\alpha v\beta 3$ in angiogenesis has been underscored based on the findings that $\alpha v\beta 3$ is prominently expressed on the surfaces of endothelial cells and is highly up regulated on angiogenic blood vessels such as those in solid tumors and in granulation tissue at the base of healing wounds [1]. Recent investigations have shown that high expression of integrin β 3 is positively correlated with invasion and metastasis of cancer cells and tumor angiogenesis [2, 3]. Tissue factor (TF) is an important paradigm and one of the central effectors of coagulation system and angiogenesis. TF - also known as coagulation factor III, thromboplastin,is a 47 kDa transmembrane

glycoprotein [4,5]. Constitutive TF expression is restricted to sub endothelial cells that only interact with blood when vascular integrity is compromised [6]. However, it is clear that during tumourigenesis, this strict regulation of TF expression is lost [7, 8]. Different studies showed a correlation between TF and angiogenesis [9, 10]. Zhang and his collegues found that tumor cells transfected to over express TF grew more rapidly, and established larger and more vascularized tumors than control or antisense transfectants in vivo [11]. Moreover, A significant correlation between TF expression and mocrovesseles density (MVD) was also found in prostate carcinomas [12], and hepatocellular carcinoma [13]. Tumors with higher TF staining showed higher MVD [13]. Thus the aim of the present study is to find if there is a prognostic significance for both of $\alpha v\beta 3$ integrin and TF through linking its expression level with various tumor pathological variables by using imunoflourecent technique.

MATERIALS AND METHODS

Patients and Sampling:

Fourty	patients	with	colorectal
adenocarcinoma,	who	were	confirmed

histopathologicaly, were included in this study. Their age were ranged from 20- 80 years. Paraffin embedded blocks of tumor and resection margins were retrieved along with the histopathological report of each patient from histopathological laboratory. For staging of the cancer, astler-coller staging system was adopted in this study [14]. In addition, resection margins were confirmed again to be free of malignancy. Adequate thin paraffin embedded sections (5µm thick) of tumor and resection margins were prepared on positively charged slides for the immunoflourecent Technique.

Direct Immunoflour ecent Detection of TF, and $\alpha\nu\beta3$ integrin.

Immunofluorescence is an antigen-antibody reaction where the antibodies are tagged (labelled) with a fluorescent dye and the antigen-antibody complex is visualized using ultra-violet (fluorescent) microscope. Fluorochromes are dyes that absorb ultra-violet rays and emit visible light. This process is called fluorescence. the fluorochromes used in this study, is fluorescein isothiocyanate (FITC), which is commonly used flourochrome. When fluorescein (FITC) is excited by a blue (wavelength 488nm) light, it will emit a green (520nm) colour.

The steps involved are: Fixation of smear on the slide, antigen unmasking by heat epitope retreval

methods by using water bath and epitope retrival solution with 6pH. Fallowed by treating the samples with the fallowing flourecene labeled monoclona antibody;

- 1. mouse anti-human TF (Santa cruz, USA),
- 2. mouse anti-huma $\alpha v\beta 3$ integrin (Santa cruz, USA).

After incubation time (1 hour), washing step was done to remove unbound excess labeled antibody and visualization under fluorescent microscope. When viewed under fluorescent microscope, the field is dark and areas with bound antibody fluoresce green. The scoring of posative cells depend on mean expression level per high powe field.

RESULTS

Tumor Sites versus their Resection Margins

According to immunoflourecent staining technique, Table 1 showed the mean score of $\alpha\nu\beta3$ integrin, mean expression level of TF in colorectal tissues of patients and control group. Mean $\alpha\nu\beta3$ integrin expression level was significantly higher in patients than in control group 74.31429±2.713466 % versus 22.55556±1.134987 %, (P<0.001), moreover mean TF count was significantly higher in patients than in control group 76.47059± 2.692649 versus 25.33333± 0.987421 (P<0.001) respectively, as shown in table [1].

Table 1 av83 integrin	and TF protein a	voression in tumor s	itas and thair resoction	margins, based on t Test
Table Luvps integrin	, and ir proteine	expression in tumor s	nes and their resection	i margins, based on t rest

sampla	No of samples	Integrin	TF
sample		Mean \pm SE	Mean \pm SE
Tumor	40	74.31429±2.713466	76.47059± 2.692649
control	40	22.55556±1.134987	25.33333 ± 0.987421
P value		<0.001	<0.001

Correlation among Protein Expression of $\alpha\nu\beta3$ and VGF with Different Histopathological Variables

 $\alpha\nu\beta3$ and TF protein expression in colorectal adenocarcinoma were also analyzed against the different pathological variables of the tumors based on Spearman's correlation. As shown in Table 2, and 3, current study demonstrated that there were significant correlations between both $\alpha\nu\beta3$ and TF expression with tumor stage (P< 0.05, P< 0.05); and grade (P<0.05, and P< 0.05) respectively, depending on mean expression level. Moreover, a significant differences were found when we compare the expression level of both markers according to L.N involvement (P<0.05, P<0.05 respectively) table (4).

Table 2: Expression	pattern of avß3 an	nd TF along with	tumor stage of CRC	C, based on spe	earman's correlation (rs)
---------------------	--------------------	------------------	--------------------	-----------------	---------------------------

Stage	No.	Integrin	TF
Stuge	1101	Mean \pm SE	Mean \pm SE
А	7	51.33 ± 2.33	45.00 ± 3.20
В	11	67.60 ± 2.67	68.60 ± 2.32
С	14	85.45 ± 2.01	82.36 ± 1.89
D	8	96.50 ± 0.68	92.39 ± 0.59
* (P<0.05).			* (P<0.05).

Ibrahim Abdulmajeed Altamemi., Sch. J. App. Med. Sci., March 2016; 4(3C):793-797

The second secon			······································	
Grade	Na	No. integrin	integrin	TF
Glade	110.	Mean \pm SE	Mean \pm SE	
WD	10	52.80 ± 4.57	53.50 ± 4.99	
MD	18	74.47 ± 3.18	74.94 ± 3.74	
PD	12	92.85 ± 2.84	85.60 ± 2.57	
	* (P<0.05).		* (P<0.05).	

Table 3: Expression pattern of ανβ3and TF along with tumor grade of CRC, based on spearman's correlation (rs)

Table 4: Expression pattern of αvβ3and TF along with L.N involvement of CRC, based on spearman's correlation

(rs)				
LN	No.	integrin	TF	
LIN	110.	Mean \pm SE	Mean \pm SE	
Free	14	64.90 ± 3.85	59.75 ± 3.46	
Involved	26	90.11 ± 1.74	86.57 ± 1.60	
* (P<0.05).			* (P<0.05).	

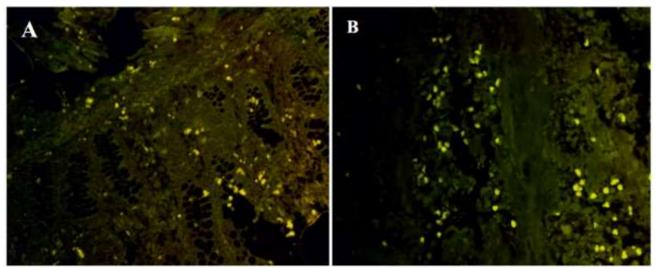

Fig 1: Immunoflourecent staining of TF (A), and β3 integrin (B), in colorectal adenocarcinoma section by FITC flouro chrome (Green color) with dark background. Magnification power (40X).

DISCUSSION

Current study had demonstrated a significant over expression of $\alpha\nu\beta3$, and TF protein expression in tumor tissue in compares with their resection margins (p<0.05, and p<0.05) respectively, table (1). This observation came in compatible with previously published data which mentioned that $\alpha\nu\beta3$ is positively correlated with angiogenic activity, invasion, and metastasis, [17]thus, it consider the leading edge of liver metastasis.

Moreover, current study showed that integrin β 3 expression rate was significantly associated with tumor stage, poor differentiation, and lymphoid node invasion, (P<0.05, P< 0.05&P<0.05) respectively; table (18-20). Thus, it came with previous studies; they mentioned that an over expression of β 3 integrin generally appears to be positively correlated with tumorigenicity. For example, expression of the β 3 integrin subunit in melanoma in situ has been found to correlate with tumor thickness, the ability to invade and metastasize, and poor prognosis [21]. Also, increased

expression of integrin β 3 in gastric cancer influenced the adhesion between tumor cells and ECM. B3 integrin may influence signal transduction, thereby changing the biological behavior of tumor cells, and enhancing the potency of infiltration and migration [22]. Previous studies have shown that integrin $\alpha\nu\beta_3$ is minimally expressed on resting or normal blood vessels, but is significantly up-regulated in vascular cells within human tumors, and has been implicated in tumorinduced angiogenesis [23, 24]. Unligated integrin can act as a negative regulator of cell survival, initiating a process of "integrin mediated death" [25].

The immunoreactivity of TF in colorectal cancer with L.N metastasis (Dukes' stage C) or with liver metastasis (Dukes' D) was significantly higher than in tumors without L.N or liver metastasis (Dukes' A, and B). These data suggest that there is a close relationship between TF and colorectal tumor metastasis. Several reports demonstrated that TF is involved in hematogenous metastasis of cancer cells [26, 27] and indirectly in tumor growth via its effect on angiogenesis [28]. TF from tumor cells induces fibrin formation where cancer cells are trapped to initiate a new site of tumor growth [29]. TF-mediated thrombin generation activates cell growth by acting on thrombin receptor [30]. Mastuda et al.; demonstrated direct receptor function of TF evoked by ligand (FVIIa/VII) binding [31]. Neutralization of TF function in a human melanoma cell by anti-TF antibodies inhibits tumor adherence and local growth in severe combined immuno deficient mice [31]. It is conceivable that the relationship between TF expression and tumor cell progression of CRC depends on increases angiogenesis induced by TF. Collectively, both of β 3 integrin and TF expressed by cancer cells appears to act as both a regulatory target and an important mediator of oncogene driven tumor growth and neovascularization. Which might act as a target for immune modulation therapy of cancer patients?

REFERENCES

- 1. Tehrani M, Friedman TM, Olson JJ, Brat DJ; Intravascular thrombosis in central nervous system malignancies: a potential role in astrocytoma progression to glioblastoma. Brain Pathol 2008; 18(2):164–71.
- Kerbel RS; Tumor angiogenesis. N Engl J Med 2008; 358:2039–49.
- 3. Brooks PC, Clark RA, Cheresh DA; Requirement of vascular integrin alpha v beta 3 for angiogenesis. Science 1994; 264: 569- 571.
- Hood JD, Cheresh DA; Role of integrins in cell invasion and migration. Nat Rev Cancer 2002; 2: 91-100.
- Hwang R, Varner J; The role of integrins in tumor angiogenesis Hematol Oncol Clin North Am 2004; 18: 991-1006.
- 6. Fisher KL, Gorman CM, Vehar GA, O'Brien DP, Lawn RM; Cloning and expression of human tissue factor cDNA. Thromb Res 1987; 48:89-99.
- 7. Morrissey JH, Fakhrai H, Edgington TS; Molecular cloning of the cDNA for tissue factor, the cellular receptor for the initiation of the coagulation protease cascade. Cell 1987; 50:129-135.
- Abe K, Shoji M, Chen J, Bierhaus A, Danave I, Micko C, *et al.*; Regulation of vascular endothelial growth factor production and angiogenesis by the cytoplasmic tail of tissue factor. Proc Natl Acad Sci U S A1999; 96:8663-8668.
- Bluff JE, Brown NJ, Reed MWR, Staton CA; Assessment of angiogenesis, vascular endothelial growth factor and tissue factor in human breast Cancer [abstract]. Microcirculation 2007; 14:P638.
- 10. Staton CA, Chetwood AS, Cameron IC, Cross SS, Brown NJ, Reed MW; The angiogenic switch occurs at the adenoma stage of the adenoma carcinoma sequence in colorectal cancer. Gut 2007; 56:1426-1432.

- 11. Nakasaki T, Wada H, Shigemori C, Miki C, Gabazza EC, Nobori T *et al.;* Expression of tissue factor and vascular endothelial growth factor is associated with angiogenesis in colorectal cancer. Am J Hematol 2002; 69(4):247–54.
- Fernandez PM, Rickles FR; Tissue factor and angiogenesis in cancer. Curr Opin Hematol 2002; 9:401 – 6.
- Koomagi R, Volm M; Tissue-factor expression in human non-small cell lung carcinoma measured by immunohistochemistry: correlation between tissue factor and angiogenesis. Int J Cancer 1998; 79:19 – 22.
- 14. Abdulkadir SA, Carvalhal GF, Kaleem Z, Kisiel W, Humphrey PA, Catalona WJ *et al.;* Tissue factor expression and angiogenesis in human prostate carcinoma. Hum Pathol 2000; 31(4):443–7.
- 15. Poon RT, Lau CP, Ho JW, Yu WC, Fan ST, Wong J; Tissue factor expression correlates with tumor angiogenesis and invasiveness in human hepatocellular carcinoma. Clin Cancer Res 2003; 9:5339–45.
- 16. Astler VB, Coller FA; The prognostic significance of direct extension of carcinoma of the colon and rectum. Ann Surg, 1954; 139: 846-847.
- 17. Liang JF, Wang HK, Xiao H, Li N, Cheng CX, Zhao YZ, *et al.;* Relationship and prognostic significance of SPARC and VEGF protein expression in colon cancer. JExpClin Cancer Res 2010; 29:71.
- 18. Carmeliet P, Jain RK; Angiogenesis in cancer and other diseases. Nature 2000; 407: 249–257.
- Yancopoulos GD, Davis S, Gale NW, Rudge JS, Wiegand SJ, Holash J; Vascular-specific growth factors and blood vessel formation. Nature 2000; 407: 242–248.
- Hynes RO, Bader BL, Hodivala-Dilke K; Integrins in vascular development. Braz. J. Med. Biol. Res. 1999; 32: 501–510.
- Trikha M, Timar J, Zacharek A, Nemeth JA, Cai Y, Dome B, *et al.*; Role for β3 integrins in human melanoma growth and survival. Int. J. Cancer 2002; 101: 156-167.
- 22. Mizejewski GJ; Role of integrins in cancer: survey of expression patterns. ProcSocExpBiol Med 1999; 222: 124-138.
- 23. Cooper CR, Chay CH, Pienta KJ; The role of alpha (v) beta (3) in prostate cancer progression. Neoplasia2002; 4: 191-194.
- 24. Reinmuth N, Liu W, Ahmad SA, Fan F, Stoeltzing O, Parikh AA, *et al.;* Alphavbeta3 integrin antagonist S247 decreases colon cancer metastasis and angiogenesis and improves survival in mice. Cancer Res 2003; 63: 2079-2087.
- 25. Stupack DG, Puente X.S, Boutsaboualoy S, Storgard CM, Cheresh DA; Apoptosis of adherent

cells by recruitment of caspase-8 to unligated integrins. J. Cell Biol. 2001; 155: 459–470.

- 26. Muller BM Reisfeld RA, Edgington TS Ruf W; Expression of tissue factor by melanoma cells prompts efficient hematogenous metastasis. Proc Natl Acad Sci USA 1992; 89: 11832-11836.
- 27. Bromberg ME, Konigsgerg WH, Madisons JF, Pawashe A, Garen A; Tissue factor prompts melanoma metastasis by a pathway independent of blood coagulation. Proc Natl Acad Sci USA 1995; 92: 820-8209.
- Shoji M, Hancock WW Abe K, Micko C, Casper KA, Baine RM, Wilcox JH, *et al.*; Activation of coagulation and angiogenesis in cancer. Immunohistochemical localization in situ of clotting proteins and vascular endothelial growth

factor in human cancer. Am J Pathol. 1998; 152: 399-411.

- 29. Grimstad IA, Prydz H; thromboplastin releases, but, not content correlates with spontaneous metastasis of cancer cell. Int J of cancer 1998; 41: 427-431.
- 30. Fisher EG, Ruf W Mullers BM; Tissue factor initiated thrombin generation activates the signaling thrombin receptor on malignant melanoma cells. Cancer Res 1995; 5(1): 1629-1632.
- 31. Masuda M, Nakamura S, M Urakami T, Koniyama Y, Takahashi H; Association of tissue factor with γ chain homodimer of the IhE receptor type I in cultured human monocytes. Eur J Immunol 1996; 26: 2529-2532.