Scholars Journal of Applied Medical Sciences (SJAMS)

Sch. J. App. Med. Sci., 2016; 4(7E):2636-2642 ©Scholars Academic and Scientific Publisher (An International Publisher for Academic and Scientific Resources) www.saspublishers.com

DOI: 10.36347/sjams.2016.v04i07.071

Original Research Article

A Histomorphological Study of Intestine Resections at a Rural Tertiary Care Centre

Dr Prashant Basavaraj Mahalingashetti¹, Dr Y J Viswanatha Reddy², Dr Vijay A³, Dr Sai Chandhana Gali⁴ ^{1, 2}Assistant Professor, ^{3, 4}Resident, Department of Pathology, P.E.S. Institute of Medical Sciences and Research, Kuppam, Andhra Pradesh 517425, India

*Corresponding author

Dr Prashant B Mahalingashetti

Email: pmshetti49@gmail.com

Abstract: Technological advancement like chromoendoscopy, autofluorescence and magnification endoscopy has propelled usage of endoscopy for pre-operative diagnosis. Intestine resection now accounts for less than 1% of all surgeries. Despite these a death rate of 1.1% due to acute abominal conditions compells to look at indications and pathological features of associated diseases. Clinical details for all the 27 patients who had undergone intestinal resection were collected. The specimens were formalin fixed and examined. Microscopic features were recorded from the evaluation of sections. Out of 27 specimens, 13 were small intestinal resections. Ischemic bowel disease and perforation were common in small intestine and adenocarcinoma was common in large intestine. Uncommon pathologies like synchronous ampullary carcinoma and rectal carcinoma, a case of intestinal lipoma and inflammatory myofibroblastic tumors were included in collective. Peritonism following blunt injury should direct investigation for perforation. Aaggressive surgical approach is commonly resorted to in Ischemic bowel disease.

Keywords: Intestinal resection, Ischemic bowel disease, Perforation, Ampullary carcinoma, Synchronous tumors

INTRODUCTION:

The global estimated number of surgeries done in 2012 was 319.2 million. The expected range of operations calculated based on health expenditure for the year 2012 in India was roughly 9801319 -12556488 [1]. A population based survey in India has revealed 1.1% of deaths from acute abdominal conditions contributing to 72, 000 deaths in 2010. Surgery for abdominal conditions and injuries at emergency ward are the most efficient cost-effective public health intervention [2]. Improving surgical capacity at the district hospital is among the world's top priorities as nearly a billion people lack access to basic surgical care [3]. We designed this descriptive histomorphological study of intestine resection specimens to give an insight into anatomical distribution of intestinal lesions, common age group they present, etiology and the spectrum of histological features.

MATERIALS AND METHODS:

A total of 27 consecutive specimens of intestinal resection were received in 18 months for pathological evaluation from July 2012 to December 2013. Details from requisition forms and relevant clinical details from records were collected. Resected specimens were fixed

in formalin and detailed gross anatomical features were recorded. Tissue blocks from representative areas were processed. The slides were evaluated for underlying pathology.

RESULTS:

Anatomically, 13(48%) were small intestine resections; seven were each of large intestine and ileocolectomy resections. Age of the patients ranged between 9 to 84 years with a mean age of 51 years (Table 1). 45% of cases had ischemic bowel disease followed by 30% cases with adenocarcinoma (Table 2). Seven cases of perforation and two cases of stromal neoplasm were also included. While ischemic bowel disease and perforation were common in small bowl, adenocarcinoma was common in large bowl. Ischemic bowel disease was distributed equally in all age groups. 80% of all adenocarcinoma were seen in elderly. A lone case of adenocarcinoma in mid-adulthood with signet ring morphology suggestive of Micro satellite instability - high (MSI-H) was seen. A case of coexistent rectal adenocarcinoma and per-ampullary carcinoma of pancreato-biliary type was also included. Both the cases of stromal neoplasm, Lipoma and Inflammatory myofibroblastic tumor were seen in small

bowel (Figure 1). Pain abdomen was the common presenting symptom in ischemia (7/9) and perforation (7/7). Constipation and distension abdomen were the other common symptoms in ischemic cases (5/9).

History of black colored stools was exclusively seen in adenocarcinoma cases (4/8). The case of jejunal lipoma was detected incidentally on radiology. Relevant gross and microscopic features are summarized in Tables 3-5.

Age (years)	Ischemia	Perforation	Adeno Carcinoma	Stromal Neoplasm	Entero- cutaneous fistula	Total
1 - 20	1	1	_	_	-	2
21-40	3	_	1	_	_	4
41-60	3	5	3	1	1	13
61-80	2	1	3	1	_	7
≥81	_	_	1	_	_	1
Total	9	7	8	2	1	27

Table 1: Age distribution among patients with intestinal resection

Table 2: Distribution of pathologies in intestine specimens

	Small	Large intestine	Ileo –	Total
	intestine		caecal	
Ischemic Bowel	4	1	4	9
Disease				
Perforation	6	_	1	7
Adeno carcinoma	1	7	_	8
Stromal neoplasms	2	_	_	2
Fistula	1	_	_	1
Total	14	8	5	27

Table 3: Profile of Specimens with Ischemic bowel disease

Lab no	Age	Site	Length	Cause	OT FINDIN	Infarct		
					Adhesion	Peritoneal	Perforation	
						effusions		
137/12	40	SI	210	Vasculitis				Transmural
281/12	60	SI	140	SMA		Purulent		Transmural
				thrombosis				
1516/12	59	SI	8	Umbilical	+	Serous		Transmural
				hernia				
1736/12	65	SI	65	Incisional	+	Serous		Mural
				hernia				
1801/11	11	IL-C	60	Sepsis	+	Purulent		Mural
3428/12	30	LI	25	Assault		Blood	+	Mural
2635/11	50	IL-C	69			Feculent	+	Transmural
1396/12	25	IL-C	39			Serous	+	Transmural
4550/11	70	IL-C	30			Feculent	+	Transmural

Table 4: Clinico-pathological profile of intestinal perforation

Sr no	Lab no	Age	Cause	No of perforations	Site	Length (cm)	Peritoneal effusion
1	357/11	45	Trauma	Single	Ileum	18	
2	2038/11	50	Trauma	Multiple	IL-C	275	Fecal
3	5003/11	50		Single	Ileum	14	Fecal
4	5288/11	49	Trauma	Transection	Jejun	8	Blood
5	566/12	9	Trauma	Multiple	Ileum	10	Fecal
6	705/12	55	Trauma	Single	Ileum	13	Fecal
7	2728/12	62	Diverticula	Single	Jejun	10	Fecal

			ble 5: Pathologi	cal Profile (1						•
SN	Ag	Туре	Site	Tumor	Lengt	LVI	PNI	Mar	Nod	TNM	Outco
	e			size(cm)	h of			gin	al	stage	me
					speci				statu		
					men				S		
2	60	Adenocarcinoma	Duodenum	3X4	6	_	_	Ι	0	T2N0	
1	60	Mucinous adenocarcinoma	Rectum	7X6	37	+	-	Ι	0	T3N0	
3	84	Adenocarcinoma	Biliary + Rectum	3X3	6	+	-	Ι	0	T1N0	Poor
4	67	Adenocarcinoma	Sigmoid colon	4.5X3.5	12	+	_	Ι	2	T3N1	
5	49	Adenocarcinoma	Descending colon	4.5X3.5	16	-	+	Ι	3	T3N1	
6	67	Adenocarcinoma	Ascending colon	6X4	7	+	-	Р	0	T3N0	Poor
7	75	Adenocarcinoma	Recto-sigmoid junction	8X2.5	21	_	+	Ι	0	T3N0	
8	35	Signet ring carcinoma	Rectum	3x4	22	_	+	Ι	21	T3N2	

. .

Mahalingashetti PB et al., Sch. J. App. Med. Sci., July 2016; 4(7E):2636-2642

DISCUSSION:

A higher number of small intestinal resection in our study correlates with the previous studies [4]. High number of the intestinal pathologies such as ischemia and perforation in our study which is commoner in small bowel explains the high number of small intestine resection.

Ischemic bowel disease is classified as occlusive and non-occlusive according to pathogenesis of the disease [5]. Five out on nine patients with intestinal ischemia were aged more than 41. The incidence of acute mesenteric ischemia increases with age [6]. The occlusive vascular diseases like thrombosis and embolism are frequently seen in later decades.

Two cases of ischemic bowel were attributed to hernia. A case of recurrent small bowel ischemia in a 40 year male was diagnosed provisionally as Vasculitis. Thrombus was noted intra-operatively in Superior mesenteric artery (SMA) in a case. As vascular occlusion is better tolerated by mesenteric circulation due to the extensive collateral circulation [6, 7]. intestinal ischemia frequently is caused by nonocclusive processes, such as sepsis, cardiac insufficiency and drugs (digitalis) [5, 8]. Less frequently, patients with non-occlusive mesenteric ischemia may not have clear risk factors as in four of our cases [7].

The case with SMA thrombosis had longest segment of intestine resected. Thrombosis is seen at the origin of SMA trunk, while vascular occlusion due to other causes is usually distal to origin of pancreatico-duodenal artery from SMA. Hence stomach, duodenum and jejunum are spared in latter cases [6, 7].

Grossly, the ischemic segment displays the characteristic dull grey surface, thinned out flappy

friable walls and effaced mucosal folds (Figure 2a). Gangrenous segment appeared blue black. Histologically, mucosal infarction was seen in all cases (Figure 2b). Three-fourth of the intestinal blood flow is directed to mucosa to support its high metabolic rate. As mucosal supply is critical, mucosal ischemia is evident first [5-7]. Mucosal ischemia allows bacterial translocation across the barrier [6]. Two of our cases were associated with purulent peritoneal effusion. The extent of infarct varied, transmural infarct was seen in most cases (Figure 2c). Consequent perforation was seen in four cases as secondary pathology. Frank peritonitis with sero-sanguinous, purulent or feculent effusion was evident in most cases. Peritonitis or hemorrhagic effusion denotes advanced ischemia and gangrene [6]. All the cases displayed coagulative necrosis on microscopy, while the case of umbilical hernia showed hemorrhagic necrosis of intestinal wall. Mesenteric vein occlusion, though less frequent results in hemorrhagic necrosis (Figure 2d) [8].

Presence of peritonitis and the intent to respect the ischemic segment substantiated surgery in all cases. As intra-operative assessment of bowel viability is often inaccurate [7], histological evaluation provides the confirmatory diagnosis.

Trauma, hernia and gangrene are the common underlying causes for intestinal perforation in adults. As terminal ileum was the commonest site for perforation celiotomy was performed in all cases. Surgical resection will not only provide sufficient material for pathological examination, but also allows removal of diseased area [9].

Jejunal diverticulosis is rare with an incidence of 0.25%-1% among general population. Small bowel diverticula are frequently seen in the elderly with a slight male predominance [10]. Uncoordinated peristalsis is thought to cause these diverticula distributed along points of perforation of intestinal wall by blood vessels [9]. The varied clinical presentation and rarity make pre-operative diagnosis unlikely. Therefore, they are likely to be surprise finding on laparotomy as in our case. Perforation is rare due to low intra-luminal pressure [10].

The most common cause of small intestinal perforation is typhoid [4]. In a study by Chaudhary et al.; out of 646 typhoid patients with enteric perforation, primary ileostomy was done in 410 (64.06%), primary closure in 212 (33.12%) and resection in 24 cases [11]. Typhoid enteric perforation was not seen in our case series as surgical resection for enteric perforation is rarely resorted to. The rate of perforation in typhoid varies from 5.3% to 17.9% according to large series [9]. The median age of 27 patients enrolled in a study of typhoid with intestinal perforation was 23 years [12]. This contrasts with median age of 50 years in our study group of patients with perforation. No etiology could be ascertained in a case of ileal perforation. Histological evaluation from edge of perforation showed no significant pathology (Figure 3a). Similar cases have been registered by Yusuf et al.; The authors postulate that such perforation could be result of chronic ischemia or drugs [4].

Six out of seven colorectal carcinoma cases were aged more than 50 years. The incidence of colorectal carcinoma increases with age with more than 90% of cases diagnosed in patients older than 50 years [13]. Left sided adenocarcinomas were commoner with five cases of recto-sigmoid and one case of descending colon. These findings conformed to results of a study by Rasool et al.; who found left sided adenocarcinoma in 63.23% of their cases [13, 14]. All cases showed ulceroproliferative type of growth. Sulegaon et al.; stated that 57.37% cases of large intestinal adenocarcinomas were typed as moderately differentiated [15]. Similarly, three of our colorectal adenocarcinomas were moderately differentiated and two were typed as well differentiated (Figure 3b). One case each of mucinous adenocarcinoma and signet ring adenocarcinoma suggestive of MSI-H histology were encountered (Figure 3c and 3d). Other histological features suggestive of MSI-H include medullary phenotype, Crohns like lymphocytic infiltrate, tumor infiltrating lymphocytes etc [16].

The present study includes a rare case of synchronous ampullary carcinoma and rectal adenocarcinoma in an 81 year old male. A case series of five ampullary carcinomas associated with other malignancies by Eriguchei *et al.;* also highlighted the

incidence of this tumor in late elderly [17]. Twenty similar cases have been reported in literature in the past [17, 18]. A pancreato-duodenectomy for ampullary carcinoma and curative abdomino-perineal resection for rectal adenocarcinoma was offered for our patient. The other commonly associated malignancies along ampullary carcinoma include prostatic carcinoma, gastric carcinoma, colon carcinoma, bile duct and pancreatic carcinoma, urothelial carcinoma, lung carcinoma etc [17]. Analysis of SEER program data from 1973-1999 shows a total of 30 among 2043 cases of ampullary carcinoma to develop synchronous or metachronous colon carcinoma [18]. Such association may be manifestation of hereditary cancer syndrome or non-familial [13, 19]. We report both the tumors as synchronous because both ampullary and rectal carcinoma were histologically distinct. No evidence to support familial polyposis colon syndrome was noticed sigmoidoscopy or intra-operatively. on Immunohistochemistry for Mismatched repair gene was ordered. The tumor tissue was found negative for MLH1 but nuclear positivity was seen for PMS2, MSH2 and MSH6. Negative for MLH1 signifies high frequency of micro-satellite instability (MSI-H). MSI-H could be the result of sporadic or heritable mutations. Further molecular testing for methylation of MLH1 promoter region is suggested to rule out sporadic mutations [20]. The patient succumbed during postoperative care. Our case conforms to the poor outcome of such associations highlighted in earlier reports [17].

Periampullary carcinoma may have their origin from pancreas, common bile duct, ampulla of vater or duodenum. Often it is difficult to determine the precise origin of the tumor and hence the pathogenesis [21, 22]. Serial section and histological evaluation revealed the origin of tumor to be bile duct (Figure 4a). Histologically, the ampullary tumors are classified as either "intestinal" or "pancreato biliary" applying revised Albores-Saavedra criteria. Other less common types are mixed, mucinous, papillary, clear cell, signet ring carcinoma and poorly differentiated type [22, 23]. The pancreato biliary tumors have tumor cells arranged in simple or branching glands and small nests surrounded by desmoplastic stroma (Figure 4b). The intestinal type typically shows tall pseudo stratified columnar epithelium, nests and cribriform area, mucin resembling colon carcinoma [21]. This classification bears prognostic significance too [22]. Westgaard et al.; in a study of 114 periampullary carcinoma showed that pancreato biliary differentiation had a hazard ratio of 3.1 indicating increased probability of death [21]. The poor outcome in our case is in line with these observations.

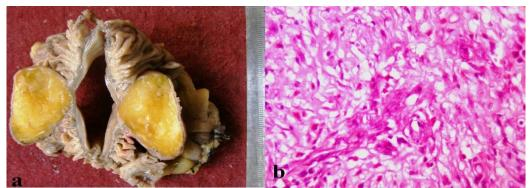

Fig 1: a, Gross feature of submucosal lipoma in jejunum with circumscribed, yellow, homogenous cut surface. b, Microscopic appearance of Inflammatory myofibroblastic tumor displays plump spindled cells having vesicular nuclei arranged indiscreptly and inflammatory infiltrate (H&E, X400).

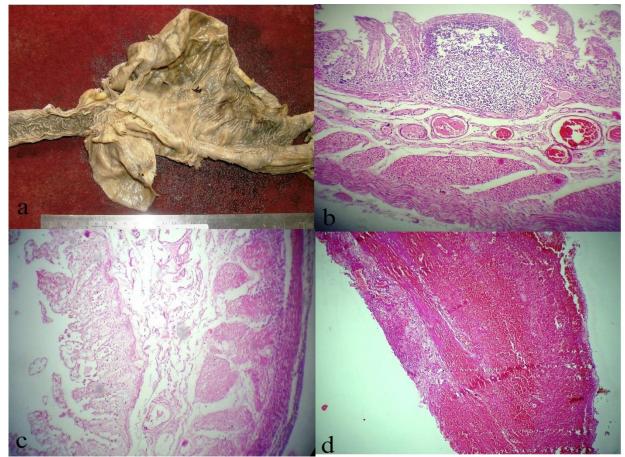

Fig 2: a, Gross features of ischemic bowel shows thinned out flappy wall. b, Photomicrograph of mucosal infarct with denudation of mucosal epithelia. Note the underlying viable muscularis coat(H&E, X400). c, Transmural infarct shoes necrosis of all the layers (H&E, X400). d, Hemorrhagic necrosis displays extravasation of blood and necrosis within wall(H&E, X400).

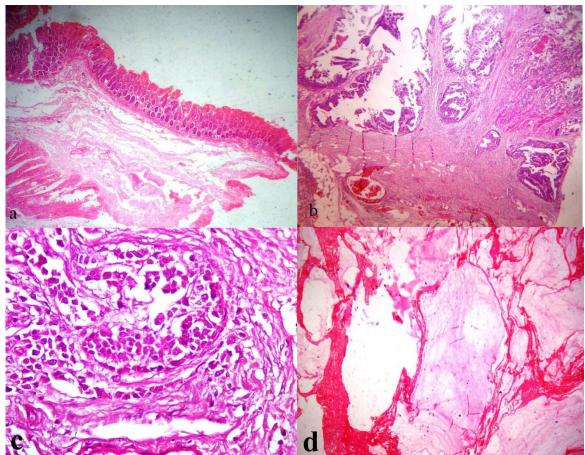

Fig 3: a, Microscopy in a case of spontaneous perforation shows no significant abnormalities (H&E, X100). b, Well differentiated adenocarcinoma displays infiltrating glands lined by malignant cells (H&E, X400). c,
Infiltrating tumor composed of sheets of cells having eccentric nucleus suggestive of Signet ring cell carcinoma (H&E, X400). d, Mucinous carcinoma typically shows large dissecting pools of mucin (H&E, X100).

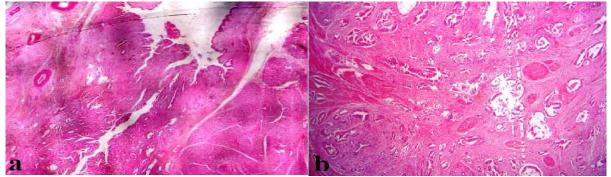

Fig 4: a, Whole slide microscopic photograph shows the infiltrating tumor arising from distal bile duct (H&E, X100). B, Pancreato-biliary phenotype of ampullary carcinoma displays glands lined by monolayered malignant cells surrounded by desmoplastic stroma (H&E, X400).

CONCLUSION:

Our study highlights the higher prevalence of ischemia and perforation amongst other intestinal pathologies presenting as acute abdomen. Mesenteric ischemia should be suspected in an elderly patient with peritoneal effusion and abdominal pain. Perforation of small bowel is commoner following blunt trauma. Periampullary structures may be distorted due to the presence of tumor. Though determination of tumor origin is difficult, a section through the tumor and parallel to duct can help. Synchronous or metachronous malignancy should be considered in patients with ampullary carcinoma.

REFERENCES:

1. Weiser TG, Haynes AB, Molina G, Lipsitz SR, Esquivel MM, Leitz TU; Size and distribution of the global surgery in 2012. Bull World Health Organ 2016; 94:201-9F.

Mahalingashetti PB et al., Sch. J. App. Med. Sci., July 2016; 4(7E):2636-2642

- Dare AJ, Kamstra JS, Patra J, Fu SH, Rodrigez PS, Hsiao M *et al.;* Deaths from acute abdominal conditions and geographical access to surgical care in India: a nationally representative spatial analysis. Lancet Global Health 2015; 3: e646-53. [Online]. Available from:http://www.thelancet.com/pdfs/journals/l anglo/PIIS2214-109X (15)00079-0.pdf [Accessed 14th July 2016].
- Hedges JP, Mock CN, Cheria MN; The Political Economy of Emergency and Essential Surgery in Global Health. World J Surg 2010; 34:2003-6.
- Yusuf NW, Iqbal S, Sarfraz R, Sohail SK, Imran M; Spectrum of pathologies in cases of intestinal obstruction and perforation based on histopathological examination of resected intestine – report from a third world country. Pak J Med Sci 2014; 30:373-9.
- 5. Vollmar B, Menger MD; Intestinal ischemia/reperfusion: microcirculatory pathology and functional cconsequences. Langenbecks Arch Surg 2011; 396:13-29.
- 6. Menon NJ, Amin AM, Mohammed A, Hamilton G; Acute Mesentric Iscaemia Acta Chir Belg 2005; 105:344-54.
- Oldenberg WA, Louis Lau L, Rodenberg J, Edmonds HJ, Burger CD; Acute Mesentric Ischemia A clinical review. Arch Intern Med 2004; 164:1054-62.
- Cerqueira NF, Hussani CA, Yoshida WB; Patholophysiology of mesenteric ischemia/reperfusion: a review. Acta Cir Bras 2005; 20:336-43.
- Rajagopalan AE, Pickleman J; Free perforation of the small intestine. Ann Surg 1982; 196:576-9.
- Patel VA, Jefferis H, Spiegelberg B, Iqbal Q, Prabhudesai A, Harris S; Jejunal diverticulosis is not always a silent spectator: A report of 4 cases and review of the literature. World J Gastroenterol 2008; 14:5916-9.
- 11. Chaudhary P, Kumar R, Munjewar C, Bhadana U, Ranjan G, Gupta S *et al.;* Typhoid ileal perforation: a 13 year experience. Healthc Low Resour Settings 2015; 3:1-3.
- 12. Chanh NQ, Everest P, Khoa TT, House D, Murch S, Parry C *et al.;* A clinical, microbiological and pathological study of intestinal perforation associated with typhoid fever. Clin Infect Dis 2004; 39:61-7.
- 13. Rasool M, Mubben B, Andrabi RS, Hamid S, Rasool Z, Shah P *et al.*; Histopathological study of neoplastic lesions of large intestine in Kashmir valley, India. Int Res J Medical Sci. 2015; 3:1-5.
- 14. Cappell MS; The pathophysiology, clinical presentation and diagnosis of colon cancer and

adenomatous polyposis. Med Clin N Am 2005; 89:1-42.

- 15. Sulegaon R, Shete S, Kulkarni D; Histological spectrum of large intestinal lesions with clinicopathological correlation. J Clin Diagn Res 2015; 9:30-34.
- Washington MK; Colorectal carcinoma: selected issues in pathologic examination and staging and determination of prognostic factors. Arch Pathol Lab Med 2008; 132:1600-7.
- 17. Eriguchi N, Aoyagi S, Tamae T, Nishimura K, Hamada S, Kawabata *et al.;* Carcinoma of the ampulla of vater associated with other malignancies. Kurume Med J 2001; 48:255-9.
- 18. Karayiannakis AJ, Kakolyris S, Kouklakis G, Xenidis N, Bolanaki H, Tsalikidis C *et al.;* Synchronous carcinoma of the ampulla of vater and colon cancer. Case Rep Gastroenterol 2011; 5:301-7.
- Rajalingam R, Javed A, Gondal R, Arora A, Nag HH, Agarwal AK; Non-familial double malignancy of the colon and ampulla of vater: a case report and review of literature. Saudi J Gastroenterol. 2012; 18:143-5.
- 20. Bartley AN, Hamilton SR, Alsabeh R, Ambinder EP, Berman M, Collins E *et al.;* Template for reporting results of biomarker testing of specimens from patients with carcinoma of the colon and rectum. Arch Pathol Lab Med 2014; 138:166-70.
- 21. Westgaard A, Tafjord S, Farstad JN, Cvancarova M, Eide TJ, Mathisen O *et al.;* Pancreatobiliary versus intestinal histologic type of differentiation is an independent prognostic factor in resected periampullary adenocarcinoma. 2008. [Online]. Available from:http://www.biomedcentral.com/1471-2407/8/170. [Accessed 12th June 2016].
- 22. Kohler I, Jacob D, Budzies J, Lehmann A, Weichert W, Schulz S *et al.*; Phenotypic and genotypic characterization of carcinomas of the papilla of vater has prognostic and putative therapeutic implications.Am J Clin Pathol 2011; 135:202-11.
- 23. Adsay V, Ohike N, Tajiri T, Kim GE, Krasinskas A, Balei S *et al.;* Ampullary region carcinomas – definition and site specific classification with delineation of four clinicopathologically and prognostically distinct subset in an analysis of 249 cases. Am J Surg Pathol. 2012; 36:1592-608.