# Scholars Journal of Applied Medical Sciences (SJAMS)

Sch. J. App. Med. Sci., 2017; 5(4C):1407-1410 ©Scholars Academic and Scientific Publisher (An International Publisher for Academic and Scientific Resources) www.saspublishers.com

DOI: 10.36347/sjams.2017.v05i04.037

Original Research Article

# Assessment of Congenital Coronary Artery Fistulas by Color Doppler Transthoracic Echocardiography: Report of 8 Cases

Fang Lei<sup>1</sup>, Yujing Yang<sup>1</sup>, Feng Lin<sup>2</sup>, Fugui Ruan<sup>2</sup>, Xianzhu Liang<sup>2</sup>, Jiangbin Sun<sup>2</sup>, Xingxing Peng<sup>3</sup>, Jianfei Song<sup>3</sup>, Zhenzong Du<sup>3</sup>, Haiyong Wang<sup>2</sup>\*

<sup>1</sup>Department of Ultrasound, the Affiliated Hospital of Guilin Medical University, Guilin 541001, China <sup>2</sup>Department of Cardiothoracic Surgery, the Affiliated Hospital of Guilin Medical University, Guilin 541001, China <sup>3</sup>Department of Cardiothoracic Surgery, the Second Affiliated Hospital of Guilin Medical University, Guilin 541199,

China

# \*Corresponding author

Haiyong Wang Email: <u>docwanghy@foxmail.com</u>

**Abstract:** Coronary angiography is the ideal tool for imaging the coronary anomaly, but the relation of coronary artery fistulas to other structures, and their origin and course, may not be sensitive. We evaluated the ability of color Doppler transthoracic echocardiography in the assessment of patients with coronary artery fistulas. Eight patients with CT angiography confirmed coronary artery fistulas were investigated by transthoracic echocardiography at affiliated Hospital of Guilin Medical University between January 2009 and June 2015. The right coronary artery was involved in 4 cases and the left coronary artery in 4. Four fistulas drained to the right ventricle, 3 to the right atrium, and 1 to the left ventricle. Coronary artery aneurysms, aortic valve prolapse with severe aortic regurgitation were involved in one patient. The diagnosis of coronary fistulas can usually be made by echocardiography with color flow mapping and CT echocardiography. Color Doppler echocardiography is useful to visualize shunt flows originating from the opening or in the precise localization of coronary artery fistulas.

Keywords: Coronary anomaly; congenital heart disease; Echocardiography

# **INTRODUCTION**

Coronary artery fistula is a rare congenital anomaly in which the involved coronary artery drainage into a cardiac chamber, pulmonary artery, or other structure. Elective closure has been recommended after some reports that patients with coronary artery fistula may develop complications such as congestive heart failure, myocardial ischemia, endocarditis or aneurysmal dilation during or after the second decade of life [1].

Coronary angiography is the gold standard for diagnosing coronary artery fistulas, but sometimes the exact proximal course of anomalous coronary arteries may be difficult to detect [2]. Coronary artery fistula can also be diagnosed by finding a dilated coronary artery by echocardiography, and its drainage can be detected by color flow mapping. We summrize our experience of coronary artery fistulas in 8 patients whose condition was prospectively diagnosed by color Doppler transthoracic echocardiography [3].

#### PATIENTS AND METHODS

Between January 2009 and June 2015, 8 patients with coronary artery fistula underwent surgery repair at affiliated hospital of Guilin Medical University. The study protocol was approved by the Institutional Review Board. Patient consent was not required because of the retrospective nature of the study.

Two-dimensional transthoracic echocardiography was performed to visualize a dilated coronary artery. Doppler color flow imaging was performed in all patients from the standard parasternal and apical approaches and nonstandard views when necessary. The luminal diameter of the main coronary arteries by twodimensional echocardiography was assessed as the distance between two walls of the coronary arteries (brightest points of the two parallel echoes) just distal to the ostia. We tried to determine whether a mosaiccolored flow or turquoise which was suggestive of

### Fang Lei et al., Sch. J. App. Med. Sci., Apr 2017; 5(4C):1407-1410

disturbed flow) was present in any of the four cardiac chambers. When turbulent flow was visualized, conventional single-gated pulsed Doppler echocardiography was performed guided by Doppler color flow imaging to verify the characteristics of flow velocities on spectral and audio output. For examining the timing of flow, M-mode Doppler color imaging was also performed.

The diagnosis of coronary artery fistula was made on the basis of clinical, surgical and pathological criteria. Of these, 4 were men, 4 were women, and mean age was 17 years. The right coronary artery was involved in 4 cases and the left coronary artery in 4. Four fistulas drained to the right ventricle, 3 to the right atrium (figure 1), and 1 to the left ventricle. Coronary artery aneurysm, aortic valve prolapse with severe aortic regurgitation was involved in one patient. A coronary artery fistula ligation procedure was done in 7 cases, a coronary artery fistula ligation + aortic valve replacement + coronary artery aneurysm resection in one case. The clinical data were collected from hospital records. Summary of patient's data see Table 1.

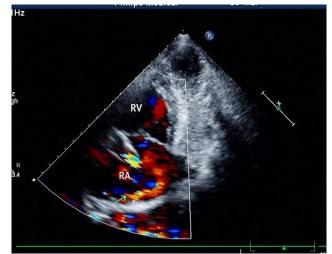

Fig 1: A fistula originating from the right coronary artery and terminating into the right atrium (arrows).

Table 1: Summary of patient's data							
Case	Age	Gender	Origin of	Drainage	Coronary	Combined with	Surgical
No.			CAF	site	artery disease	cardiac	procedure
						malformations	_
1	3	male	right coronary	right atrium			ligation
			artery				
2	10	female	left circumflex	right			ligation
				ventricle			
3	41	male	right coronary	right atrium			ligation
			artery				
4	54	male	right coronary	left ventricle	coronary	aortic valve	Aortic valve replacement
			artery		artery	prolapse right	and coronary artery
					aneurysm	coronary artery	aneurysm resection
5	0.8	female	left circumflex	right			ligation
				ventricle			C
6	2	male	right coronary	right atrium			ligation
			artery				
7	19	female	left coronary	right			ligation
			artery	ventricle			
8	6	female	left circumflex	right			ligation
				ventricle			

#### Table 1: Summary of patient's data

# RESULTS

All patients with coronary artery fistula had ligation or excision with the use of cardiopulmonary bypass. There were no intraoperative or postoperative complications. They were discharged home within 9 days after surgery. All patients are followed in the outpatient clinics no complaints and no recurrence of symptoms for more than 20 months. The first patient has completed to 7 years of follow up.

# DISCUSSION

Congenital coronary fistula is a relatedly rare coronary anomaly. Coronary artery fistulas are present in 0.002% of the general population and are documented in nearly 0.25% of the patients undergoing coronary angiography [4]. Unless very large and hemodynamically significant, coronary artery fistulas are usually asymptomatic in younger patients. Coronary artery fistulas are incidental findings during physical examination or angiographic evaluation for coronary diseases. With increasing age, symptoms begin to appearas intracardiac shunts, endocarditis, myocardial infarction, coronary aneurysm and even sudden death [1].

Coronary arterial fistulas most originate from the right coronary artery and commonly open into one of the right heart chambers. It may occur isolated or along with other congenital heart diseases. Clinical presentation is dependent on the magnitude of the coronary artery fistula connection. If a large fistula is present, coronary artery fistula could result in a significant left-to-right shunt with congestive heart failure and cardiomegaly in young age [5]. Large, hemodynamically fistulas should be closed electively at the time of diagnosis. The differential diagnosis includes persistent ductus arteriosus, ruptured sinus of aneurysm, aortopulmonary Valsalva window, pulmonary arteriovenous fistula, prolapse of the right aortic cusp with a supracristal ventricular septal defect, and systemic arteriovenous fistula [6]. Imaging techniques, all of which have limitations, are utilized for diagnosis and for planning before surgical or percutaneous interventions if closure of the coronary fistula is indicated.

Coronary angiography is the gold standard for detection and visualization of coronary artery fistulas because of its accuracy in defining the artery of origin, as well as the recipient vascular structure [7]. However, the drainage site and course of the coronary artery fistula are visualized less clearly by coronary angiography because of its two-dimensional imaging pattern [2]. Kacmaz and his colleagues recmmended that CT angiography may serve as an alternative noninvasive tool to visualise coronary artery anomalies, especially coronary artery fistulas coursing between two vessels, to detect origin, course, and the drainage site of coronary artery fistula through its excellent spatial resolution and ability to show relationship of anatomic structures [8].

Transthoracic echocardiography can display a dilated coronary artery, where the abnormality artery arises, and even the fistula itself, including the drainage into a chamber or vessel, in addition to a continuous turbulent systolic and diastolic flow [9]. Due to better echocardiographic windows in this young age group [10], transthoracic echocardiography is a primary diagnostic tool in most patients under 20 years of age, but not ideal for the patients older than 20 years old. Intraoperative transesophageal echocardiography with colour flow Doppler was used for precise location of the coronary artery fistula communication, selective demonstration of vessels feeding the coronary artery fistulas and documentation of abolition of blood flow without the need for cardiopulmonary bypass. Furthermore the effect of shunt occlusion on regional wall motion was also documented which the successful ligation of the fistula [11]. Furthermore, different perioperative imaging may be required. Intraoperative ECG monitoring is a very useful tool to guide and detect perioperative ischemic changes. TEE is also helpful to demonstrate wall motion abnormalities and confirm the complete ligation of the fistula [6]. Transesophageal echocardiography allows imaging of the proximal coronary arteries, measurement of coronary flow reserve, identification of coronary artery anomalies, and observation of wall motion during cardiac surgery. Because of the better resolution of higher frequency transducers and the proximity of the coronary arteries to the esophageal window, transesophageal echocardiography is emerging as a valuable method for evaluation of coronary artery The application of transesophageal disease. echocardiography in evaluation of coronary artery disease will continue to grow as technology improves [12].

Treatment includes transcatheter or surgical closure, which can provide the best results early in the early course of the disease [13]. Very small coronary artery fistulas in asymptomatic patients should be monitored because fistulas tend to grow with age. Transthoracic echocardiography should be performed annualy during the follow-up in these patients and decreasing the frequency in case of asymptomatic stable condition [14]. Nevertheless the growing potential of non-invasive techniques like transthoracic and

### Fang Lei et al., Sch. J. App. Med. Sci., Apr 2017; 5(4C):1407-1410

transesophageal echocardiography or cardiac imaging with magnetic resonance or computed tomography for identification and follow-up, transthoracic echocardiography is the best choice during the followup.

Having evaluated 8 patients with coronary artery fistulas, the current numbers are too low to determine the exact sensitivity of color Doppler transthoracic echocardiography compared with coronary CT angiography. But, color Doppler transthoracic echocardiography is still useful to visualize shunt flows originating from the opening or exit of a coronary artery fistula.

# **AUTHOR'S CONTRIBUTION**

Haiyong Wang and Fang Lei wrote the paper. Yujing Yang, Feng Lin, Xianzhu Liang, Xingxing Peng, Fugui Ruan, Jiangbin Sun, Jianfei Song and Zhenzong Du supervised the composition of the paper. All authors read and approved the final paper.

# ACKNOWLEDGEMENTS

This work was supported by Health Department of Guangxi Zhuang Autonomous Region Grant [Z2010273]. We thank Tianci Qian, Weiwei Luo and Xin Li for their contributions to this article.

# REFERENCE

- 1. Armsby LR, Keane JF, Sherwood MC, Forbess JM, Perry SB, Lock JE; Management of coronary artery fistulae. Patient selection and results of transcatheter closure. J Am Coll Cardiol. 2002 Mar 20; 39(6):1026-32.
- Kacmaz F, Isiksalan Ozbulbul N, Alyan O, Maden O, Demir AD, Atak R, Senen K, Erbay AR, Balbay Y, Olcer T, Ilkay E; Imaging of coronary artery fistulas by multidetector computed tomography: is multidetector computed tomography sensitive? Clin Cardiol. 2008 Jan; 31(1):41-7.
- Mangukia CV. Coronary artery fistula. The Annals of thoracic surgery. 2012 Jun 30; 93(6):2084-92.
- Raju MG, Goyal SK, Punnam SR, Shah DO, Smith GF, Abela GS; Coronary artery fistula: a case series with review of the literature. J Cardiol 2009 Jun; 53(3):467–72.
- 5. Koneru J, Samuel A, Joshi M, Hamden A, Shamoon FE, Bikkina M. Coronary anomaly and coronary artery fistula as cause of angina pectoris with literature review. Case reports in vascular medicine. 2011 Dec 11; 2011.

- Guray U, Guray Y, Ozbakir C, Yilmaz MB, Sasmaz H, Korkmaz S. Fistulous connection between internal mammary graft and pulmonary vasculature after coronary artery bypass grafting: a rare cause of continuous murmur. International journal of cardiology. 2004 Sep 30; 96(3):489-92.
- Vitarelli A, De Curtis G, Conde Y, Colantonio M, Di Benedetto G, Pecce P, De Nardo L, Squillaci E; Assessment of congenital coronary artery fistulas by transesophageal color Doppler echocardiography. Am J Med. 2002 Aug 1; 113(2):127-33.
- Kacmaz F, Ozbulbul NI, Alyan O, Maden O, Demir AD, Balbay Y, Erbay AR, Atak R, Senen K, Olcer T, Ilkay E. Imaging of coronary artery anomalies: the role of multidetector computed tomography. Coronary artery disease. 2008 May 1; 19(3):203-9.
- Zamani H, Meragi M, Arabi Moghadam MY, Alizadeh B, Babazadeh K, Mokhtari-Esbuie F; Clinical presentation of coronary arteriovenous fistula according to age and anatomic orientation. Caspian J Intern Med. 2015; 6(2):108-12.
- Post JC, van Rossum AC, Bronzwaer JG, de Cock CC, Hofman MB, Valk J, Visser CA; Magnetic resonance angiography of anomalous coronary arteries. A new gold standard for delineating the proximal course? Circulation. 1995 Dec 1; 92(11):3163-71.
- Kadir I, Ascione R, Linter S, Bryan AJ; Intraoperative localisation and management of coronary artery fistula using transesophageal echocardiography. Eur J Cardiothorac Surg. 1999 Sep; 16(3):364-6.
- Redberg RF, Schiller NB; Use of transesophageal echocardiography in evaluating coronary arteries. Cardiol Clin. 1993 Aug; 11(3):521-8.
- Sommer RJ, Hijazi ZM, Rhodes JF; Pathophysiology of congenital heart disease in the adult: part III: Complex congenital heart disease. Circulation. 2008 Mar 11; 117(10):1340-50.
- Jama A, Barsoum M, Bjarnason H, Holmes DR Jr, Rihal CS; Percutaneous closure of congenital coronary artery fistulae: results and angiographic follow-up. JACC Cardiovasc Interv 2011 Jul; 4(7):814–21.