Scholars Journal of Applied Medical Sciences (SJAMS) *Abbreviated Key Title: Sch. J. App. Med. Sci.* ©Scholars Academic and Scientific Publisher A Unit of Scholars Academic and Scientific Society, India www.saspublishers.com

ISSN 2320-6691 (Online) ISSN 2347-954X (Print)

Radiology

Role of Ultra Sonography in Cervical Lymphadenopathy and Its Correlation with Cytopathological and/or Histopathological Features

Dr. Balaji Varaprasad Mallula¹, Dr. Prashanth Kumar KS², Dr. Chaitanya Shinde^{3*}

¹Associate Professor, Department of Radiology, Kamineni Academy of Medical Sciences and Research Centre, Lb Nagar, Hyderabad, India

²Associate Professor, Department of Radiology, Kamineni Academy of Medical Sciences and Research Centre, Lb Nagar Hyderabad, India

³Senior Resident, Department of Radiology, Sassoon Hospital Pune, India

Original Research Article

*Corresponding author Dr. Chaitanya Shinde

Article History Received: 12.05.2018 Accepted: 26.05.2018 Published: 30.05.2018

DOI: 10.36347/sjams.2018.v06i05.068



Abstract: Cervical lymph nodes are common sites of involvement in tuberculosis, distant metastasis and lymphoma. Lymphomatous nodes are difficult to differentiate from metastatic nodes in clinical examinations, the treatment of lymphoma and metastasis is different and diagnosis of these two conditions is important. Imaging techniques plays pivotal role in diagnosing head and neck pathologies especially those involving deeper soft tissues. To evaluate the role of ultrasonogrphy for differentiating cervical lymphadenopathy. This conducted in study kamineni hospitals, l.b. Nagar, hyderabad over a period of August 2013 to May 2015 in 64 patients. Diagnosing malignant lymph nodes with USG the as compared to pathological diagnosis the Sensitivity is 82.61% and Specificity is 95.12%. Diagnosing infective /inflammatory lymph nodes with USG the as compared to pathological diagnosis the Sensitivity is 79.41% and Specificity is 83.33%. USG is useful modality for differentiating reactive and pathological lymph nodes. **Keywords:** Cervical lymphadenopathy, ultrasonography, pathological diagnosis.

INTRODUCTION

Cervical lymph nodes plays important role in a number of disease conditions. The most commonly seen causes of cervical lymphadenopathy are tuberculosis, distant metastasis and lymphoma. Lymphadenopathy is one such condition where critical evaluation becomes mandatory not only to diagnosis and assesses the severity of the disease and proper treatment [1]. Especially in head and neck malignancies presence of metastatic nodes on one side of the neck reduces 5-year survival rate to 50% whereas bilateral involvement of neck further reduces survival rate to 25%.

Henceforth cervical lymphadenopathy assessment is vital as it aids in selection of treatment modalities and predicting prognosis [2, 3].

Clinical examination of cervical lymph nodes diagnosis is difficult due to their diverse location and multiple numbers. Ultrasound has higher sensitivity (96.8%) than palpation (73.3%) for detection of cervical lymph nodes [4]. Ultrasonography using stringent criteria of nodal metastasis, which are easy to identify and reliable, is superior to palpation for early detection of regional lymph node metastases of melanoma [5]. CT and MRI can be used for evaluation of lymph nodes (<5mm), but they are less sensitive than ultrasound in detecting nodes <2 mm in diameter [6, 71. Ultrasonography has gained recent popularity in maxillofacial imaging as it is non-ionizing, noninvasive, and cost effective [8-10]. Ultrasound guided fine needle aspiration cytology technique showed

improved diagnostic sensitivity accuracy with 97.9% and 100% specificity more than conventional fine needle aspiration cytology [11,12].

Hence the study was designed to evaluate the reliability of grey scale ultrasound in differentiating the pathologies of cervical lymph nodes and to emphasize its sensitivity and specificity. Ultrasound is a useful imaging modality in evaluation of cervical lymphadenopathy because of its high sensitivity (98%) and specificity (95%) when combined with fine needle aspiration cytology (FNAC) [13].

AIMS AND OBJECTIVES

AIM: To evaluate the role of ultrasonogrphy for differentiating cervical lymphadenopathy due to various causes like tuberculosis, metastasis and lymphoma.

OBJECTIVE

- To differentiate cervical lymphnodes on the basis of sonographic features.
- To compare USG findings with pathological diagnosis.

MATERIALS AND METHODS

This conducted in study kamineni hospitals, l.b. Nagar, hyderabad during the period of August 2013 to May 2015 in 64 patients.

Inclusion criteria

- All patients (both sex groups) referred for USG with clinical suspicion of cervical lymphadenopathy
- Incidentally detected cervical lymph nodes on USG neck.

Exclusion criteria: Age < 5 years

Methods

Clinical history of the patients with enlarged cervical nodes on USG neck details was recorded. These patients will then undergo FNAC of the most representative lymph node (The ultrsonographic findings will not be revealed to the pathologist who will be performing FNAC). Finally correlate the reports of ultrasonographic findings with pathology.

Method of ultrasonography

• Ultrasonography of neck region was done using a 10MHz linear transducer.

Lymph node parameters evaluated

- Short axis: maximum transverse dimension of the lymph node, ≥ 10 mm was taken as significant.
- Shape: The shape of the lymph node will be assessed by the L/S (long axis/short axis) ratio. An S/L ratio > 0.6 will indicate a round node whereas an S/L ratio < 0.6 will indicate an oval or elongated node.

Echogenicity: Was classified as hypoechoic / hyperechoic / heterogeneous. The internal echo of lymph nodes was assessed by the presence of hyperechoic echogenicity. Strong echoes will be considered when there is single or multiple coarse high-echo spots located focally either in the central or peripheral area of the node.

Fatty hilum: Presence or absence of echogenic hilum Discrete / matted (fusion tendency): Fusion of lymph nodes will be considered when there is partial or complete disappearance of a borderline echo between them; otherwise the lymph node is called discrete.

Matrix: Presence or absence of necrosis /calcification.

Vascularity

- Hilar flow signals branching radially from the hilus and the signals are not along the periphery of the nodes
- Peripheral flow signals along the periphery of the lymph nodes, with branches perforating the periphery of the node and not arising from the hilar vessels
- Mixed flow presence of hilar and peripheral flow signals
- Apparently avascular absence of vascular signals within the lymph nodes. .

On the basis of these ultrasound parameters the lymph nodes were provisionally divided into normal, infective and malignant.

Fine needle aspiration cytology (FNAC) Method

Fine needle aspiration cytology (FNAC) is widely accepted as the accurate, sensitive, specific and cost-effective procedure in the diagnosis of lymphadenopathy [14].

Lymphnode Biopsy: Insufficient diagnoses of FNAC; the biopsy of lymph node was done by using H&E staining.

Ultrasound and FNAC / HPE correlation

The pathological impression was divided into reactive, infective and malignant corresponding to USG diagnosis normal, infective and malignant, the correlation was done with USG findings and pathological diagnosis. Lymphoma included under malignant lymphadenopathy and tuberculosis under infective.

Statistics

The morphological parameters of the lymph nodes were described as percentage positive out of the total number of lymph nodes examined. Sensitivity, Specificity, Positive Predictive value and Negative Predictive value of sonography in diagnosing infective and malignant lymph node was calculated.

RESULTS

- In this study 64 patients were included as per the inclusion criteria, the nodes were evaluated with USG of neck for cervical lymph nodes followed by FNAC /HPE from the lymph node.For 5 patients HPE was done; remaining 59 patients were diagnosed on the basis of FNAC.
- Study population included 34 males and 30 females, mean age is 44.9 years. Pathologically examination identified as malignant patients were 23 (35.93 %), reactive were 7 (10.93 %) and 34 (53.12 %) as inflammatory /infective.In 23 malignant patients, 14 male (61%) and 9females (39%), the mean age is 56.56 years.in 34 infective/

inflammatory patients, 14 female and 20 male, the mean age is 37 years.

Differentiating cervical lymph nodes on the basis of sonographic features

in a comp / min a	o cut on for normal and ab		iono ning i estates
	Pathologically diagnosed	Pathologically diagnosed	Total
	as abnormal (+ve)	as reactive (-ve)	
USG diagnosis as	50	3	53
abnormal (+ Ve)			
USG diagnosis as	7	4	11
normal (- Ve)			
Total	57	7	64
Sensitivity			87.72%
Specificity			57.14%
Positive predictive value			94.34%
Negative predictive value			36.36%

TAable-1: Using 9 mm as cut off for normal and abnormal lymph nodes gave following results

Table-2: <u>Tabulation of USG findings</u> (for pathologically diagnosed lymphadenopathy)

	Reactive	Infective	Malignant
Mean short axis	10.14 mm	13.11 mm	19.1 mm
Shape (round)	28.5%	14.7%	82.60%
Fatty hilum (absent)	42.85%	76.47 %	100%
Echogenecity (heterogeneous)	14.28%	29.41 %	52.17%
Fusion tendancy	0%	20.58 %	21.73%
Necrosis	0%	29%	17.39%
Calcification	0%	2.9%	21.73%
Vascularity			
Peripheral	28.57%	38.23%	39.13%
Mixed	0%	2.9%	21.73%

Table-3: USG findings for diagnosing malignant lymph node as compared to pathological diagnosis

	Pathologically diagnosed as malignant (+ve)	Pathologically diagnosed as non- malignant (-ve)	Total
USG diagnosis as malignant (+ve)	19	2	21
USG diagnosis as non- malignant (-ve)	4	39	43
Total	23	41	64

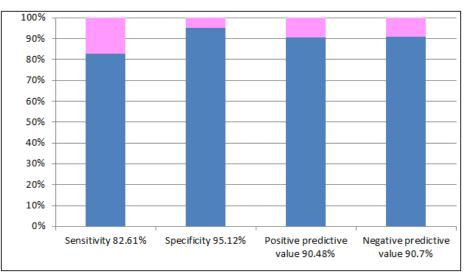

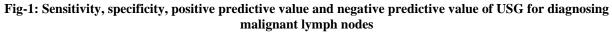

Table-4: USG findings for diagnosing infective /inflammatory lymph nodes were compared to pathological diagnosis

ulagilosis					
	Pathologically diagnosed as	Pathologically diagnosed as	Total		
	infective / inflammatory (+	non-infective / non			
	ve)	inflammatory (- ve)			
USG diagnosis as	27	5	32		
infective (+ ve)					
USG diagnosis as non-	7	25	32		
infective (-ve)					
Total	34	30	64		

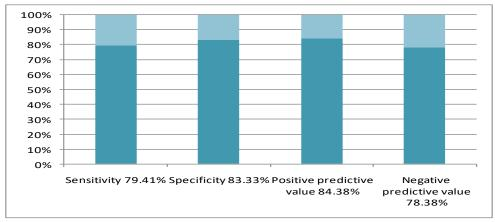

Fig-2: Sensitivity, specificity, positive predictive value and negative predictive value of USG for diagnosing infective / inflammatory lymph nodes

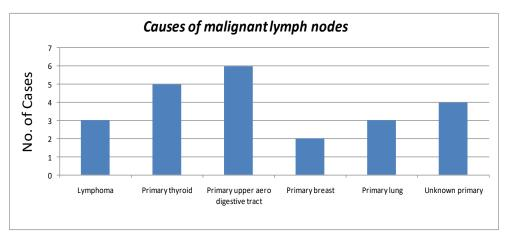

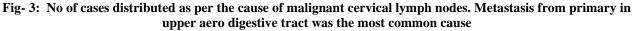

Table-5: Sensitivity and s	pecificity for individual	l usg parameters for diag	gnosing malignant lymph nodes
			,

	Sensitivity	Specificity	PPV	NPV
Round shape	82.61 %	82.93 %	73.08%	89.47%
Fatty hilum	100%	29.27%	44.23%	100%
Matting	21.74%	82.93%	41.67%	65.38%
Necrosis	17.39%	75.61%	28.57%	62%
Calcification	21.74%	97.56%	83.33%	68.97%
Heterogeneous echotexture	52.17%	73.17%	52.17%	65.63%
Vascularity peripheral	80.96%	60.98%	55.56%	89.29%

DISCUSSION

The clinical evaluation of cervical lymph nodes will be a difficult task as there are about 300

cervical lymph nodes in the neck varying in size from 3 to 25mm which were embedded within soft tissues of the neck. Henceforth cervical lymphadenopathy

assessment is vital as it aids in selection of treatment modalities predicting prognosis [14]. Metastatic cervical lymph nodes are site-specific. In patients with a known primary tumour, the distribution of metastatic nodes assists in tumour staging; however, if the primary tumour is not identified, the distribution of proven metastatic nodes may give a clue to identify the primary tumour. Different sonographic criteria have been established by which normal lymph nodes can be distinguished from abnormal nodes[15-17].

Reasons for performing FNAC in the lymph nodes which appear normal on USG

For cases which were diagnosed as normal on USG, FNAC was performed because of the clinical indications – known case of malignancy / long duration of pyrexia of unknown origin or in some cases long standing cervical region swelling.

Distribution and number

Distribution of cervical lymph nodes is particularly helpful in case of malignancy. Lymph nodes in drainage area can point towards primary malignancy.

Level II lymph nodes were most common location in current study – detected in 17 cases among 23 malignant lymphadenopathy. Metastatic lymph nodes from upper aero digestive tract, carcinoma thyroid was commonly found along level II and III. This is in accordance with study done by Ying and Ahuja [18].Multiple lymph nodes is common feature seen nearly all the studies regardless of study population.

Lymph node size

Although size is traditionally used to distinguish between benign and malignant lymph nodes, its inaccurate sole criteria cut off value for short axis measurement for differentiating normal and abnormal lymph node is controversial.

Study	Cut off value for short axis measurement for abnormal lymph node
Mizanur Rahman et al. [19]	10 mm
M W van den Brekel et al.[20]	10 mm (for metastatic lymph node)
Toriyabe Y et al. [21]	10 mm

Char Character	Study done by Chintamaneni Raja Lakshmi et al. [22]	Current study
Reactive lymph node	8 mm	10.14 mm
Infective lymph node	12.4 mm	13.11
Malignant lymph node	22.9 mm	19.1 mm

Mean short axis measurement of > 10 mm in current study can be attributed to effect of extreme values.

Shape

Most investigators have suggested short axis/long axis ratio as the most reliable indicator for metastatic nodes [23, 24].In current study 20 (86.95 %) of the 23 malignant lymph nodes showed round shape.

Character	Study done by Chintamaneni Raja Lakshmi <i>et al.</i> [22] (<i>Percentage of</i> <i>round lymph nodes</i>)	
Normal lymph node	33.3 %	28.57 %
Inflammatory/ infective lymph node	26.7 %	20.58 %
Malignant lymph node	86.7 %	86.95 %

Echogenecity

Normal and reactive nodes were predominantly hypoechoic when compared with the adjacent muscles. Metastatic nodes can be hypoechoic, mixed echoic or hyperechoic. Therefore, hyperechogenicity is a useful sign to identify metastatic nodes. Toriyabe Y, Nishimura T et al. [21] observed heterogeneous and anechoic patterns in metastatic nodes. In our study 13 (56.52 %) out of 23 malignant lymph nodes revealed heterogeneous echopattern. While benign lymph nodes were predominantly hypoechoic.

Fatty hilum

Ying *et al.* Found as, echogenic hilus to be a normal sonographic feature of normal cervical lymph nodes in 96% of cases; they stated that although metastatic nodes lack this feature, hilum may be present in the early stage of involvement in which medullary sinuses have not been sufficiently disrupted to eradicate it. The feature is also shown by tubercular lymph nodes.Present study, loss of fatty hilum is seen in 43% cases these findings attributed to the fact that all the malignant cases were in advanced stage.

Matrix A. Intranodal Necrosis: Out of 4 malignant lymph nodes 3 showed cystic necrosis (2 malignant squamous cell carcinoma and 1 malignant papillary cell carcinoma). B.Calcification: Intranodal calcification is exceptional finding incervical lymph nodes. Ahuja and Ying found that 50 – 60% metastatic lymph nodes from papillary carcinoma of thyroid show punctuate irregular calcification. However other causes are tuberculosis [25] and sarcoidosis [26].

Rosario *et al.* [27] study reported as 578 nodes in known cases of thyroid cancer - 12 of 17 nodes with calcifications were metastases, and the remaining 5 were detected in postoperative scar tissue. No calcification was seen in reactive lymph nodes. In current study 83 % (n=5) were malignant and remaining were tubercular lymph node.

Fusion tendency (discrete / matted)

Ying and Ahuja [28] *et al.* showed that matting is common features in malignant and tuberculous nodes compared to normal or reactive lymph node. Present study showed the matting observed in 12 cases, which 6 were diagnosed as tubercular lymph node, 1as infective MRSA culture positive and 5as malignant lymphadenopathy.

Vascularity

Ying and Ahuja showed that normal and reactive lymph nodes tend to have hilar vascularity or appear apparently avascular, whereas metastatic nodes usually show peripheral or mixed vascularity, and lymphomatous nodes predominantly demonstrate mixed vascularity [29]. The study was showed consistent with 87% of malignant lymph nodes showing peripheral or mixed vascularity.

Sonographic features of nodes with corresponding pathological diagnosis

Recent studies revealed sonological features of the lymphadenopathy and its conclusions are mentioned below:

	Rahul Khanna <i>et al</i> .		Present study			
	Reactive	Infective	Malignant	Reactive	Infective	Malignant
Absent hilus	9%	26 %	83 %	42.85 %	76.47%	100 %
Matting	No	81 %	66%	No	20.58 %	21.73 %
Common Shape	Oval	Oval	Round	Oval	Oval	Round

CONCLUSION

USG is useful modality for differentiating reactive and pathological lymph nodes. No single USG parameter is accurate sole criteria for evaluation of cervical lymph nodes but combination of parameters is quite useful.

Short axis enlargement, loss of fatty hilum, heterogeneous echotexture, fusion tendency, necrosis, and calcification are features of abnormal lymph nodes.

Abnormal lymph nodes with round shape and peripheral / mixed vascularity are commonly malignant. While tubercular lymph nodes are oval and showed variable vascularity patterns.

Lymphomatous lymph nodes show similar USG features as that of malignant lymph nodes with involvement of lymph nodes at multiple levels.

LIMITATIONS OF THE STUDY

- Inter observer variability of USG cervical lymph nodes was not assessed.
- Long term follow up of cases was not obtained.

REFERENCES

 Bruneton JN, Normand F. Cervical lymph nodes. InUltrasonography of the Neck 1987 (pp. 81-92). Springer, Berlin, Heidelberg.

- 2. Toriyabe Y, Nishimura T, Kita S, Saito Y, Miyokawa N. Differentiation between benign and metastatic cervical lymph nodes with ultrasound. Clinical radiology. 1997 Dec 1;52(12):927-32.
- 3. Sihoe AD, Lee TW, Ahuja AT, Yim AP. Should cervical ultrasonography be a routine staging investigation for lung cancer patients with impalpable cervical lymph nodes?. European journal of cardio-thoracic surgery. 2004 Apr 1;25(4):486-91.
- De Jong RJ, Rongen RJ, Laméris JS, Harthoorn M, Verwoerd CD, Knegt P. Metastatic neck disease: palpation vs ultrasound examination. Archives of Otolaryngology–Head & Neck Surgery. 1989 Jun 1;115(6):689-90.
- 5. Saiag P, Bernard M, Beauchet A, Bafounta ML, Bourgault-Villada I, Chagnon S. Ultrasonography using simple diagnostic criteria vs palpation for the detection of regional lymph node metastases of melanoma. Archives of dermatology. 2005 Feb 1;141(2):183-9.
- 6. Som PM. Detection of metastasis in cervical lymph nodes: CT and MR criteria and differential diagnosis. American JRoentgenolog 1992; 158 (5): 961–969.
- 7. Ahuja A and Ying M. Grey-scale sonography in assessment of cervical lymphadenopathy: review of sonographic appearances and features that may

help a beginner. British J Oral MaxillofacialSurg 2000;38 (5): 451–459.

- Gor DM, Langer JE and Loevner LA. Imaging of cervical Lymph node in Head & neck cancer: The basis. RadiolClin North Am 2006; 44 (1): 101-10.
- Bressani DS andLattuada E. Ultrasonographic evaluation of cervical lymph nodes in preoperative staging of esophageal neoplasm. Dentomaxillofacial Radiology 1998; 19: 165–170.
- Ahuja T and Ying M. Sonographic evaluation of cervical lymph nodes. American JRoentgenology 2005; 184 (5): 1691–1699.
- Alam K, Khan A, Siddiqui F, Jain A, Haider N, Maheshwari V. Fine needle aspiration cytology (FNAC), a handy tool for metastatic lymphadenopathy. Int J Pathol. 2010;10(2).
- De Jong RJ, Rongen RJ, Verwoerd CD, van Overhagen H, Laméris JS, Knegt P. Ultrasoundguided fine-needle aspiration biopsy of neck nodes. Archives of Otolaryngology–Head & Neck Surgery. 1991 Apr 1;117(4):402-4.
- De Jong RJ, Rongen RJ, Verwoerd CD, van Overhagen H, Laméris JS, Knegt P. Ultrasoundguided fine-needle aspiration biopsy of neck nodes. Archives of Otolaryngology–Head & Neck Surgery. 1991 Apr 1;117(4):402-4.
- Gupta A, Rahman K, Shahid M, Kumar A, Qaseem SM, Hassan SA, Siddiqui FA. Sonographic assessment of cervical lymphadenopathy: Role of high-resolution and color Doppler imaging. Head & neck. 2011 Mar 1;33(3):297-302.
- 15. Tohnosu N, Onoda S, Isono K. Ultrasonographic evaluation of cervical lymph node metastases in esophageal cancer with special reference to the relationship between the short to long axis ratio (S/L) and the cancer content. Journal of Clinical Ultrasound. 1989 Feb 1;17(2):101-6.
- 16. Sakai F, Kiyono K, Sone S, Kondo Y, Oguchi M, Watanabe T, Sakai Y, Imai Y, Takeda S, Yamamoto K. Ultrasonic evaluation of cervical metastatic lymphadenopathy. Journal of Ultrasound in Medicine. 1988 Jun 1;7(6):305-10.
- 17. Ahuja A, Ying M, Yang WT, Evans R, King W, Metreweli C. The use of sonography in differentiating cervical lymphomatous lymph nodes from cervical metastatic lymph nodes. Clinical radiology. 1996 Mar 1;51(3):186-90.
- 18. Ying MT. Ultrasound evaluation of cervical lymph nodes in a Chinese population (Doctoral dissertation, MPhil thesis, Department of Optometry and Radiography, The Hong Kong Polytechnic University, Hong Kong).
- Chang DB, Yuan A, Yu CJ, Luh KT, Kuo SH, Yang PC. Differentiation of benign and malignant cervical lymph nodes with color Doppler sonography. AJR. American journal of roentgenology. 1994 Apr;162(4):965-8.
- 20. Van den Brekel MW, Stel HV, Castelijns JA, Nauta JJ, Van der Waal I, Valk J, Meyer CJ, Snow GB. Cervical lymph node metastasis: assessment of

Available online at https://saspublishers.com/journal/sjams/home

radiologic criteria. Radiology. 1990 Nov;177(2):379-84.

- Toriyabe Y1, Nishimura T, Kita S, Saito Y, Miyokawa N. Differentiation between benign and metastatic cervical lymph nodes with ultrasound.ClinRadiol. 1997 Dec;52(12):927-32.
- Raja Lakshmi C, Sudhakara Rao M, Ravikiran A, Sathish S, Bhavana SM. Evaluation of reliability of ultrasonographic parameters in differentiating benign and metastatic cervical group of lymph nodes. ISRN otolaryngology. 2014 Apr 17;2014.
- 23. Sakai F, Kiyono K, Sone S, Kondo Y, Oguchi M, Watanabe T, Sakai Y, Imai Y, Takeda S, Yamamoto K. Ultrasonic evaluation of cervical metastatic lymphadenopathy. Journal of Ultrasound in Medicine. 1988 Jun 1;7(6):305-10.
- 24. Ishii J, Amagasa T, Tachibana T, Shinozuka K, Shioda S. Ultrasonic evaluation of cervical lymph node metastasis of squamous cell carcinoma in oral cavity. The Bulletin of Tokyo Medical and Dental University. 1989 Dec;36(4):63-7.
- 25. Ying M, Ahuja A, Metreweli C. Criteria for Evaluation of Cervical Lymphadenopathy by the American Institute of Ultrasound in Medicine. J Ultrasound Med 198; 17:437–445
- Ahuja A and Ying M. Sonography of Neck Lymph Nodes. Part II: Abnormal Lymph Nodes ClinRadiol. 2003 May;58(5):359-66.
- Rosário PW, de Faria S, Bicalho L, Alves MF, Borges MA, Purisch S, Padrão EL, Rezende LL, Barroso ÁL. Ultrasonographic differentiation between metastatic and benign lymph nodes in patients with papillary thyroid carcinoma. Journal of Ultrasound in Medicine. 2005 Oct 1;24(10):1385-9.
- Ahuja AT, Ying M. Sonographic evaluation of cervical lymph nodes. American Journal of Roentgenology. 2005 May;184(5):1691-9.
- 29. Takashima S, Sone S, Nomura N, Tomiyama N, Kobayashi T, Nakamura H. Nonpalpable lymph nodes of the neck: assessment with US and US-guided fine-needle aspiration biopsy. Journal of clinical ultrasound. 1997 Jul;25(6):283-92.