Scholars Journal of Applied Medical Sciences (SJAMS)

Abbreviated Key Title: Sch. J. App. Med. Sci. ©Scholars Academic and Scientific Publisher A Unit of Scholars Academic and Scientific Society, India www.saspublishers.com

ISSN 2320-6691 (Online) ISSN 2347-954X (Print)

Pathology

Eyelid Malignancies – A Clinicopathological Study

Dr. Kavitha Toopalli¹, Dr. Rama Devi Koonamalla^{2*}, Dr.Modini Pandharpurkar³

¹Associate Professor of Pathology, Gandhi Medical College, Secunderabad, Telangana, India ²Associate Professor of Pathology, Government Medical College, Sidddipet, Telangana, India ³Professor of Ophthalmology, Sarojini Devi Eye Hospital, Hyderabad, India

Abstract: Eyelid tumors are the most common neoplasms encountered in clinical ophthalmic practice. Eyelid malignancies are completely treatable if diagnosed **Original Research Article** early. A retrospective analysis of sixty cases of evelid malignancies out of a total of 225 eye lid tumors diagnosed at the Department of Pathology, Sarojini Devi *Corresponding author Eye Hospital, Hyderabad was done over a period of three years. The clinical data Dr. Rama Devi Koonamalla was retrieved from the case sheets. Hematoxylin and eosin stained slides of the cases were retrieved and studied. Malignancies more commonly occurred in **Article History** elderly patients. Females were more commonly affected constituting 61% of the Received: 05.09.2018 cases. The left eye was more often involved in 36 patients (60%). The upper lid Accepted: 15.09.2018 being more frequently involved (55%). Sebaceous gland carcinoma was the most Published: 30.09.2018 common malignant tumor (63.3% cases) followed by basal cell carcinoma (23.3%) and squamous cell carcinoma (6.6%). The wide geographic variation in the DOI: incidence of eyelid malignancies world-wide and within India is discussed. The 10.36347/sjams.2018.v06i09.039 incidence of malignant eye lid neoplasms and the histopathologicalspectrum are analysed in this study and correlated with clinical data. Keywords: Eyelid Malignancies, geographic distribution, histopathology,



Sebaceous gland carcinoma.

INTRODUCTION

Eyelid oncology is of growing importance as early diagnosis saves the visual system [1]. Evelid cancers mainly include Sebaceous gland carcinoma, Basal cell carcinoma, and Squamous cell carcinoma and Malignant melanoma.

The histopathological spectrum and relative frequencies of eyelid malignancies showed differences between different ethnicities [2]. The clinical course and outcome of various lid malignancies is different [3]. Because of different tissues in the eyelid, a variety of tumors can arise, but most of these are carcinomas [4]. The treatment depends on the invasiveness of the cancer which in turn depends on the type of malignancy [5]. Long term follow up is needed after treatment of malignant eyelid tumors [6].

MATERIALS AND METHODS

A retrospective analysis of sixty cases of eyelid malignancies histopathologic ally proven was conducted over a period of three years from June 2013 to May 2016 at the department of Pathology, Sarojini Devi Eye Hospital, and Hyderabad. The clinical data such as age, sex, location of the tumor was noted by reviewing the case records. The histopathology slides of all the cases were reviewed. The collected data was analyzed to know the incidence, prevalence and the clinical & histopathological characteristics of eyelid malignancies.

OBSERVATIONS AND RESULTS

During the study period, a total number of 60 cases of malignant eye tumors were diagnosed out of 225 eyelid tumors. The ages of patients ranged from 30 years to 80 years. The mean age at presentation is 60 years. The age distribution of the cases is shown in diagram 1. There were 37 females (61.66%) & 23 males (38.33%). Malignancies occurred more commonly in the left eye in 36 patients (60%). Upper lid was involved in 55% of the cases. The incidence and histopathological spectrum of eyelid malignancies is shown in table.1. Sebaceous gland carcinoma (Fig.1 and 2) was the commonest malignancy in 38 cases accounting for 63.3%, followed by Basal cell carcinoma (Fig. 3) in 14 cases (23.3%) and four cases of Squamous cell carcinoma (6.6%) (Fig.4). There were two cases of metastatic deposits of poorly differentiated carcinoma accounting for 3.3% cases. Both of these patients had past history of breast cancer. A single case each of small round cell tumor and verrucous carcinoma (Fig.5) constituting 1.6% each are reported.

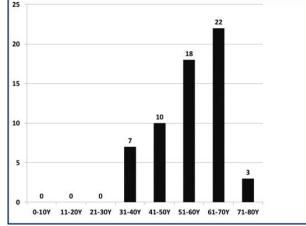

Dirgrum-1: Shows the age distribution of the cases

| Table-1: Shows the incidence and histo | pathological types of evelid malignance | ies |
|--|---|-----|
| | | |

| Sl. No | Malignant Tumor | No. of Patients | % of patients |
|--------|---------------------------|-----------------|---------------|
| 1. | Sebaceous Gland Carcinoma | 38 | 63.3 % |
| 2. | Basal cell Carcinoma | 14 | 23.3% |
| 3. | Squamous cell Crcinoma | 04 | 06.6% |
| 4 | Metastatic Deposits | 02 | 03.3% |
| 5 | Small round cell tumor | 01 | 1.6% |
| 6 | Verrucous Carcinoma | 01 | 1.6% |
| | Total | 60 | |

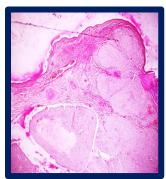

Fig-1: Lobules of tumor cells in comedo pattern H & E, 40x

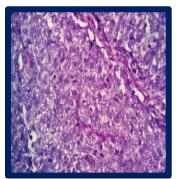

Fig-2: Vacuolated tumor cells Mitotic figures seen H & E, 400x

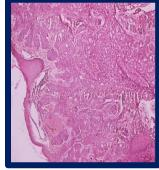

Fig-3: Basal cell Carcinoma nests of tumor cells H & E, 40x

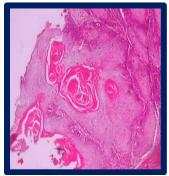

Fig-4: Well differentiated SqCC with keratin pearls, H& E, 400x

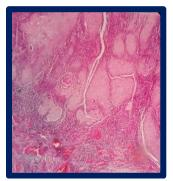

Fig-5: Verrucous Carcinoma

DISCUSSION

Malignancies of the eye lid are predominantly cancers of the skin. As with other tumors, malignant lesions of the eyelid increase with age [7]. There is wide geographic variation in the incidence of malignant eyelid tumors worldwide. Though basal cell carcinoma is the most common malignancy of eyelid worldwide, sebaceous gland carcinoma is more common in Asian Countries [8, 9]. In western population sebaceous gland carcinoma is rare with an incidence ranging from 0.2% to 4.7% of malignant epithelial eyelid tumors. Wang J K *et al.* [6]in their study showed that basal cell carcinomas constituted 62.2% and sebaceous gland carcinomas constituted 23.6%. In the study of IM Shuklaet al. [10] in 1983 at Raipur, the incidence of sebaceous gland carcinoma is lowest similar to the studies of Deprezet al. [11] and FouziaFarhatet al. [12]. In our study sebaceous gland carcinoma was the commonest malignancy followed by Basal Cell Carcinoma and Squamous Cell Carcinoma. This is similar to the study of Karan et al, sihotaet al. and Krishna murtyet al. [13]. The results of our study are compared with that of others in Table 2 and Figure.2

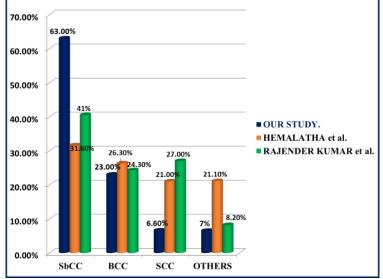

Dirgrum-2: Comparison of our study with others

The median age at diagnosis of all eyelid malignancies is 60 years, similar to that found in studies of JK Wang *et al.* and studies in Singapore [14]but lower than that seen in japan. Females are more commonly affected in our study (61.6%). Sebaceous gland carcinoma is a highly malignant tumor which is common in elderly females. This tumor has a tendency to recur after surgical removal & can metastasize systemically to various organs. It has a higher mortality rate compared to Basal Cell Carcinoma. The average age of patients with SGC is 68 years in our study which

is comparable to the study of JK wang et al where the average age is 62 years. It is higher than that seen in Shanghai study which reported a mean age of 57 years [15]. Our study reported greater involvement of upper eye lid by all malignant lesions which differ from the study of Wang et al and other previous studies [16, 17]. However Basal Cell Carcinoma occurred more commonly in the lower eyelid correlating with other studies [17-21] and Sebaceous gland carcinoma involved the upper lid more commonly in our study. This correlates with various studies [22, 23].

| Table-2. Comparison of our study with others | | | | | | |
|--|--|--|--|--|--|--|
| | Our study | Wang <i>et al</i> . | Rajender Kumar et al. [24] | | | |
| Total no. of malignancies | ¹ / ₄ of all lesions | ¹ / ₄ of all lesions | ¹ / ₄ of all lesions | | | |
| Most common malignancy | Sebaceous carcinoma | Basal cell carcinoma | Sebaceous carcinoma | | | |
| Next common malignancy | Basal cell carcinoma | Sebaceous carcinoma | Squamous cell carcinoms | | | |
| Mean age | 1 :1.6 | 1:1.2 | 1:1.4 | | | |
| Lid involvement | Upper lid> Lower lid | Lower lid>Upper lid | Upper lid>Lower lid | | | |
| | | | | | | |

Table-2: Comparison of our study with others

Verrucous carcinoma are rare variant of squamous cell carcinoma with low grade, welldifferentiated, and very slow-growing malignancy [25]. Metastasis confined to eyelids is rare, representing less than 1% of malignant eyelid lesions [26].

CONCLUSIONS

Malignant eyelid tumors develop predominantly in elderly females involving upper lids more frequently. There is wide geographic variation in the incidence of malignant eyelid tumors worldwide. Though basal cell carcinoma is the most common malignancy of eyelid worldwide, sebaceous gland carcinoma is more common in some Asian Countries. Sebaceous gland carcinoma is the commonest malignancy in our study followed by Basal cell carcinoma and Squamous cell carcinoma. Sebaceous gland carcinoma being associated with an aggressive clinical course and poor prognosis, this tumor should be diagnosed early & deserves more aggressive treatment protocols. Eye lid metastasis can occur in patients with known systemic cancer or can present as the initial manifestation in an unknown primary. A high index of suspicion is needed for any painless lesion of the eyelids in patients with a history of breast cancer. Verrucous carcinoma is extremely rare eyelid tumors with better prognosis. They should be considered in the differential diagnosis of eyelid tumors.

REFERENCES

- 1. Abdullah BJ, Nasreen R, Ravichandran N. International Journal of Scientific and Research Publications.2014.
- 2. Mary Ho David TL Liu Kelvin KL Chong HK Ng Dennis SC Lam Eyelid tumours and

KavithaToopalliet alSch. J. App. Med. Sci., Sept, 2018; 6(9): 3432-3436

pseudotumours in Hong Kong: a ten-year experience Hong Kong Med J 2013;19:150-5

- IbrarHussain, Fida Mohammad Khan, MumtazAlam, Bakht Samar Khan Clinicopathological Analysis of Malignant Eyelid Tumours in north-west Pakistan JPMA 63: 25; 2013
- Coroi MC, ROŞCA E, MUŢIU G, Coroi T, Bonta M. Eyelid tumors: histopathological and clinical study performed in County Hospital of Oradea between. Romanian Journal of Morphology and Embryology. 2010;51(1):111-5.
- Jahagirdar SS, Thakre TP, Kale SM, Kulkarni H, Mamtani M.A clinicopathological study of eyelid malignancies from central India. Indian J Ophthalmol. 2007MarApr;55(2):109-112.
- Wang JK, Liao SL, Jou JR, Lai PC, Kao SC, Hou PK, Chen MS. Malignant eyelid tumours in Taiwan. Eye. 2003 Mar;17(2):216.
- Lee SB, Saw SM, Eong KGA, Chan TK, Lee HP. Incidence of eyelid cancers in Singapore from 1968 to 1995. Br J Ophthalmol 1999; 83: 595–597.
- Paul R, Islam MN, Kabir E, Khan HR, Kundu UK. Tumors of the eyelid - a histopathological study at tertiary care hospitals in Dhaka, Bangladesh. IMC J Med Sci. 2017;11(1):5-10. 1
- Coroi MC, Rosca E, Mutiu G, Coroi T, Bonta M. Eyelid tumors: histopathological and clinical study performed in County Hospital of Oradea between 2000-2007. Rom J Morphol Embryo. 2010;51(1):111-5
- 10. IM Shukla, PK Mukherjee, DK Das Meibomian gland carcinoma 1983; 31 : (4) 327-328
- Deprez M, Uffer S. Clinicopathological features of eyelid skin tumors. A retrospective study of 5504 cases and review of literature. Am J Dermatopathol. 2009;31(3):256-62
- Farhat F, Jamal Q, Saeed M, Ghaffar Z. Evaluation of eyelid lesions at a tertiary care hospital, Jinnah Postgraduate Medical Centre (JPMC), Karachi. Pak J Ophthalmol. 2010;26(2):83-6. 2
- 13. Hemalatha Krishnamurthy TV, Venkategowda HT, Archana S, Mobin G, Aylette DS, Bharathi M. Profile of eyelid tumors at tertiary care institute in Karnataka: A 5-Years Survey.
- Lee SB, Saw SM, Eong KGA. Incidence of eyelid cancers in Singapore from 1968 to 1995. Br J Ophthalmol 1999; 83: 595–597.

- Ni C, Searl SS, Kuo PK, Chu FR, Chong CS, Albert DM. Sebaceous cell carcinomas of the ocular adnexa. International ophthalmology clinics. 1982 Apr 1;22(1):23-61.
- 16. Leventhal HH, Messer RJ. Malignant tumours of the eyelid. *Am J Surg.* 1972; 124: 522–526.
- Tesluk GC. Eyelid lesions: incidence and comparison of benign and malignant lesions. Annals of ophthalmology. 1985 Nov;17(11):704-7.
- Margo CE, Waltz K. Basal cell carcinoma of the eyelid and periocular skin. SurvOphthalmol 1993; 38: 169–192.
- Pieh S, Kuchar A, Novak P, Kunstfeld R, Nagel G, Steinkogler FJ. Long term results after surgical basal cell carcinoma excision in the eyelid region. British journal of ophthalmology. 1999 Jan 1;83(1):85-8.
- 20. Steinkogler FJ, Scholda CD. The necessity of longterm follows up after surgery for basal cell carcinomas of the eyelid. *Ophthalmic Surg* 1993; 24: 755–758.
- 21. Cook BE, Bartley GB. Epidemiologic characteristics and clinical course of patients with malignant eyelid tumours in an incidence cohort in Olmsted County, Minnesota. *Ophthalmology* 1999; 106: 746–750.
- 22. Doxanas MT, Green WR. Sebaceous gland carcinoma: review of 40 cases. Arch Ophthalmol 1984; 102: 245–249.
- 23. Rao NA, Hidayat LC, McLean LC, Zimmerman LE. Sebaceous carcinomas of the ocular adnexa: a clinicopathologic study of 104 cases, with five-year follow-up data. Human pathology. 1982 Feb 1;13(2):113-22.
- 24. Kumar R. Clinicopathologic study of malignant eyelid tumours. Clinical and Experimental Optometry. 2010 Jul;93(4):224-7.
- JinkuPark, Sang In Khwarg, JeongHoon Choi, Namju Kim, and Ho Kyung ChoungVerrucous Carcinoma of the Eyelid Korean J Ophthalmol. 2016 Aug; 30(4): 309–310.
- Fonseca Júnior NL, Lucci LM, Cha SB, Rossetti C, Rehder JR. Metastatic eyelid disease associated with primary breast carcinoma: case report. Arquivosbrasileiros de oftalmologia. 2009 Jun;72(3):390-3.