Scholars Journal of Applied Medical Sciences

Abbreviated Key Title: Sch J App Med Sci ISSN 2347-954X (Print) | ISSN 2320-6691 (Online) Journal homepage: www.saspublishers.com **OPEN ACCESS**

Surgery

Non-Tuberculous Mycobacterial Infection Associated With Insulin Injections – A Case Report

Dr. Kiran Madhusudhan^{1*}, Dr. B. Madhusudhan²

¹Professor, Sree Balaji Medical College and Hospital, Bharath University, Chennai India ²Plastic Surgeon, BRS Hospital, Chennai India

*Corresponding author: Dr. Kiran Madhusudhan DOI: <u>10.36347/sjams.2019.v07i05.009</u>

| Received: 07.05.2019 | Accepted: 14.05.2019 | Published: 23.05.2019

Abstract	Case Report

Non-Tuberculous mycobacterial (NTM) infections causing cutaneous abscesses are on the rise, often misdiagnosed for common bacterial cause and treated with systemic antibiotics to which they do not respond, leading to recurrences even after incision and drainage. This is a case report of a 65 year old diabetic patient with recurrence of anterior abdominal wall abscess and draining sinuses around insulin injection sites even after surgical drainage and oral antibiotic treatment. Histopathological examination of excised tissue showed tubercular granulomas and microscopy showed presence of occasional Acid Fast Bacilli in the sinus discharge. Long term treatment with appropriate drugs for NTM, lead to regression and healing of the recurrent cutaneous lesions.

Keywords: Non-Tuberculous mycobacterial infection (NTM), insulin injections, recurrent abscess, discharging sinus, tuberculous granulomas, Acid Fast Bacilli.

Copyright © **2019**: This is an open-access article distributed under the terms of the Creative Commons Attribution license which permits unrestricted use, distribution, and reproduction in any medium for non-commercial use (NonCommercial, or CC-BY-NC) provided the original author and source are credited.

INTRODUCTION

Non-tuberculous mycobacteria, specially M. chelonae and M. fortuitum belong to rapid growers of Runyon group IV [1, 2]. They are found in the environment and cause opportunistic infections in humans. They are associated with cutaneous infections following trauma, use of contaminated injections or via iatrogenic sources. They lead to recurrent abscess formation if left undiagnosed and treated appropriately. Diabetes and immuno-compromised state are predisposing factors for recurrent cutaneous infections by Non-Tuberculous Mycobacteria (NTM).

CASE REPORT

A 65 year old, diabetic male came to the surgical OP department with complaints of pain and reccurent swelling on right side of anterior abdominal wall of 2 weeks duration. He gave a past history of incision and drainage for a similar condition in a private hospital 1 month ago. On general examination, patient's condition was good and systemic examination showed no abnormalities. Local examination showed 10x5cm size indurated swelling with 2 discharging sinus openings in the right hypochondrial region of the anterior abdominal wall. Patient complained of tenderness on palpation. He was admitted for surgical debridement and excision of necrotic fat and sinuses. He was investigated for blood and biochemical parameters which showed normal results and diabetes

under control with parenteral insulin. X-ray, ECG and USG reports were normal.

Under I.V. sedation, debridement with wide excision was done upto the deep facia, and wound closed with a drain. He was put on oral broad spectrum antibiotics. The biopsy material was sent for histopathological examination and the report showed: dermis with multiple granulomas and central caseous necrosis surrounded by neutrophils, epitheloid cells, langhan giant cells and lymphocytes, suggestive of granulomatis inflammation of Koch's etiology [3, 4]. Discharge from the surgical site on 3rd post-up day was sent for microscopy and culture. Gram stainining, KOH mount (for fungal elements) and routine bacterial and fungal culture reported negative. Ziehl Neelsen staining of the discharge from the surgical site showed occasional beaded Acid Fast Bacilli. Both the HPE & Microscopy reports confirmed the presence of Mycobacteria in the cutaneous lesions. Molecular test using Xpert MTB/RIF assay on Gene Xpert system did not detect MTb.

Patient was referred to the infection control specialist and was advised Ciprofloxacin 250 mg t.d.s and Clarithromycin 500mg b.d. for 6 months [2, 5]. Review after 1 month showed patient responding well to the above treatment. The discharging sinuses and cutaneous lesions were regressing in size and healing well. No new lesions seen.

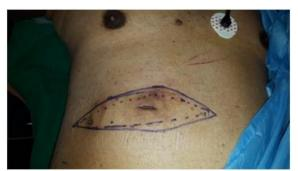

Fig-1: Pre-operative picture - Cutaneous abscess with persistent discharging sinuses on anterior abdominal wall

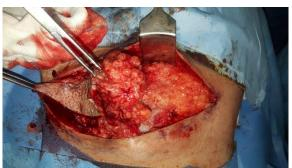

Fig-2: Per-operative picture - Debridement and Excision of abdominal wall sinuses

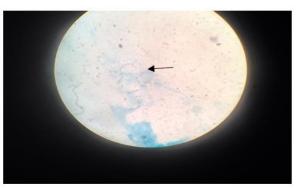

Fig-3: Beaded AFB seen by ZN method

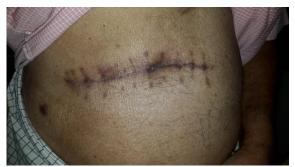

Fig-4: Post-operative picture - Healed wound one month after commencement of treatment for NTM Infection

DISCUSSIONS

Though rare, the clinical presentation of NTM cutaneous infections is generally associated with immuno-compromised state. Patients on mesotherapy and diabetics on insulin injections are more prone [5]. The rapid growers M. chelonae and M. fortuitum have been the 2 common causative agents isolated from these

lesions. They stain irregularly with ZN staining, grow rapidly (1 week) in cultures on LJ medium and are of low virulence with no human to human transmission and are generally resistant to the routine 1st line antituberculous drugs. Various combinations of drugs, including Rifabutin, Chlofazimine, Quinolones, and newer Macrolides can be used. Selection of drugs based on sensitivity studies should be done if feasible.

© 2019 Scholars Journal of Applied Medical Sciences | Published by SAS Publishers, India

CONCLUSION

This case reinforces the need to consider NTM as a causative agent of persistent or recurrent sterile cutaneous abscesses, especially over the injection sites. Necessary investigations have to be carried out keeping this in mind so that delay in diagnosis is avoided and initiation of appropriate treatment is done at the earliest, to contain the disease. Sterile procedures, aseptic techniques, hand-hygiene, proper storage of medication, etc, should be taught to patients as preventive measures and reuse of needles to be avoided.

REFERENCES

 Lopez Aventin D, Rubio González B, Petiti Martín G, Segura S, Rodríguez-Peralto JL, Riveiro-Falkenbach E, Puig J, Pujol RM. Mycobacterium fortuitum infection in continuous subcutaneous insulin infusion sites. British Journal of Dermatology. 2014 Aug; 171(2):418-20.

- Finucane K, Ambrey P, Narayan S, Archer CB, Dayan C. Insulin injection abscesses caused by Mycobacterium chelonae. Diabetes Care. 2003 Aug 1;26(8):2483-4.
- Sousa TS, Matherne RJ, Wilkerson MG; case report: Cutaneous non-tuberculous Mycobacterial abscess associated with insulin injections. J Drugs Dermatol. 2010; (9):1439-42
- Jackson PG, Keen H, Noble CJ, Simmons NA. Injection abscesses in a diabetic due to Mycobacterium chelonei var abscessus. British medical journal. 1980 Oct 25;281(6248):1105.
- Yew TW, Chandran NS, Tan KB, Thai AC. Atypical mycobacterial infection in insulin injection sites. QJM: An International Journal of Medicine. 2015 Jan 31;108(8):673-4.