Scholars Journal of Applied Medical Sciences

Abbreviated Key Title: Sch J App Med Sci ISSN 2347-954X (Print) | ISSN 2320-6691 (Online) Journal homepage: www.saspublishers.com **∂** OPEN ACCESS

Gynaeocology

Colposcopic Findings among VIA Positive Women: A study in Enam Medical College Hospital, Savar, Dhaka, Bangladesh

Dr. Sheuly Begum^{1*}, Dr. Nasima Begum², Dr. Md. Atiqul Islam³, Dr. Roksana Pervin Nupur⁴

¹Associate Professor, Dept. of Gynaeocology &Obstetrics, Enam Medical College, Savar, Dhaka, Bangladesh

²Assistant Professor, Dept. of Gynaeocology &Obstetrics, Enam Medical College, Savar, Dhaka, Bangladesh

³Assistant Professor, Dept. of Paediatric, Bangladesh Institute of Child Health & Dhaka Shishu (Children) Hospital, Dhaka, Bangladesh ⁴Registrar, Dept. of Gynaeocology & Obstetrics, Enam Medical College, Savar, Dhaka, Bangladesh

DOI: <u>10.36347/sjams.2019.v07i07.001</u>

| **Received:** 15.05.2019 | **Accepted:** 28.05.2019 | **Published:** 17.07.2019

*Corresponding author: Dr. Sheuly Begum

Abstract

Original Research Article

Background: Among several methods, visual inspections of the cervix after acetic acid application (VIA) are widely recommended as the method of choice in cervical cancer screening program in resource-limited settings. **Objective:** The purpose of the present study was to see the status of VIA test result at a tertiary care hospital, Enam Medical College Hospital, Savar, Dhaka, Bangladesh. **Methodology:** It was a cross sectional study and was carried out from January 2018 to December 2018. VIA was performed and colposcopy was done among the VIA positive patients. **Results:** A total number of 70 VIA positive patients were evaluated colposcopically. In all VIA positive patients, colposcopically positive was in 25 (35.71%) cases. Among colposcopically positive 35.71% patients CIN-I was in 19 (27.14%), CIN-II was in 3 (4.29%) and CIN-III was in 3 (4.29) % patients, respectively. **Conclusion:** We found VIA positive in a large number of patients and among them great number of abnormalities was found also.

Keywords: VIA, Colposcopy, Screening program.

Copyright © 2019: This is an open-access article distributed under the terms of the Creative Commons Attribution license which permits unrestricted use, distribution, and reproduction in any medium for non-commercial use (NonCommercial, or CC-BY-NC) provided the original author and source are credited.

INTRODUCTION

During recent decades it is found that, cervical cancer is rapidly becoming a major and growing public health hazard and cause of women's morbidity and mortality in the world. Among several types of cancer, cervical cancer is the leading malignancy in the world and it is about 9% of all female patients with cancer. The prevalence of cervical cancer is higher than that in the developed world. Now it is a burden for some developing countries. Now cervical cancer constitutes 20%-29% of the female cancer and 70% of all gynaecological malignancies in Bangladesh [1]. Considering these, this cross sectional study was conducted among 70 VIA positive women, aged between 25 to 50 years who were attended in the Department of Obstetrics and Gynecology of Enam Medical College Hospital, Savar, Dhaka, Bangladesh from January 2018 to April 2019. Cervical Intraepithelial Neoplasia (CIN) is precancerous condition for cancer cervix. It takes 10-15 years for transformation of CIN to cancer cervix. The incidence of cervical cancer has fallen in many countries by screening procedure. Conventional cervical cytology is the most widely used cervical cancer screening test in the world [2]. Cytology screening program in several developed countries have been associated with impressive reduction in cervical cancer burden [3]. The Papanicolaou's (PAP) smear is a simple, safe, noninvasive, and effective method for detection of precancerous, cancerous, and noncancerous changes in the cervix and vagina [4]. An effective Pap smear screening program requires many consecutive steps, including the collection in the clinic of cells from the transformation zone of the cervix and the endocervix, smearing the cells on a slide and fixing them, staining and reading the slide by a cytopathologist, transmitting the cytology results to the health care provider, communicating the cytology results to the woman and arranging for a second visit if the smear is abnormal, and a second visit by the woman for additional tests like colposcopy and cervical biopsy or for treatment. The infrastructure required for all these steps have not been available in the developing world² and there has been a strong need for a screening test that is simpler and can be interpreted immediately and combined with treatment, if necessary, at the initial screening visit.

The use of acetic acid during visual examination of the cervix, termed visual inspection with acetic acid (VIA), has been advocated as an alternative

screening method to Pap smear in developing countries⁵. The attractive features of VIA include low cost, simple administration, real-time screening, of results, and accuracy comparable to good quality Pap smears [6]. In a developing nation like Bangladesh VIA would be a possible alternative screening tool for early detection of cervical cancer in a low resource setting. A colposcopy is a special way of looking at the cervix. It uses a light and a low-powered microscope to make the cervix appear much larger. This helps health care provider to find suspicious area and then biopsy is taken from abnormal areas in cervix. Colposcopy is a worldwide-accepted method for detection of early cervical neoplasia [7]. VIA is subjective because the outcome depends on the clinician's interpretation of what is seen on the cervix [8]. Common problem encountered in colposcopy is inadequate expertise, interpretation difficulties, disagreements, and failure to follow standard diagnostic protocol [9]. So it is better to do colposcopy in all VIA positive patients rather as a screening procedure. A large number of incorrectly diagnosed VIA positive cases will lead to unnecessary colposcopy examination. It will lead to overload for medical persons. The purpose of this present study was to find out the proportion of false positive results in VIA cases in tertiary level hospitals. This will help to take action for improving quality of VIA service in treating patients with cervical cancer.

Objectives

General objective

To evaluate the Colposcopic Findings among VIA Positive Women

Specific objective

To find out the proportion of false positive result in VIA cases

To assess the Cervical Intraepithelial Neoplasia (CIN) in VIA Positive Patients

METHODOLOGY AND MATERIALS

It was a cross sectional study conducted among VIA positive women, aged between 25 to 50 years who were attended in the Department of Obstetrics and Gynecology of Enam Medical College Hospital, Savar, Dhaka, Bangladesh from January 2018 to December 2018. The total study participants were 70 in number. A structured questionnaire was designed including all the variables of interest. Purposive sampling was done. According to the inclusion and exclusion criteria patients who were given their informed consent were included. All pregnant women, menopausal lady and women with frank growth of cervix with active vaginal bleeding were excluded from study. Complete histories of patient pertaining to complaints, any white discharge per vagina, po bleeding, obstetric and menstrual history were Informed written consent was taken. Detailed data were obtained and noted on structured p © 2019 Scholars Journal of Applied Medical Scien

Per speculum examination of cervix was done. Squmocolumnar junction was visualized. A solution of 5% acetic acid was applied to cervix using a cotton swab. The cervix was then examined for 1-2 minutes under an adequate light source. The detection of any distinct acetowhite area was considered positive result. If no aceto white areas were recorded, or if a whitish appearance was doubtful, the test result was considered. All the precautions were taken properly. All patients who tested positive on screening underwent a colposcopy-guidedbiopsy. Colposcopy saline was used initially to clean the surface and then vascular lesions and surface lesions were assessed. Abnormal vessels were examined with the aid of green filter. As the solution 5% acetic acid was then applied to mucosal epithelium and it caused disappearance of cervical mucus. If any acetowhite lesions were noted, their intensity, speed of appearance, and disappearance were noted. On colposcopy, findings such as dense acetowhite epithelium, sharply bordered acetowhite epithelium, dilated caliber, irregular-shaped or coiled vessels, coarse punctuation, mosaic appearance, atypical vessels, and irregular surface contour indicate dysplastic epithelium or imminent cancer. A biopsy was taken using a punch biopsy forceps from abnormal areas detected under colposcopic guidance. It was finalized following pretesting and necessary modifications. Data were collected through direct interview of the patients at the respective departments by the researcher and competent colleagues. Collected data was checked and edited first. Then they were processed with the help of software SPSS (Statistical Package for Social Sciences) version 16 and analyzed. The test statistics used to analysis the data were descriptive statistics, Frequency and Pearson Chi-Square test. For all analytical tests level of significance was set at 0.05 and p<0.05 was considered significant. No more than 70 subjects were feasible to be included in the study during the study period.

RESULTS

It was a cross sectional study conducted among VIA positive women, aged between 25 to 50 years who were attended in the Department of Obstetrics and Gynecology of Enam Medical College Hospital, Savar, Dhaka, Bangladesh during the period from January 2018 to December 2018. The total study participants were 70 in number. In all VIA positive patients 25 (35.71) % were colposcopically positive, so false positive results of VIA is 45 (64.29) %. Among colposcopically positive patients CIN-I was in 19 (27.14) %, CIN-II was in 3 (4.29) %, and CIN-III was in 3 (4.29) % patients, (Figure I).

Table-I: Frequency of colposcopic findings in VIA positive					
patients (n=70)					

anning to	putients (n=70)			
oost coital	Colposcopic findings	n	%	
obtained.	Normal	45	64.28	
ed clinical	Positive	25	35.71	
proforma.	Total	70	100	
nces Published by SA	S Publishers. India		22	57

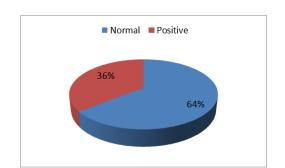

Fig-I: Ratio of colposcopic findings in VIA positive patients (n=70)

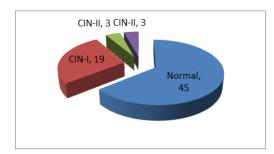

Fig-II: Total findings of the study regarding colposcopic and VIA tests as well as CIN status of participants. (n=70)

DISCUSSION

This cross sectional study was conducted among VIA positive women, aged between 25 to 50 years who were attended in the Department of Obstetrics and Gynecology of Enam Medical College Hospital, Savar, Dhaka, Bangladesh during the period from January 2018 to December 2018 and the total study participants were 70 in number. Mean age of them were 36.58 ± 7.91 . In this study VIA was performed in a Medical College Hospital by gynaecologist. One study was conducted by Jeronimo et al. [10], where gynecologists performed the whole procedure. However in another study the colposcopy was done under supervision of six gynecologists. In contrast, trained nurses and midwives were involved in few studies. Now a day, VIA with PAP'S smear with colposcopy guided biopsy being considered as gold standard. In this study PAP'S smear was not performed. Colposcopy was done only in all VIA positive cases. Biopsy was taken when colposcopy revealed positive. But in our study, due to limitation of our time, comparison with histopathological findings could not be included. Another study investigated effectiveness of VIA, human papillomavirus DNA testing and Pap cytology in population based study [11]. VIA can be performed at any time during the menstrual cycle, including during menses providing flow is not too heavy, during pregnancy, at a postpartum examination, or during a post abortion checkup [12]. It can also be done when a woman comes for care related to STIs, HIV screening, or follow-upcare. In this study overall false positive result was 45 (64.29%), among them proportion of CIN-I was greater in number. The

screened women who came to standard hospital with various symptoms would belong to a high risk group. That would be another contributory factor to low incidence of false positive result. In another study there were also many false positive cases which make undue burden on colposcopy [12]. Though it was not related to the objective of this study, association of colposcopic findings with naked eye examination, vaginal discharge and age of marriage was done. In another study the results of VIA were usually reported as VIA-negative, VIA- positive, or suspicious for cancer [4]. VIAnegative means there are no significant acetowhite lesions. It is the most challenging category in VIA because there are so many variations of acetowhite areas that can appear. There may be bluish white lesions or doubtful lesions without definite margins. Nabothian cysts and polyps may also turn acetowhite, but they are not precancerous lesions [6]. There may be a faint line, appearing to be acetowhitening at the junction of columnar and squamous epithelium. There may be acetowhite lesions far away from the squamo-columnar junction or streak like acetowhitening[7]. There may also be dotlike areas on the columnar epithelium, which are due to areas of metaplasia and more diffuse acetowhitening with columnar epithelium staining with acetic acid. Advantages of VIA is that it is a real-time screening test where results are immediately known and appropriate counseling and referral for treatment can be given. But due to its false positivity, there may be higher number of referral for colposcopy and biopsy when VIA is used. This is a potential disadvantages of VIA. But still, VIA is the appropriate screening test for developing country like Bangladesh. So more studies should conduct in this arena.

Limitations of the study

This was a single center study with small sample size. So, study results may not be reflected in the whole community.

CONCLUSION

We found VIA test is positive in a large number of patients and among them great number of abnormalities was found. Any clinically suspicious cases should be screened properly to see any abnormalities for early detection of pre-malignant condition of cervix and to prevent the incidence of cervical cancer.

REFERENCES

- Ferdous J, Khafun S, Hossain F,Parveen S, Nahar S

 Epidemiopathological study of cancer cervix in Bangabandhu Sheikh Mujib Medical University. B ang. Onc. J. 20 09:26 -3 0.
- Choudhury F, Uddin A & Yusuf M. Colposcopic Findings among VIA Positive Women: Experience at a Tertiary Care Hospital. Journal of Current and Advance Medical Research.2014; 1(1), 8-12. https://doi.org/10.3329/jcamr.v1i1.19559
- 3. Sankaranarayan R, Budhuk A, Rajkumar R.

Effective screening programmes for cervical cancer in low and middle income developing countries. Bull World Health Organ. 2001;79: 954-62

- Khan MA, Raja FY, Ishfaq G, Tahir F, Subhan F, Kazi BM. PAP Smear screening for Precancerous Conditions of the Cervical Cancer. Pak J Med Res. 2005;44:111-3
- 5. Memorandum from a WHO meeting-Cervical cancer control in developing countries. Bull World Health Organ. 1996;74:345-51
- 6. Denny L. The prevention of cervical cancer in developing countries. BJOG. 2005;112:1204-12
- Jeronimo J, Schiffman M. Colposcopy at a crossroads. Am J ObstetGynecol. 2006;195:349-53
- 8. https://www.measureevaluation.org/prh/rh_indicator s/womens-health/cervical-cancer/percent-of-viavisual-inspection-with-acetic-acid
- Sellors JW, Nieminen P, Vesterinen E, Paavonen J. Observer variability in the scoring of colpophotographs. ObstetGynecol 1990;76:1006-8
- Jeronimo J, Schiffman M. Colposcopy at a crossroads. Am J Obstet Gynecol. 2006;195:349-53
- 11. Vedantham H, Silver MI, Kalpana B, Rekha C, Karuna BP, Vidyadhari K, Mrudula S, Ronnett BM, Vijayaraghavan K, Ramakrishna G, Sowjanya P. Determinants of VIA (Visual Inspection of the Cervix After Acetic Acid Application) positivity in cervical cancer screening of women in a peri-urban area in Andhra Pradesh, India. Cancer Epidemiology and Prevention Biomarkers. 2010 May 1;19(5):1373-80.
- 12. Hegde D, Shetty H, Shetty PK, Rai S. Diagnostic value of acetic acid comparing with conventional Paps smear in detection of colposcopic biopsyproved CIN. J Cancer Res Ther. 2011;7:454-458