Scholars Journal of Applied Medical Sciences

Abbreviated Key Title: Sch J App Med Sci ISSN 2347-954X (Print) | ISSN 2320-6691 (Online) Journal homepage: https://saspublisher.com/sjams/ **3** OPEN ACCESS

Pathology

The Unusual Tales of Arch & Nape

Khetrapal Shaan, MD¹, Rana Safia, DNB², Jairajpuri S Zeeba, MD^{3*}, Jetley Sujata, M.D⁴, Sabina Khan, M.D⁵, Mohd. Jaseem Hassan, M.D⁶, Nehal Ahmad, M.D⁷

¹MD, ²Assistant Professor, ³Associate Professor, ⁵Associate Professor, ⁶Associate Professor, ⁷Assistant Professor, Department of Pathology, Hamdard Institute of Medical Sciences and Research, Jamia Hamdard New Delhi 110062, India

DOI: 10.36347/sjams.2020.v08i01.006 | **Received:** 24.12.2019 | **Accepted:** 07.01.2020 | **Published:** 13.01.2020

*Corresponding author: Dr Zeeba S Jairajpuri

Abstract Original Research Article

Introduction: Cancer is among the ten leading causes of death in India, and head and neck neoplasia in India accounts for 23% of cancers in males and 6% in females. They encompass a diverse group of uncommon tumors that frequently are aggressive in their biologic behavior. Aims & Objectives: Considering the magnitude of the problem in India and the associated high morbidity and mortality we undertook this study to focus on the rare and unusual head and neck malignancies. Material and methods: A retrospective observational study of unusual malignancies diagnosed in head and neck swellings. Result: A spectrum of rare malignancies was encountered including chondrosarcoma of the maxillary sinus and ocular surface squamous cell neoplasia. Anaplastic large cell lymphoma presenting as an infra clavicular swelling, polymorphous low grade adenocarcinoma of the hard palate and clear cell carcinoma of minor salivary gland were some of the other rare tumors reported. Rare thyroid malignancies included poorly differentiated carcinoma and extramedullary plasmacytoma of thyroid. Few uncommon benign tumors were also reported including schwannoma of left side neck and plexiform neurofibroma of the lip. Conclusion: The need of the hour is to prioritize control and early detection of head and neck cancer in India with special emphasis on the uncommon entities. An awareness of rare entities is important to implement cancer control activities and fast track the diagnosis and management so as to deliver utmost benefit to patients.

Keywords: Head and neck, rare malignancies, spectrum.

Copyright @ 2020: This is an open-access article distributed under the terms of the Creative Commons Attribution license which permits unrestricted use, distribution, and reproduction in any medium for non-commercial use (NonCommercial, or CC-BY-NC) provided the original author and source are credited.

INTRODUCTION

Head and neck lesions are encountered in patients across all age groups commonly. The lesions have varying histology ranging from a spectrum of benign, inflammatory at one end to malignant on the other end [2]. Cancers of head and neck constitute a significant number of 23% diagnosed malignancies. India sadly has the highest incidence of these neoplasms in women. The anatomy of the head and neck is quite complex with various divisions into sites and subsites, encompassing a plethora of uncommon tumors that frequently have aggressive biological behavior [1].

The major risk factors for head and neck malignancies are preventable namely smoking, tobacco chewing and alcohol consumption. In various studies malignant cases were more common in males than females [3]. The five year survival rate of head and neck neoplasia varies from 20-90% depending on the site of origin, clinical extent and the biological behavior of the malignancy. The spectrum of these malignancies has a varied geographical distribution in the country and

site specific data can help in establishing the etiological factors responsible for this variation [4].

The present study of unusual malignancies diagnosed in head and neck swelling was undertaken considering the magnitude of the problem in India and the associated high morbidity and mortality with it. Numerous studies are present with emphasis on histopathological and cytological spectrum including inflammatory, benign and malignant lesions of this region with a scarcity of data on the rare entities diagnosed in this region. This study therefore focusses on the rare and unusual head and neck malignancies and diagnostic problems related with the same.

MATERIALS & METHODS

The present study was undertaken in the Department of Pathology, Hamdard Institute of Medical Sciences and Research and Hakeem Abdul Hameed Centenary Hospital, New Delhi between January 2011 to December 2017. Those patients who presented with head and neck lesion in Medicine, Surgical,

Dermatology and Dental OPD or admitted in hospital and underwent fine needle aspiration cytology (FNAC), a biopsy or resection with an uncommon diagnosis were considered as the study group. This retrospective observational study included 15 cases of head and neck swellings having a rare and unusual diagnosis over a 7 year time period.

The FNAC samples and the harvested material was transferred on to a glass slide taking care that minimum damage to cells is incurred. The smears were stained in the cytology laboratory of the department. The post-operative surgical specimens were received in the histopathology laboratory fixed in 10% neutral formalin and subjected to gross examination, processing, paraffin embedding, section cutting,

staining by Haematoxylin & Eosin and mounting by DPX. H & E Stain uses hematoxylin solutions for nuclear staining and eosin solutions for cytoplasmic staining. Specific Immunohistochemistry wherever required was performed.

The clinical presentation and the histological features were analyzed and the results were compared with those in the literature.

RESULTS

The following unusual malignancies encountered have been tabulated along with their sites and subsites in Table I and case details in Table II

Table-I: Distribution of cases according to site

Language Hanner Hanner					
Location	Unusual diagnosis				
Eye	Conjunctival squamous cell carcinoma				
	Sudoriferous cyst				
Thyroid	Poorly differentiated carcinoma thyroid				
	Extramedullary plasmacytoma				
Larynx	Spindle cell carcinoma with tuberculosis				
Salivary gland	Clear cell carcinoma				
	Oncocytoma				
Hard palate	Polymorphous low grade adenocarcinoma				
Maxillary sinus	Chondrosarcoma				
Tongue	Lingual schwannoma				
Lip	Plexiform neurofibroma				
Face	Adenoid basal cell carcinoma (nose)				
	Malignant melanoma & basal cell				
	carcinoma				
Floor of mouth	Adenosquamous carcinoma				
Infra auricular region	Extranodal anaplastic large cell lymphoma				
Nose	Sinonasal Teratocarcinoma				

Table-II: Distribution of cases according to their case details

Ca	Locati	Clinical	Ancillary	Gross	Histopathological	Diagnosis	IHC
se	on	presentation	investigations		findings		
1.	Eye	42year/ Male Upper eyelid cyst for 1 year.	Not done	Cyst, 1cm diameter	Cyst lined by double row of columnar cells with eosinophilic cytoplasm. In focal areas the cyst wall is thrown into papillary infoldings.	Sudoriferous cyst	-
2.	Eye	78years / Male Conjunctival mass for four months	Not done	0.8 x 0.8 cm soft tissue mass	Acanthotic squamous epithelium showing parakeratosis, dyskeratosis and marked atypia.	Conjuctival Squamous cell carcinoma	-
3.	Thyroi d	42 year/ Female, Presented with goitre: 10 months back. The swelling was increasing in size.	FNAC done twice, suggested Colloid Goitre Computerized tomography showed a large complex thyroid with neck nodes	A specimen of total thyroidectomy with central neck node dissection.Grayi sh white, firm lesion with focal colloid collection.Few colloid cysts also seen	Solid nests of follicular cells nodular growth pattern along with peritheliomatous pattern, extending into the surrounding tissue. Sheets and nests of large atypical cells with marked pleomorphism, Large areas of necrosis was seen in the intervening stroma.	Poorly differentiated carcinoma of the thyroid	Thyroglobulin positive
		I I CA I			the intervening str	roma.	oma.

4	TI.	£2 / 1	Th	A _1_1 1 C	Cl	E4 1 11	CD120
4.	Thyroi d	53 year/ male Presented with a left-sided thyroid swelling of six months duration.	Thyroid profile showed slightly increased TSH (5.92 mIU/mL) Decreased T4 (3.65/dL. Well-defined mass on CECT,6×6×10 cm in the left thyroid lobe. FNAC suggested Plasmacytoma thyroid in a background of thyroiditis. Serum kappa-free light chain level was increased(24.07 mg/L), while the level of lambda free light chain, kappa/lambda ratio were in normal limits	A globular soft tissue measuring 8.5x6x5 cm. The external surface was nodular with an adherent capsule and showed prominent blood vessels. Cut surface was gray, firm and fleshy.	Sheets of plasma cells infiltrating the thyroid parenchyma with few entrapped atrophic thyroid follicles. These cells were seen having eccentric, round nuclei with abundant eosinophilic cytoplasm. Sporadic binucleated and multinucleated plasma cells were also observed. Many lymphoid follicles with germinal centers were also present.	Extramedullary plasmacytoma of the thyroid in a background of Hashimoto's thyroiditis	CD138- positive tumor cells while CD20 was negative, Kappa light chain showed strong cytoplasmic positivity in the tumor cells while that of the lambda light chain was negative
5.	Larynx	40year male with hoarseness of voice for two years. Laryngeal growth excised. Recurrence after 5 months.	Laryngeal growth showed well differentiated squamous cell carcinoma. Recurrence of laryngeal growth after 5 months. showed spindle cell carcinoma of the larynx on biopsy	Total laryngectomy with selective neck dissection, right side	Sheets of spindle cells with focal myxoid and neural differentiation, involving the glottic and subglottic region. Cervical lymph nodes showed granulomatous lymphadenitis with no metastatic deposits. Acid fast bacilli were demonstrated on Ziehl Neelsen staining Nested PCR assay for Mycobacterium tuberculosis on lymph node tissue was positive.	Spindle cell carcinoma larynx (pT3N0) with tuberculosis	: tumor cells - Positive for AE1/AE3, Vimentin, S- 100. - Negative for ALK-1
6.	Salivar y gland	36years female with a slow growing painless mass in the tonsillar region for four years. Previous biopsy: squamous cell carcinoma	CECT: large ulceroproliferative lesion involving the left tonsil, floor of the mouth and left side of tongue, ipsilateral cervical lymph nodes of Level II and III were present.	Left tonsillar commando with RND Firm grey white solid tumor mass 4.5x3x 1.8 cm involving the base of tongue, left tonsillar sulcus and the tonsil.	Clear cell tumor with cells arranged in sheets, nests and trabeculae formation. Cells were polygonal with monotonous morphology, distinct cell borders, clear cytoplasm and a centrally placed small, round nuclei, infiltrating muscle. Intervening fibrous stroma was seen separating nests of cells. Minimal mitosis and focal areas of hyalinisation were also seen. Lymph node status: 4/21positive	Clear cell carcinoma (NOS) of minor salivary gland origin	-
7.	Salivar y gland	17years male with gradually increasing painless swelling left submandibular region for 1 year. O/E: 5X4 cm firm non-tender mobile mass in the left submandibular region	FNAC: cellular smears composed of epithelial cell clusters with a population of oncocytic cells in sheets and papillary clusters alongwith abundant single cells. Moderate to abundant densely stained granular cytoplasm with round nuclei and nucleoli were seen. Diagnosed as Oncocytoma of the submandibular gland	A firm nodular ovoid mass was received which had a uniform grey white appearance on cut section	Sheets of polygonal cells with small rounded nuclei and intensely staining eosinophilic granular cytoplasm thus confirming the cytological diagnosis of oncocytoma.	Salivary gland oncocytoma	-

8.	Hard palate	55 years male with an asymptomatic swelling on the hard palate (1 yr)	FNAC: performed showed cohesive clusters of ductal cells and fragments of chondromyxoid stroma with a fine fibrillar structure. Diagnosis: Pleomorphic adenoma	Surgical excision with adequate margins was done	Showed a low-grade tumor with tubular, papillary and papillary-cystic areas. One single cell type was seen forming these structures with round pale nuclei, fine evenly distributed chromatin, indistinct nucleoli and no mitotic activity. Necrosis was absent and the stroma was eosinophilic and hyalinized in nature.	Polymorphous Low Grade Adenocarcinom a	S-100 protein and Vimentin positive
9.	Maxilla ry sinus	25 years male presented with facial swelling and nasal stuffiness	Not done	Specimen consisting of left side of maxilla with a fungating tumor measuring 4X4.5X2.2 cms Cut section showed a grey white solid, lobulated tumor. Maxillary bone was seen to be infiltrated by tumor grossly.	Chondromyxoid lobulated tumor comprising of spindly and stellate cells lying in a myxoid background. Tumor cells show moderate pleomorphism, nuclear atypia & few mitotic figures.	Chondrosarcom a left maxillary sinus	-
10.	Tongue	25 years male painless, nodular swelling on tongue	FNAC: moderately cellular, micro fragments of spindle cells with wispy cytoplasm uniform, elongated, wavy nucleus with fine chromatin, inconspicuous nucleoli. Background showed eosinophilic fibrillar material. Occasional Verocay body-like appearances were seen with nuclear palisading.Strongly suggestive of schwannoma.	0.5 X 0.5 cm soft tissue piece recived	Histological section showed an encapsulated tumor composed of spindle cells with alternating hypercellular and hypocellular areas. The hypercellular areas showed bundles of spindle cells, with nuclear palisading around eosinophilic fibrillar material, Verocay body Histological features thus confirmed the preliminary cytological diagnosis of schwannoma.	Lingual schwannoma	_
11.	Lip	6-year-old boy with single diffuse swelling(5X4cm) on upper lip extending to the buccal mucosa, progressively increasing in size. O/E: A lobulated firm, non tender, irreducible, nonpulsatile swelling with folding on the external surface. No café-au-lait spots were present over the body.		Reduction plasty specimen was recieved	Myxoid neurofibromatous lobules with central nerve bundles	Plexiform neurofibroma of lip	-
12.	Face (nose)	55/M with a slow-growing nodule on the right side of the nose for 3 years. O/E: ulceration		3 X 0.5 cm fungating, ulcerated soft tissue piece was received	Showed a predominant adenoid pattern with thin strands of basaloid cells in a reticulate arrangement, many tubules and few	Adenoid basal cell carcinoma	Anti-bcl-2 antibody showed homogenous cytoplasmic staining

		of the nodule and superficial bleeding since the last 10 days. H/O long hours of sun exposure. (labourer)			cystically dilated spaces containing mucin seen. Peripheral palisading of the basaloid cells was seen in some of the islands along with retraction artefact of the surrounding stroma and connection to the overlying epidermis was evident.		throughout the lesion. Staining for S-100, epithelial membrane antigen (EMA), carcinoembryo nic antigen (CEA) and cytokeratin (CK-7) were found to be negative.
13.	Face	20-year-old male presenting with three papillomatous growths on the face, localized over the left frontotemporal region (1.2×1×0.5 cm), below the right eye (1.5×1 cm) and over the right eyebrow		Growth was covered with the hair-bearing skin and revealed a black nodule on cut section	Left fronto- temporal mass Growth showed a tumor arising from the epidermis, infiltrating the dermis. Nests and sheets of cells with a high nuclear-cytoplasmic ratio, eosinophilic macronucleoli, abundant cytoplasmic melanin pigment were seen. The tiny growth over the right eyebrow also showed similar morphological and immunohistochemical profile as that of the left fronto- temporal mass, consistent with a diagnosis of MM thus confirming the metastasis from malignant melanoma Papillomatous growth below the right eye revealed an atypical proliferation of basophilic cells arising in the epidermal basal cell layer and infiltrating the underlying dermis in nests, cords, and solid nodules. Deposits of the melanin pigment were scattered throughout the lesion. The stroma was fibrous and retraction clefts were presentat the periphery of the tumoral nests.	Collision tumors of malignant melanoma and pigmented bcc.	cytoplasmic immunoexpres sion for HMB-45 Tumor cells revealing cytoplasmic immunoexpres sion for Melan-A Expression of bcl-2 in BCC
14.	Floor of mouth	57/M presented with a swelling in the floor of mouth		Wide Local Excision with marginal mandibulectomy specimen was recieved	The lining epithelium showed features of severe dysplasia and keratinizing SCC along with foci of adenocarcinoma in the deeper portion	Adenosquamou s Carcinoma- floor of mouth	·
15.	Infra auricul ar region	A 16-year-old female patient with complaints of right infra-auricular mass for 5 months. On examination, an ulceroproliferative growth was seen with non-healing ulcer of the	FNAC reported it as undifferentiated carcinoma. Imaging modalities revealed a 6 × 6 cm mass lesion involving the right parotid region	Specimen received: Wide right neck composite resection with excision of the mass. Specimen was a gray- white, globular, soft-tissue mass, partially covered with skin, and	Large atypical cells arranged in sheets with bizarre, anaplastic forms, along with numerous multinucleated giant cells. Typical hallmark tumor cells with lobulated (embryo-like) nuclei and a prominent nucleolus. Mitosis was brisk with several atypical form	Extranodal anaplastic large cell lymphoma	Nuclear and cytoplasmic ALK positivity in tumor cells along with CD30 positivity

the node	
seen. surface. Cut	
surface had a	
variegated firm	
yellow white	
tumor	
infiltrating the	
skeletal; muscle	
16 Maxilla A 26 year old Total Tumor showed a Sinonasal	Epithelial
ry male patient maxillectomy variegated lesion with terato-	components
sinus presented with with orbital carcinomatous, carcinosarcon	
prolonged nasal extenteration sarcomatous and	positive with
obstruction, was performed teratoma like elements.	Cytokeratin
difficulty in with excision of The carcinomatous	while
breathing and mass from nasal elements comprise of	mesenchymal
pain in eye, cavity upto malignant glandular	component
examination and cribriform plate structures	was positive
imaging showed and complete (adenocarcinoma) along	for Vimentin.
a nasal mass specimen. A with spindle cell areas	
which extended 12x5x3.5 cm which showed atypical	
into maxillary mass, grey changes with	
sinus, orbit and white in color multinucleated osteoclast	
ethmoid sinus with variegated like giant cells.	
with presence of areas, friable in Neuroepithelial areas	
proptosis consistency with with presence of both	
a papillary pseudo and true rossettes	
appearance. and primitive blastemal-	
like cells in sheets were	
present in between	
adenocarcinomatous	
areas The tissue	
attached to orbit and	
optic nerve showed	
tumor with similar	
features. These	
histologic features	
suggested the diagnosis	
of sinonasal	
teratocarcinosarcoma.	

LEGENDS Adenosquamous Carcinoma- floor of mouth

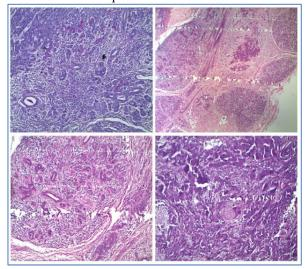

Fig-1: Microphotograph showing area of keratinizing stratified squamous cell carcinoma in the superficial part along with area of adenocarcinoma in the deeper portion (H&E)

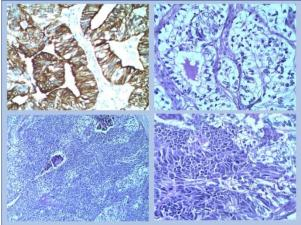

Fig-2: Poorly differentiated Carcinoma thyroid

Microphotograph upper left showing tumour area with adjacent normal thyroid tissue (H&E 10X), upper right shows peritheliomatous pattern of growth with areas of necrosis (H&E 10X), lower left & right shows large atypical cells with high N/C ratio and marked pleomorphism (H&E 40X).

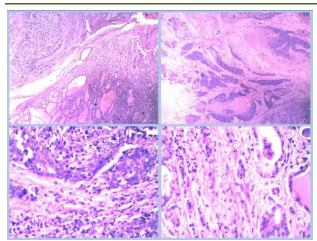

Fig-3: Sinonasal Teratocarcinosarcoma

Microphotograph shows malignant glandular elements, spindle cell areas and Pseudo and true rossettes formation. On IHC cytokeratin positivity seen

DISCUSSION

Head and neck neoplasias account for a significant number of cases associated with high morbidity and mortality, they encompass numerous rare malignancies posing a diagnostic challenge to the pathologist. In this surfeit of cases there was a varied age range ranging from 6 year old to 78 years, with significant male to female preponderance having 12 cases diagnosed in males and only 3 in females.

Case 1

Worldwide, conjunctival SCC is an uncommon disease, the incidence of which varies geographically from 0.02 to 3.5 per 100 000[5]. The term ocular surface squamous neoplasia (OSSN) was introduced to encompass the spectrum of conjunctival and corneal intraepithelial neoplasia (CIN) and SCC. Squamous cell carcinoma is the end stage of this spectrum; it has deleterious health problems ranging from loss of vision to death of the patient in severe cases. The disease progenitor cells appear to be the limbal epithelial cells. OSSN is a significant ophthalmic health problem [6] Histopathology remains a gold standard for its diagnosis and timely intervention with early diagnosis, surgery with excision of margins and adjuvant cryotherapy can prevent major eye damage with a favourable outcome[5].

Case2

Hidrocystoma also known as cystadenoma, a Moll's gland cyst, and a sudoriferous cyst is an adenoma of the apocrine sweat glands. It is an uncommon lesion accounting for 5% of eyelid masses and is a choriostomatous lesion. The cause is obstruction of excretory ducts with retention of clear fluid [7]. Eyelids are the site of presentation as in our case. On histopathology a bilayered cuboidal to columnar epithelium having eosionphilic cytoplasm and focal

apical snouting is seen, the microscopy of this report had typical features of a sudoriferous cyst.

Case3

The thyroid malignant tumors present as a spectrum having the lethal anaplastic thyroid carcinoma (ATC) at one end and the indolent well differentiated thyroid carcinoma (WDTC) at the other end [8]. Based on morphology, behavior and prognosis Poorly Differentiated Thyroid carcinoma (PDTC) has an intermediate behavior between WDTC and ATC [9]. The mean age at diagnosis is 5th and 6th decade and is slightly more common in females although the age at presentation in this case was younger (42 years) than the defined age in literature. PDTC cytological diagnosis is a difficult one because of its subtle cytological features, rarity and inexperience as in our case on cytology it was diagnosed a colloid goiter and lymphocytic thyroiditis on two FNACs [10]. PDTC arises from the follicular cells, having an insular or trabecular growth pattern and a similar pattern was seen in the microscopy of this case. It may arise from a follicular or papillary carcinoma and according to WHO classification it falls under the category of morphological variant of follicular carcinoma. There was always a diagnostic challenge due to lack of an equivocal diagnostic criteria and rarity due to which a consensus meeting was then held in Turin, Italy, where an agreement was reached concerning the diagnostic criteria for PDTC so as to differentiate, ascertain and recognition of this category in order to provide appropriate management and have a better prognosis. The criteria includes

- (1) Presence of a solid/trabecular/insular pattern of growth,
- (2) Absence of the conventional nuclear features of papillary carcinoma, and
- (3) Presence of at least one of the following features: Convoluted nuclei;

Mitotic activity >or=3 x 10 HPF; and Tumor necrosis [9]

PDTC's are immunoreactive for thyroglobulin with a predominant dot-like paranuclear pattern, and for malignancy-related markers such as HBME-1[11]. The three main differential diagnoses are Medullary Carcinoma, ATC and Carcinoma showing thymus like differentiation (CASTLE). Medullary carcinoma aaaaare congo red positive due to amyloid in stroma, calcitonin positive and thyroglobulin negative. ATc lacks the insular growth pattern and may show giant, spindled or squamous cells. CASTLE on the other hand is TTF-1, thyroglobulin and clcitonin negative. In our case thyroglobulin positivity was present besides fulfilling the morphological diagnostic criteria thus confirming our diagnosis.

CASE 4

Extramedullary plasmacytomas (EMP) are localized plasma cell neoplasms with origin in tissue

other than bone. It is a very rare entity and more so thyroid gland is one of the rarest sites for its occurrence. Its diagnosis is made at a particular site once Multiple myeloma diagnosis has been ruled out through appropriate investigations like normal bone marrow, absence of osteolytic bone lesions on X ray and normal serum protein levels on electrophoresis. Galieni *et al.* has established diagnostic criteria for EMP:

- monoclonal plasma cell histology on tissue biopsy,
- plasma cells in the bone marrow representing < 5% of all nucleated cells,
- absence of lytic skeletal lesions or other tissue involvement,
- lack of hypercalcemia or renal failure, and
- a low level of serum M protein, if present[12]
- All these criteria were met in our case and thus a diagnosis of EMP was given.

CASE 5

Spindle cell carcinomas (SPC) of the larynx are very rare and unusual tumors and due its rarity are often misdiagnosed as mesenchymal malignancies or reactive lesions. SPC's are a highly malignant variant of squamous cell carcinoma with an incidence of 2-3% of all laryngeal malignancies. According to WHO classification these are biphasic tumors, comprising of a squamous cell carcinoma, in situ or invasive and malignant spindle cell component with mesenchymal appearance [13]. Glottic involvement and polypoid/ pedunculated appearance are seen in majority of cases, the finding concomitant with our case. The diagnosis relies on histological demonstration of squamous cell component and spindle cells with sarcomatous appearances with immunohistochemically confirmation of the epithelial and mesenchymal markers. Epithelial markers include keratin (AE1/AE3, CK1, 8, 9), epithelial membrane antigens, KI, and Mesenchymal markers include vimentin, desmin, S-100, Osteopontin, and BMP (2, 4)[13]. In this case as well tumor cells were positive for AE1/AE3, Vimentin, S-100, however they were negative for ALK-1confirming our diagnosis. The interesting fact in this case which it even more unusual was the coexistence with tuberculosis in the cervical lymph nodes. Thus emphasizing on the point that tuberculosis is ubiquitous & in endemic regions, enlarged regional lymph nodes in malignancy are not always indicative of metastatic disease [14].

CASE 6

Clear cell carcinoma (CCC) of the salivary glands is a very rare carcinoma, accounting for 1% and is a recent addition to WHO classification of salivary gland tumors [15]. It can occur at various sites including tonsillar sulcus, oral mucosa, parotid and jaw but the most common site of occurrence is minor salivary gland as seen in our case as well. CCC is a low grade carcinoma which grows slowly and is defined as

a malignant epithelial neoplasm having single monomorphic population of cells with clear cytoplasm [16]. Clear cells are seen in numerous benign as well as malignant salivary gland lesions thus the differential diagnosis is a must, these include oncocytoma, mucoepidermoid carcinoma, acinic cell carcinoma, sebaceous adenoma, sebaceous carcinoma and epithelial adenoma [15]. The cytoplasmic clearing is due to glycogen and thus reacts with periodic Acid Schiff (PAS) stain, these clear cells are thought to originate from the myoepithelial cells or the intercalated duct cells. CCC's diagnosis is mainly made by histological features itself but special stains and IHC too are contributory for ruling out the differential diagnosis. Mucoepidermoid carcinoma shows Alcian blue and mucicarmine stain positivity as the clearing is due to hydropic degeneration in the squamous component, however the clear cells with foamy cytoplasm are seen in Sebaceous Adenoma and they are positive for fat stains as the clearing is due to lipid droplets. Oncocytomas on the other hand are well circumscribed with only foci of oncocytic cells and the clearing is due to glycogen [17]. CCC usually reaches large sizes before being diagnosed as they are slow growing and mainly asymptomatic, similar finding was present in our case the size increased considerably before being diagnosed. CCC is an extremely rare and a recent addition to the classification with varied differentials therefore a thorough histological examination and its awareness is essential in achieving a final diagnosis.

CASE 7

Amongst salivary gland neoplasms Oncocytomas constitute a miniscule of approximately 1.5% of all salivary gland tumors [18]. It is a benign tumor predominantly seen in the parotid (80%) and are quite rare in submandibular gland (9%) making this case an even more rarity [19]. The predominant affected age group is 5th to 7th decade making our case a very unusual one as in this occurrence was seen in a 17 year old male. FNAC smears of oncocytoma shows cohesive clusters of cell with granular cytoplasm; the arrangement is in sheets and papillary clusters. The uniqueness of the case lies because of the rae location and the younger age of the patient.

CASE 8

Polymorphous low grade adenocarcinoma (PLGA) is an indolent malignant tumor affecting the minor salivary glands almost exclusively. It is characterized by low metastatic potential, infiltrative cytological uniformity pattern, morphological diversity[20] PLGA comprises 9-26% of all salivary gland malignancies, constituting as the second most common primary minor salivary gland malignancy after mucoepidermoid carcinoma.²¹ PLGA is found to have myoepithelial differentiation and thus it is of utmost significance to differentiate it from other having salivary gland tumors myoepithelial differentiation like pleomorphic adenoma (PA) and adenoid cystic carcinoma(ACC)[20]. There lies a problem in distinguishing PA with PLGA due to presence of infiltrative margins where the capsule is incomplete and also presence of hyaline in the stroma in a limited PLGA specimen can be mistaken for mucomyxoid matrix of PA and a wrong diagnosis can be rendered, a similar thing happened in the present case[22]. IHC stands as an important tool in its differential diagnosis, PLGA cells show positivity for CK 7, Vimentin and S100 while being negative for glial fibrillary acid protein (GFAP), however PA is positive for GFAP and no immunoreactivity to Vimentin [20]. To conclude the pathologist should be aware of the characteristic morphologic and IHC findings of PLGA

in order to differentiate it from PA, thus an inquisitive work up with adequate size biopsy and IHC are ideal for its diagnosis.

CASE 9

Chondrosarcoma (CS) constitute second largest group of bone tumors accounting for less than 10% occurring in the head and neck region and a miniscule of 0.1% of total head and neck cancers. It is malignant cartilage forming tumor, mostly arising in flat bones and peripheral long bones. They have been divided based on their location, histological features and degree of cellular differentiation:

Criterias	1.	2.	3.	4.
Location	Central	Peripheral	Juxtacortical	
Histological features	Mesenchymal	Clear cell	Myxoid	Dedifferentiated
Cellular differentiation	Low grade	Medium grade	High grade	

Evans *et al.* devised a histological classification segregating CS into grades:

Grade I: Low grade/ Well differentiated – Having small densely stained nuclei often containing multiple nuclei within one lacuna

Grade II: Moderately differentiated – having increased cellularity, significant proportion of cells with moderately sized nuclei but having a low mitotic rate (< 2 mitoses/field)

Grade III: Poorly differentiated- having >2 mitoses/HPF and nuclear size graeter than grade II including dedifferentiated tumor [23].

CASE 10

Lingual (Intraoral) schwannoma is a rare finding and on extensive review of literature it was found to constitute an incidence of less than 1%. Numerous differentials like traumatic fibroma, neurofibroma, leiomyomas, granular cell tumors, hemangiomas, rhabdomyomas, lymphangiomas, pyogenic granulomas and benign salivary gland neoplasm should be excluded and differentiated from Schwannomas.²⁴ However this being an unusual site a diagnosis of lingual schwannoma should be kept in mind while diagnosing painless tongue nodules as in the present case scenario.

CASE 11

Neurofibromatosis (NF) an autosomal dominant disorder has been divided into two categories dermal (single peripheral nerve origin) and plexiform (multiple nerve bundles) by World Health Organization. Plexiform Neurofibroma (PN) is characterized by proliferation of Schwann cells that too from the inner aspect of nerve sheath and these results in a distorted, irregularly thickened and a tortuous structure. Oral manifestations are seen in a miniscule of 4-7% of

patients suffering from NF, amongst that too gingiva as a location was found in only one other case report [25]. Solitary PN should therefore be kept as a differential by pathologist in diagnosing asymptomatic lip swellings.

CASE 12

Basal Cell Carcinoma (BCC), a common cutaneous tumor has numerous morphological variants, adenoid. morphoeiform, namely cvstic. infundibulocystic, clear cell, pigmented, signet ring cell, adamantoid, gaint cell, schwanoid etc all together constituting less than 10% of all BCC's[26]. A close perusal of literature showed an incidence of only 6.67 % of the adenoid variant amidst all the histological subtypes, the occurrence in its pure form is even more rarely seen [27]. The two important differentials are trichoepitheliomas and adenoid cystic carcinoma. In adenoid BCC homogenous cytoplasmic staining is seen throughout the lesion with anti-bcl-2 monoclonal antibody differentiating helping in tricoepitheliomas. To exclude adenoid cystic carcinoma as a diagnosis S-100, EMA, CEA, CK-7 were done and found to be negative[26]. There should be an awareness of entities like cutaneous Adenoid cystic carcinoma and primary cutaneous apocrine carcinoma are the histological mimics and IHC along with clinical findings helps in achieving an accurate diagnosis.

CASE 13

Two contrasting primary malignant neoplasms presenting in a same patient simultaneously is an uncommon finding, here we report a case of both malignant melanoma (MM) and BCC in the same patient with the presence of metastasis from the melanoma focus at the same site. The abutment of BCC and MM is a very rare and uncommon finding and thus in such a cases while rendering a diagnosis the possibility of conjunction of two separate neoplasms should be kept in mind [28].

CASE 14

According to the WHO classification Adenosquamous Carcinoma (ASC) is a variant of squamous cell carcinoma. Its occurrence is usually as a mucosal carcinoma and is an uncommon malignant tumor of the head and neck region. For the histopathological diagnosis of ASC Alos *et al.* has stated the following diagnostic criteria:

- the most common component is usually keratinizing SCC;
- the second component is adenocarcinoma in the deeper portion; and
- Severe dysplasia or carcinoma in-situ (CIS) is seen in the surface epithelium [29].

All the three criteria were fulfilled in our case thus confirming the diagnosis.

CASE 15

anaplastic large Primary systemic lymphoma (ALCL) is designated as the neoplastic proliferation of lymphoid cells having an anaplastic appearance. It is an aggressive lymphoma characterized by presence of large pleomorphic "hallmark" cells having a kidney or horse shoe shaped nuclei with a constant CD30 expression on all neoplastic cells [30]. On extensive search of literature a report by Gustafson et al. was found of a 6 year old girl which was initially diagnosed as a neuroblastoma, they did not assess CD30 and ALK as there was no histological suspicion of ALCL but later on perusal it was considered and CD30 and ALK positivity confirmed the diagnosis. ALCL has been found to mimic non lymphomatous soft tissue tumors like rhabdomyosarcoma due to its varied spectrum of morphology presenting as diagnostic challenge to the histopathologist[31]. To conclude with while diagnosing pediatric soft tissue tumors ALCL should be considered as a differential and IHC should be applied in order to achieve the diagnosis without delay.

CASE 16

teratocarcinosarcoma is Sinonasal an extremely rare and aggressive neoplasm of paranasal sinuses. Characterized by varied histology, it comprises of combined histological features of teratoma and carcinosarcoma. Sinonasal teratocarcinosarcoma is a highly malignant neoplasm with poor long term survival. It is a rare tumor and extensive sampling is necessary to avoid misdiagnosis [32]. It occurs almost exclusively in nasal cavity and paranasal sinuses with occasional involvement of orbit, oral cavity and pharynx. This neoplasm was first described by Shanmugaratnam et al. as carcinosarcoma in 1983[33]. Histologically, the tumor show diverse morphology, comprising of carcinosarcoma with teratoid elements [32]. The most common is the epithelial component comprising of glandular or ductal structures and squamous epithelium, which may show fetal like clear cells. This immature fetal like squamous component is

quite characteristic of this tumor. The mesenchymal component may show fibroblastic or myofibroblastic cells with mature and immature osteoid, cartilaginous areas, smooth or skeletal muscle, these may show variable degree of atypia. The teratoid component includes fetal like clear squamous cells, organoid structures and neuroepithelium which may show rosettes or immaure blastemal like cells.

CONCLUSION

The purpose of this article is to bring an awareness of these rare and uncommon entities so as to achieve cancer control activities and expedite the diagnosis and management to give utmost patient care. The need of the hour is to prioritize, control and early detection of head and neck cancer in India with special emphasis on these uncommon entities.

REFERENCES

- Khetrapal S, Jetley S, Jairajpuri Z, Rana S, Kohli S. FNAC of head & neck lesions and its utility in clinical diagnosis: a study of 290 cases. Natl J Med Res. 2015; 5(1): 33-38.
- 2. Sharma M, Sharma A, Gandhi S, Khajuria A, Goswami KC. Histopathological patterns of head and neck lesions a two year retrospective hospital based study. Int J Res Med Sci. 2017;5:1282-7.
- Md Salahuddin Siddiqui, Rajeev Chandra, Abdul Aziz, Saurav Suman. Epidemiology and Histopathological Spectrum of Head and Neck Cancers in Bihar, a State of Eastern India. Asian Pacific journal of cancer prevention. 2012;13:3949-3953.
- 4. Mehrotra R, Singh M, Gupta RK, Singh M, Kapoor AK. Trends of prevalence and pathological spectrum of head and neck cancers in North India. Indian J Cancer. 2005;42:89-93
- Saini N, Hasija S, Gill MK, Kalhan S, Dutta S. Conjunctival Squamous Cell Carcinoma, A Rare Entity: Case Report of 2 Cases. Oncol Cance. r Case Rep.2017; 3: 132
- 6. Stephen Gichuhi, Mandeep S Sagoo. Squamous cell carcinoma of the conjunctiva. Community Eye Health Journal. 2016;29:52-53
- Ladani PS, Sailer H, Thadani SM, Shah M. Congenital sudoriferous cyst of the orbit: A case report and review of literature. J Cleft Lip Palate Craniofac Anomal. 2017;4:65-8.
- 8. Khetrapal S, Rana S, Jetley S, Jairajpuri Z. Poorly differentiated carcinoma of thyroid: Case report of anuncommon entity. J Can Res Ther. 2018;14:1142-4.
- Volante M, Collini P, Nikiforov YE, Sakamoto A, Kakudo K, Katoh R. Poorly differentiated thyroid carcinoma: The Turin proposal for the use of uniform diagnostic criteria and an algorithmic diagnostic approach. Am J Surg Pathol. 2007;31:1256-64

- Kini H, Nirupama M, Rau AR, Gupta S, Augustine A. Poorly differentiated (insular) thyroid carcinoma arising in a long-standing colloid goitre: A cytological dilemma. J Cytol 2012;29:97-9
- 11. Volante M, Fornari A, Rapa I, Papott M. Poorly differentiated carcinoma of the thyroid gland. Pathol Case Rev. 2009;14:219-23.
- 12. Galieni P, Cavo M, Pulsoni A. Clinical outcome of extramedullary plasmacytoma. Haematologica. 2000;85:47-51.
- Lester DR. Thompson, Jacqueline A. Wieneke, Markku Miettinen, and Dennis K. Heffner. Spindle Cell (Sarcomatoid) Carcinomas of the Larynx. A Clinicopathologic Study of 187 Cases. The American Journal of Surgical Pathology. 26(2): 153–170, 2002.
- 14. Jetley S, Jairajpuri ZS, Pujani M, Khan S. Exotic associations and presentations of an age old disease: spectrum of tuberculosis in a developing country. Int J Res Med Sci. 2016;4:2379-87.
- Safia rana, Jairajpuri S Zeeba, P K Raina, Sujata Jetley. Clear cell carcinoma of minor salivary gland Origin: a case of mistaken identity. National journal of medical research. 2014; 4:178-80.
- Barnes L, Eveson JW, Reichart P, Sidransky D, editors. World Health Organization Classification of Tumours. Pathology and Genetics of Head and Neck Tumours. Lyon: IARC Press. 2005;227-8.
- 17. Sicurella F, Gregorio A, Stival P,Brenna A. Clear cell carcinoma of minor salivary gland of tongue. Acta Otorhinolaryngol. 2004;24:157-60.
- Jetley S, Jairajpuri ZS, Rana S, Hasan MJ, Khan S. Fine Needle Aspiration Cytology Of Salivary Gland Oncocytoma And Its Diagnostic Challenges—A Case Report. The Internet Journal of Pathology. 2012;13(2).
- 19. Stomeo F, Melani F, Bozzo C, Fois V, Pastore A: Bilateral oncocytoma of the parotid gland. Acta Otolaryngol. 2006,126:324-326.
- 20. Monga S, Malik JN, Sharma AP, Jetley S. Diagnostic Dilemma of Polymorphous Low Grade Adenocarcinoma of Hard Palate. Journal of Case Reports. 2014 Mar 10;4(1):91-4.
- 21. Pintor MF, Figuera L, Martinez B. Polymorphous low grade adenocarcinoma: Review and case report. Med Oral Patol Oral Cir Buccal. 2007;12(8):549-551.

- 22. Fatahzadeh M. Palatal polymorphous low grade adenocarcinoma: case report and review of diagnostic challenges. Arch Orofac Sci. 2012;7(2):92-100.
- 23. Divyalakshmi M.R., Iyengar Asha R, Nagesh KS, Chhabra Sonal, Ramneek. Chondrosarcoma of Maxilla: Report of a rare case. Annals of Dental Research. 2012; 2 (2): 79-85.
- Qayoom S, Khan S, Bahadur S, Jetley S. Lingual schwannoma: A cytological diagnosis. J Cytol. 2016;33:111-2.
- Khetrapal S, Jairajpuri Z, Rana S, Pujani M, Jetley S. Plexiform Neurofibroma: An Unusual Diagnosis of Lip Swellings. IJSS Case Reports & Reviews. 2015;1(12):1-3.
- 26. Jetley S, Jairajpuri ZS, Rana S, Talikoti MA. Adenoid basal cell carcinoma and its mimics. Indian J Dermatol. 2013;58:244.
- Hussain I, Soni M, Khan BS, Khan MD. Basal cell carcinoma presentation, Histopathological features and correlation with clinical behaviour. Pak J Opthalmol. 2011;27:3-7.
- Shruti Sharma, Usha Agrawal, Pooja Gupta, Amar Bhatnagar, Zeeba Jairajpuri. Malignant melanoma and basal cell carcinoma of the face: a rare coexistence. Ann Saudi Med. 2013; 33(3: 304-306.
- 29. Alos L, Castillo M, Nadal A, et al. Adenosquamous carcinoma of the head and neck: criteria for diagnosis in a study of 12 cases. Histopathology. 2004; 44; 570–579.
- 30. Jairajpuri ZS, Rana S, Khetrapal S, Talikoti MA, Jetley S. Extranodal anaplastic large cell lymphoma mimicking sarcoma: A report of an interesting case. Int J App Basic Med Res. 2014;4:50-2.
- Gustafson S, Medeiros LJ, Kalhor N, Bueso-Ramos CE. Anaplastic large cell lymphoma: Another entity in the differential diagnosis of small round blue cell tumors. Ann Diagn Pathol. 2009;13:413-27.
- 32. Heffner DK, Hyams VJ: teratocarcinosarcoma (malignant teratoma?) of the nasal cavity and paranasal sinuses. A clinicopathological study of 20 cases. Cancer. 53:2140-2154,1984.
- 33. Shanmugaratnam K, Kunaratnam N, Chia KB, Chiang GS, Sinniah R: Teratoid carcinosarcoma of the paranasal sinuses. Pathology. 15:413-419, 1983.