Abbreviated Key Title: Sch J App Med Sci ISSN 2347-954X (Print) | ISSN 2320-6691 (Online)

Journal homepage: https://saspublishers.com/journal/sjams/home

Orthopedic Surgery

Malignant Histiocytofibroma of Anterior Tibial Tuberositis about a Case and the Review of the Literature

Driss Jeddi*, El Maqrout A, Kharmaz M, Lamrani MO, Mahfoud M, Bardouni AEl, MS Berrada

Department of Orthopedic Surgery, Ibn Sina Hospital, University Mohamed V, Rabat, Morocco

*Corresponding author: Driss Jeddi **DOI:** 10.36347/sjams.2019.v07i02.062

| **Received:** 07.02.2019 | **Accepted:** 18.02.2019 | **Published:** 28.02.2019

Abstract Case Report

Malignant histiocytofibroma is a group of tumors developed from primitive mesenchymal cells with both partial fibroblastic and histiocytic differentiation with collagen production and phagocytosis activity. Histiocytofibroma develops mainly in the muscles of the lower and upper limbs and is usually deep, but may be superficial subcutaneous localization, bone localization is much rarer. We report a case of malignant histiocytofibroma of the anterior tibial tuberosity in a young adult.

Keywords: Malignant histiocytofibroma, anterior tibial tuberosity.

Copyright © 2019: This is an open-access article distributed under the terms of the Creative Commons Attribution license which permits unrestricted use, distribution, and reproduction in any medium for non-commercial use (NonCommercial, or CC-BY-NC) provided the original author and source are credited.

Introduction

Malignant Histiocytofibroma it is a rare clinical entity presents only 3% to 4% of bone sarcomas mainly affects the male subject between 30 and 60 years. It affects mainly long bones.

OBSERVATIONS

The case is a 20-year-old patient (a girl), with no significant pathological history, presenting a swelling for 3 months compared to the 1/3 of upper right leg of rapid evolution, painful, with no visual inflammatory sign.

The clinical examination revealed a swelling of the upper 1/3 of the right leg. The knee joint was free.

The somatic examination was normal, and no lymphadenopathy was individualized. The biological check-up was normal without inflammatory syndrome.

Standard radiography showed a gap with the anterior tibial tuberosity (Figure 1). The assessment was supplemented by an MRI showing a heterogeneous T1 hypersignal tumor process taking the anterior tibial tuberosity (Figure 2). A biopsy was performed and the diagnosis of malignant histiocytofibroma was made.

The extension balance is negative. Methotrexate-based initial chemotherapy was initiated to decrease the size of the tumor, and two months later the patient underwent resection of the tumor.

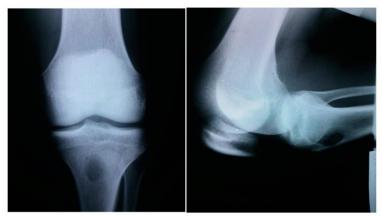

Fig-1: Standard RX of face and knee profile shows a lytic image of the anterior tibial tuberosity

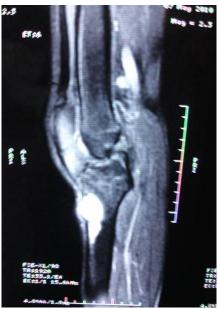

Fig-2: MRI of the knee shows the hyper-signal appearance of the anterior tibial tuberosity in T 1

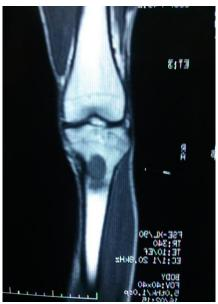

Fig-2: MRI of the knee shows the hyper-signal appearance of the anterior tibial tuberosity in T2

DISCUSSION

A rare tumor that mainly affects adults between the ages of 30 and 60, it affects men more than women. For most authors, pain is the most common sign of call, it is often located at the tumor site but can be projected and does not give way to the usual analgesics [1,2]. The swelling exists almost constantly, it is of variable volume.

The radiological signs are, at the beginning, minimal and can escape the interpretation, the radiological aspect and that of a lytic image is not always, characteristic [3,4].

Computed tomography gives more complete information about the bone, its environment, as well as the anatomical structures of the surroundings. MRI is

currently the most effective examination, it replaces or supplements CT, and it allows better characterization of tumor elements and their environment [5].

The diagnosis of certainty is based on anatomopathological examination, which can be performed either by trocar or by a surgical approach. Seen macroscopically, the tumor is often whitish, multilobulated, friable infiltrating and destroying all the plans of a region. Microscopically, they are small cells resembling other sarcomas with a mesenchymal ultrastructure [6,7].

The prognostic factors are based on the tumor volume, the initial site of the tumor, the age of the patient, the existence of metastases at the time of

diagnosis, the histological response to chemotherapy [8].

The treatment is based on chemotherapy first, in order to have a volumetric regression of the tumor; this chemotherapy is based mainly on methotrexate. Since the use of intensive chemotherapy, survival at 5 years is around 50 to 60% [9, 10].

Surgery is an act both diagnostic and therapeutic, its goal is to perform a satisfactory oncological intervention passing in any point in healthy tissue, it can be either conservative or radical [11, 12]. Metastases are possible and the target organs are the lung, the skeleton, the liver, the brain, the peritoneum and the ganglia.

CONCLUSION

Histiocytofibroma grade III is a malignant tumor that develops frequently in bone tissue and rarely in the soft tissues. The positive diagnosis remains difficult even on the anatomopathological level. The therapeutic management is heavy and combines a local treatment based on surgery and chemotherapy. Monitoring is clinical and radiological.

REFERENCES

- Rossi P, Ducasse A, Plutot M. Orbitopalpebral malignant histiocytofibroma. J Fr Ophthalmol. 2002; 25 (10): 1036-1042
- 2. Weiss SW, Enzinger FM. Malignant fibrous histiocytoma. An analysis of 200 cases. Cancer. 1978 Jun 1;41(6):2250-66.
- 3. Ferrara N, Baldi G, Di MM, Bellucci G, Baldi A. Atypical fibroxanthoma with osteoclast-like multinucleated giant cells. In Vivo. 2000;14(1):105-7.
- 4. Fletcher CD. Pleomorphic malignant fibrous histiocytoma: fact or fiction? A critical reappraisal based on 159 tumors diagnosed as pleomorphic sarcoma. The American journal of surgical pathology. 1992 Mar;16(3):213-28.
- 5. Soloeta R, Yanguas I, Saracíbar N, Goday JJ. Multiple clustered histiocytofibroma. Apropos of a case with immunohistochemical study. InAnnales de dermatologie et de venereologie 1994 (Vol. 121, No. 6-7, pp. 482-484).
- 6. Pulik M, Teillet FT, Teillet F. Malignant histiocytofibroma and Hodgkin's disease. Presse medicale (Paris, France: 1983). 1987 Oct;16(35):1760-.
- 7. Khaddar Kort R, Cherif F, Bouraoui S. Basal celllike hyperplasia one has histiocytofibroma. Ann Dermatol Venereol. 2004; 131 (11): 105-106
- 8. Penel N, Lartigau E, Fournier C, Vilain MO, Dansin E, Taieb S, Ceugnart L, Porte H, Wurtz A. Primary soft tissue sarcoma of the chest in adults: a retrospective study of 40 cases. InAnnales de chirurgie 2003 May (Vol. 128, No. 4, pp. 237-245).

- 9. Carip C. Malignant histiocytofibroma of the small intestine in a young immune deficient patient. Presse medicale (Paris, France: 1983). 2002 Feb;31(5):214-6.
- 10. Bui BN, Tabrizi R, Dagada C, Trufflandier N, ckle St E, Coindre JM. Update on soft tissue sarcomas. Bulletin du cancer. 2002 Jan;89(1):100-7.
- 11. Delepine F, Delepine G, Belarbi L, Markowska B, Alkallaf S, Cornille H, Delepine N. Diagnosis and treatment of malignant bone fibrohistiocytoma. InAnnales de medecine interne 2001 Nov (Vol. 152, No. 7, pp. 437-445).
- 12. Pouchard I, Ayzac L, Romestaing P, Mornex F, Reibel S, Gérard JP. Treatment of soft tissue sarcomas of the extremities and the trunk by conservative surgery and postoperative irradiation. Apropos of a series of 96 patients. Cancer radiotherapie: journal de la Societe francaise de radiotherapie oncologique. 1999;3(3):221-6.