# **Scholars Journal of Applied Medical Sciences**

Abbreviated Key Title: Sch J App Med Sci ISSN 2347-954X (Print) | ISSN 2320-6691 (Online)

Journal homepage: https://saspublishers.com/journal/sjams/home

**3** OPEN ACCESS

Chest and TB

# **Chest Wall Tuberculosis without Pulmonary Involvement**

Dr. Natraj M\*, Dr. Divya B, Dr. Irfan Ismail Ayub, Dr. Abdul Majeed Arshad, Dr. T. Dhanasekar

Department of Chest and TB, Sri Ramachandra University, Chennai, India

\*Corresponding author: Dr. Natraj M | Received: 07.01.2019 | Accepted: 17.01.2019 | Published: 28.02.2019

**DOI:** <u>10.36347/sjams.2019.v07i02.080</u>

Abstract Case Report

Tuberculosis affects almost every organ. Tuberculosis has become a major public health problem in India. It most commonly affects the lungs but musculoskeletal involvement can be seen in 1-2% of all TB cases. In that chest wall tuberculosis is very rare. Diagnosis is often delayed due to the lack of specific signs and symptoms. Here we report a 48-year-old male patient with primary chest wall tuberculosis with no pulmonary involvement.

**Keywords**: Tuberculosis, Chest wall, Diagnostic dilemma, atypical presentation.

Copyright © 2019: This is an open-access article distributed under the terms of the Creative Commons Attribution license which permits unrestricted use, distribution, and reproduction in any medium for non-commercial use (NonCommercial, or CC-BY-NC) provided the original author and source are credited.

### Introduction

Tuberculosis causes significant public health problem especially in the developing country like India. Chest wall tuberculosis is rare and can cause significant diagnostic and therapeutic challenge. The characteristic presentation of chest wall to is cold abscess. Rarely can it present with no lesion in the lung parenchyma or in the ribs [1].

#### CASE REPORT

A 48-year-old male patient came with complaints of painless swelling over the chest wall. This swelling has been present for more than 5 months in duration. Initially this was a non-progressive swelling but later it increased in size and burst open two days before he came to the institution. After it burst open, thick pus started discharging from the site. He had no complaints of cough, expectoration, hemoptysis, chest pain, wheeze and prior history of any TB infection. Patient complained of fever when he started developing the swelling two months back for seven days. He had no history loss of weight or loss of appetite. He had no significant past medical history with no history of any substance abuse. He was an auto driver by occupation. Physical examination was unremarkable with no clubbing or lymphadenopathy. Local examination of the

chest wall revealed a 2 x 2 cms ulcer with serous discharge. The ulcer was seen over the sternum at his level of fifth rib with undermined edges [Fig.1]. Respiratory examination was unremarkable.

His complete blood count, liver function test, renal function, serum electrolytes, urine routine examination was normal. His HIV was non reactive and HbA1c was normal. Mantoux was 17 mm after 48 hours. Chest X ray was normal [Fig.2]. CT thorax scan done showed a soft tissue dense lesion of size 2.6 x 1.2 cms with surrounding inflammatory changes in the subcutaneous plane overlying the sternum at fifth rib level and extending to the fifth costochondral junction. No evidence of pleural, parenchymal or mediastinal involvement [Fig 3]. Biopsy from the edge of the ulcer showed granulomas consisting of epithelioid cells, lymphocytes and Langhan's type of giant cells, which was conclusive for TB [Fig.4].

Thus the diagnosis of chest wall tuberculosis without lung involvement was made and he started on anti tuberculous drugs for the duration of 6 months. After completing 4 months of ATT the ulcer completely healed and there was good clinical response.

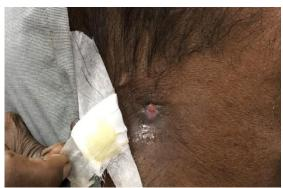

Fig-1: Lesion seen in the chest wall

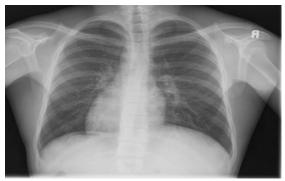

Fig-2: Normal CXR

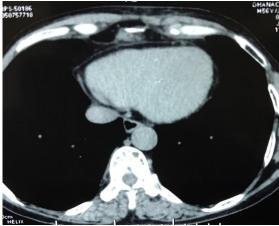

Fig-3: CT showing Soft tissue dense lesion with surrounding inflammatory changes in the subcutaneous plane overlying the sternum at fifth rib level and extending to the fifth costochondral junction

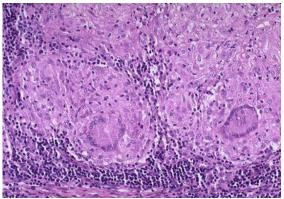

Fig-4: Histopathology (Hematoxylin and Eosin staining, 200x) shows Langhan's giant cell with granuloma

# **DISCUSSION**

Despite the improvement in the treatment TB still remains a major cause of mortality and morbidity especially in India [1]. Chest wall tuberculosis infections constitute 1 - 5% of all musculoskeletal TB, which constitutes 1 - 2% of all Tb cases [2]. The incidence is not expected to stay so low in the future because of the rapid emergence of the drug resistant number bacilli and increase in the immunocompromised patients [3]. Chest wall TB can involve sternum, rib infections costochondral junctions, costovertebral joints and vertebrae, frequently involving the margins of the sternum and rib shafts in almost 60% of the cases [4] as was evident in our case. There are three main mechanisms by which chest wall TB infection can occur (i) lymphatic spread, (ii) hematogenous dissemination, (iii) direct extension from pleural or parenchymal lesions [1]. In our case we believe that the most probable route of spread is lymphatic. Faure et al. [5] suggested lymph nodes of the chest wall become caseous and necrotic then burrow externally to form an abscess. These findings support the possibility of lymphatic spread in our case.

Laboratory investigations like CBC, ESR is usually unremarkable, as seen in our case [6]. Morris BS et al. [4] suggested CT thorax typically manifests cartilaginous destruction and soft tissue masses with rim enhancement and calcifications along with osseous and cartilaginous destruction. These findings were seen in our case. Histopathological examination usually establishes the diagnosis [7], as seen in our case showing caseating granuloma and Langerhans giant cells, which are characteristic of tuberculosis. Other possibilities of granuloma include sarcoidosis, atypical mycobacterial infection, crohn's disease, Histoplasmosis, Actinomycosis, Wegener's granulomatosis and Langerhans cell histiocytosis [8]. There is increase in number of atypical mycobacterial infection cases reported world wide our case had giant cells and necrosis in the histopathology, which is more in favour of mycobacterial tuberculosis [9]. Even though not performed in our case, real time PCR on GeneXpert platform can be used to establish the diagnosis [1]. Diagnosis of chest wall tuberculosis is usually challenging and delayed as seen in our case [1].

Treatment of chest wall tuberculosis is controversial. There are some series reporting good results with only anti tuberculous drugs while others reporting the requirement of surgery, although WHO recommends only standard tubercular drugs [2].

## **CONCLUSION**

Our case had a 2.6 x 1.2 cms indolent ulcer over the chest wall with serous discharge. There was no evidence of any parenchymal, mediastinal or pleural involvement in the CT thorax and with histology

showing caseating granulomas consisting of epithelioid cells, lymphocytes and Langhan's type of giant cells, the diagnosis of primary chest wall tuberculosis was made.

#### REFERENCES

- Gaude GS, Reyas AK. Tuberculosis of the chest wall without pulmonary involvement. Lung India: official organ of Indian Chest Society. 2008 Jul;25(3):135.
- Hossain M, Azzad AK, Islam S, Aziz M. Multiple chest wall tuberculous abscesses. JPMA. The Journal of the Pakistan Medical Association. 2010 Jul 1;60(7):589.
- 3. Dhillon MS, Gupta R, Rao KS, Nagi ON. Bilateral sternoclavicular joint tuberculosis. Archives of orthopaedic and trauma surgery. 2000 Apr 1;120(5-6):363-5.
- 4. Morris BS, Maheshwari M, Chalwa A. Chest wall tuberculosis: a review of CT appearances. The British journal of radiology. 2004 May:77(917):449-57.
- 5. Faure E, Souilamas R, Riquet M, Chehab A, Le Pimpec-Barthes F, Manac'h D, Debesse B. Cold abscess of the chest wall: a surgical entity?. The Annals of thoracic surgery. 19981;66(4):1174-8.
- 6. Ozol D, Koktener A, Uyar ME. Active pulmonary tuberculosis with vertebra and rib involvement: case report. Southern medical journal. 2006 Feb 1;99(2):171-4.
- 7. Agrawal V, Joshi MK, Jain BK, Mohanty D, Gupta A. Tuberculotic osteomyelitis of rib–a surgical entity. Interactive cardiovascular and thoracic surgery. 2008 Dec 1;7(6):1028-30.
- 8. Majeed MM, Bukhari MH. Evaluation for granulomatous inflammation on fine needle aspiration cytology using special stains. Pathology research international. 2011;2011.
- 9. Min KW, Ko JY, Park CK. Histopathological spectrum of cutaneous tuberculosis and non-tuberculous mycobacterial infections. Journal of cutaneous pathology. 2012 Jun;39(6):582-95.