## **Scholars Journal of Applied Medical Sciences**

**a** OPEN ACCESS Abbreviated Key Title: Sch J App Med Sci ISSN 2347-954X (Print) | ISSN 2320-6691 (Online) Journal homepage: <u>www.saspublishers.com</u>

Radio-diagnosis

# Osteonecrosis of the Femoral Head: Correlation of Radiographic Staging and Magnetic Resonance Imaging

Dr. Dhananjay Ghodke<sup>1</sup>, Dr. Prateek Singh<sup>2</sup>

<sup>1</sup>Associate Professor, Department of Radio-diagnosis, MGIMS, Sevagram, Wardha, Maharashtra, India <sup>2</sup>Senior Resident, Department of Radio-diagnosis, MGIMS, Sevagram, Wardha, Maharashtra, India

\*Corresponding author: Dr. Prateek Singh DOI: <u>10.36347/sjams.2019.v07i04.022</u>

Abstract

| **Received:** 07.04.2019 | **Accepted:** 24.04.2019 | **Published:** 30.04.2019

#### **Original Research Article**

Osteonecrosis of the femoral head (ONFH) is a pathologic condition primarily affecting younger and active population that usually leads to destruction of the hip joint and hence demanding hip arthroplasty. Of several diagnostic modalities, magnetic resonance imaging (MRI) is considered highly accurate method both for early diagnosis and for staging of the disease, the latter being useful for a positive outcome. The purpose of the present study was to correlate the plain radiographs with MRI in staging of ONFH. Total 104 patients (152 hips) of different age groups with ONFH were evaluated and classified according to the Association Research Circulation Osseous (ARCO) classification criteria with the use of plain radiographs and MRI. Sensitivity (SN), specificity (SP), positive predictive value (PPV), negative predictive value (NPV) and accuracy (AC) of plain radiographs were calculated. According to MRI, 22 hips were classified as stage I, 45 as stage II, 58 as stage III and 27 as stage IV. The SN, SP, PPV, NPV and AC of plain radiographs were for stage II 86.67%, 88.79%, 76.47%, 94.06% and 88.16% ; for stage III 79.31%, 93.62%, 88.46%, 88.00% and 88.16%; for stage IV 88.89%, 100.00%, 100.00%, 97.66% and 98.03% respectively. The results of the present study suggest that MRI should be incorporated in the classification of osteonecrosis to add accuracy and prognostic value.

Keywords: Radiographs; MRI; Osteonecrosis of femoral head; avascular necrosis; ARCO classification.

Copyright © 2019: This is an open-access article distributed under the terms of the Creative Commons Attribution license which permits unrestricted use, distribution, and reproduction in any medium for non-commercial use (NonCommercial, or CC-BY-NC) provided the original author and source are credited.

## **INTRODUCTION**

Avascular necrosis (AVN), also referred to as aseptic necrosis, ischemic necrosis or ONFH is a devastating disease caused by an ischemic injury toward the epiphyseal and sub-articular bone with sparing of the adjacent hyaline cartilage; that eventually results in the collapse of femur head and end-stage secondary osteoarthritis [1]. It is usually idiopathic and often bilateral - affecting both children (Legg-Calvè-Perthes disease) and adults (Chandler disease). It has also been called "the coronary disease of the hip" by Chandler as the disease simulates the ischemic condition in the heart [2].

The skeletal regions most frequently affected are femoral head, humeral head, knee (distal femur and proximal tibia) carpals, talus, metatarsals, and the mandible of patients in the second to fifth decades of life. The typical patient is a male, in his mid-30s. The clinical picture is nonspecific and involves the hip pain, dysfunction, and claudication. Apyrexia and negative inflammatory markers differentiate AVN from acute arthritis (e.g. rheumatoid and septic arthritis) [3].

Osteonecrosis can be idiopathic (primary) or secondary. Pathogenesis of ONFH is multifactorial (Table 1); certain etiologic factors are able to cause the disease by virtue of their action alone, whereas others may have synergistic action with endogenous or exogenous agents [4].

Non-invasive diagnostic tests used in detecting AVN include plain radiography, MRI, computed tomography (CT), skeletal scintigraphy, and single photon emission computed tomography (SPECT). Location of the affected hip by AVN can be determined Nevertheless, antero-posterior radiographs. by abnormalities in the subchondral area might be missed due to the fact that the former and posterior acetabular margins overlap the exceptional part of the femoral head. Hence, it's crucial to order a very good quality side radiograph of the femoral head. Consequently, a cross table lateral radiograph is not as adequate as a frog leg side to represent the architectural details of the femoral head [5, 6].

© 2019 Scholars Journal of Applied Medical Sciences | Published by SAS Publishers, India

Trauma	Metabolic disease		
Femoral neck fracture	Cushing disease		
Hip dislocation	Gaucher's disease		
Extensive burns	Gout		
Vessel trauma	Hyperparathyroidism		
Hematologic diseases	Corticosteroid use		
Sickle cell disease	Solid organ transplantation		
Thalassemia	Bone marrow transplantation		
Polycythemia	Acute lymphoblastic leukemia		
Alcohol consumption	Systemic lupus erythematosus		
Alimentary system diseases	Human immunodeficiency virus infection		
Pancreatis			
Ulcerative colitis			
Crohn's disease			
Coagulation disorders	Miscellaneous factors		
Antithrombin III deficiency	Smoking		
Protein C deficiency	Pregnancy		
Protein S deficiency	Chemotherapy		
Thrombocytosis	Radiation		
Disseminated intravascular coagulation	Decompression disease		

Table-1: Diseases or pathological conditions associated with ONFH

The "double-line" sign introduced by Mitchell et al. was considered pathognomonic for ONFH consists of an inner bright T2 line representing granulation tissue and an outer dark line representing sclerotic bone. It is best seen on T2 weighted sequences and reported in up to 80% of cases [7].

Furthermore, Technetium 99m diphosphonate imaging serves as a helpful technique for spotting osteonecrosis [8]. This was backed up by many researches that have confirmed that MRI is one of the most precise of all imaging methods [9].

The high spatial resolution and contrast resolution of CT allow analysis of morphologic features. The sensitivity of CT in detecting early AVN is 55%, which is similar to the sensitivity of planar nuclear medicine imaging. CT is more appropriate in evaluating the extent of involvement, such as subchondral lucencies and sclerosis during the reparative stage, before the onset of femoral head collapse and superimposed degenerative disease [10].

The choice of treatment for the ONFH remains one of the more complex problems for an orthopaedic surgeon. Without definite treatment approximately 70% to 80% of clinically diagnosed cases will progress and most will require some form of hip replacement within 3 to 4 years of diagnosis [11]. There are two main categories of treatment; the first targets the jointpreserving procedures and the second the jointreplacing procedures. The treatment is determined in large part by the stage of the disease [12]. It is important therefore to use a reliable and effective method of classification and staging.

Over the years, numerous different classification systems (Table 2) have been developed to evaluate patients with femoral head osteonecrosis [13]. However, for the purpose of this study, we use the stages of ARCO classification [14].

The purpose of the present study was to correlate plain radiographs and MRI findings for ARCO staging (Table 3) and to assess the sensitivity of plain radiograph in staging of ONFH.

	Marcus and	Ficat and Arlet	Modified Ficat	Steinberg	ARCO
	Enneking		and Arlet		
Year of	1973	1977	1985	1984	1993
introduction					
Contribution	Initial staging	Acknowledged	Acknowledged	Added MRI criteria	Added
	system	the need for a	presence	and lesion size and	location
		biopsy to	of ONFH with	category for	of lesion
		confirm	negative XR	subchondral fracture	
		functional		with no collapse	
		changes in bone			

Table-2: Evolution of different classification and staging systems for ONFH

© 2019 Scholars Journal of Applied Medical Sciences | Published by SAS Publishers, India

Stage	Radiological findings	Sub-classification
0	Histology + ; Radiograph/CT/MRI/scintigraphy -	-
Ι	MRI and/or bone scintigraphy + ; radiograph/ CT -	$+^{(a)}+^{(b)}$
II	Sclerosis, osteolysis	$+^{(a)}+^{(b)}$
III	Crescent sign, +/- flattening of articular surface	+ <sup>(a)</sup> $+$ <sup>(b)</sup> $+$ <sup>(c)</sup>
IV	Osteoarthritis, acetabular changes, joint destruction	-

#### Table-3: ARCO classification system

<sup>(a)</sup> Location of femoral head necrosis: 1) medial third, 2) median third, 3) lateral third.

<sup>(b)</sup> Size of femoral head necrosis: A) minimal <15%, B) moderate 15–30%, C) extensive >30% <sup>(c)</sup> Intrusion degree of femoral head contour: A) <2 mm, B) 2–4 mm, C) >4 mm

### **MATERIALS AND METHODS**

This retrospective study was carried out at radiology department of tertiary care rural hospital using electronic data of radiography and MRI done from May 2015 to Jan 2019.

Total 104 patients (152 hips) of different age groups with ONFH were evaluated. The imaging study of these patients was performed with plain radiographs (anteroposterior and frog-lateral views) and MRI (1.5T Magnetom Avanto - Siemens Medical Systems). All patients underwent the same imaging protocol (Table 4).

	Table-4. Technical parameters and sequences used					
Seq	uences	Orientation	TR (ms)	TE (ms)	Slice thickness	FOV
S	TIR	Coronal	3500	53	4	256×256
T2	2 FSE	Coronal	3600	89	4	256×256
T1	FSE	Coronal	380	11	4	256×256
T2	2 FSE	Axial	4320	89	5	512×256
T1	FSE	Axial	427	11	5	512×256

#### Table-4: Technical parameters and sequences used

TE: echo time, TI: time of inversion, TR: repetition time, FOV: field of view, NEX: number of excitations

Statistical analysis was carried out using SPSS software ver.21 after collecting patient data in a master chart. MRI was considered as the modality of choice for making final diagnosis of AVN and radiographs were

compared with the MRI findings using standard formulae to arrive at the test characteristics.

## **OBSERVATIONS AND RESULTS**

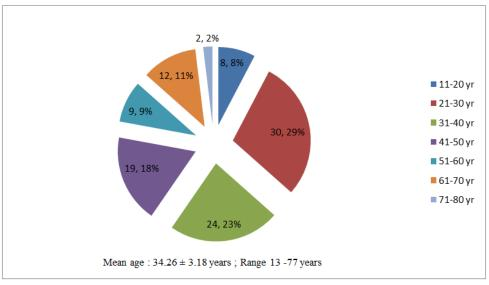

Fig-1: Distribution of patients according to age

Table-5: Distribution of the patients according to gender
---

Gender	Gender Number Percentage (%)						
Male 71 68.2							
Female 33 31.7							
Male to female ratio was 2.1:1							

© 2019 Scholars Journal of Applied Medical Sciences | Published by SAS Publishers, India

union of th	ie putients	according to stat
Hip	Number	Percentage (%)
Right	31	30
Left	25	24
Bilateral	48	46

#### Table-6: Distribution of the patients according to side of hip affected

## Table-7: Evaluation of the osteonecrotic lesion with MRI and radiographs

STAGE	MRI	Radiographs	COMMENTS
ARCO I	22	Normal	Radiographs are negative in Stage I
Location			
<ul> <li>Medial</li> </ul>	8		
• Median	6		
o Lateral	8		
Area involved			
o >15%	5		
o 15-30%	6		
o >30%	11		
ARCO II	45	39	Overestimation $n = 6$ as stage III
Location			
o Medial	2		
o Median	17		
<ul> <li>Lateral</li> </ul>	26		
Area involved			
o >15%	4		
o 15-30%	19		
o >30%	22		
ARCO III	58	46	Underestimation $n = 12$ as stage II
Location			
<ul> <li>Medial</li> </ul>	1		
o Median	13		
<ul> <li>Lateral</li> </ul>	44		
Area involved			
o >15%	3		
o 15-30%	10		
o >30%	45		
Surface collapse/ depression			
○ >15% / <2 mm	12		
o 15-30% / 2-4 mm	35		
○ >30% / >4 mm	11		
ARCO IV	27	24	Underestimation $n = 3$ as stage III

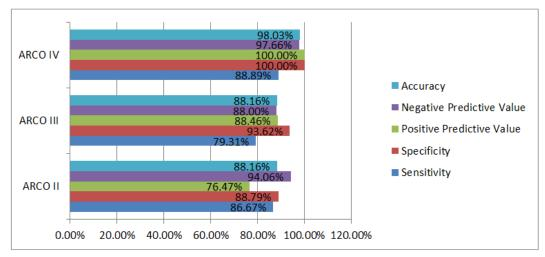

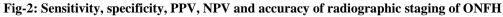

© 2019 Scholars Journal of Applied Medical Sciences | Published by SAS Publishers, India

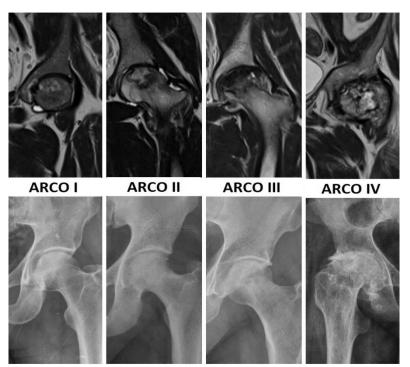

Fig-3: Various stages of ONFH on MRI and radiographs

## **DISCUSSION**

Early diagnosis of ONFH is crucial for the therapeutic management and outcome. The ideal classification system should correspond accurately to the pathologic and radiographic changes of osteonecrosis, and should clearly and distinctly characterize each stage in a reproducible manner.

The comparison of the plain radiographs and MRI showed that the evaluation with plain radiographs for the staging of the osteonecrotic lesion is overestimated or underestimated. As a general rule, the radiographs overestimate stage II lesions and underestimate stage III lesions. This confirms the earlier reports of others who have described MRI as being more sensitive than plain radiography like the work done by A.H. Zibis *et al.* [15]; David J. Sartoris *et al.* [16]; Beverly G. Coleman *et al.* [17] and William G. Totty *et al.* [18] in addition to above finding Donald G. Mitchell *et al.* [19] also stated that MRI is a promising modality for characterizing the extent and severity of the necrotic process and its complication.

The results of the present study show that the additional information provided by MRI, may modify the classification of the hip osteonecrosis in any stage of the disease. A limitation of the present study is the absence of any histological confirmation.

Table-8: Comparison of sensitivity, sp	pecificity, PPV, NPV of radiog	graphic staging of ONFH

	ARCO II		ARCO III		ARCO IV	
	A.H. Zibis et al.	Our study	A.H. Zibis et al.	Our study	A.H. Zibis et al.	Our study
Sensitivity	88%	86.67%	79.2%	79.31%	76%	88.89%
Specificity	90.5%	88.79%	82%	93.62%	100%	100%
PPV	78.6%	76.47%	80.8%	88.46%	100%	100%
NPV	95%	94.06%	87.2%	88%	90.9%	97.66%

## CONCLUSION

The evaluation of an osteonecrotic lesion based only on plain radiographs could miss important information. The use of MRI findings could considerably improve the accuracy and prognostic value on staging, allowing thus the surgeons to achieve a better choice of treatment and a better outcome in patients with hip osteonecrosis.

#### Acknowledgements

We cordially thank Dr. Makrand, Mr. Sachin and Mr. Dhananjay.

#### REFERENCES

 Mirzai R, Chang C, Greenspan A, Gershwin ME. Avascular necrosis. Comprehensive therapy 1998; 24:251-5.

- 2. Chandler FA. Coronary disease of the hip. J Int Coll Surg. 1949; 11:34-6.
- 3. De Filippo M. Le Osteonecrosi. Quaderni di radiologia muscoloscheletrica. Timeo Ed. 2013.
- Malizos KN, Karantanas AH, Varitimidis SE, Dailiana ZH, Bargiotas K, Maris T. Osteonecrosis of the femoral head: etiology, imaging and treatment. European journal of radiology. 2007 Jul 1;63(1):16-28.
- 5. Tofferi JK, Gilliland W. Avascular necrosis. Differential Diagnoses & Workup. 2012.
- Jacobs B. Epidemiology of traumatic and nontraumatic osteonecrosis. Clinical orthopaedics and related research. 1978(130):51-67.
- Glickstein MF, Burk Jr DL, Schiebler ML, Cohen EK, Dalinka MK, Steinberg ME, Kressel HY. Avascular necrosis versus other diseases of the hip: sensitivity of MR imaging. Radiology. 1988 Oct;169(1):213-5.
- Steinberg ME. Diagnostic imaging and the role of stage and lesion size in determining outcome in osteonecrosis of the femoral head. Techniques in Orthopaedics. 2001 Mar 1; 16(1):6-15.
- Khanuja HS, Mont MA, Etienne G, Hungerford DS. Treatment algorithm for osteonecrosis of the hip. Techniques in Orthopaedics. 2001 Mar 1; 16(1):80-9.
- Sarikaya I, Sarikaya A, Holder LE. The role of single photon emission computed tomography in bone imaging. Seminars in Nuclear Medicine. 2001; 31(1);3–16.
- Parsons SJ, Steele N. Osteonecrosis of the femoral head: Part 1 Aetiology, pathogenesis, investigation, classification. Current orthopaedics. 2007 Dec 1; 21(6):457-63.
- Tripathy SK, Goyal T, Sen RK. Management of femoral head osteonecrosis: Current concepts. Indian journal of orthopaedics. 2015 Jan;49(1):28.
- Steinberg ME, Steinberg DR. Classification systems for osteonecrosis: an overview. Orthopedic Clinics. 2004 Jul 1;35(3):273-83.
- Gardeniers JW. A new international classification of osteonecrosis of the ARCO-committee on terminology and classification. ARCO news. 1992; 4:41-6.
- Zibis AH, Karantanas AH, Roidis NT, Hantes ME, Argiri P, Moraitis T, Malizos KN. The role of MR imaging in staging femoral head osteonecrosis. European journal of radiology. 2007;63(1):3-9.
- Sartoris DJ, Resnick D. MR imaging of the musculoskeletal system: current and future status. American Journal of Roentgenology. 1987 Sep 1; 149(3):457-67.
- Coleman BG, Kressel HY, Dalinka MK, Scheibler ML, Burk DL, Cohen EK. Radiographically negative avascular necrosis: detection with MR imaging. Radiology. 1988 Aug; 168(2):525-8.
- Totty WG, Murphy WA, Ganz WI, Kumar B, Daum WJ, Siegel BA. Magnetic resonance imaging of the normal and ischemic femoral head.

American journal of roentgenology. 1984 Dec 1; 143(6):1273-80.

 Mitchell DG, Rao VM, Dalinka MK, Spritzer CE, Alavi A, Steinberg ME, Fallon M, Kressel HY. Femoral head avascular necrosis: correlation of MR imaging, radiographic staging, radionuclide imaging, and clinical findings. Radiology. 1987 Mar; 162(3):709-15.

© 2019 Scholars Journal of Applied Medical Sciences | Published by SAS Publishers, India