# **Scholars Journal of Medical Case Reports**

Abbreviated Key Title: Sch J Med Case Rep ISSN 2347-9507 (Print) | ISSN 2347-6559 (Online) Journal homepage: https://saspublishers.com OPEN ACCESS

**Ophthalmology** 

# **Eye Lesions during HIV/AIDS Infection: About 75 Patients**

Belhadi Othmane<sup>1\*</sup>

<sup>1</sup>Ophthalmology Department, KHENIFRA Hospital, X89P+6PC, Khenifra Road, Meknes, 54000, Khenifra, Morocco

**DOI:** 10.36347/sjmcr.2022.v10i11.002 | **Received:** 17.09.2022 | **Accepted:** 26.10.2022 | **Published:** 05.11.2022

\*Corresponding author: Belhadj Othmane

Ophthalmology Department, KHENIFRA Hospital, X89P+6PC, Khenifra Road, Meknes, 54000, Khenifra, Morocco

### **Abstract**

**Original Research Article** 

Ocular attaints during AIDS are multiple and can affect both the ant segment, post, and appendices. Post-segment disorders may be directly related to HIV itself, opportunistic infections, or neoplasia dominated lymphoma. Changes in vision are mainly due to retinitis CMV (most common) and retinitis VZV (most severe) Eye surveillance of AIDS patients is therefore very important. General antiviral treatments do not prevent relapse and have hepatic and renal side effects.

Keywords: HIV/AIDS Infection, Post-segment disorders, Eye surveillance, outpatient treatment center.

Copyright © 2022 The Author(s): This is an open-access article distributed under the terms of the Creative Commons Attribution 4.0 International License (CC BY-NC 4.0) which permits unrestricted use, distribution, and reproduction in any medium for non-commercial use provided the original author and source are credited.

### Introduction

HIV (human immunodeficiency virus) is a virus that attacks the body's immune system. If HIV is not treated, it can [7] to AIDS (acquired immunodeficiency syndrome) [1].

OMS 2010 [2] - World: 33.3 million people living with HIV:

Eye injuries may be of interest to:

Ocular Adnexa, anterior and posterior segments. Compromise functional prognosis if not PXF\*

The purpose of my work is to report eye lesions (their frequency and their nature) during the evolution of HIV/AIDS infection in a Moroccan population.

### MATERIALS AND METHODS

A prospective study with preliminary results on patients with seropositive or AIDS followed at the outpatient treatment center (ATC) or hospital.

The biological diagnosis of HIV infection was made using the ELISA (Enzyme-Linked Sorbent Assay) and Western Blot tests.

CD4 was measured using automatic techniques (Automatic Flow Cytometry (FACS Count) and laser flow cytometry.

Every patient has benefited from a review of the file, Bilateral and comparative ophthalmologic examination.

Some patients were referred for the supplement to support.

PXF\*: capsule pseudo-exfoliation

## RESULTS

Table 1: Distribution by age group

	, 8 8 <b>1</b>		
Age groups	Frequency	Percentage	
0 — 14 years	3	4%	
16-30 years	11	14,66%	
31-45 years	41	54,46%	
46-60 years	15	20%	
61-75 years	5	6,66%	
Total	75	100%	

Average age: 41 years (7-71 years); >50% [31-45 years [, 4% ≤ 15 years (2 boys of 7 years each of HIV-positive parents and an emancipated young woman of 15 years).

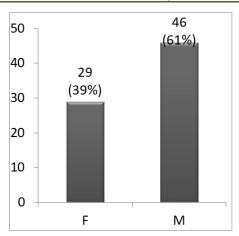

Fig 1: Distribution by gender (Gender ratio: 1,88.)

Table 2: Distribution by rate of CD4

Number of CD4/mm <sup>3</sup>	Frequency	Percentage
ND	1	1,33
< 50	8	10,66
[50,100[	5	6,66
[100,200[	14	18,66
> 200	47	62,66
Total	75	100

Average of CD4 rate: 274.61 cell/mm³ (2 807 cell/mm³);

□ 10,66% P : CD4 < 50 copies/mm<sup>3</sup>;

□ 6,66% P : CD4 [50- 100/mm<sup>3</sup>].

**Table 3: Anterior segment disease** 

O	Lesions	Frequency	Percentage
C	Blepharitis	1	1,33
U	Complicated cataract	3	4
L	Chalazion	1	1,33
A	Conjunctivitis and LCET	7	9,33
R	Eyelid edema	3	4
	Kaposi Sarcoma	1	1,33
	Second eye syndrome	2	2,66
A	Anterior uveitis	3	4
D	Ophthalmic Zona	1	1,33
N			
E X			
A			
A			
+			
Å			
S			
3			

**Table 4: Posterior segment lesions (SP)** 

Tubic it I obtained beginning (b1)			
	Lesions	Frequency	Percentage
	Venous dilation and without hemorrhage	1	1,33
P	Cotton wool spots	1	1,33
S	CMV retinitis	3	4
	Ocular Toxoplasmosis	2	2,66

Infection of Ocular adnexa+ AS\*+PS\* | 29 | 38,66%

AS\*: anterior segment / PS\*: Posterior segment

Table 5: Correlation of CD4 rates and ocular involvement (ocular adnexa + AS)

O	Lesions	Average of CD4
C	Blepharitis	280
U	Complicated cataract	42
L	Chalazion	187
A	Conjunctivitis and LCET	311
R	Eyelid edema	80
	Kaposi Sarcoma	124
١.	Second eye syndrome	659
A	Anterior uveitis	59
D	Ophthalmic Zona	non-specified
N		
E X		
A		
A		
+		
A		
S		

Table 6: Correlation between CD4 rate and PS involvement

	Lesions	Average of CD4
	Venous dilation and without hemorrhage and without cotton wool spots	143
S	Cotton wool spots	100
P	CMV retinitis	14
	Ocular Toxoplasmosis	89

# **DISCUSSION**

### Gender:

Female predominance [5, 6].

Our series: male predominance (Table 1) El Mansouri (Morocco) et Matos (Brazil) [3].

This male trend ≠ global situation of the HIV epidemic where epidemic mainly affects women

### Age:

The average age of our patients (41 years)

Eyana (34 years), El Mansouri (35 years), Ebana (38 years), Lamzaf (39 years),

Young adults are mostly affected

### The prevalence of eye damage:

Our Serie: 38,66%

Western literature: 42% - 75 % [10,14,15];

France, B. Gerard, 52,17% pediatric population [4]

### **African Series:**

Morocco: Lamzaf: 24%, RCA, Yaya G.: 30 %, Eyana: 60,2%, et Balo: 60,5%, in Togo [5], in Cameroun, Ebana: 63,2%.

The disparity in prevalence: epidemiological specificities, PXF, Recruitment.

# Lesions of Anterior segment and adnexa / infectious disease (Table 3) idem Eyana, Ebana

#### Kaposi Sarcoma

In our series 1 case was suspected: typical lesion, nodular, purple, hard, and painless at the outer

1/3 of the upper end of the lower right eyelid. In Togo Eyana 1 case (0,4%); Ebana 2 cases (3,5 %) in Cameroun.

### **Anterior uveitis**

3 cases (4%): CD4 at 59 cell/mm<sup>3</sup>.

Apart from other infectious etiologies:

HIV⇒anterior uveitis⇒HIV test/uveitis etiological assessment

Medicines/prevention of IO (rifabutin, cidofovir, sulfamates).

Uveitis [5, 7].

### **Complicated cataract**

3 cases (4%)

Literature: 40% of uveitis of all causes complicate cataract [6]

### Ophthalmic Zona

Eyana: 20 cases (7,1%), Ebana: 7 cases (12,3%).

Our Serie 1 case (1,33%) Inaugural demonstration of HIV infection.

Ophthalmic Zona: HIV Test

61% of patients < 44 years with ophthalmic zona, HIV test (+).

### **CMV** retinitis

Definition of AIDS, most common OI, 30-40% of PHAs, Before the HAART era, CD4 < 50 cell/mm<sup>3</sup>; prognosis is dark 1 year.

Asymptomatic (40%), blindness in 2-3 months FO monitoring [4-6].

In France, B. Gerard, 0 cases (pediatric population HIV positive).

In Togo: Eyana 2 cases (1.8%), Balo, 43 cases (20%) In Morocco, Lamzaf (2010) 4 cases (3.5%), El Mansouri (1999) 18 cases (4.8%),

In Cameroon Ebana 8 cases (14%),

Our series 3 cases (4%), CD4 average of 14 cel/mm<sup>3</sup>.

# Correlation between CD4 levels and the occurrence of this condition.

S. Cardine, 1 cas de rétinite à CMV / CD4 normal (423 cel/mm³) [7].

### **Ocular Toxoplasmosis**

2nd ocular IO occurs in 3-4% of cases.

El Mansouri 1 case (0,2%), Lamzaf in Morocoo 1 case (0,9%), our serie cases (2,66%), Matos (8,5%) and in Togo, Eyana (8,2%),

CD4: 89 cellules/mm³⇒CD4 correlation ↔ Ocular Toxoplasmosis

Rate agrees with the notion that, chorioretinitis toxoplasmosis occurs earlier than CMV retinitis.

## **CONCLUSION**

Eye lesions during HIV infection are not uncommon (38.66% in our series). They can lead to the diagnosis of HIV infection and/or complicate its progression.

Severe some of these eye lesions can lead to blindness, thus altering the quality of life of these patients already sufficiently weakened and precipitating their death.

The ophthalmological examination must be part of the initial assessment and monitoring of HIV-positive or AIDS patients. Do not hesitate to ask for HIV serology in case of suspicious lesions.

### REFERENCES

- 1. Center for disease control and prevention.
- OMSUNAIDS: World AIDS Epidemic Report 2010.
- 3. El Mansouri. (2000). Eye damage during HIV infection at Casablenca UHC. *Bull Path Exot*, 93(1), 14-16.
- 4. Girard, B. (1997). Ophthalmological manifestations observed in a pediatric HIV-positive population. JFO.
- Balo, K. P. (1999). CMV retinites and ocular complications of AIDS in Togo. JFO, Masson, Paris, 22(10), 1042-1046.
- Antoine Brézin. Uveitis, SFO and Masson, 2010:721.
- 7. Cardine, S. (2001). Retinite at CMV despite normal CD4 levels in an HIV patient. JFO, Paris Masson, 24(9), 971-974.