# **Scholars Journal of Medical Case Reports**

Abbreviated Key Title: Sch J Med Case Rep ISSN 2347-9507 (Print) | ISSN 2347-6559 (Online) Journal homepage: <u>https://saspublishers.com</u> **OPEN ACCESS** 

Medicine

# Vitamin D Dependent Rickets Type IB as a Rare Cause of Rickets, Case Report and Literature Review

Amer O. AL Ali<sup>1\*</sup>, Mohammed A. Soeid<sup>1</sup>, Aiyl H. Nami<sup>1</sup>, Mohammad Q. Masmali<sup>1</sup>, Abdulaziz M. Safhi<sup>1</sup>, Ahmad A. Majrabi<sup>1</sup>, Marwah A. Agsam<sup>1</sup>, Adil Alsumm<sup>1</sup>, Mohammed A. Mahnashi<sup>1</sup>, Norah A. Haltani<sup>1</sup>, Haitham A. Muharraq<sup>1</sup>, Mansour A. Mobaraki<sup>2</sup>, Shemah M. Hakami<sup>3</sup>, Fatimah M. Hakami<sup>4</sup>, Mohammed I. Gadry<sup>4</sup>, Samirah M.Qumayri<sup>5</sup>, Ali Abdulrahman Refaei<sup>6</sup>

<sup>1</sup>King Faha Hospital, Jazan, KSA
<sup>2</sup>Jazan Gereral Hospital, Jazan, KSA
<sup>3</sup>Alsafa Primary Health care, Jazan, KSA
<sup>4</sup>Prince Mohammed Bin Nasser Hospital, Jazan, KSA
<sup>5</sup>Nurse, Primary Health Care, Jazan, KSA
<sup>6</sup>Pedia Consultant Jazan General Hospital, Jazan, KSA

DOI: 10.36347/sjmcr.2022.v10i11.018

| **Received:** 09.10.2022 | **Accepted:** 14.11.2022 | **Published:** 22.11.2022

\*Corresponding author: Amer O. Al Ali King Faha Hospital, Jazan, KSA

#### Abstract

*Aim*: The aim of this paper to report one case with vitamin D-dependent rickets, type IB. *Methods*: Diagnosis has been established based on physical examination, laboratory findings and radiological examination and confirmed by positive gentic mutation. *Results*: Here we report a 3 year old Saudi female who present with valgus deformity of the feet and delayed motor development with biochemical, radiological evidence of vitamin D disorders. Since vitamin D level was low she was assumed and treated as being due to vitamin D deficiency and treated with cholecalciferol / one alpha for 1 year, but there was no improvement, latter on referred to us where we did gentic study which show a positive gentic mutation *at CYP27B1* confirming diagnosis of Vitamin D dependent Rickets 1B, and treatment with Calcitriol then patient show great improvement within 4 weeks, Alkaline phosphatase and PTH both drop to normal levels. Clinical and radiological evidence of the improvement was seen after 3 months of Calcitriol. *Conclusions:* In this paper, we raise the awareness that Rickets with low vitamin D25 level not always mean deficiency, especially if patient fail to improve with cholecalciferol, and in such case, a rare inherited disorder of Vitamin D activation and action should be looked for, and gentic study is helpful in such cases.

Keywords: Rickets, CYP2R1, VDDR1B, 25-hydroxylase enzyme.

Copyright © 2022 The Author(s): This is an open-access article distributed under the terms of the Creative Commons Attribution 4.0 International License (CC BY-NC 4.0) which permits unrestricted use, distribution, and reproduction in any medium for non-commercial use provided the original author and source are credited.

## INTRODUCTION

Classical vitamin D deficiency remains the major cause of rickets among children worldwide. A combination of poor nutritional, social, and climatic conditions explains much of this deficiency. Even in sunny countries such as Saudi Arabia, rickets remains prevalent in different age groups [1-3].

The prevalence of vitamin D deficiency (25hydroxyvitamin D3 [25(OH) D3] is  $\leq$ 25 nmol/L) and vitamin D insufficiency (25(OH)D3 level is 25-50 nmol/L) in children and adolescents between 6 and 15 years of age in the Kingdom of Saudi Arabia is 44.5% and 49.9% respectively, over all 95.4% angham *et al.*, [2]. In order to accurately diagnose the cause of the rickets, one should understand its activation pathway. Figure 1, show the pathway of vitamin D activation pathway.

Cholecalciferol (vitamin D-3) is formed in the skin from 5-dihydrotachysterol. This steroid undergoes hydroxylation in 2 steps. The first hydroxylation step occur in the liver by 25-hydroxylase to produce 25(OH) D3 and the second step of hydroxylation occur in proximal convoluted tubules in kidney by  $1\alpha$ -hydroxylase to produce hormonally active 1, 25-dihydroxyvitamin D3.

Any defect in this pathway or inadequate level of bone Ca, Po4 or ALP, may lead to Rickets. VDDR 1B, (MIM 600081), is an autosomal recessive disorder, caused by Mutations of CYP2R1 gene responsible to produce 25 Hydroxylase enzyme in the liver [3-7].

Citation: Amer O. AL Ali *et al.* Vitamin D Dependent Rickets Type IB as a Rare Cause of Rickets, Case Report and Literature Review. Sch J Med Case Rep, 2022 Nov 10(11): 1136-1140.

Case Report

It is a very rare condition that has been reported to currently affect around Seven families [7-12] patients will have low level of vitamin D 25, this is why it is common to miss it and wrongly labeled and treated as being vitamin D deficiency. In KSA, VDDR1B have been reported in 3 papers [2, 12, 13]. Those patients with VDDR1B) will respond to calcidiol (Vitamine D which is already hydroxylated with 25 hydroxylase enzyme) [7, 8].

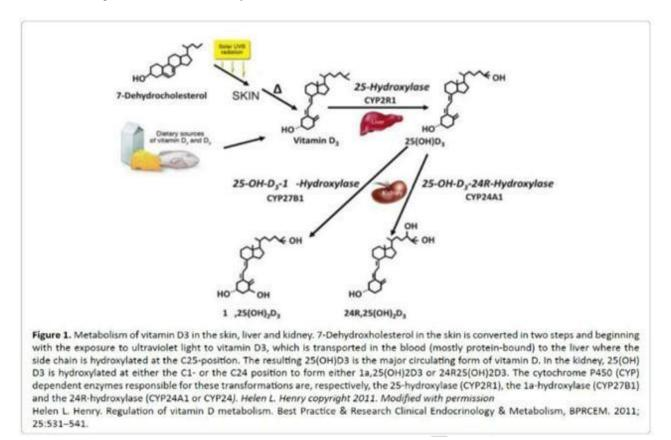

#### History

In this report we describe, 3 years old a Saudi female, with a history of delayed walking and feet deformity, she had no history convulsion or malabsorption or any chronic disease. Her nutritional history was adequate and she was not exclusively breastfeeding.

Positive consanguinity and no family history of rickets, and her mother had normal vitamin D25 level during pregnancy.

Patient was treated at other hospital with cholecalcefrol / one alpha and Calcium globionate for 1 year with significant improvement.

Her examination shows frontal bossing, rachitic rosary. Growth parameters show growth restriction, height, - 3 SD but her weight was -1 SD. with lower limb abnormalities (genu valgus) and mild hypotonia.

Other systemic examination was unremarkable investigations.

Test	Result	Normal Range
vitamin D25 level of 10 ng/dl	10 ng/dl (low )	30-70 ng /dl
Vitamin D1, 25	17 pg/ml (normal	15-75 pg/mL ),
РТН	120 pmol /l (high)	2-7 Pmol/l
ALP	2800 U/L (high)	150-350 u/1
Phosphorus	0. 5mmol/L (low)	1. 2 - 2. 8 MMOL /
Calcium	1.8 mmol/L (low)	2. 2-2. 8 mmol/L
Ca /Creatinine ratio in urine =	0.1 mmol (low)	Less than 0.2

Other electrolyte and CBC, Renal, Liver function, Celiac screening was normal.

#### Radiology

X. ray show active rickets (A), which was resolved 3 months after calcitriol (B).

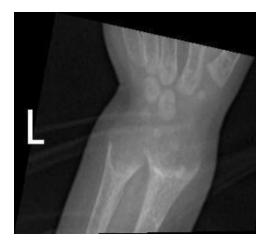

### Gentic study:

Direct sequencing of *CYP27B1* revealed known and previously reported a homozygous missense mutation at c.367+1G>A.

### **Diagnosis and Treatment**

Since patient received for 1 vear cholecalciferol and one alpha without anv improvement, our impression was VDDR1B which was confirmed latter on by a positive gentic mutation and we start Calcitriol 1 mic od, elemental Calcium 50 mg /kg/day for 1 month in order to avoid hunger bone syndrome plus Phosphorus supplements of 250 mg for 3 weeks then was stopped to avoid stimulation of PTH by phosphate.

Surprisingly, after 4 weeks of Calcitriol, all biochemical parameters was normalized including ALP, PTH, CA, Po4, and start to move at age of 3.5 years, after 5 months of calcitriol.

B. Wrist X. ray 3 months after Calcitriol

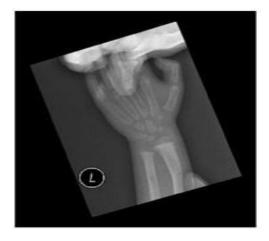

## DISCUSSION

Rickets is a common bone mineralization disorder worldwide most of the cases are caused by vitamin D 25 deficiency which can be diagnosed base on history of poor nutrition, more common in exclusively breastfed infants, those with poor sun exposure or in infants born to a mother with untreated Vitamin D Deficiency during pregnancy.

Most physicians will treat those kids with rickets and low level of Vitamin D 25 with cholecalciferol. And most of them will respond well to this treatment. But sometimes patient might not respond well to cholecalciferol. In such cases one should think and ask why patient is not responding. Causes of poor response include, poor compliance, inadequate dose, malabsorption, if those ruled out, then one should think about the rare inherited genetic causes of Rickets like VDDR1b.

VDDR1b commonly confused with simple Vitamin D deficiency because both will have same clinical, biochemical, radiological picture of active Rickets, including low level of Vitamin D 25 level. The best way to differentiate between them is to check the gene for VDDR1B named CYP2R1 gene [2, 4, 15, 16].

In our patients who have clinical, radiological, biochemical manifestation of Rickets which started early in life (6 months) and was treated in another hospital as being Vitamin D deficiency and given cholecalciferol for 6 months and then one alpha for 6 months then was referred to us. After we review her history, we found that she was not exclusively breastfeeding and nutritional history was adequate, and mother Vitamin D level was normal, but the baby has very low level of Vitamin D25 this raise our concern for the possibility of poor medication adherence but parents ensure that was not the case, then malabsorption was ruled out by the absence of diarrhea, and Celiac screening was negative. After those possible causes of poor response was ruled out, then we thought about the possibility of the inherited genetic cause of Rickets, first come to our mind was VDDR1a, but those should respond well to one alpha supplements which our patient received for 6 months Without a response.

So, since the patient was already in Vitamin D, Ca, supplements for a long time and its confusion if labs done while the patient still on treatment, so we decide to stop all treatment for 2 weeks, then to repeated all labs, and result came as typical picture of Rickets, with low level of Vitamin D 25 (see investigation above). From those labs our diagnosis was VDDR1B, so gene was requested and result still pending, and we start trial of calcitriol 1mic od, and after few weeks of Calcitriol, ALP, PTH, Ca, Po4 all was dropped to normal levels. 3 months after Calcitriol, radiological evidence of healing was clear (see X ray B above) and patient continue to do fine on Calcitriol 1 mic, and started to walk at age of 3.5 years.

The choice drug for treatment of VDDR1B is calcifediol which is vitamin D hydroxylated with 25 enzyme, so no need to combine it with cholecalciferol, since it is one form of vitamin D. Same when treating patients with renal failure or VDDR1a with alfacalcidiol, no need to add cholecalciferol even of vitamin D25 level was low, since alfacalcidiol is a form of vitamin D hydroxylated with the enzyme one alpha. In some patients the labs might be confusions like our patient who was on already on treatment, so in such cases, Calcitriol is the best drug to choose since it work for VDDR1a or VDDR1B or VDDR2 (higher dose). Mutations of CYP2R1 have been associated with vitamin D-dependent rickets type 1B (VDDR1B). Molin A et al., [7] in 2017 they described the molecular analysis of 7 patients from unrelated families who presented with VDDR type 1B due to loss of function mutation of CYP2R1 and a new mutation. They noted the specific biochemical pattern of the disease and its dramatic improvement with 25- hydroxyvitamine D therapy.

Almutair et al., [12] observed the symptoms of vitamin D deficiency with normal dietary history and poor response of 25(OH)D3 level to D2 or D3 treatment, especially with a strong family history of vitamin D deficiency should raise the suspicion of genetic causes for CYP2R1 mutations (VDDR1B). Patients with CYP2R1 mutations have normal or high 1, 25(OH)2D3 (if received vitamin D and they need supra-physiological doses of Cholecalciferol to see full or partial improvement [8-12]. Prognosis of VDDR1B is excellent and Interestingly, adult patients were able to maintain normal mineral metabolism without vitamin D supplementation [7].

In previous studies, treatment with supratherapeutic doses of oral vitamin D in addition to oral calcium showed minimal to moderate clinical and biochemical response depending on their homozygous/heterozygous status and the underlying genetic mutation, in which homozygous patients showed notably lessened response compared with heterozygous patients. Even though heterozygous patients had a better response, they were unable to achieve an optimal level of 25-OH vitamin D [3].

# **CONCLUSION**

Importance of Gentic study to differentiate between types of Rickets Since each cause had different therapeutic approach.

Low level of vitamin D25 in not always Vitamin D deficiency. Worldwide, similar cases were recognized and purplish in order to raise the awareness of VDDR1b and its similarity to Vitamin D deficncy [5, 6]. This should be suspected in any patient with Rickets with low vitamin D25 level, whose nutritional history is adequate and is not exclusive breast feeding, those patients will not respond to cholecalciferol and will respond well to calcidiol or the active form of vitamin D Calcitriol.

## REFERENCES

- 1. Al-Atawi, M. S., Al-Alwan, I. A., Al-Mutair, A. N., Tamim, H. M., & Al-Jurayyan, N. A. (2009). Epidemiology of nutritional rickets in children. *Saudi Journal of Kidney Diseases and Transplantation*, 20(2), 260-265.
- 2. Al Mutair, A. N., & Binafif, Y. A. (2017). Vitamin D deficient rickets: Not always nutritional. *Journal* of Rare Diseases Research & Treatment, 2(6).
- Bakhamis, S., Imtiaz, F., Ramzan, K., De Vol, E., Al-Sagheir, O., Al-Rajhi, A., ... & Al-Sagheir, A. (2021). 25-Hydroxylase vitamin D deficiency in 27 Saudi Arabian subjects: a clinical and molecular report on CYP2R1 mutations. *Endocrine Connections*, 10(7), 767-775. https://www.ncbi.nlm.nih.gov/pmc/articles/PMC83 46186/
- Fraser, D., Kooh, S. W., Kind, H. P., Holick, M. F., Tanaka, Y., & DeLuca, H. F. (1973). Pathogenesis of hereditary vitamin-D-dependent rickets: an inborn error of vitamin D metabolism involving defective conversion of 25-hydroxyvitamin D to 1α, 25-dihydroxyvitamin D. New England Journal of Medicine, 289(16), 817-822.
- Scriver, C. R., Reade, T. M., DeLuca, H. F., & Hamstra, A. J. (1978). Serum 1, 25dihydroxyvitamin D levels in normal subjects and in patients with hereditary rickets or bone disease. *New England Journal of Medicine*, 299(18), 976-979.
- Delvin, E. E., Glorieux, F. H., Marie, P. J., & Pettifor, J. M. (1981). Vitamin D dependency: replacement therapy with calcitriol. *The Journal of pediatrics*, 99(1), 26-34.
- Kato, S., Yanagisawa, J., Murayama, A., Kitanaka, S., & Takeyama, K. (1998). The importance of 25hydroxyvitamin D3 1 alpha-hydroxylase gene in vitamin D-dependent rickets. *Current opinion in nephrology and hypertension*, 7(4), 377-383.
- Molin, A., Wiedemann, A., Demers, N., Kaufmann, M., Do Cao, J., Mainard, L., ... & Feillet, F. (2017). Vitamin D–Dependent Rickets Type 1B (25-Hydroxylase Deficiency): A Rare Condition or a Misdiagnosed Condition?. *Journal* of Bone and Mineral Research, 32(9), 1893-1899.
- Casella, S. J., Reiner, B. J., Chen, T. C., Holick, M. F., & Harrison, H. E. (1994). A possible genetic defect in 25-hydroxylation as a cause of rickets. *The Journal of pediatrics*, 124(6), 929-932.
- Cheng, J. B., Levine, M. A., Bell, N. H., Mangelsdorf, D. J., & Russell, D. W. (2004). Genetic evidence that the human CYP2R1 enzyme is a key vitamin D 25-hydroxylase. *Proceedings of the National Academy of Sciences*, 101(20), 7711-

© 2022 Scholars Journal of Medical Case Reports   Published by SAS Publishers, India	1139

7715.

- Levine, M. A., Dang, A., Ding, C., Fischer, P. R., Singh, R., & Thacher, T. (2007). Tropical rickets in Nigeria: Mutation of the CYP2R1 gene encoding vitamin D 25-hydroxylase as a cause of vitamin D dependent rickets. *Bone*, 6(40), S60-S61.
- Thacher, T. D., Fischer, P. R., Singh, R. J., Roizen, J., & Levine, M. A. (2015). CYP2R1 mutations impair generation of 25-hydroxyvitamin D and cause an atypical form of vitamin D deficiency. *The Journal of Clinical Endocrinology* & *Metabolism*, 100(7), E1005-E1013.
- Al Mutair, A. N., Nasrat, G. H., & Russell, D. W. (2012). Mutation of the CYP2R1 vitamin D 25hydroxylase in a Saudi Arabian family with severe vitamin D deficiency. *The Journal of Clinical Endocrinology & Metabolism*, 97(10), E2022-E2025.
- Imtiaz, F., Bakhamis, S., AlSagheir, O., & AlRajhi, A. (2016). Clinical and Molecular Characterization of 25-Hydroxylase Deficiency in Saudi Patients. *ESPE Abstracts*, 86, P1-116.
- 15. Demay, M. B. (2006). Rickets caused by impaired vitamin D activation and hormone resistance: pseudovitamin D deficiency rickets and hereditary vitamin D-resistant rickets. In: Favus, M. J. editors. Primer on the Metabolic Bone Diseases and Disorders of Mineral Metabolism, 6<sup>th</sup> ed. Washington: American Society for Bone and Mineral Research, 338-341.

- 16. Nicolaidou, P., Tsitsika, A., Papadimitriou, A., Karantana, A., Papadopoulou, A., Psychou, F., ... & Chrousos, G. (2007). Hereditary vitamin Dresistant rickets in Greek children: genotype, phenotype, and long-term response to treatment. *Journal of Pediatric Endocrinology and Metabolism*, 20(3), 425-430.
- Wang, J. T., Lin, C. J., Burridge, S. M., Fu, G. K., Labuda, M., Portale, A. A., & Miller, W. L. (1998). Genetics of vitamin D 1α-hydroxylase deficiency in 17 families. *The American Journal of Human Genetics*, 63(6), 1694-1702.
- Rani, P. R., Maheshwari, R., Prasad, N. R., Reddy, T. K., & Reddy, P. A. (2013). Seizure as a presenting manifestation of vitamin D dependent rickets type 1. *Indian journal of endocrinology and metabolism*, 17(Suppl 3), S665-S666.
- Durmaz, E., Zou, M., Al-Rijjal, R. A., Bircan, İ., Akçurin, S., Meyer, B., & Shi, Y. (2012). Clinical and genetic analysis of patients with vitamin Ddependent rickets type 1 A. Clinical endocrinology, 77(3), 363-369.
- Kitanaka, S., Murayama, A., Sakaki, T., Inouye, K., Seino, Y., Fukumoto, S., ... & Kato, S. (1999). No enzyme activity of 25-hydroxyvitamin D3 1αhydroxylase gene product in pseudovitamin D deficiency rickets, including that with mild clinical manifestation. *The Journal of Clinical Endocrinology & Metabolism*, 84(11), 4111-4117.