# **Scholars Journal of Medical Case Reports**

Abbreviated Key Title: Sch J Med Case Rep ISSN 2347-9507 (Print) | ISSN 2347-6559 (Online) Journal homepage: <u>https://saspublishers.com</u>

Case Report

**Orthopedic Surgery** 

# Medial Patellofemoral Ligament Reconstruction using Semitendinosus and Gracilis Autograft with Anteromedialization of Tibial Tuberosity for Recurrent Patellar Instability: A Case Report

Ahsan P.<sup>1\*</sup>, Jahan I.<sup>2</sup>, Khair A.<sup>3</sup>

<sup>1</sup>Professor & Head, Department of Orthopedic Surgery, Ibn Sina Medical College Hospital, Dhaka, Bangladesh <sup>2</sup>Clinical Research Assistant, Department of Orthopedic Surgery, Ibn Sina Medical College Hospital, Dhaka, Bangladesh <sup>3</sup>Medical Officer, Department of Orthopedic Surgery, Ibn Sina Medical College Hospital, Dhaka, Bangladesh

DOI: 10.36347/sjmcr.2023.v11i01.018

| Received: 23.12.2022 | Accepted: 27.01.2023 | Published: 30.01.2023

#### \*Corresponding author: Ahsan P.

Professor & Head, Department of Orthopedic Surgery, Ibn Sina Medical College Hospital, Dhaka, Bangladesh

#### Abstract

Medial patellofemoral ligament reconstruction is used to treat a substantial and recurring dislocation of the knee cap. Recurrent patellar instability is common in children, teenagers and young adult. A 20-year-old female presented with a five-year history of left knee pain. The clinical examination reveals that apprehension test is positive; there is pain and muscle defensive contraction of lateral patellar dislocation with knee flexion of 20°-30°. The X-ray shows a double contour sign, crossing sign, laterally tilted patella with flattened trochlear joint surface. The patient underwent medial patellofemoral ligament reconstruction using semitendinosus and gracilis tendon autograft with anteromedialization of tibial tuberosity. The patient is able to resume normal daily activities without complaint following the operation. **Keywords:** Recurrent patellar instability, knee pain, medial patellofemoral ligament reconstruction, patellar

**Keywords:** Recurrent patellar instability, knee pain, medial patellofemoral ligament reconstruction, patellar dislocation.

Copyright © 2023 The Author(s): This is an open-access article distributed under the terms of the Creative Commons Attribution 4.0 International License (CC BY-NC 4.0) which permits unrestricted use, distribution, and reproduction in any medium for non-commercial use provided the original author and source are credited.

## INTRODUCTION

Orthopedic surgeons often struggle with the patellofemoral joint of patients who often sublux or dislocate it. To address many causes of unstable patellofemoral joints, such as the presence of (i) genu valgum, (ii) hyperlaxity, (iii) under development of the lateral femoral condyle and flattening of the intercondylar groove (iv) maldevelopment of patella, which may be too high or too small, (v) patellar dysplasia, (vi) external tibial torsion, (vii) a primary muscle defect, extensive surgical training is necessary. These procedures include femoral osteotomy and arthroscopy [1-3]. The medial patellofemoral ligament (MPFL) is an essential part of the knee joint that stabilizes the patella during knee movement. By serving as a check rein ligament, it prevents patellar dislocation during early flexion of the knee before the patella engages in the trochlea [4]. Recurrent patellar instability (RPI) is thought to affect 14 to 148 people per 100,000 annually, especially children, teenagers and young adult [5, 6]. MPFL reconstruction is the procedure of choice if the patient experiences patellofemoral dislocation despite adequate, non-surgical rehabilitation following a primary patellofemoral dislocation [7]. There are numerous reconstructive procedures that employ various grafts and fixation strategies, but the majority of them necessitate the use of bone-related treatments such as trochleoplasty, medialization, or anteromedialization of the tibial tuberosity [7, 8].

In this study, we reported a unique case of recurrent patellar instability where we did MPFL reconstruction using semitendinosus and gracilis autograft with anteromedialization of tibial tuberosity.

## **CASE REPORT**

A 20 years old female presented to us with a history of left knee pain for 5 yrs. During this time she observes for dislocation of the patella at regular interval, at that time of occurrence, she felt severe pain. She was unable to reduce the patella herself. Over the next 10 to 15 minutes, her left knee swelled considerably compared with her right. We performed the "patellar apprehension test" by pressing the patella laterally with the thumb while flexing the knee slowly and found positive which may induce anxiety and sharp resistance. There was lateral joint line tenderness.

**Citation:** Ahsan P, Jahan I, Khair A. Medial Patellofemoral Ligament Reconstruction using Semitendinosus and Gracilis Autograft with Anteromedialization of Tibial Tuberosity for Recurrent Patellar Instability: A Case Report. Sch J Med Case Rep, 2023 Jan 11(1): 67-72.

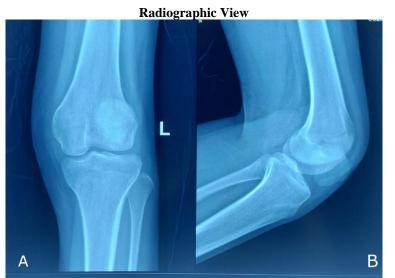

Figure 1: Pre-operative X-ray left knee AP view (A) & Lateral view (B)

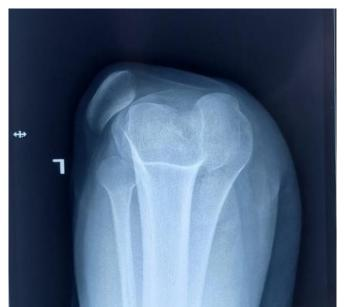

Figure 2: Pre-operative X-ray left knee skyline view showing patella tilted laterally

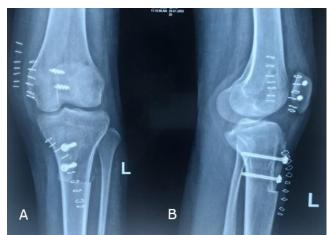

Figure 3: Post-operative X-ray left knee AP view (A) & Lateral view (B)

### Surgical Technique of MPFL Reconstruction

© 2023 Scholars Journal of Medical Case Reports | Published by SAS Publishers, India

The patient was kept in supine position and a tourniquet was applied on the upper thigh. Diagnostic arthroscopy was done to evaluate patellar tracking and looked for intra articular damage.

• A 3cm incision was made, 3 cm medial to the inferior portion of the tibial tuberosity and harvests the semitendinosus tendon, sized the folded graft & placed a 0 Vicryl suture in each tail of the semitendinosus graft.

A gracilis graft was harvested through a 3 cm medial longitudinal incision over the pes anserinus. The graft was whipstiched with number 2/0 prolene.

- Then a two 2-cm incisions were made, the first just medial to the superior border of the patella and the second starting at the adductor tubercle and extending just distal to the medial epicondyle of the femur, to expose the patello-femoral ligament.
- We made a 1.5-cm incision in the retinaculum adjacent to the quadriceps insertion & a second 1-cm vertical incision 1.5 cm lateral to the first incision was made through the quadriceps and passed a second loop suture to use as a shuttle for the graft.
- Blunt dissection was made between layers 2 and 3, staying extra synovial and developing the plane with a curved clamp directed toward the medial epicondyle, spreading between the layers to create a soft-tissue tunnel. Clamp was used to pass a looped suture to use as a shuttle

for the tunnel & shuttling one tail of the graft through the slit in the quadriceps and then shuttled both tails through the MPFL tunnel to the femoral insertion site.

Around 8mm distal to Adductor tubercle was selected for the site of femoral tunnel.

- After that a Beath-tip guidewire was placed at the chosen spot, and passed two suture tails from the graft around the wire. Sutures were marked. Reaming of a 30-mm tunnel at the selected femoral tunnel site was done.
- The graft was pulled taut, and the patella was stressed. After determining the appropriate tension, a mark was made on the graft & was cut 20 mm distal to this mark for placing into the tunnel.
- Absorbable whip sutures were placed in the tail of the graft which was placed into the tip of a beath pin & was pulled laterally & fixed with a biocomposite screw.
- The retinaculum was repaired and a suture was placed in the quadriceps tendon just proximal to the split.
- The wound was closed in layers. A postoperative dressing and a knee brace was applied.

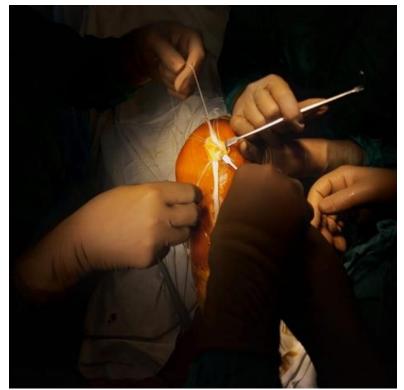

Figure 4: Harvested Semitendinosus tendon & introduced into the tunnel near to Adductor tubercle

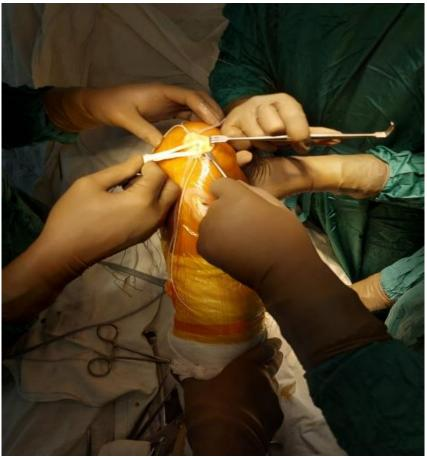

Figure 5: Keeping the knee joint bent in a 45° angle & tightness of the lateral retinaculum was maintained after MPFL reconstruction

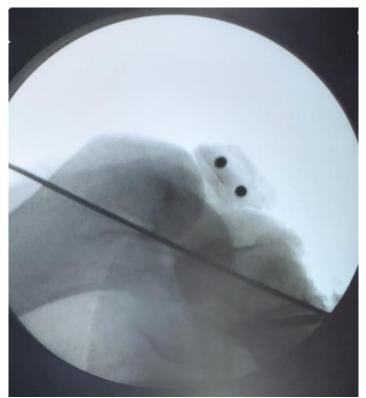

Figure 6: Femoral attachment site under fluoroscopy, marked the isometric point

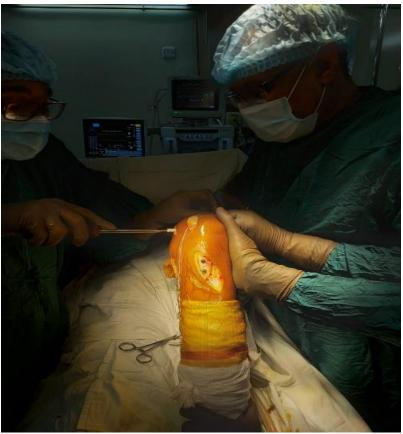

**Figure 7: Screw fixation** 

#### **Postoperative Care**

The knee joint was immediately immobilized in extension position. Patient was advised Quadriceps isometric strength exercises & weight bearing as tolerated in hinged knee brace for 6 weeks in full extension. After 6 weeks, full motion was restored and allowed to ambulate without brace. Full activity was allowed at 4-6 months following surgery.

### DISCUSSION

The medial patellofemoral ligament (MPFL) is the primary passive restraint in pathologic lateral translation of the patella. [9-12] Patellofemoral dislocations are typically seen when the knee is flexed in a valgus posture over an externally rotated tibia [13]. Medial patellofemoral ligament (MPFL) reconstruction has been established as a therapy for treating recurrent patellar dislocation when a rehabilitation program has failed [14, 15].

Patellar instability is a common clinical problem affecting a young, active population. A large number of procedures have been described to treat patellar instability with varying clinical results [16, 17].

Matthews *et al.*, performed reconstruction by using either the gracilis or semitendinosus tendon autograft. No patella redislocations were observed. In their study 20% patients required a manipulation under anaesthetic but subsequently regained a satisfactory range of motion. Medial patellofemoral reconstruction with both gracilis and semitendinosus tendon graft using a longitudinal tunnel technique provided good postoperative stability restoring the primary soft tissue restraint to pathological lateral patellar displacement with no complications of post-operative patellar fracture [18].

Khetan *et al.*, used modified technique for medial patellofemoral ligament reconstruction. They found 72.5% of the patients had an excellent outcome. About 15% of the patients had a good outcome whereas 10% had a fair outcome [7].

Laksana *et al.*, found that treatment of recurrent patellar instability with medial patellofemoral ligament reconstruction using gracilis autograft resulted in satisfactory functional outcome [19].

In our study, we performed MPFL reconstruction using semitendinosus and gracilis autograft with anteromedialization of tibial tuberosity. The patient was able to resume normal daily activities without complaint following the surgery.

## CONCLUSION

Medial patellofemoral ligament (MPFL) reconstruction appears to be a safe and efficient surgical

procedure and nowadays it has become a popular method for treating individuals with recurrent patellar instability. According to this study, MPFL reconstruction using semitendinosus and gracilis autograft combined with anteromedialization of the tibial tuberosity is regarded to offer a favorable functional outcome while treating RPI.

### REFERENCES

- 1. Ficat, R. P., & Hungerford, D. S. (1977). Disorders of the patello-femoral joint. *Baltimore: Williams & Williams*.
- 2. Fulkerson, J. P. (2000). Patologia da articulaç<sub>a</sub>o patelofemoral. <sup>~</sup> Rio de Janeiro: Editora Revinter.
- Blom, A., & Whitehouse, M. R. (2017). Apley & solomon's system of orthopaedics and trauma. *10th* ed. Boca Raton, FL: CRC Press; (585).
- 4. Nomura, E., Horiuchi, Y., & Kihara, M. (2000). Medial patellofemoral ligament restraint in lateral patellar translation and reconstruction. *Knee*, 7, 121-7.
- Fithian, D. C., Paxton, E. W., Stone, M. L., Silva, P., Davis, D. K., Elias, D. A., & White, L. M. (2004). Epidemiology and natural history of acute patellar dislocation. Am. J. Sports Med., 32, 1114– 1121.
- Sanders, T. L., Pareek, A., Hewett, T. E., Stuart, M. J., Dahm, D. L., & Krych, A. J. (2018). Incidence of First-Time Lateral Patellar Dislocation: A 21-Year Population-Based Study. Sports Health, 10, 146–151.
- Khetan, V., Sabnis, B., Usman, S., & Joshi, A. (2021). Modified technique for medial patellofemoral ligament reconstruction Its outcome with 2-year follow-up. *J Arthorsc Surg Sport Med*, 2(1), 26-33.
- Buckens, C. F., & Saris, D. B. (2010). Reconstruction of the medial patellofemoral ligament for treatment of patellofemoral instability: A systematic review. *Am J Sports Med*, 38, 181-8.
- Monllau, J. C., Masferrer-Pino, À., Ginovart, G., PérezPrieto, D., Gelber, P. E., & Sanchis-Alfonso, V. (2015). Clinical and radiological outcomes after

a quasi-anatomical reconstruction of medial patellofemoral ligament with gracilis tendon autograft. *Knee Surgery, Sport Traumatol Arthrosc,* 1-7.

- Conlan, T., Garth, W. P., & Lemons, J. E. (1993). Evaluation of the medial soft-tissue restraints of the extensor mechanism of the knee. *J Bone Jt Surg-Ser A.*, 75(5), 682-93.
- Desio, S. M., Burks, R. T., & Bachus, K. N. (1998). Soft tissue restraints to lateral patellar translation in the human knee. *Am J Sports Med.*, 26(1), 59-65.
- Hautamaa, P. V., Fithian, D. C., Kaufman, K. R., Daniel, D. M., & Pohlmeyer, A. M. (1998). Medial soft tissue restraints in lateral patellar instability and repair. *Clin Orthop Relat Res.*, 349(349), 174-82
- Boden, B., Pearsall, A., Garrett, W., & Feagin, J. (1997). Patellofemoral instability: Evaluation and management. J Am Acad Orthop Surg., 5, 47-57.
- 14. Mikashima, Y., Kimura, M., Kobayashi, Y., Miyawaki, M., & Tomatsu, T. (2006). Clinical results of isolated reconstruction of the medial patellofemoral ligament for recurrent dislocation and subluxation of the patella. *Acta Orthop Belg.*, 72, 65–71.
- 15. Nomura, E., & Inoue, M. (2003). Surgical technique and rationale for medial patellofemoral ligament reconstruction for recurrent patellar dislocation. *Arthroscopy*, 19, 1–9.
- Davis, D. K., & Fithian, D. C. (2002). Techniques of medial retinacular repair and reconstruction. *Clin Orthop Relat Res*, 402, 38–52.
- 17. Hughston, J. C. (1968). Subluxation of the patella. *J Bone Joint Surg Am*, 50, 1003–1026.
- Matthews, J. J., & Schranz, P. (2010). Reconstruction of the medial patellofemoral ligament using a longitudinal patellar tunnel technique. *Int Orthop.*, 34(8), 1321-5.
- 19. Laksana, K. M., & Wien Aryana, I. G. N. (2018). Medial patellofemoral ligament reconstruction with gracilis autograft for recurrent patellar instability: a case report. *Int J Res Med Sci*, 6, 2831-5.