Scholars Journal of Medical Case Reports

Abbreviated Key Title: Sch J Med Case Rep ISSN 2347-9507 (Print) | ISSN 2347-6559 (Online) Journal homepage: <u>https://saspublishers.com</u>

Orthopedic Surgery

Traumatic Obturator Dislocation of the Hip in Adults about a Case and Review of the Literature

Aguenaou Omar (MD)^{1*}, Dinia Maouane (MD)¹, Bassir RA (PhD)¹, Boufettal M (PhD)¹, Mekaoui J (PhD)¹, Kharmaz M (PhD)¹, Lamrani MO (PhD)¹, Berrada MS (PhD)¹

¹Department of Orthopedic Surgery, Ibn Sina University Hospital, Faculty of Medicine and Pharmacy of Rabat, Morocco

DOI: <u>10.36347/sjmcr.2023.v11i05.021</u>

| **Received:** 27.03.2023 | **Accepted:** 02.05.2023 | **Published:** 06.05.2023

*Corresponding author: Aguenaou Omar (MD)

Department of Orthopedic Surgery, Ibn Sina University Hospital, Faculty of Medicine and Pharmacy of Rabat, Morocco

Abstract

Case Report

It was a 36-year-old patient. He was the victim of a road accident. The clinical examination revealed a deformity of the hip with loss of the anatomical guide. Neurovascular and skin examination were normal. Standard X-ray confirmed obturator dislocation of the right hip. The reduction of the dislocation was carried out under general anesthesia within the time limits, followed by a discharge for 6 weeks. The suites were simple.

Keywords: Hip obturator dislocation, osteonecrosis.

Copyright © 2023 The Author(s): This is an open-access article distributed under the terms of the Creative Commons Attribution 4.0 International License (CC BY-NC 4.0) which permits unrestricted use, distribution, and reproduction in any medium for non-commercial use provided the original author and source are credited.

INTRODUCTION

- Traumatic coxo-femoral dislocations in adults are defined by a total and permanent displacement of the femoral head out of the acetabular cavity [1].
- The obturator variety is characterized by the position of the head in front of the obturator foramen following a movement in forced flexion, abduction and external rotation of the hip [2-4].
- We report the case of an obturator dislocation (antero-inferior) in a 36-year-old young victim of a road accident: motorcyclist hit by a car.

CASE REPORT

This is a 36-year-old patient, with no particular history, victim of a public road accident causing blunt trauma to the right hip with point of impact on the inner side of the right thigh.

On examination, the patient presented with pain and total functional impotence of his right lower limb with deformity in flexion-abduction-external rotation of the hip (figure 1).

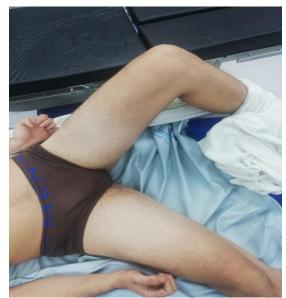

Figure 1

The rest of the clinical examination was unremarkable with no skin lesions and no vascularnervous deficit.

An X-ray of the pelvis from the front was performed in an emergency showing a pure obturator dislocation of the right hip (Figure 2).

Citation: Aguenaou Omar, Dinia Maouane, Bassir RA, Boufettal M, Mekaoui J, Kharmaz M, Lamrani MO, Berrada MS. Traumatic Obturator Dislocation of the Hip in Adults about a Case and Review of the Literature. Sch J Med Case Rep, 2023 May 11(5): 828-830.

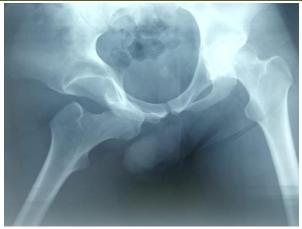

Figure 2

The reduction was performed at H5 of the accident under general anesthesia by traction maneuvers in the axis of the femur associated with flexion of the hip in internal rotation and abduction while maintaining traction.

A follow-up X-ray confirmed the reduction of the dislocation (figure 3).

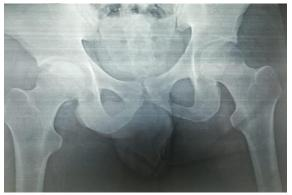

Figure 3

A complementary scan ruled out the presence of associated lesions/fractures (figure 4).

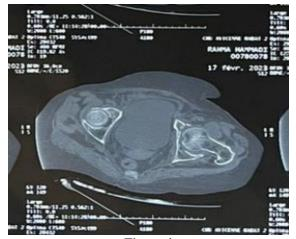

Figure 4

Discharge associated with preventive anticoagulation has been recommended for a period of 6 weeks with resumption of walking at 8 weeks.

At the last follow-up, the patient has resumed his normal activity and does not present any pain or stiffness in the hip and the control x-rays do not show signs in favor of osteonecrosis of the femoral head.

DISCUSSION

Traumatic hip dislocation is rarely isolated. In the majority of cases, it is accompanied by a fracture of the acetabulum or the femoral head [5].

Obturator dislocation accounts for 6 to 10% of dislocations reported in the literature [5].

They most often occur after violent trauma when the point of impact is located on the inside of the flexed knee and the hip is in a position of flexionabduction and external rotation) [6].

Depending on the degree of hip flexion, there will be a lower obturator or upper pubic dislocation [6].

The diagnosis is obvious from the characteristic deformity of the limb. Anterior pelvic X-ray confirms the presence of the femoral head in the obturator foramen [7].

The reduction is done under general anesthesia and requires complete muscle relaxation.

Reduction maneuvers are controversial. Indeed Epstein [8] and Brav [9] recommend traction in the axis of the femur followed by progressive flexion of the hip in internal rotation and abduction, while maintaining traction.

While Toms et al., [10] have criticized the abduction in the reduction maneuver considering that the hip is already in forced abduction. They recommend using the orthopedic table and combining axial traction with lateral thigh traction and then gradually releasing the traction while impregnating an internal rotation adduction movement [11].

Post-reduction CT is mandatory in search of a chondral lesion or an infra-radiological fracture. An osteochondral fracture of the femoral head is frequently associated with this variety of dislocation [12, 13].

A discharge of 6 weeks with gradual recovery of weight bearing is the rule. Rehabilitation is early and is focused on active mobilization [14].

The long-term evolution exposes to the risk of necrosis of the femoral head (4%); which increases when the reduction time exceeds 3 hours [15], with a

necrosis rate of less than 15% in the event of reduction before 12 hours and greater than 50% thereafter [16].

The patient should be informed of the risk of head necrosis and the need for monitoring for at least two to five years [17].

REFERENCES

- 1. Goddard, N. J. (2000). Classification of traumatic hip dislocation. Clin. Orthop, 377, 11-14.
- Dellanh, Y. Y., Abalo, A., Fortey, K., Akpoto, M. Y., Akloa, K., Yaovi, E. J., ... & Dossim, A. (2015). Obturator dislocation of the hip: about a case. *Pan African Medical Journal*, 22 (1). [doi: 10.11604/pamj.2015.22.195.7812]
- 3. Epstein, H. C. (1973). Traumatic dislocations of the hip. *Clinical Orthopaedics and Related Research*, 92, 116-142.
- Richards, B. S., & Howe, D. J. (1988). Anterior Perineal Dislocation of the Hip with Fracture of the Femoral Head A Case Report. *Clinical Orthopaedics and Related Research (1976-2007)*, 228, 194-201.
- Elouakili, I., Ouchrif, Y., Ouakrim, R., Lamrani, O., Kharmaz, M., Ismael, F., ... & Yaacoubi, M. E. (2015). Obturator dislocation of the hip: a rare trauma in sports practice. *Pan African Medical Journal*, 21(1), 230. [doi: 10.11604/pamj.2015.21.230.4449].
- Ebstein, H. C. (1980). Traumatic dislocation of the hip. Baltimore: Williams &Wikins, 172-215.
- Sherlock, D. A., & Phil, D. (1988). Traumatic anterior dislocation of the hip. *J Trauma*, 28, 411-3.

- Epstein, H. C., & Wiss, D. A. (1985). Traumatic anterior dislocation of the hip. *Orthopedics*, 8(1), 130-132-134. PubMed | Google Scholar
- Brav, E. A. (1962). Traumatic anterior dislocation of the hip. *J Bone Joint Surgery (Am)*, 44(A), 1115-1121. PubMed | Google Scholar
- Toms, A. D., Williams, S., & White, S. H. (2001). Obturator dislocation of the hip. *J Bone Joint Surg* (*Br*), 83(1), 113-115. PubMed | Google Scholar
- Dellanh, Y. Y., Abalo, A., Fortey, K., Akpoto, M. Y., Akloa, K., Yaovi, E. J., ... & Dossim, A. (2015). Obturator dislocation of the hip: about a case. *Pan African Medical Journal*, 22(1), 195. [doi: 10.11604/pamj.2015.22.195.7812]
- Richards, B. S., & Howe, D. J. (1988). Anterior perineal dislocation of the hip with fracture of the femoral head: a case report. *Clin Orthop*, 228, 194-201. PubMed | Google Scholar
- Badelon, O., Leroux, D., Huten, D., & Duparc, J. (1986). Anterior luxation of the hip associated with a fracture of the anterior aspect of the acetabulum: Report of a case. *Ann. Chir, 40*(1), 38-40. PubMed | Google Scholar
- 14. Pletu G., Mallisard M., Raynaud, G., Letenneur, J. Luxations traumatiques pures.
- 15. Farag, A. W., & Shohayeb, K. A. (2003). Intrapelvic dislocation of the head of femur through the obturator foramen associated with ipsilateral fracture femur. *The Journal of Bone and Joint Surgery. British volume*, 85(7), 1056-1058.
- BONNEMAISON, M. F., & HENDERSON, E. D. (1968). Traumatic anterior dislocation of the hip with acute common femoral occlusion in a child. *JBJS*, 50(4), 753-756.
- 17. Sherlock, D. A., & Phil, D. (1988). Traumatic anterior dislocation of the hip. J Trauma, 28, 411-3.