Scholars Journal of Medical Case Reports

Abbreviated Key Title: Sch J Med Case Rep ISSN 2347-9507 (Print) | ISSN 2347-6559 (Online) Journal homepage: <u>https://saspublishers.com</u>

∂ OPEN ACCESS

Case Report

Pneumology

Pulmonary Thromboembolism after Carbon Monoxide Poisoning

Mariem Nokra^{1*}, Louba Azri¹, Oussama Fikri¹, Lamyae Amro¹

¹Department of Pneumology, Arrazi Hospital, CHU Mohammed VI, LRMS Laboratory, FMPM Marrakech, Morocco

DOI: 10.36347/sjmcr.2023.v11i05.029

| Received: 09.03.2023 | Accepted: 30.04.2023 | Published: 09.05.2023

*Corresponding author: Mariem Nokra

Department of Pneumology, Arrazi Hospital, CHU Mohammed VI, LRMS Laboratory, FMPM Marrakech, Morocco

Abstract

Carbon monoxide (CO) poisoning is known to increase thrombotic tendency, and the risk of deep vein thrombosis in individuals who have experienced CO poisoning is higher than in the general population. We report the case of a 42-year-old male patient with extensive pulmonary thromboembolism after carbon monoxide poisoning.

Keywords: Pulmonary thromboembolism, case report, carbon monoxide poisoning.

Copyright © 2023 The Author(s): This is an open-access article distributed under the terms of the Creative Commons Attribution 4.0 International License (CC BY-NC 4.0) which permits unrestricted use, distribution, and reproduction in any medium for non-commercial use provided the original author and source are credited.

INTRODUCTION

Carbon monoxide (CO) poisoning is a major toxi- cological cause of morbidity and mortality worldwide. CO concentrations \geq 667 ppm can cause \leq 50% of body's haemoglobin to convert the to carboxyhaemoglobin, which interferes with the transport of oxygen to tissues by haemoglobina [1]. Carbon monoxide (CO) poisoning has been associated with thrombotic tendency; previous reports have described thrombosis in various organs [2-4]. Cerebral, cardiac, mesenteric, and deep vein thrombosis (DVT) are associated with CO poisoning [5]. One nationwide cohort study demonstrated that the risk of DVT is significantly higher in patients with CO poisoning [6].

We report the case of a 42-year-old male patient with pulmonary thromboembolism after carbon monoxide poisoning. In order to describe the clinical and paraclinical presentation and the therapeutic management of this rare disease.

PATIENT AND OBSERVATION

A 42 -year-old man was transferred from reanimation for accidentally CO poisoning due to a malfunctioning heater at home. He appeared awake but confused, with recent memory loss, nausea and vomiting, diffuse tremors, complicated to unconsciousness for which the patient is admitted to the intensive care unit where he was intubated. He had no chronic disease.

Arterial blood gas analysis (BGA) in oxygen showeda lactic acidosis with high carboxyhemoglobin. Frontal chest radiography had objectified left basal triangular opacities with hilar vertex and prepherical base. A chest CT scan had noted an image of partially obstructing endoluminal thrombus in the right lower lobe extended to the laterobasal fig 1.

Laboratory tests revealed leukocytosis, increased troponin I values (109 pg/ml, normal range 0.00 to 0.13 pg/ml), and D-dimer.

The patient received Low molecular weight heparin and was later switched to rivaroxaban, with a good clinical outcome.

Mariem Nokra et al., Sch J Med Case Rep, May, 2023; 11(5): 867-870

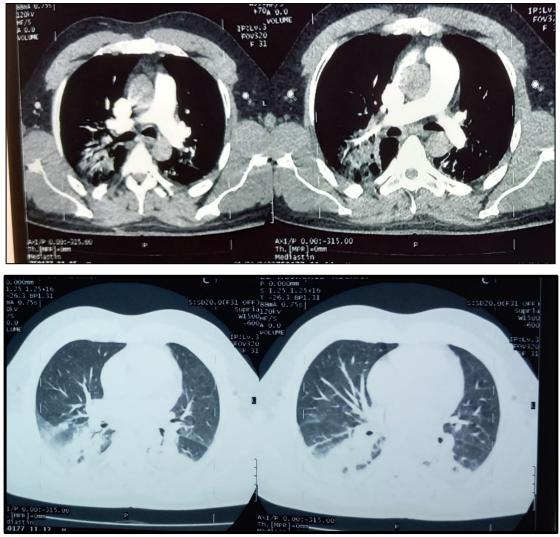

Fig. 1: A chest CT.

DISCUSSION

CO is a colorless, odorless, and tasteless gas that binds with high affinity to many ferrous hemecontaining proteins involved in different cellular pathways [7, 8], especially to hemoglobin; thus, CObound hemoglobin has reduced oxygen carrying and Furthermore, CO deliverv capacity. inhibits mitochondrial respiration impairing adenosine triphosphate production in tissues. Excessive CO concentration can activate platelets by displacement of nitric oxide from platelet surface hemoproteins; displaced free nitric oxide can react with superoxide to produce peroxynitrite, further inhibiting mitochondrial function and increasing platelet and neutrophils activation. This process leads to a vicious circle enhancing inflammation and oxidative stress.

The epidemiological causes of increased risk of DVT in patients with CO poisoning are unclear. Exogenous exposure to high amounts of CO can result in toxic effects, causing hypoxia and inflammation [9]. CO enters the blood toinduce hypoxia through the formation of carboxyhaemoglobin, which causes a leftward shift in the oxyhaemoglobin dissociation curve, and binds to protein to impair mitochondrial function [10]. CO also causes inflammation by increasing the levels of cytosolic and oxygenase-1 protein, and inducing the release of myeloperoxidase, protease and reactive oxygen species, which results in oxidative stress. The pathogenesis of VTE is reportedly associated with inflammation and oxidative stress [11].

The patients with CO poisoning who presented with ARF were associated with substantially increased risk of DVT compared with the control patient. ARFinduced hypoxaemia, associated with hypercoagulability, endothelial dysfunction and immobilisation, might explain our observations of markedly increased risk of DVT in CO poisoning patients with ARF. The patients with CO poisoning receiving hyperbaric oxygen therapy exhibited a considerable risk of DVT, which may be associated with disease severity. The CO poisoning patients with coexisting comorbidities were also associated with substantially increased risk of DVT compared with the comparison patients. Therefore, clinicians should

© 2023 Scholars Journal of Medical Case Reports | Published by SAS Publishers, India

consider providing DVT prophylactic medication to CO poisoning patients with ARF or coexisting comorbidities [11, 12].

CO cardiac toxicity is due to hypoxic damage and adverse effects at the cellular and molecular level. In particular, because CO binds the heme group of myoglobin with greater affinity than oxygen, its presence in the blood compromises oxygen supply to the cardiomyocyte mitochondria, causing a switch to Mariem Nokra et al., Sch J Med Case Rep, May, 2023; 11(5): 867-870

anaerobic metabolism with consequent hypoxia, lactic acidosis, and apoptosis. Moreover, CO triggers endothelial dysfunction through enhanced transcapillary efflux, leukocyte sequestration within the endothelial lining, and increased oxidation of plasma lipoproteins [13].

By virtue of the complex pathophysiology outlined above, there are several reasons why CO poisoning may enhance risk of thrombosis, fig 2.

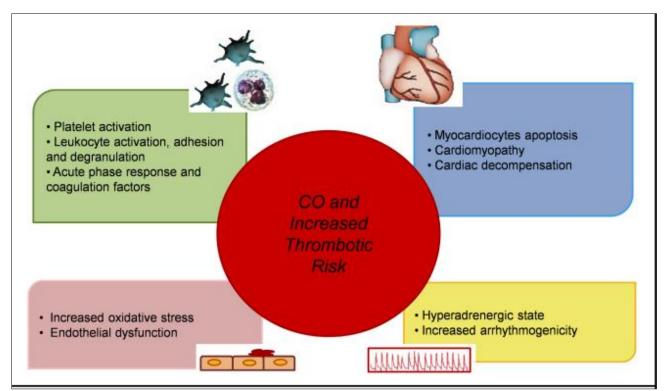

Fig. 2: Possible Mechanisms Involved in Increased Prothrombotic Risk of CO Poisonin

In the largest epidemiological study available [14]. CO poisoning was associated with a 3.85-fold higher risk of DVT, although it was non-significantly associated with PE. Conversely, no association between CO poisoning and bleeding risk has been reported. Despite these data, neither PE nor CO poisoning guidelines mention the potentially lethal association of CO poisoning and DVT/PE [15]. Notably, our patient developed life-threatening PEin the absence of other obvious risk factors such as immobilization, trauma, or genetic evidence of thrombophilia.

CONCLUSION

In agreement with pertinent literature, our observation suggests that CO poisoning is associated with the risk DVT/PE, so active surveillance and prophylaxis for DVT/PE should be considered in severe CO poisoning, including patients suffering from severe CO poisoning.

Compliance with Ethical Standards

Acknowledgments

The author appreciates and acknowledges the support provided by her colleagues in helping with writing this article.

Disclosure of Conflict of Interest

No conflicts of interest in the subject matter.

REFERENCES

- Tikuisis, P., Kane, D. M., McLellan, T. M., Buick, F., & Fairburn, S. M. (1992). Rate of formation of carboxyhemoglobin in exercising humans exposed to carbon monoxide. *Journal of Applied Physiology*, 72(4), 1311-1319.
- Grace, T. W., & Platt, F. W. (1981). Subacute carbon monoxide poisoning: another great imitator. *JAMA*, 246(15), 1698-1700.
- Nielsen, V. G., Hafner, D. T., & Steinbrenner, E. B. (2013). Tobacco smoke-induced hypercoagulation in human plasma: role of carbon

monoxide. *Blood* Coagulation Fibrinolysis, 24(4), 405-410.

&

- 4. Aronow, W. S. (1979). Effect of carbon monoxide on cardiovascular disease. *Preventive Medicine*, 8(3), 271-278.
- 5. Teodoro, T., Geraldes, R., & e Melo, T. P. (2014). Symptomatic internal carotid artery thrombosis in acute carbon monoxide intoxication. *The American journal of emergency medicine*, *32*(6), 684-e5.
- Chung, W. S., Lin, C. L., & Kao, C. H. (2015). Carbon monoxide poisoning and risk of deep vein thrombosis and pulmonary embolism: a nationwide retrospective cohort study. *J Epidemiol Community Health*, 69(6), 557-562.
- Ernst, A., & Zibrak, J. D. (1998). Carbon monoxide poisoning. New England journal of medicine, 339(22), 1603-1608.
- Rose, J. J., Wang, L., Xu, Q., McTiernan, C. F., Shiva, S., Tejero, J., & Gladwin, M. T. (2017). Carbon monoxide poisoning: pathogenesis, management, and future directions of therapy. *American journal of respiratory and critical care medicine*, 195(5), 596-606.
- Ernst, A., & Zibrak, J. D. (1998). Carbon monoxide poisoning. *New England journal of medicine*, 339(22), 1603-1608.
- Thom, S. R., Bhopale, V. M., Han, S. T., Clark, J. M., & Hardy, K. R. (2006). Intravascular

neutrophil activation due to carbon monoxide poisoning. *American journal of respiratory and critical care medicine*, 174(11), 1239-1248.

- Martinez, M., Cuker, A., Mills, A., Lightfoot, R., Fan, Y., Tang, W. W., ... & Ischiropoulos, H. (2012). Nitrated fibrinogen is a biomarker of oxidative stress in venous thromboembolism. *Free radical biology and medicine*, 53(2), 230-236.
- 12. Ten, V. S., & Pinsky, D. J. (2002). Endothelial response to hypoxia: physiologic adaptation and pathologic dysfunction. *Current opinion in critical care*, 8(3), 242-250.
- Lippi, G., Rastelli, G., Meschi, T., Borghi, L., & Cervellin, G. (2012). Pathophysiology, clinics, diagnosis and treatment of heart involvement in carbon monoxide poisoning. *Clinical biochemistry*, 45(16-17), 1278-1285.
- Lee, Y., Lim, T. H., Kang, H., Oh, J., & Ko, B. S. (2018). Pulmonary thromboembolism after carbon monoxide poisoning. *The American Journal of Emergency Medicine*, 36(9), 1717-e3.
- Brown, M. D., Byyny, R., Diercks, D. B., Gemme, S. R., Gerardo, C. J., Godwin, S. A., ... & Shy, B. D. (2017). Clinical policy: critical issues in the evaluation and management of adult patients presenting to the emergency department with acute carbon monoxide poisoning. *Annals of emergency medicine*, 69(1), 98-107.