Abbreviated Key Title: Sch J Med Case Rep ISSN 2347-9507 (Print) | ISSN 2347-6559 (Online) Journal homepage: https://saspublishers.com

**Radiation Oncology** 

# Small Cell Neuroendocrine Carcinoma of the Cervix: A Case Report and Review of the Literature

Sanae Chaouia<sup>1\*</sup>, Samir Barkiche<sup>1</sup>, Nezha Oumghar<sup>1</sup>, Mouna Darfaoui<sup>1</sup>, Abdelhamid El Omrani<sup>1</sup>, Mouna Khouchani<sup>1</sup>

<sup>1</sup>Radiation Oncology Department, Mohammed VI Teaching Hospital, Marrakesh, Morocco

**DOI**: <u>10.36347/sjmcr.2024.v12i06.028</u> | **Received**: 13.04.2024 | **Accepted**: 20.05.2024 | **Published**: 12.06.2024

\*Corresponding author: Sanae Chaouia

Radiation Oncology Department, Mohammed VI Teaching Hospital, Marrakesh, Morocco

Abstract Case Report

Neuroendocrine carcinoma of the cervix (NECC) represents a rare and aggressive subtype of cervical cancer, comprising only a small fraction of cases. Here, we present a case report of a 32-year-old woman diagnosed with small cell NECC, detailing her clinical presentation, diagnostic workup, treatment course, and post-treatment outcomes. Despite its rarity, NECC poses significant diagnostic and therapeutic challenges due to its aggressive nature and distinct biological properties. Histological and immunohistochemical analyses play pivotal roles in diagnosis, with NECC often characterized by positive staining for specific protein markers. Treatment strategies for NECC depend on various factors, including cancer stage, patient characteristics, and tumor biology. While primary radical surgery has shown efficacy for early-stage NECC, advanced cases may necessitate a multimodal approach involving chemotherapy and radiotherapy. We compare our findings with existing literature, discussing the evolving landscape of NECC management and highlighting the need for individualized treatment approaches. Given the scarcity of randomized trials, managing NECC remains a complex endeavor, underscoring the importance of further research and collaborative efforts in optimizing patient outcomes.

**Keywords:** Cervix, cervical cancer, diagnosis, radical surgery.

Copyright © 2024 The Author(s): This is an open-access article distributed under the terms of the Creative Commons Attribution 4.0 International License (CC BY-NC 4.0) which permits unrestricted use, distribution, and reproduction in any medium for non-commercial use provided the original author and source are credited.

## **INTRODUCTION**

Cancer of the cervix, a frequent malignant tumor in the female reproductive system, is most commonly squamous cell carcinoma (SCC), accounting for over 90% of cases [1]. In contrast, primary neuroendocrine carcinoma of the cervix (NECC) is rare, as neuroendocrine cancers typically occur in the lungs and digestive tracts. NECC makes up only about 1% to 1.5% of all primary cervical cancers [2, 3]. Despite its rarity, NECC is an aggressive form of cervical cancer with a distinct cellular structure. It often presents with symptoms similar to those of more common cervical cancers, such as squamous cell carcinoma and adenocarcinoma. This similarity makes early detection of early-stage NECC particularly challenging [4]. However, NECC stands out from SCC adenocarcinoma despite sharing similar symptoms. It possesses unique biological properties, translating to a more aggressive cancer with a poor prognosis. Doctors often rely on specific protein markers, like Syn, CgA, and CD56, detected through a technique called immunohistochemistry, to diagnose NECC Additionally, a protein called p16, which is frequently positive in NECC, might be linked to a specific type of

human papillomavirus (HR-HPV) that can cause cancer. NECC is also more likely to have invaded lymphatic channels and spread to nearby lymph nodes at the time of diagnosis compared to other cervical cancers [6, 7]. We report our experience in the management of a case of small cell neuroendocrine carcinoma of the cervix while comparing our data to those in the literature.

## PATIENT AND OBSERVATION

A 32-year-old (G4P4) woman unremarkable medical and family history presented with intermittent light vaginal bleeding for the past two years. bleeding was not associated with any The urinary, or other gynecological gastrointestinal, symptoms. Despite the presence of vaginal bleeding, the patient's overall health status remained stable. Pelvic examination revealed a 6 cm mass involving the cervix and extending into the vaginal fornices, reaching up to the junction of the middle and lower thirds of the vagina. The right and left parametria were also infiltrated. Biopsies from the mass revealed a proliferation of carcinomatous cells arranged in compact sheets, outlining tubulo-glandular formations, and in some areas exhibiting a cribriform pattern. Cyto-nuclear atypias

Citation: Sanae Chaouia, Samir Barkiche, Nezha Oumghar, Mouna Darfaoui, Abdelhamid El Omrani, Mouna Khouchani. Small Cell Neuroendocrine Carcinoma of the Cervix: A Case Report and Review of the Literature. Sch J Med Case Rep, 2024 Jun 12(6): 1079-1083.

were moderate, mitoses were few, and the stroma was inflammatory. Immunohistochemical staining of the tumor fragments revealed positive staining of the carcinomatous cells for synaptophysin, neuron-specific enolase (NSE), and chromogranin A antibodies. These findings are consistent with a diagnosis of invasive small cell neuroendocrine carcinoma of the cervix. An MRI and a thoracoabdominal-pelvic CT scan (Figure 1) revealed the presence of a stage IIIB cervical cancer with an enlarged uterus with bosselated contours, displacing the bladder anteriorly, with persistent fatty separation line and impressing the rectum, and with no evidence of deep adenopathy or other signs of tumor extension. The decision made at the multidisciplinary consultation meeting was concurrent chemoradiotherapy. The patient

received 5 cycles of chemotherapy one week apart with CDDP (cisplatin or cis-diaminedichloroplatinum) 68mg concomitantly with radiation therapy at a dose of 46 Gray to the pelvis in 30 sessions, 10 Gray to the parametria, and 4 Gray to the lymph nodes. The post-treatment clinical evaluation revealed the persistence of a tumor measuring nearly 3 cm that still infiltrating the vaginal fornices, Therefore, the decision was made to proceed with surgical treatment, which consisted of an extended colpohysterectomy with closure. The postoperative course was uneventful. The pathological examination showed no evidence of malignancy in the surgical specimen, which confirms a good response to neoadjuvant therapy. The patient had an uneventful follow-up for 4 months after the completion of treatment.

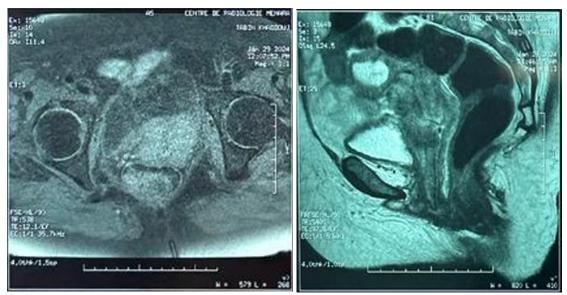

Figure 1: 32-year-old woman with FIGO stage IIIB Small cell neuroendocrine carcinoma of the cervix

#### **DISCUSSION**

Neuroendocrine tumors (NET) originate from embryonic neuroectoderm. the immunohistochemical profile is similar to cells of endocrine gland [8]. Common sites of involvement are the gastrointestinal tract, pancreas, and lungs [9]. In the cervix, they account for only 0.9 to 1.5% of cervical tumors, which are typically dominated by squamous cell carcinoma [10]. They typically present with symptoms such as postmenopausal vaginal bleeding, abnormal vaginal discharge, postcoital spotting, and a cervical mass. Diagnosis of neuroendocrine cervical cancer (NECC) is primarily based on histological features and immunohistochemical studies. Four main histologic types of NECC are recognized: Typical carcinoid tumors, atypical carcinoid tumors, small cell carcinomas and large cell neuroendocrine carcinomas [12, 13].

Treatment for neuroendocrine cervical cancer (NECC) depends on several factors, including the stage of the cancer, the patient's age and overall health, and the presence or absence of metastases [14]. A 2017 study published in the Journal of Gynecologic Oncology

investigated prognostic factors and optimal treatment for stage I and II cervical neuroendocrine tumors (NETs) in 198 patients treated at a Japanese gynecologic oncology center [15]. The study highlights the importance of individualizing treatment approaches for cervical NETs, considering factors such as tumor stage, patient characteristics, and tumor biology. And conclusion was that Primary radical surgery is more effective than radiotherapy alone for stage I and II cervical neuroendocrine tumors (NETs), resulting in lower locoregional recurrence rates. Adjuvant chemotherapy with EP (etoposide + platinum) or CPT-P (irinotecan + platinum) demonstrated favorable outcomes in this patient cohort, achieving high survival rates compared to adjuvant radiotherapy.

Conflicting findings regarding the efficacy of local treatment for stage I and IIA cervical neuroendocrine tumors (NETs): Sheet et al. (1996) Reported a 3-year overall survival (OS) rate of 16% and a 5-year progression-free survival (PFS) rate of 0% for patients with stage I and IIA cervical NETs treated with local therapy (surgery with or without radiotherapy) [16].

Concerning Sevin *et al.*, (2000) study the 5-year disease-free survival (DFS) rate was 36%, High incidence of lymph node metastases at diagnosis (40-60%) and Frequent vascular invasion. This results has led to a consensus among experts to combine local therapy with systemic treatment [17, 18].

A key study by Zivanovic et al., compared local treatment alone to local treatment with adjuvant chemotherapy and found a significant improvement in 3year recurrence-free survival (RFS) for patients receiving chemotherapy. This finding, along with similar results from other studies, has established adjuvant chemotherapy as the standard of care for patients with stage I and II cervical NETs who have undergone local treatment [19]. Chang et al., investigated the efficacy of neoadjuvant chemotherapy with VAC/PE (vincristine, doxorubicin, cyclophosphamide, etoposide) followed by hysterectomy in patients with stage I and II cervical NETs. The study reported a favorable response rate, with 6 out of 7 patients achieving a complete response [20]. But the Study by Lee et al., Reported no significant survival advantage for patients receiving neoadjuvant chemotherapy, raising questions about its efficacy [21]. For locally advanced tumors (stages IIb-IV) and for inoperable patients, a combination of radiotherapy and chemotherapy is recommended, following the protocol

by Hoskins *et al.*, [22]. At these stages, a chemotherapy regimen consisting of at least five cycles of cisplatin and etoposide is associated with a better probability of recurrence-free survival. This was the protocol used for our patient, with a clear clinical improvement after neoadjuvant chemotherapy combined with radiotherapy. For advanced stage tumors, they are treated with combination chemotherapy based on platinum agents. In case of recurrence or chemoresistance, a second-line therapy is initiated using vincristine/doxorubicin/cyclophosphamide and topotecan [23]. In case of metastatic disease or recurrence, chemotherapy, either with cisplatin and etoposide alone or alternating with a VAC-type chemotherapy (vincristine, adriamycin, and cyclophosphamide), is indicated [24].

Generally, according to the recommendations published by Chan *et al.*, in 2003 [25] surgical treatment is mainly indicated for NETs classified as I-IIA, measuring less than 4cm, sometimes followed by adjuvant chemotherapy or radiochemotherapy. For tumors classified as I-IIA measuring more than 4cm, neoadjuvant chemotherapy is recommended before surgery. For neuroendocrine tumors of the cervix classified as IIb-IV, radiochemotherapy using the Hoskins protocol is desirable (Figure 2).

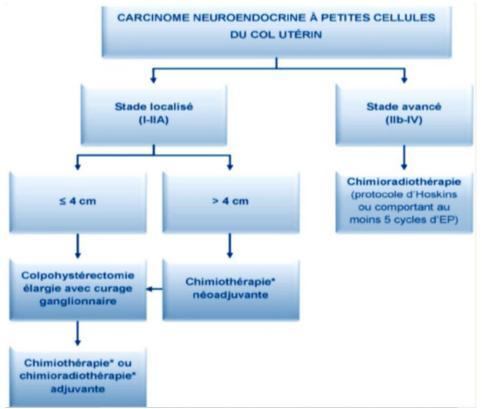

Figure 2: Recommendations for the therapeutic management of neuroendocrine carcinomas of the uterine cervix

### **CONCLUSION**

Neuroendocrine tumors of the cervix are very aggressive and rare tumors, which explains the lack of

randomized trials and makes their management increasingly challenging.

# **BIBLIOGRAPHIE**

- World Health Organization. WHO classification of tumours of female reproductive organs. WHO classification of tumours. 4th edition, Volume 4, 2014. Available from: https://publications.iarc.fr/Book-And-Report-Series/Who-Classification-Of-Tumours/WHO-Classification-Of-Tumours-Of-Female-Reproductive-Organs-2014
- 2. Gadducci, A., Carinelli, S., & Aletti, G. (2017). Neuroendrocrine tumors of the uterine cervix: a therapeutic challenge for gynecologic oncologists. *Gynecologic oncology*, *144*(3), 637-646. 10.1016/j.ygyno.2016.12.003
- 3. Guadagno, E., De Rosa, G., & De Caro, M. D. B. (2016). Neuroendocrine tumours in rare sites: differences in nomenclature and diagnostics—a rare and ubiquitous histotype. *Journal of clinical pathology*, 69(7), 563-574. 10.1136/jclinpath-2015-203551
- Hara, H., Ishii, E., Honda, T., Nakagawa, M., Teramoto, K., & Oyama, T. (2012). Cytological features of atypical carcinoid combined with adenocarcinoma of the uterine cervix. *Diagn Cytopathol*, 40(8), 724-728. 10.1002/dc.216572011
- Wang, Y., Mei, K., Xiang, M. F., Li, J. M., & Xie, R. M. (2013). Clinicopathological characteristics and outcome of patients with small cell neuroendocrine carcinoma of the uterine cervix: case series and literature review. *Eur J Gynaecol Oncol*, 34(4), 307-310.
- McCluggage, W. G., Kennedy, K., & Busam, K. J. (2010). An immunohistochemical study of cervical neuroendocrine carcinomas: Neoplasms that are commonly TTF1 positive and which may express CK20 and P63. *The American journal of surgical pathology*, 34(4), 525-532. 10.1097/PAS.0b013e3181d1d457
- 7. Zhang, Q., Xiong, Y., Ye, J., Zhang, L., & Li, L. (2018). Influence of clinicopathological characteristics and comprehensive treatment models on the prognosis of small cell carcinoma of the cervix: A systematic review and meta-analysis. *PloS one*, *13*(4), e0192784.
- Gadducci, A., Carinelli, S., & Aletti, G. (2017). Neuroendrocrine tumors of the uterine cervix: a therapeutic challenge for gynecologic oncologists. *Gynecologic oncology*, 144(3), 637-646.
- 9. Baggar, S., Ouahbi, H., Azegrar, M., Arifi, S., & Mellas, N. (2017). Neuroendocrine carcinoma of the cervix: a case report and review of the literature. *The Pan African Medical Journal*, 27, 82.
- 10. Kim, J. Y., Hong, S. M., & Ro, J. Y. (2017). Recent updates on grading and classification of neuroendocrine tumors. *Annals of diagnostic pathology*, 29, 11-16.
- 11. Kumar, T., Nigam, J. S., Kumari, M., Pandey, J., KUMARI, M., & Pandey, S. (2021). Cervical neuroendocrine carcinoma: a rare case

- report. *Cureus*, *13*(6). https://www.cureus.com/articles/61155-cervical-neuroendocrine-carcinoma-a-rare-case-report
- Pazdur, R., Bonomi, P., Slayton, R., Gould, V. E., Miller, A., Jao, W., ... & Wilbanks, G. (1981). Neuroendocrine carcinoma of the cervix: implications for staging and therapy. *Gynecologic Oncology*, 12(1), 120-128.
- 13. Kim, J. Y., Hong, S. M., & Ro, J. Y. (2017). Recent updates on grading and classification of neuroendocrine tumors. *Annals of diagnostic pathology*, 29, 11-16.
- 14. Wang, K. L., Yang, Y. C., Wang, T. Y., Chen, J. R., Chen, T. C., Chen, H. S., ... & Wang, K. G. (2006). Neuroendocrine carcinoma of the uterine cervix: a clinicopathologic retrospective study of 31 cases with prognostic implications. *Journal of chemotherapy*, 18(2), 209-216.
- Ishikawa, M., Kasamatsu, T., Tsuda, H., Fukunaga, M., Sakamoto, A., Kaku, T., ... & Yaegashi, N. (2018). Prognostic factors and optimal therapy for stages I–II neuroendocrine carcinomas of the uterine cervix: a multi-center retrospective study. *Gynecologic Oncology*, 148(1), 139-146.
- Sheets, E. E., Berman, M. L., Hrountas, C. K., Liao, S. Y., & DiSAIA, P. J. (1988). Surgically treated, early-stage neuroendocrine small-cell cervical carcinoma. *Obstetrics & Gynecology*, 71(1), 10-14.
- 17. Sevin, B. U., Method, M. W., Nadji, M., Lu, Y., & Averette, H. A. (1996). Efficacy of radical hysterectomy as treatment for patients with small cell carcinoma of the cervix. Cancer: Interdisciplinary International Journal of the American Cancer Society, 77(8), 1489-1493.
- Kuji, S., Hirashima, Y., Nakayama, H., Nishio, S., Otsuki, T., Nagamitsu, Y., ... & Yamada, T. (2013). Diagnosis, clinicopathologic features, treatment, and prognosis of small cell carcinoma of the uterine cervix; Kansai Clinical Oncology Group/Intergroup study in Japan. *Gynecologic oncology*, 129(3), 522-527.
- Zivanovic, O., Leitao Jr, M. M., Park, K. J., Zhao, H., Diaz, J. P., Konner, J., ... & Aghajanian, C. (2009). Small cell neuroendocrine carcinoma of the cervix: analysis of outcome, recurrence pattern and the impact of platinumbased combination chemotherapy. *Gynecologic* oncology, 112(3), 590-593.
- Chang, T. C., Lai, C. H., Tseng, C. J., Hsueh, S., Huang, K. G., & Chou, H. H. (1998). Prognostic factors in surgically treated small cell cervical carcinoma followed by adjuvant chemotherapy. Cancer: Interdisciplinary International Journal of the American Cancer Society, 83(4), 712-718.
- Lee, J. M., Lee, K. B., Nam, J. H., Ryu, S. Y., Bae, D. S., Park, J. T., ... & Kang, S. B. (2008). Prognostic factors in FIGO stage IB–IIA small cell neuroendocrine carcinoma of the uterine cervix treated surgically: results of a multi-center retrospective Korean study. *Annals of Oncology*, 19(2), 321-326.

- 22. Hoskins, P. J., Swenerton, K. D., Pike, J. A., Lim, P., Aquino-Parsons, C., Wong, F., & Lee, N. (2003). Small-cell carcinoma of the cervix: fourteen years of experience at a single institution using a combined-modality regimen of involved-field irradiation and platinum-based combination chemotherapy. *Journal of Clinical Oncology*, 21(18), 3495-3501.
- 23. Tempfer, C. B., Tischoff, I., Dogan, A., Hilal, Z., Schultheis, B., Kern, P., & Rezniczek, G. A. (2018). Neuroendocrine carcinoma of the cervix: a systematic review of the literature. *BMC cancer*, *18*(1), 530.
- 24. Gardner, G. J., Reidy-Lagunes, D., & Gehrig, P. A. (2011). Neuroendocrine tumors of the gynecologic tract: A Society of Gynecologic Oncology (SGO) clinical document. *Gynecologic oncology*, *122*(1), 190-198.
- 25. Chan, J. K., Loizzi, V., Burger, R. A., Rutgers, J., & Monk, B. J. (2003). Prognostic factors in neuroendocrine small cell cervical carcinoma: a multivariate analysis. *Cancer: Interdisciplinary International Journal of the American Cancer Society*, 97(3), 568-574.