## **Scholars Journal of Medical Case Reports**

Sch J Med Case Rep 2014; 2(12):790-791 ©Scholars Academic and Scientific Publishers (SAS Publishers) (An International Publisher for Academic and Scientific Resources) www.saspublishers.com

### ISSN 2347-6559 (Online) ISSN 2347-9507 (Print)

DOI: 10.36347/sjmcr.2014.v02i12.009

## A case of Meningiomylocele Diagnosed by Magnatic Resonance Imaging (MRI)

A. M. Abd Elgyoum<sup>1,2</sup>, H. Osman<sup>1,3</sup>, A. Elzaki<sup>14</sup>, E.Abd Elrahim,<sup>1,4</sup>,Fatma Dahi<sup>1,3</sup>

<sup>1</sup>Taif University, college of applied medical science, P.O. Box 2425, Post Code-21944, Taif, KSA <sup>2</sup>National Ribat University, Nile Street Burri, Postal Code-11111, Khartoum, Sudan

<sup>3</sup>College of Medical Radiologic Science, Sudan University of Science and Technology P.O. Box-1908, Khartoum, Sudan <sup>4</sup>Faculty of Radiology Science and Medical Imaging, AlzaiemAlazhari University, P.O. Box-1432, Khartoum, North,

Sudan

\*Corresponding Author: Name: El Rashid Abdelrahim Email: rashidrahim1976@hotmail.com

**Abstract:** 2years old male baby has a swelling in the posterior lower cervical region discovered by his mother, this swelling increase in size with age. MRI was requested, showed that there is protrusion of the spinal cord and meningies out of the neural canal.

Keywords: MRI, Meningiomylocele.

#### INTRODUCTION

Meningiomylocele (MMC) is a complex congenital spinal anomaly, results from neuraltube defect during first 4 weeks of gestation. Cervical meningocele is an extremely uncommoncongenital spinal anomaly and the incidence is 3-5% among spina bifida cystic [1]. Usually children don't present with the neurological manifestations at birth, but surgical exploration is warranted to prevent the future neurological deterioration [2].

In this report, the researcher presents a neonate with the lower cervical meningocele which was successfully surgically treated.

Magnetic resonance imaging (MRI) is a medical imaging technique used in radiology to investigate anatomy and physiology of the body in both health and disease. MRI scanners use strong magnetic fields and radio waves to form images of the body. The technique is widely used in hospitals for medical diagnosis, staging of disease and for follow-up without exposure to ionizing radiation. MRI has a wide range of applications in medical diagnosis and there are estimated to be over 25,000 scanners in use worldwide [3]. MRI has an impact on diagnosis and treatment in many specialties although the effect on improved health outcomes is uncertain [4].

#### CASE REPORT

A 2years old male baby referred to the MRI department complaining of a swelling in the posterior lower cervicalregion. MRI cervical was done showed that there is protrusion of the meninges and spinal cord Fig 1&2.

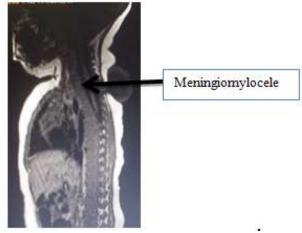

Fig. 1: Sagittal T1 MRI cervical spine shows Meningiomylocele

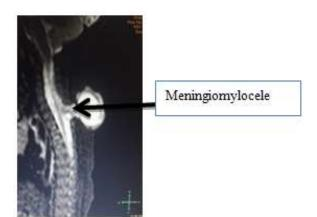

# Fig. 2: Sagittal MRI (FLAIR) cervical spine shows meningiomylocele

#### DISCUSSION

Meningomyelocele is hernial protrusion of meninges plus neural tissue resulting from congenital failure of neural tube to close [4]. Majority of meningomyelocele defect (80%) occur in lumbosacral area and neurological deficits distal to the defect are more severe. The clinical presentation will vary significantly according to anatomical defect involved. Orthopedic and Urologic symptoms may result in children with uncorrected meningoceles as a result of tethering of spinal cord by sacral nerve roots [5-6]. Associated congenital conditions include clubfoot, Hydrocephalus, Exstrophy of bladder, prolapsed uterus, klippelfeil syndrome and rarely cardiac defects [6].

Magnetic resonance imaging was performed to characterise the soft tissue using a 0.5 Tesla scanner. The foal was placed in dorsal recumbency on the table and scanned in T1- and T2-weighted spin and gradient sequences. Images were obtained in sagittal, transverse and dorsal planes. Tissue characterisation in T1weighted sequences was made in relation to the longissimusdorsi muscle (Fig. 1). Tissue of isointense signal intensity extended through the dorsal opening of affected vertebrae, representing grey and white matter (Fig. 1-2). The isointense, inhomogenous tissue originating from the epidural space was enlarged in its dorsoventraldimensions [8].

#### REFERENCES

- Kasliwal MK, Dwarakanath S, Mahapatra AK; Cervical meningomyelocele - an institutional experience. Child's Nervous System. 23(11): 1291-1293.
- 2. Fisher RG, Uihlein A, Keith HM; Spina bifida and cranium bifidum: study of 530 cases. Mayo Clin Proc., 1952; 27(2): 33-38.
- 3. Magnetic Resonance. European Magnetic Resonance Forum. Available from http://www.lfilm142.in/sub/index.php?q=uggc%3A %2F%2Fjjj.zntargvp-erfbanapr.bet%2Fpu%2F21-01.ugzy.

- 4. Hollingworth W, Todd CJ, Bell MI, Arafat Q, Girling S, Karia KR, Dixon AK; The diagnostic and therapeutic impact of MRI: an observational multi-centre study. Clin Radiol., 2000; 55 (11): 825–831.
- Cote CJ; Pediatric anesthesia. In Miller RD editor; Millers anesthesia. 6<sup>th</sup> edition, Elsevier Churchill livingstone; 2005: 2395.
- Nogueira M, Green field SP, Wan J, Santana A, Li V; Tethered cord in children: a clinical classification with urodynamic correlation. Journal of Urology, 2004; 172(4 Pt 2): 1677-1680.
- Rinaldi F, Cioffi FA, Columbano L, Krasagakis G, Bernini FP; Tethered cord syndrome. J Neurosurg Sci., 2005; 49(4): 131-135.
- Copp AJ, Greene ND; Genetics and development of neural tube defects. J Pathol., 2010; 220(2): 217-230.