Scholars Journal of Medical Case Reports

Sch J Med Case Rep 2014; 2(4):235-238 ©Scholars Academic and Scientific Publishers (SAS Publishers) (An International Publisher for Academic and Scientific Resources) ISSN 2347-6559 (Online) ISSN 2347-9507 (Print)

DOI: 10.36347/sjmcr.2014.v02i04.005

Bardet-Biedl Syndrome: A Rare Case Report

Rajkumar¹, Revana Siddappa H.G², Praveen Kumar AS*³, Sanjay Reddy³, Y.J.V Reddy⁴

¹Post graduate student, Department of medicine, PESIMSR, Kuppam, Chittor, Andhra Pradesh, India

²Associate Professor, Department of medicine, PESIMSR, Kuppam, Chittor, Andhra Pradesh, India

³Assistant Professor, Department of medicine, PESIMSR, Kuppam, Chittor, Andhra Pradesh, India

⁴Professor, Department of medicine, PESIMSR, Kuppam, Chittor, Andhra Pradesh, India

*Corresponding Author:
Name: Dr. Praveen Kumar AS
Email: iipmer.praveen@gmail.com

Abstract: The Bardet-Biedl syndrome (BBS) is a rare genetically heterogeneous, autosomal recessive inherited disorder with wide variability in expression. It presents with varied clinical manifestations like retinitis pigmentosa, post-axial polydactyly, central obesity, mental retardation and renal dysfunction. Other rare manifestations include diabetes mellitus, heart disease, hepatic fibrosis and neurological manifestations. Its presentation with type 1 diabetes mellitus is a rare manifestation. We report a case of Bardet-Biedl syndrome presenting with type1 diabetes mellitus.

Keywords: inherited disorder, diabetes mellitus, Bardet-Biedl syndrom

INTRODUCTION

The Bardet-Biedl syndrome (BBS) is a rare cilio-pathicautosomal-recessive disorder, characterized by cardinal symptoms of marked central obesity, rodcone dystrophy (retinitis pigmentosa), post-axial polydactyly, mental retardation, hypogonadism and renal dysfunction [1]. BBS occurs throughout the world, with prevalence rates of 1:140000 to 1:1,60,000 in North America and Europe respectively [2]. The incidence is much higher in some populations with a high level of consanguinity or those that are geographically isolated, with disease incidence of 1 in 13,000 in the isolated populations of Newfoundland and1 in 17,000 live births in Kuwait. Male to female ratio is approximately 1.3:1. [1, 3]In India, the actual prevalence rates are unknown and a few cases have been reported.

CASE REPORT

A 27-year-old male patient presented to our emergency medical services, with history of polyuria and polydipsia of one-month duration. He also had a history of significant weight loss in the past one month. There was no history of anorexia, nausea, vomiting, dysuria, hematuria, recurrent urinary tract infection, or nocturnal enuresis. His past history included poor school performance and diminished distant vision since eight years of age. He was born out of a nonconsanguineous marriage and birth history was not significant except for the anomaly of polydactyly in three of his four limbs. There was no history of any illness in the neonatal period. He had delayed developmental milestones.

Examination at presentation showed, height of 150 cms, weight 43 kgs, BMI of 19.1kg/m^2 , pulse 80/bpm, and BP 130/90 mmHg. There was crowding of teeth. He had polydactyly in three of his four limbs (Fig. 1). He had no signs of pallor, pedal edema, cyanosis, clubbing or jaundice. The fundus examination of both the eyes revealed features suggestive of retinitis pigmentosa (Fig. 2). Borderline mental retardation with an IQ of 71–75 was found. Systemic examination was unremarkable.

Laboratory examination including complete blood count, urine analysis, fasting lipid profile, liver function tests and renal function tests were normal. His random blood sugar was 484 mg/dl at presentation. The glycated haemoglobin (HbA1c) was 11 and fasting C – peptide levels were 0.03ng/ml(Ref. Range 1.1- 4.4 ng/mL).

Ultrasonography of abdomen revealed bilateral multiple small renal cysts and no evidence of pancreatic calcification or cysts. The electrocardiogram and chest X-ray were normal. The echocardiography of heart showed mild mitral regurgitation with normal pulmonary artery pressure. The Auditory Steady-State Responses (ASSR) test revealed mild conductive hearing lossin both the ears.

He was managed initially in emergency ICU, as his blood sugars were high (484 mg/dl), with continuous intravenous infusion of short acting insulin. His blood sugars came to control after 8 hours of insulin infusion. After control of diabetic state with insulin he

was discharged from the hospital on day seven. The

patient is in regular follow up.

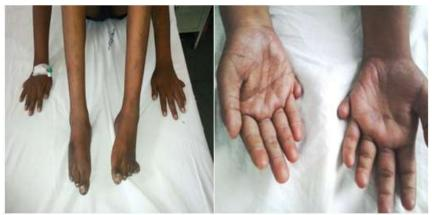

Fig. 1: postaxial polydactyly with hexadactyly of hands and feet

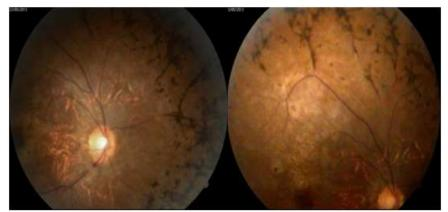

Fig. 2: Optic fundi photography reveals atypical retinitis pigmentosa in both eye

DISCUSSION

Bardet-Biedl Syndrome is named after Georges Louis Bardet, a French physician and Artur Biedl, a Hungarian Pathologist and endocrinologist. It is a genetically heterogeneous autosomal recessive condition and about 16 genes have been identified till date [4]. The first known case was reported by Laurence and Moon in 1886 and there was a controversy in medical literature with the condition described by Laurence and Moon, referred as Laurence-Moon syndrome (LMS). After 22yearsof prospective cohort study of Newfoundland families with BBS, Moore et al concluded that BBS and LMS are different spectrum of same entity [5].

The detailed biochemical mechanism that leads to BBS is still unclear. BBS is caused due to defects in the cellular ciliary structure and hence it is a ciliopathy [6].

The primary and secondary features of BBS are given in table 1.

The diagnosis of BBS can be made if four primary, or three primary and two secondary following features are observed. [1]

Rod-cone dystrophy (atypical retinitis pigmentosa) is one of the hallmarks of this disorder and found occasionally in the first decade but present in almost all patients by second decade. Obesity usually begins in the childhood and the severity increases with age and majority of cases exhibit symptoms within the first year of life [1].

Limb abnormalities include post-axial polydactylyin majority and others in varying frequencies are brachydactyly, syndactyly and clinodactyly. And also hypogonadism in males and menstrual irregularities in females are common. Renal failure can occur when there is involvement of renal tubular cilia [7, 8].

Diabetes mellitus is diagnosed in 32-45% of cases with BBS [10 ,11]. It is usually Non-insulin dependent diabetes but occasionally insulin-dependent [9, 11]. Renal disease is the major cause of morbidity

and mortality and 25% die by the age of 44 years [11]. A wide range of renal abnormalities has been described (chronic renal failure, parenchymal cysts, calyceal

clubbing, fetal lobulation, scarring, unilateral agenesis, dysplastic kidneys, renal calculi and vesico-ureterix reflux).

Table 1: The primary and secondary features of BBS

Primary features	Secondary features
Rod-cone dystrophy	Speech disorder/delay
Polydactyly	Strabismus/cataracts/astigmatism
Obesity	Brachydactyly/syndactyly
Learning disabilities	Developmental delay
Hypogonadism in males	Polyuria/polydipsia (nephrogenic diabetes insipidus)
Renal anomalies	Ataxia/poor coordination/imbalance
	Mild spasticity (especially lower limbs)
	Diabetes mellitus
	Dental crowding/ hypodontia/small roots/high arched palate
	Left ventricular hypertrophy/congenital heart disease
	Hepatic fibrosis

Table 2: Differential diagnosis of BBS

able 2. Differential diagnosis of BBs	
Differential diagnosis of BBS	
•	Laurence Moon syndrome
•	Cohen's syndrome
•	Ahlstrom's syndrome

McKusick Kaufmann syndrome

Diagnosis of BBS is mainly based on characteristic clinical features. The other investigations are performed to assess for the secondary features that may help in the diagnosis. Genotyping may not always be required to make the diagnosis as it is not available at all places specially developing countries like India. But Genetic testing of family members facilitates carrier detection, genetic counselling and the early diagnosis of affected family members.

Our patient had polydactyly, retinitis pigmentosa, mental retardation, renal abnormalities, type1 Diabetes mellitus, conductive hearing loss, congenital heart disease, dental anomalies i,e four primary and four secondary clinical features. Type 1 diabetes mellitus was the presenting complaint, which made this case very rare. The differential diagnosis of BBS is shown in table 2.

A multidisciplinary approach is needed for managing thissyndrome based on clinical manifestations. Regular monitoring of renal, liver, glucose, lipid and endocrine profile is necessary. Attention should be paid to blood pressure and weight management along with regular ophthalmological examination. Visual aids, special schools, educational programmes to over come learning disabilities are important. Speech therapy, behavioral therapy and hormone replacement therapy are required in many cases. Surgical removal of accessory digits may be necessary for cosmetic purpose.

CONCLUSION

The diagnosis of BBS in this case was made on the basis of clinical features and the case is reported for its rare presentation with type 1 DM.

REFERENCES

- 1. Beales PL, Elcioglu N, Woolf AS, Parker D, Flinter FA; New criteria for improved diagnosis of Bardet-Biedl syndrome: Results of a population survey. J Med Genet., 1999; 36(6): 437-446.
- 2. Klein D, Ammann F; The syndrome of Laurence-Moon-Bardet-Biedl and allied diseases in Switzerland. Clinical, genetic and epidemiological studies. J Neurol Sci., 1969; 9(3): 479-513.
- 3. Beales PL, Warner AM, Hitman GA, Thakker R, Flinter FA; Bardet-Biedl syndrome: a molecular and phenotypic study of 18 families. J Med Genet., 1997; 34(2): 92-98.
- 4. Forsythe E, Beales PL; Bardet-Biedl syndrome. Eur J Hum Genet., 2013; 21: 8-13.
- Moore SJ, Green JS, Fan Y, Bhogal AK, Dicks E, Fernandez BA, et al.; Clinical and geneticepidemiology of Bardet-Biedl syndrome in Newfoundland: a22-year prospective, populationbased, cohort study. Am J Med Genet., 2005;132(4): 352-360.
- Kumar S, Mahajan BB, Mittal J; Bardet-Biedl syndrome: a rarecase report from North India. Indian J Dermatol Venereol Leprol., 2012;78(2): 288.

- 7. Rathi M, Ganguli A, Singh SK, Kohli HS, Gupta KL, Sakhuja V *et al.*; Bardet-Biedlsyndromewith end-stage kidney disease: a case report and review of literature. Indian J Nephrol., 2007; 17:10-13.
- 8. Hooda AK, Karan SC, Bishnoi JS, Nandwani A, SinhaT.; Renal transplant in a child with Bardet-Biedl syndrome: a rarecause of end-stage renal disease. Indian J Nephrol., 2009; 19(3): 112-114.
- 9. Ross AJ, Beales PL; Bardet-Biedl syndrome. Gene Reviews. Available from http://www.geneclinics.org/ profiles/all.html.
- Green JS, Parfrey PS, Harnett JD, Farid NR, Cramer BC, Johnson G et al.; The cardinal manifestations of Bardet-Biedl syndrome: A form of Laurence-Moon-Biedl syndrome. N Eng J Med., 1989; 321(15):1002–1009.
- 11. O'Dea D, Parfrey PS, Harnett JD, Hefferton D, Cramer BC, Green J; The importance of renal impairment in the natural history of Bardet-Biedl syndrome. Am J Kidney Dis., 1996; 27(6): 776–783.