Scholars Journal of Medical Case Reports

Sch J Med Case Rep 2014; 2(5):351-353 ©Scholars Academic and Scientific Publishers (SAS Publishers) (An International Publisher for Academic and Scientific Resources) ISSN 2347-6559 (Online) ISSN 2347-9507 (Print)

DOI: 10.36347/sjmcr.2014.v02i05.014

Hairy Cell Leukemia - A Rare Case Report

Dr. Zaheda kausar*¹, Dr. Naval kishore², Dr. kotta Devendar Reddy³, Dr. Mani Mekhala⁴, Dr. Guvera Vasi Reddy⁵, Dr. Prathima Pasupuleti⁶

¹Assistant professor, ²Associate professor, ³Associate professor, ⁴Associate professor, ⁵assistant professor, ⁶Assistant professor, Upgraded department of Pathology osmania General hospital Hyderabad India.

*Corresponding Author: Name: Dr. Zaheda kausar Email: zahedarl1@gmail.com

Abstract: Hairy cell leukemia (HCL) is a rare clonal chronic lymphoproliferative disorder commonly seen in males in the middle years of life. It is a rare form of leukemia characterized by pancytopenia, moderate to massive splenomegaly and bone marrow infiltration by an atypical cells with circumferential abundant cytoplasm which spreads in to shaggy hairy cytoplasmic projections. A 60 year old male presented with shrtness of breath, pedal oedema. On examination there was pallor ,and moderate splenomegaly. Peripheral smear was diagnosed as chronic lymphoproliferative disorder (? hairy cell leukaemia). Bone marrow aspiration was a dry tap so bone marrow biopsy was done and was reported as hairy cell leukemia because of its characteristic fried egg appearance and increased reticulin on retic stain .Immunohisto chemistry showed CD20 ,cyclinD1 positive cells in the marrow. Flow cytometry was positive for hairy cell markers including CD19, FMC 7,and CD103 .Based on the clinical, peripheral smear ,bone marrow, immunohistochemistry, flowcytometry findings , a diagnosis of hairy cell leukaemia was made.

Keywords: flow cytometry, Hairy cell leukaemia, lymphoproliferative disorder, splenomegaly.

INTRODUCTION

Hairy cell leukaemia (HCL) is a rare and an indolent form of a small, mature, B-cell leukaemia, which accounts for 2% of all leukemias. It is characterized by oval or indented(bean shaped) nuclei and abundant "hairy "cytoplasm, which involves the peripheral blood ,Bone marrow and the spleen[1].The term hairy cell leukaemia was coined by Schrek and Donely in 1966 to emphasize the irregular cytoplasmic projections of the abnormal cells observed in the peripheral blood or bone marrow [2] . It was first identified as leukemic reticuloendotheliosis. The patients generally presents with cytopenias and splenomegaly without prominent lymphadenopathy .These cells show tartrate resistant acid phosphatase (TRAP) positivity and strongly expresses CD 103, CD19, CD 20, CD11c, FMC 7. Careful attention to morphological details is important for an early diagnosis of hairy cell leukaemia to ensure that patients obtain maximum benefit from new therapeutic agents.

CASE REPORT

A 60years old male presented with shortness of breath weight loss , pedal oedema. On examination mild pallor was present. Abdominal examination revealed enlarged firm ,non tender splenomegaly $10 \mathrm{cm}$ below the costal margin. On ultrasonography the spleen measured $18 \mathrm{x} 10 \mathrm{x}$ 7cm . No lymphadenipathy was noted . His haemogram showed haemoglobin

4.1gms/dl ,white blood cells(WBC)-3100cells/cumm, platelets-60000cells/cumm the differential count 30% neutrophils,45% small lymphocytes, showed 3%eosinophils, 2% monocytes, and 20% atypical lymphocytes. These atypical lymphocytes showed villous hairy cytoplasmic projections and small round nuclei with condenced chromatin and a distinct nucleoli. His peripheral smear was reported as chronic lymphoproliferativedisorder (?Hairy cell leukaemia). Bone marrow aspiration was attemted but it was dry tap ,so bone marrow biopsy was done. The diagnosis of chronic lymphoproliferative disorder-Hairy leukaemia was made based on typical "Fried egg ' appearance. Reticulin stain was done to demonstrate fibrosis in the marrow, which showed increased reticulin. Immunohistochenistry markers CD20.strongly positive and CD10 negative. Flow cytometry showed CD 19, FMC7 moderately positive and CD103 strongly positive. Based on the clinical, morphological fratures on peripheral smear, bone marrow, immunohistochemistry markers, and flow cytometry, diagnosis of hairy cell leukaemia was confirmed.

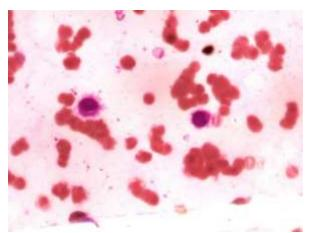

Fig-1: A peripheral blood smear demonstrating atypical cells with cytoplasmic hairy projections. (Leishman stain x 1000)

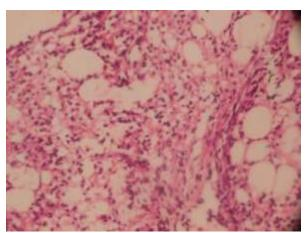

Fig-2: A bonemarrow biopsy showing the typical Fried egg appearance of hairy cells. (haematoxyline and Eosin $x \, 40$)

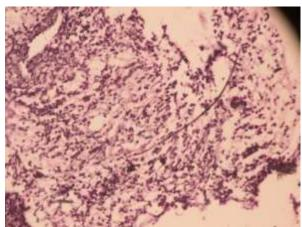

Fig- 3: A bonemarrow biopsy Reticuline stain showing increased reticuline.

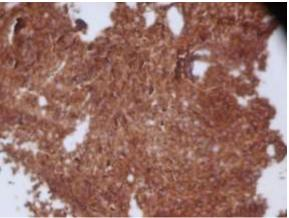

Fig- 4: A bone marrow biopsy showing CD 20 Positive B- Lymphocytes

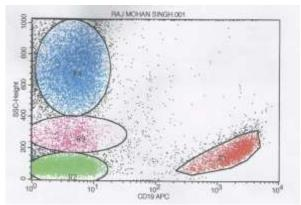

Fig-5: Flow cytometric dot plots show the cells with expression of CD19.

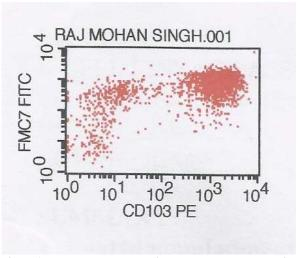

Fig- 6: Flow cytometric dot plots showing moderately positive FMC7, and Strongly positive CD 103.

DISCUSSION

Hairy cell leukemia is a rare lymphoproliferative disorder accounting for 2% of all leukemias . HCL was first recognized by Ewald in 1923 who described the condition as leukemic

reticuloendotheliosis. [3]. The name HCL was coined in 1954 by Shrek and Donnely .HCL has been classified in to three types HCL- classic, variant-HCL (HCL -V), and Japanese variant HCL (HCL - J). Middle aged people are more affected by HCL with a male to female ratio of 4:1 as noted in our case. . Characteristic presentation is with pancytopenia in 50% of patients, moderate to massive splenomegaly in 85% with or without hepatomegalyin 40% and bonemarrow infiltration, All these features were present in our case ..Morphological evaluation of a peripheral blood smear is an extremely valuable tool in screening for HCL . the disease may go un detected when very low cdunts of hairy cells are present in the peripheral basic mechanism smear[4].The involved in the pathogenisis of HCL are poorly understood. Recent have demonstrated that the hairy cells are mature Bcells, they are mutated IgH genes suggesting post germinal center antigen acquired memory cells. They have low mitotic cycling rates and has a protracted clinical course, but a highly activated cytokine transcription appratus including a cytokine storm which is responsible for diverse clinical and morphological features[5-6]. Differential diagnosis of include, B-chronic lymphocytic leukemia (CLL), Prolymphocytic leukemia and T-cell lymphoproliferative disorder such as hepatosplenic gamma, delta T-cell lymphoma and splenic B-cell lvmphoma including splenic B-cell with villous lymphocytes(SLVL). The cells of CLL differ from HCL as they have more coarsely clumped chromatin and round or ovoid nuclei [7]. Hairy cells are intermediate sized lymphocytes that posses round to oval nuclei and abundant light blue agranular cytoplasm with characteristic micro filaments ("hairy") projections. They strongly express CD103 CD 19.CD20,FMC7 and CD11C .In our case CD19, CD20, CD103, was strongly positive, cyclin D1,FMC7 moderately positive and ,CD10 was negative These cells typically infiltrate the bone marrow, spleen and to a lesser extent the liver lympnodes and skin Recently immunohistochemical demonstration of Annexin - A has been reported to be a 100 % specific marker for HCL[8] . Prolymphocytic leukaemia occurs in elderly male individuals with a median age of 70 years .patients usually present with peripheral lymphadenopathy leukocytosis tartrate resistant acid phosphatase (TRAP) in CD5+,CD19+,CD25- and CD10- [9]. Cytochemistry and histochemistry play an important role in the diagnosis of HCL . Cytochemistry on the hairy lymphocytes in blood or bone marrow aspirate with Acid Phosphatase is resistant to tartrate (TRAP) . This is also done as immunohistochemistry Annexin - A and DBA44 on the trephine biopsy. Thus morphology, cytochemistry , flowcytometry are useful tools in diagnosis of this uncommon lymphoma in its leukemic phase . The current treatment of HCL is with the purine analogues cladrabine and pentostatin . Treatment is indicated for patients with significant cytopenias , symptomatic splenomegaly , recurrent and constitutional symptoms[10].

CONCLUSION

Careful attention to morphological details are important for an early diagnosis particularly when low percentages of hairy cells are present in the peripheral blood and bone marrow . Early diagnosis is important to ensur that patients obtain maximum benefit from new therapeutic agents that have greatly improved prognosis in this rare disease.

REFERENCES

- Foucar K, Falini B, Harris NL, Jaffe ES, Pileri SA, Stein H, Thiele J, Vardiman JW, Catovsky D, Stein H; WHO classification of tumours of haemtopoietic and lymphoid tissues. Lyon: IARC.Hairy cell lymphoma. In: Swerdlow SH CE, 2008; 188–90.
- 2. Shrek R, Donnelly WJ; Hairy cells in blood in lymphoreticular neoplastic disease and flagellated cells of normal lymph nodes. Blood, 1966; 27(2):199–211.
- 3. Ewald O; Die leuk mische reticuloendotheliose. Deutsch Arch Klin Med. 1923:142:222-228.
- Jaffe ES, Harris NL, Stein H, Vardiman JW; eds. World Health Organization Classification of Tumor: Pathology and Genetics of Tumours of Haematopoietic and Lymphoid Tissues. Lyon: IARC Press, 2001; 58.
- 5. Dalal BI; Hairy cell leukemia. Indian J Hematol Blood Transfus, 2006; 22:55-60.
- Cawley JC, Hawkins SF; The biology of hairy-cell leu-kaemia. Curr Opin Hematol, 2010;17(4):341-349
- 7. Burke JS; Surgical pathology of the spleen: an approach to the differential diagnosis of splenic lymphomas and leu-kemias. Part I. Diseases of the white pulp. Am J Surg Pathol, 1981;5(6):551-563.
- 8. Falini B, Tiacci E, Liso A, Basso K, Sabattini E, Pacini R, Foa R, Pulsoni A, Dalla Favera R, Pileri S; Simple diagnostic assay for hairy cell leukemia by immunocytochemical detection of annexin A1 (ANXA1). Lancet, 2004; 363(9424):1869-1870.
- 9. Bearman RM, Pangalis GA, Rappaport H; Prolymphocytic leukemia: clinical, histopathological, and cytochemical observations. Cancer, 1978; 42(5):2360-2372.
- Tallman MS, Peterson LC, Hakimian D, Gillis S, Polliack A; Treatment of hairy cell leukaemia. Leak Lymphoma, 2000; 39:657-659.