## **Scholars Journal of Medical Case Reports**

Sch J MedCase Rep 2014; 2(7):427-431 ©Scholars Academic and Scientific Publishers (SAS Publishers) (An International Publisher for Academic and Scientific Resources) www.saspublishers.com ISSN 2347-6559 (Online) ISSN 2347-9507(Print)

DOI: 10.36347/sjmcr.2014.v02i07.001

# Primary Spelnic Hemangioma with Spenunculi at Greater Sac: A Rare Case Report

Shrirang Yadwadkar<sup>1</sup>\*, Darshana Tote<sup>2</sup>, Sudhir Mutha<sup>3</sup>, Niranjan Dash, Mrs.Thipse<sup>5</sup>, Jayant Gadekar<sup>6</sup> <sup>1</sup>Resident, Department of Surgery, Padmashree Dr. Vithalrao Vikhe Patil Medical College & Hospital, Near Govt. Milk

Dairy, Vilad Ghat, Ahmednagar, Maharashtra, India

<sup>2,3</sup> Associate Professor, Department of Surgery, Padmashree Dr. Vithalrao Vikhe Patil Medical College & Hospital, Near Govt. Milk Dairy, Vilad Ghat, Ahmednagar, Maharashtra, India

<sup>4,5</sup> Professor, Department of Surgery, Padmashree Dr. Vithalrao Vikhe Patil Medical College & Hospital, Near Govt. Milk Dairy, Vilad Ghat, Ahmednagar, Maharashtra, India

<sup>6</sup>Professor and Head of Department, Department of Surgery, Padmashree Dr. Vithalrao Vikhe Patil Medical College & Hospital, Near Govt. Milk Dairy, Vilad Ghat, Ahmednagar, Maharashtra, India

## \*Corresponding Author:

Name: Shrirang Yadwadkar

Email: yadwadkarshrirang@gmail.com

Abstract:Primary tumors of the spleen are rare and with the exception of malignant lymphoma are seldom considered in the differential diagnosis of splenomegaly. Such tumors may be either cystic or solid, and the cystic variety, composed mostly of epidermoid cysts, has occurred with slightly greater frequency. The most common primary solid tumor is the hemangioma (hamartoma) and the majority of these have been described as incidental autopsy findings. Most splenic hemangiomas are discovered incidentally, and their clinical importance generally lies in differentiating them from other conditions. Occasionally, they may be associated with splenomegaly, abdominal pain, dyspnea, diarrhea or constipation, anemia, thrombocytopenia and with larger lesions which spontaneously rupture. Although hemangioma is a very common benign lesion in the body, a huge and mixed splenic trype hemangioma. Splenunculi are single or multiple accessory spleens that are found in approximately 10–30% of the population.so primary splenic hemangioma with occurance of speninculi is rare finding.

Keywords:Spelnic Hemangioma, Spenunculi

#### **INTRODUCTION**

Splenic hemangioma is а vascular malformation that represents the most common benign primary neoplasm of the spleen. Its prevalence at autopsy ranges from 0.03% to 14% and it is the hemangioma most commonly seen in adults in the mid-30to mid-50year old range [1]. This lesion is even less common in infants and young children [2]. Most hemangiomas are small asymptomatic lesions that are found incidentally. The indications for surgical intervention and other therapy remain unclear. There is an increased risk of splenic injury and rupture, as well as the possibility of developing hypersplenism or Kasabach- Merritt syndrome, especially in larger lesions [3]. In addition there is the concern for malignancy, which prompts splenectomy in most cases [4].

#### CASE REPORT

A 51-year-old lady presented with a 1 month history of vague abdominal pain, with a one week

history of increasing fatigue and dyspnea on exertion. He had 1 episode of sudden fainting 2 days back .She denied history any of vomiting.constipation.diarrhea.haematemesis.bleeding PR or use of non-steroidal anti-inflammatory agents (NSAIDs). Her past medical history was insignificant. Social history was negative for alcohol, tobacco, or illicit drug use. Her family history was unremarkable. On physical exam, the patient was severely anaemic. Her heart rate was 80/min and blood pressure 118/78.She never noticed any swelling or lump in the abdomen. Her abdomen was soft and non tender, and auscultation revealed normal bowel sounds. There was E/o intra abdominal firm palpable lump in left hypochondrium extending up to left iliac region (size -15cm x 10cm x 3 cm ), margins well defined , smooth surface with upper border not palpable, mobile with respiration. Clinically diagnosis of splenomegaly was done. The rest of her exam was unremarkable. Laboratory evaluation revealed pancytopenia -HB being 4.8 with hematocrit of 21.7% (38.4-51.7 gm/dL), mean corpuscular volume (MCV) of 86 (80-97 fl) with WBC count 3400/cu mm and platelets being 96000/cu mm. Other lab investigations including the remainder of liver enzymes, basic chemistries, and a thyroid panel were all within normal limits. Iron studies and a plasma iron 21 lg/dL (34–175 lg/dL), total iron binding capacity 207

lg/dL (250–400 lg/dL), transferrin saturation of 10% (15–50%). Indirect Coomb's test was negative.Her urine analysis and stool guiaic were negative for blood.Patient was given 4 units of PCV to built up his HB upto10 for surgery.

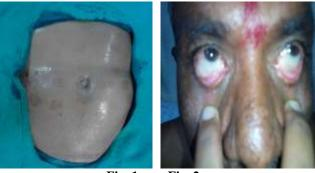

Fig. 1 : Fig. 2

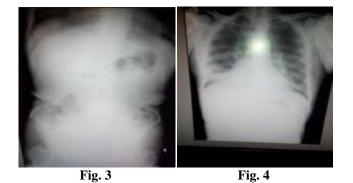

Her X ray abdomen erect and chest was normal (Fig. 3 & 4).USG abdomen and pelvis suggested E/o massive splenomegaly. No evidence of free fluid or obvious lymphadenopathy. CECT abdomen and pelvis reported demonstrated a splenic lesion measuring 20cm\*15 cm (Fig. 6 & 7). This exerted a mass effect on the tail of the pancreas and the splenic hilar vessels. The splenic lesion was not amenable to percutaneous biopsy,making it difficult to differentiate between a benign and malignant process.

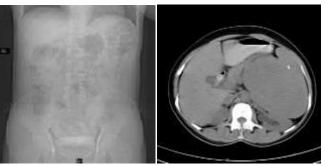

Fig. 5

Fig. 6

Shrirang Yadwadkaret al.; Sch J Med Case Rep2014; 2(7):427-431.

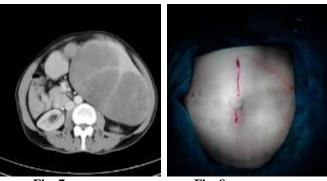

Fig. 7

Fig. 8

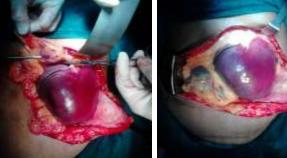

Fig. 9

**Fig. 10** 

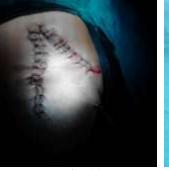

Fig. 11

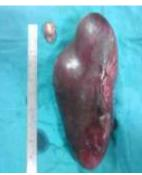

Fig. 12

Given the risk of lymphoma, which often is treated non surgically, a bone marrow biopsy was performed. Staining of her bone marrow aspirate revealed iron present in the normo cellular sample, also present was a para trabecular lymphoid aggregate suggestive, but not diagnostic, of splenic lymphoma. Therefore, it was decided to perform a splenectomy for diagnostic and possibly therapeutic purpose. Exploratory laparotomy was done with cheveron incision extending left subcoastal margins. Intraoperatively, the spleen was found to be markedly enlarged with the lower pole reaching below the umbilicus. There were thickened lateral attachments with dense adhesions to the splenic flexure of the colon and the tail of the pancreas. Mobilization of the spleen required extensive lysis of all attachments with care being taken to avoid damage to the tail of the pancreas. There was evidence 1 spleninculi of size about 3cm \*2cm\*1cm at greater sac

which was excised .There was minimal blood loss during the procedure. The specimen weighed 1700 gms. The spleen measured 25cm \* 15 cm\*10 cm.Post operative course was uneventful. Liquids and Oral feedings started on 2rd day. Sutures were removed on 10<sup>th</sup> day and patient discharged. Histopathology of the resected specimen showed splenic parenchyma, which was significantly replaced by a lobulated proliferation of vascular structures. These structures were separated from the parenchyma by dense fibrosis. The proliferation was composed of ill defined vascular channels admixed with stromal cells, extravasated red cells, fibrin, and significant hemosiderin deposition. Finally diagnosis of splenic hemangioma was made. Histopathology of mass at greater sac was consistent with Splenunculi. Follow-up 5 weeks later revealed normalization of her labs with a hemoglobin of 12.4 g/dL (11.7-15.5 g/dL), hematocrit 43.3% (35-45%),

and an MCV of 88fL (80–100 fL). Post operative iron studies also normalized with a plasma iron of 90 lg/dL (35–175 lg/dL), total iron binding capacity 344 lg/dL(250–400 lg/dL), and transferrin saturation of 26%(15–50%).She remains symptom free with normal haemoglobin after 6 months of follow up.

#### DISCUSSION

Splenic hemangioma was first described by Virchow in 1863 [1]. Etiology of splenic hemangiomas is unknown. It has been suggested that they represent a congenital nevus that may or may not enlarge to become symptomatic [3, 5]. Most are found in patients in their third to sixth decades of life, although some pediatric literatures have been reported[6, 7].

Bostick surveyed 16 patients with splenic hemangiomas and a palpable abdominal mass and found that 62% had pain, 12% had anemia, 12% had 18% had ascites, and weight loss [5]. Thrombocytopenia has also been described [8]. Generalized splenomegaly mav he present, hypersplenism is most common association. Splenic hemangioma may occur as part of generalized angiomatosis, as seen in Klippel-Trenaunay syndrome [9, 10]. There was no clinical or laboratory evidence associating either syndrome to our case.

There are some reports in the literature that describe the synchronous presence of liver and spleen hemangioma [11]. The presence of central hematomas in the giant hemangioma are prone for possible rupture. Serious complications of hemangiomas include rupture and malignant transformation. Spontaneous rupture of a giant hepatic hemangioma (diameter >4 cm) with hemoperitoneum occurs very rarely. Willcox et al. report a spontaneous rupture incidence of 25% [1]. It is reported that malignant transformation occur more frequently with large or multiple hemangiomas and most surgeons to favor splenectomy [1,12].

Sonography is known as a useful examination tool of soft tissue masses, including thosethat are suspected to be hemangiomas or vascularmalformations [13]. TheDoppler examination is crucial to distinguishlow- and high-flow vascular malformations [14]. As reported by Chatzoulis *et al.* [15] CT and MRI failed to achieve appreciable sensitivity and specificity to define the origin of the giant splenic hemangioma. Velkova and Neveda [16] report a combined sensitivity of 61.3% for ultrasound and CT scan in the recognition of liver and spleen hemangiomas.

The treatment of splenic hemangiomas usually involves splenectomy [17].Folkman demonstrated that hemangiomas secrete angiogenic agents (such as B-FGF)that can be detected in the urine, and are reduced with anti angiogenic therapy [18]. Other drugs successfully used have been the COX-2 inhibitors and Thalidomide [18, 19].

## CONCLUSION

Primary tumors of the spleen are rare and with the exception of malignant lymphoma are seldom considered in the differential diagnosis of splenomegaly. Primary splenic hemangioma attending a large size requires definitive treatment. Other medical modalities like steroids, thalidomide or arterial embolisation is not that effective in case of massive splenomegaly due to large splenic hemangioma. Splenectomy is treatment of choice. Splenunculi can be an incidental finding and complete excision is of utmost importance.

## REFERENCES

- 1. Willcox TM, Speer RW, Schlinkert RT, Sarr MG; Hemangioma of the spleen: presentation, diagnosis, and management. J Gastrointest Surg., 2000; 4(6): 611-637.
- 2. Panuel M, Ternier F, Michael G; Splenic hemangioma: Report of 3 pediatric cases with pathologic correlation. Pediatr Radiol., 1992; 22(3): 213–216.
- 3. Husni EA; The clinical course of splenic hemangioma with emphasis on spontaneous rupture. Arch Surg., 1961; 83: 681–688.
- 4. Wick MR, Scheithaur BW, Smith SL, Beart RW Jr.; Primary non-lymphoreticular malignant neoplasms of the spleen. Am J Surg Pathol., 1982; 6(3): 229–242.
- 5. Bostick W; Primary splenic neoplasms. Am J Pathol., 1945; 21(6):1143–1159.
- Yoshizawa J, Mizuno R, Yoshida T, Kanai M, Kurobe M, Yamazaki Y; Spontaneous rupture of splenic hamartoma: a case report. J Pediatr Surg., 1999;34(3): 498–499.
- 7. Sencer S, Coulter-Knoff A, Day D, Foker J, Thompson T, Burke B; Splenic hemangioma with thrombocytopenia in a newborn. Pediatrics, 1987;79(6):960–966.
- Benjamin BI, Mohler DN, Sandusky WR; Hemangioma of the spleen. Arch Intern Med., 1965; 115:280–284.
- 9. Garvin DF, King FM; Cysts and nonlymphomatous tumors of the spleen. Pathol Annu., 1981; 16(pt 1):61-80.
- 10. Ramani M1, Reinhold C, Semelka RC, Siegelman ES, Liang L, Ascher SM*et al.*; Splenic hemangiomas and hamartomas: MR imaging characteristics of 28 lesions. Radiology, 1997; 202(1):166-172.
- Tarazov PG, Polysalov VN, Ryzhkov VK; Hemangiomatosis of the liver and spleen: successful treatment with embolization and splenectomy. AJR Am J Roentgenol., 1990;155(6):1235–1236.

- 12. Licht M, Goffner L, Yung E, Hon M, Katz DS; Giant splenic hemangioma: confirmation of diagnosis with labeled erythrocyte scintigraphy. Clin Nucl Med., 1999;24(10):781.
- 13. Abbot RM, Levy AD, Aguilera NS, Gorospe L, Thompson WM; From the archives of the AFIP: primary vascular neoplasms of the spleen: radiologic-pathologic correlation. Radiographics, 2004; 24(4): 1137-1163.
- 14. Dubois J, Patriquin HB, Garel L, Powell J, Filiatrault D, David M *et al.*; Soft-tissue hemangiomas in infants and children: diagnosis using Doppler sonography. Am J Roentgenol., 1998; 171(1): 247-252.
- 15. Chatzoulis G, Kaltsas A, Dallacopoulos S, Sallam O, Maria K, Chatzoulis K*et al.*; Coexistence of a giant splenic hemangioma and multiple hepatic hemangiomas and the potential association with the use of oral contraceptives: a case report. J Med Case Rep., 2008; 2: 147.
- Velkova K, Nedeva A; Our experience in the diagnostics of liver and spleen hemangiomas. Folia Med., 1997; 39(1): 85-91.
- 17. Islam S, Newman EA, Strouse PJ, Geiger JD; Antiangiogenic therapy for a large splenic hemangioma. Pediatric Surgery International, 2005; 21(12): 1007-1010.
- Folkman J; Angiogenesis inhibitors: a new class of drugs. Cancer Biol Ther., 2003; 2(4 Suppl 1):S127–S133.
- Chang E1, Boyd A, Nelson CC, Crowley D, Law T, Keough KM *et al.*; Successful treatment of infantile hemangiomas with interferon-alpha-2b. J Pediatr Hematol Oncol., 1997; 19(3):237–244.