Scholars Journal of Medical Case Reports

Sch J Med Case Rep 2014; 2(8):536-538

©Scholars Academic and Scientific Publishers (SAS Publishers)
(An International Publisher for Academic and Scientific Resources)

www.saspublishers.com

ISSN 2347-6559 (Online) ISSN 2347-9507 (Print)

DOI: 10.36347/sjmcr.2014.v02i08.011

Violation of the Right to Healthcare: A Case Report of Congenital Brain Tumor Mismanagement in Mali

Théra JP*1, Soumah M2, Théra N3, Sow ML4

¹Maître Assistant à la Faculté de Médecine, Ophtalmologiste, Médecin Légiste, Centre de Santé de Référence de la commune IV du district de Bamako, BP : 1560, Bamako, Mali

²Médecin Légiste, Maitre-Assistant, Faculté de Médecine de l'Université Cheikh Anta Diop de Dakar, Sénégal ³Juge d'instruction au Tribunal de Grande Instance de Niono, Mali

⁴Professeur Titulaire, Département de Médecine Légale /Médecine du travail, Faculté de Médecine de l'Université Cheikh Anta Diop de Dakar

*Corresponding Author:

Name: Dr. Japhet Pobanou Thera Email: therajaphet@yahoo.fr

Abstract: Every human being has the right to receive the healthcare his condition may require. Congenital brain tumors are rare and their prognosis is poor. In spite of their poor prognosis, patients suffering from these tumors deserve to be treated even swiftly in order to optimize their chance to recover.

Keywords: Violation, rights to healthcare, congenital, brain tumors.

INTRODUCTION

Congenital brain tumors are rare, accounting for 0.5% to 4% of all pediatric brain tumors [1]. They are usually fatal [2]. Central nervous system neoplasms cause 5-20% of deaths in the fetal and neonatal period [3]. Tumors that present within 2 months after birth are considered congenital by Arnstein [4].

Here we present a case of mismanagement of angiosarcoma. Because of delay in surgery, the patien had expired after 3 weeks.

CASE REPORT

A full term three day-old female neonate admitted with proptosis. There was no pathologic

family history of similar complaint. The perinatal course was normal. The mother was a 33-year-old woman, gravida 5 para 5 with a normal vaginal delivery. On examination, the child had a unilateral proptosis of the left eye (Fig. 1). The proptosis was axial, non reducible and was accompanied by a huge chemosis hiding partially the eyeball. The computed tomography (CT scan) showed a hemispheric tumor extended to the orbital cavity (Fig. 2). The Radiologist concluded to an angiosarcoma. We referred the patient to a Neurosurgeon in order to undertake a rapid surgical procedure. Unfortunately, there was a delay, and the patient finally expired after three weeks.

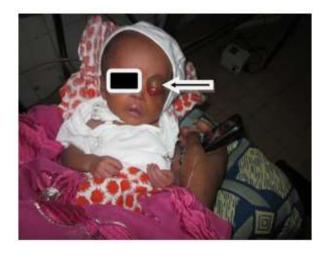

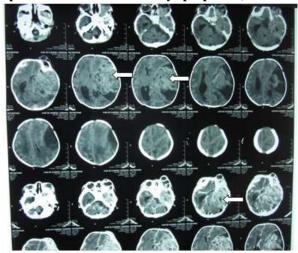

Fig. 1: Photograph of the neonate with left eye proptosis (see arrow) three days after birth

Fig. 2: CT scan displaying a huge brain tumor (see arrows)

DISCUSSION

Congenital tumors are sub-classified into three categories [5]

- Definitely congenital tumors- presenting or producing symptoms at birth;
- Probably congenital within the first week of life:
- Possibly congenital within the first months of life

Sober *et al.* had stated that true congenital tumors are those diagnosed on delivery and in the first 2 weeks of life [6]. In our case, the tumor was a true congenital one. Indeed, after the delivery, the neonate presented a proptosis noticed by the gynecologist and was referred to our office two days later. Once the tumor was diagnosed by means of CT- scan, the patient was sent to a neurosurgian who delayed the surgical procedure until the death occurred. The true nature of the tumor remained unknown because we did not have any chance to perform a biopsy for histopathological analysis.

The most common congenital brain tumor is teratoma that represents 26.6 to 48% [7, 8]. It is followed by astrocytoma, medulloblastoma and choroid plexus papilloma [9]. Congenital brain tumors of vascular origin, such as hemangiopericytoma are occasionally observed [6].

The follow up of the pregnancy was done by a gynecologist .Three ultrasonography scan were performed during the pregnancy; however, the tumor was not dignosed despite its large size.

The ultrasonography can reveal a brain tumor in the fetus in the 3rd trimester of pregnancy, if the tumor has grown to a large size [10]. Though congenital brain tumors are highly lethal, something was to be

done for this neonate at least a palliative treatment. Large tumor size and rich vascularization often make radical resection of the tumor impossible. Localization associated with involvement of deep brain structures increases the postoperative complications rate, including the risk of intraoperative mortality [11]. Whatsoever the prognosis may be, every patient deserves to have a treatment ever curative or palliative. According to the Article 1383 of French civil law "Everyone is liable for the damage he causes not only by his intentional act, but also by his negligent conduct or by his imprudence" [12].

The management of this case by the Neurosurgeon can be qualified as "negligence" because he kept on postponing the operation until the death of the neonate. Caring for children and young people brings additional responsibilities for doctors.

Good medical practice involves placing the interests and wellbeing of the child or young person first [13].

CONCLUSION

Congenital brain tumors are uncommon and their prognosis is poor. Once the diagnosis is made either antenatally or after birth, an appropriate management is to be undertaken in order to respect the rights to healthcare every human being is entitled to have. Any negligence in providing the healthcare for these fragile neonates must end up with a lawsuit.

REFERENCES

- 1. Manoranjan B, Provias JP; Congenital brain tumors: diagnostic pitfalls and therapeutic interventions. J child Neurol., 2011; 26(5): 599-614.
- 2. Kasliwal MK, Gupta DK, Mahapatra AK, Sharma MC; Congenital glioblastoma

537

Available Online: http://saspjournals.com/sjmcr

- multiforme: A case report and review of literature. J Pediatr Neurosci., 2007; 2(2): 69-71.
- 3. Isaacs H; Perinatal brain tumors: A review of 250 Cases (part I). Pediatr Neurol., 2002; 27(5): 249-261.
- 4. Farideh N; Seyyed SK, Shahin BA; Congenital brain tumor, a series of seven patients. Iran J Pediatr., 2007; 17(2): 147-156
- 5. Wakai S, Arai T, Nagai M; Congenital brain tumors. Surg Neurol., 1984; 21(6): 597-609.
- 6. Sobel G, Halász J, Bogdányi K, Szabó I, Borka K, Molnár P *et al.*; Prenatal diagnosis of a giant congenital primary cerebral hemangiopericytoma. Path Oncol., 2006; 12(1): 46–49.
- 7. Buetow PC, Smirniotopoulos JG, Done S; Congenital brain tumors: a review of 45 cases. AJR Am J Roentgenol., 1990;155(3): 587–593.
- 8. Isaacs H Jr.; II. Perinatal brain tumors: A review of 250 cases I. Pediatr Neurol., 2002; 27(5): 333-342.
- 9. Erman T, Göçer IA, Erdoğan S, Güneş Y, Tuna M, Zorludemir S; Congenital intracranial immature teratoma of the lateral ventrical: a case report and review of the literature. Neurol Res., 2005; 27(1): 53-56.
- 10. Invald D, Kempley S, Hird M; Congenital primitive neuroectodermal tumor presenting as obstructed labour. Arch Dis Child Fetal Neonatal Ed., 1998; 78(3): 222–224.
- 11. Carstensen H, Juhler M, Bogeskov L; A report of nine newborns with congenital brain tumours. Childs Nerv Syst., 2006; 22(11):1427–1431.
- 12. Code civil français. Available from http://www.legifrance.gouv.fr/content/downloa d/1950/13681/version/3/ file/Code_22.pdf
- 13. Good Medical Practice: A code of conduct for doctors in Australia. Available from http://www.health.nt.gov.au/library/scripts/obj ectifymedia.aspx?file=pdf/39/02.pdf