Scholars Journal of Medical Case Reports

Sch J Med Case Rep 2014; 2(8):552-553 ©Scholars Academic and Scientific Publishers (SAS Publishers) (An International Publisher for Academic and Scientific Resources) www.saspublishers.com ISSN 2347-6559 (Online) ISSN 2347-9507 (Print)

DOI: 10.36347/sjmcr.2014.v02i08.016

Bilateral Knee Pigmented Villonodular Synovitis: An Uncommon Case Report

Sapna Goel¹, Mahak Sharma², Shilpa Bairwa², Pooja Kanwat²

¹Senior Resident, Department of Pathology, BPS Govt Medical College, Khanpur Kalan, Sonepat, Haryana, India ²Resident, Department of Pathology, SMS Medical College, Jaipur, Rajasthan, India

*Corresponding Author:

Name: Dr. Sapna Goel

Email: dr.sapna02@rediffmail.com

Abstract: Pigmented villonodular synovitis (PVNS) is a joint disease characterized by inflammation and overgrowth of the joint lining, usually affecting the hip or knee. It can also occur in the shoulder, ankle, elbow, hand or foot. A 45 year old female presented with bilateral swelling in both popliteal fossa. USG knee was suggestive of organized popliteal cyst??Hematoma. MRI left knee was suggestive of PVNS with evidence of calcification. MRI right knee showed diffuse thickening in synovium. FNAC was suggestive of Giant cell tumor of tendon sheath. A diagnosis of pigmented villonodular synovitis was made based on imaging findings and FNAC and was further confirmed by histopathological examination. PVNS is usually monoarticular. The case is presented because of unusual involvement of bilateral knee joints.

Keywords: Knee joint, Pigmented villonodular synovitis, Synovium

INTRODUCTION

Pigmented villonodular synovitis (PVNS) is an uncommon disease that affects the internal lining membrane of the body's moving joints. PVNS most commonly affects large joints, with knee being the most frequent site. Generally it is either localized or widespread, both of which are characterized by overgrowth of the joint's lining tissue (synovium). The cause of PVNS is unknown. It is generally more common in men than women [1].

CASE REPORT

A 45 year old female presented with swelling in bilateral popliteal fossa and was associated with difficulty in squatting and pain. Swelling was gradually increasing in size. USG knee was suggestive of organized popliteal cyst?? hematoma. MRI left knee was suggestive of PVNS with evidence of calcification. MRI right knee showed diffuse thickening in synovium. FNAC was suggestive of Giant cell tumor of tendon sheath. A diagnosis of pigmented villonodular synovitis was made based on imaging findings and FNAC and further confirmed histopathological was by examination.

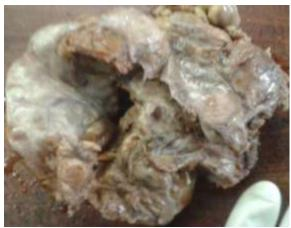

Fig. 1: Gross photograph of specimen

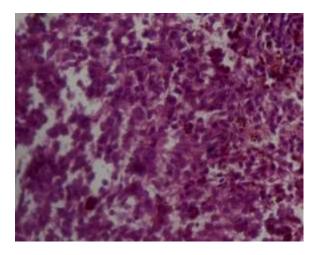

Fig. 2: Microphotograph of PVNS left knee

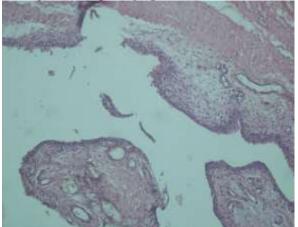

Fig. 3: Microphotograph of PVNS Right knee

DISCUSSION

PVNS is a benign proliferative disorder of the synovium of unknown etiology [2]. It was first reported in 1941 that can affect bursae, tendon sheaths and joints [3, 4]. It typically occurs in adults in their third or fourth decade of life, with a male-to-female ratio of 1.9 to 1.3, usually with monoarticular involvement. The most frequently affected site is the knee joint, followed by the fingers, feet, ankles, hips, wrists and shoulders in a decreasing order of frequency [5, 6]. Histologically it has multinucleated giant cells with characteristic pigmentation due to intra and extra cellular hemosiderin perhaps due to its tendency to bleed [1].

CONCLUSION

PVNS is usually monoarticular. The case is presented because of unusual involvement of bilateral knee joints.

REFERENCES

- 1. Frassica FJ, Bhimani MA, McCarthy EF, Wenz J: Pigmented villonodular synovitis of hip and knee. Johns Hopkins University School of Medicine, Baltimore, Maryland. Am Fam Physician. 1999;60:1404-1410.
- Dorwart RH, Genant HK, Johnston WH, Morris JM: Pigmented villonodular synovitis of synovial joints: clinical, pathologic and radiologic feature. AJR American J Roentgenol 1984;143:877-885.
- 3. Jaffe HL, Lichtenstein L, Sutro CJ: Pigmented villonodular synovitis, bursitis, and tenosynovitis. Arch Pathol 1941;31:731-65.
- 4. Goldman AB, Dicarlo EF: Pigmented villonodular synovitis: diagnosis and differential diagnosis. Radiol Clin North Am 1988;26:1327-47.
- **5.** Myers BW, Masi AT. Pigmented villonodular synovitis and tenosynovitis: a clinical epidemiologic study of 166 cases and literature review. Medicine. 1980;19:223–238.
- 6. Granowitz SP, O'Antorio J, Mankin H. The pathogenesis and long term end results of pigmented villonodular synovitis. Clin Orthop Relat Res. 1976;114:335–351.