Scholars Journal of Medical Case Reports

Sch J Med Case Rep 2015; 3(2):166-167 ©Scholars Academic and Scientific Publishers (SAS Publishers) (An International Publisher for Academic and Scientific Resources) www.saspublishers.com

DOI: 10.36347/sjmcr.2015.v03i02.033

Medical Malpractice and Bilateral Orbital Rhabdomiosarcoma

Théra JP^{1*}, Théra F², Diassana M³, Soumah M⁴, Botti K⁵, Etté H⁶, Sow ML⁷

¹Maitre-Assistant de Médecine Légale à la Faculté de Médecine, Bamako, Mali

²Professeur de Droit à la Faculté des Scciences Juridiques et Politiques, Conseiller à la Cour D'appel de Bamako, Mali ³Substitut du Procureur, près le Tribunal de Grande Instance de Kayes, Mali

⁴Professeur agrégé de Médecine Légale, Faculté de Médecine de l'Université Cheikh Anta Diop de Dakar, Sénégal ⁵Professeur agrégé de Médecine Légale, Département de Médecine du Travail, Médecine Légale et Toxicologie. UFR

Sciences Médicales-Université Félix Houphouët-Boigny d'Abidjan Cocody, Côte d'Ivoire

⁶Professeur Titulaire, Département de Médecine du Travail, Médecine Légale et Toxicologie. UFR Sciences Médicales-Université Félix Houphouët-Boigny d'Abidjan Cocody, Côte d'Ivoire

⁷Professeur Titulaire, Département de Médecine Légale /Médecine du travail, Faculté de Médecine de l'Université Cheikh Anta Diop de Dakar

*Corresponding Author:

Name: Dr. Japhet Pobanou Thera Email: <u>therajaphet@yahoo.fr</u>

Abstract: Orbital rhabdomyosarcoma is a malignant tumor involving the soft tissues particularly the muscles. Without a rapid diagnosis and treatment the prognosis may be compromised. Computerized tomography (CT) and magnetic resonance imaging (MRI) are the reference investigation techniques. Any qualified Radiologist and even ophthalmologist should be able to diagnose it. Any failure to diagnose this tumor is a breach of the patient fundamental rights. **Keywords:** malpractice, orbital, rhabdomiosarcoma.

INTRODUCTION

Rhabdomyosarcoma (RMS) is a rare childhood cancer with estimated 250-350 new cases per year. The major anatomic site for RMS is head and neck region, particularly, the orbit. Primary Orbital RMS is mainly a disease of young children. 90% of it occurs before the age of 16 years old with a mean age of onset of 5-7 years old [1].

The reference investigation techniques are computerized tomography and magnetic resonance imaging [2]. Biopsy for histopathologic evaluation is required for the ultimate diagnosis of RMS. CT or MRI imaging studies are helpful for guiding appropriate surgical planning for incisional or excisional biopsy of the orbital tumor [3]. Malpractice infringes the rights of patient to care and may involve the practitioner legal liability.

Malpractice liability affects all medical practitioners. Several studies have identified specific specialties that are at "high-risk" for litigation that include Emergency Medicine, General Surgery, Orthopedic Surgery, Neurosurgery, Obstetrics/Gynecology, and Radiology [4].

CASE REPORT

A 7- year- old boy admitted in the department of pediatric ophthalmology for bilateral proptosis. The child was under steroid tablets prescribed by his ophthalmologist with the diagnosis of inflammatory pseudo tumor. The proptosis was not causing any pain and the child had no pathologic history. According to his mother, the onset of the proptosis occurred one month before and rapidly expanded despite the treatment. The visual acuity was 6/6 in both eyes. The eyelid motility was restricted by the tumor. Besides, the rest of the examination was normal. A computed tomography (CT) scan revealed a well defined area of delimited enhanced soft tissue mass involving both lateral rectus muscles without intra-cerebral extension.

DISCUSSION

Orbital RMS most commonly appears as a well-circumscribed, albeit irregular, solitary superior or superonasal mass that enhances with contrast on CT. The tumor is non-calcified, most frequently appears isointense to the extraocular muscles and is separate from them. In advanced cases, bony erosion or invasion into the surrounding paranasal sinuses or nasopharynx may be seen [5].

The treatment of orbital RMS is typically done by combination of surgery, irradiation, and chemotherapy [6, 7]. If the diagnosis is overlooked by the medical practitioner, the prognosis is fatal. In case of medical malpractice, the health practitioner can face legal proceedings.

An American survey of physicians reported that 5% of respondents had faced a malpractice claim during the previous year [8].

Medicine is a noble profession, but increasing trends of complaints and lawsuits against doctors have resulted in growing anxiety both within the medical profession and in the community [9].

For doctors, facing a malpractice claim can have serious implications. One clinical implication is the subsequent practice of defensive medicine (medical practice based on fear of litigation rather than patients' best interests), that can result in increased diagnostic testing, increased referral rates, prescription of unnecessary medication and avoiding treating certain conditions or performing certain procedures [10].

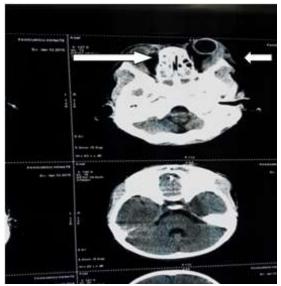

Fig. 1: CT scan revealed a well defined area of delimited enhanced soft tissue mass involving both lateral rectus muscles without intra-cerebral extension

CONCLUSION

Medical malpractice is relatively frequent world while. Though it is not totally avoidable, care should be taken by Doctors to minimize its occurrence lest they can face lawsuit.

REFERENCES

 Wharam M, Beltangady M, Hays D, Heyn R, Ragab A, Soule E et al.; Localized orbital rhabdomyosarcoma. An interim report of the Intergroup Rhabdomyosarcoma Study Committee. Ophthalmology, 1987; 94(3): 251-254.

- 2. Hajji I, Jellab B, Benhaddou R, Baki S; An unusual localization of rhabdomyosarcoma: about a case report. Bull. Soc. belge Ophtalmol. 2012; 319: 23-28.
- 3. Sutow WW, Lindberg RD, Gehan EA, Ragab AH, Raney RB Jr, Ruymann F *et al.*; Three-year relapse-free survival rates in childhood rhabdomyosarcoma of the head and neck: report from the intergroup rhabdomyosarcoma study. Cancer, 1982; 49(11): 2217-2221.
- Studdert DM, Mello MM, Sage WM, DesRoches CM, Peugh J; Defensive medicine among high-risk specialist physicians in a volatile malpractice environment. JAMA, 2005; 293(21): 2609–2617.
- 5. Sohaib SA, Moseley I, Wright JE; Orbital rhabdomyosarcoma-the radiological characteristics. Clin Radiol., 1998; 53(5): 357-362.
- Lanzkowsky P; Rhabdomyosarcoma and other soft tissue sarcomas. In Manual of Pediatric Hematology and Oncology. 3rd edition, Academic Press, New York, 2000: 527-553.
- Lawrence Jr W, Hays DM; Surgical lessons from the intergroup rhabdomyosarcoma study. Natl Cancer Inst Monogr, 1981; 56: 159-163.
- 8. Mello MM, Studdert DM, DesRoches CM, Peugh J, Zapert K, Brennan TA *et al.*; Effects of a malpractice crisis on specialist supply and patient access to care. Ann Surg, 2005; 242(5): 621–628.
- Rai JJ, Acharya RV, Dave D; Knowledge and Awareness among interns and residents about medical law and negligence in a. JDMS, 2013; 3(4): 32-38.
- Wallace E, Lowry J, Smith SM, Fahey T; The epidemiology of malpractice claims in primary care: A systematic review. BMJ Open, 2013; 3: e002929.