Scholars Journal of Medical Case Reports

Sch J Med Case Rep 2015; 3(2):177-179 ©Scholars Academic and Scientific Publishers (SAS Publishers) (An International Publisher for Academic and Scientific Resources) www.saspublishers.com ISSN 2347-6559 (Online) ISSN 2347-9507 (Print)

DOI: 10.36347/sjmcr.2015.v03i02.036

The Use of Sugammadex in an Infant with Larsen Syndrome

Onur Koyuncu¹, Cagla Akkurt¹, Mustafa Ugur², Atilla Yılmaz³, Selim Turhanoglu¹ ¹ Department of Anesthesiology and Reanimation, Mustafa Kemal University Medicine Faculty, Hatay, Turkey ² Department of General Surgery, Mustafa Kemal University Medicine Faculty, Hatay, Turkey ³ Department of Neurosurgery, Mustafa Kemal University Medicine Faculty, Hatay, Turkey

*Corresponding Author: Name: Onur Koyuncu Email: onurko@vahoo.com

Abstract: We describe the case of a 2.5 kg weighing infant with Larsen syndrome that we used sugammadex for reversal of deep neuromuscular blockade. Sugammadex was superior to classical reversal agent neostigmine because of the effect on deep neuromuscular blockade and less side effects. Our patient had cervical instability, small for age and also entubation difficulty with facial anomaly. We discussed the use of sugammadex in Larsen syndrome infant. We wanted to have a safer extubation period and administered sugammadex for reversal of deep neuromuscular blockade. This case has an importance about the first time use of sugammadex such a small infant with Larsen syndrome. **Keywords:** Sugammadex, Larsen syndrome, İnfant.

INTRODUCTION

Dr. Loren J. Larsen first wrote his description about Larsen syndrome in 1950: multiple congenital dislocations associated with characteristic facial, hand and feet anomalies [1]. It is a complicated syndrome because of the issues relating to respiratory, musculoskeletal, cardiac and central nervous systems [2]]. We would like to present a case report of using sugammadex succesfully in a difficult entubation Larsen syndrome infant weighing 2.5 kg. The complications during anesthesia with this syndrome can interesting, especially pediatric be for anaesthesiologists.

CASE REPORT

A 3-month-old child weighing 2.5 kg was listed for elective bilateral knee dislocations. Her physical examination showed a small for age 3-monthold child. Her facial appearance was prominent for flat face, widely spaced eyes, depressed nasal bridge and prominent forehead. Airway evaluation indicated Mallampati class 4 airway. She was afebrile, heart rate 160/min, blood pressure 60/30 mmHg, and respiratory rate of 27/min and oxygen saturation 95%. Pulmonary examination revealed a barrel shaped chest with flared ribs. Neurological examination showed generalized hypotonia with poor crying voice. Pediatric cardiology department examined her and echocardiography report was secundum atrial septal defect.

The patient was premedicated with 0.03 mg midazolam intravenously and placed on an operating table with a heater under cover. Anesthesia was induced

with sevoflurane by mask because of easy toleration and less myocardial depression when compared with the other inhalational anesthetic agents [3, 4]. After standard monitorization, anesthesia was induced and maintained with nitrous oxide (50%), oxygen (50%),8% sevoflurane and maintained with %2.5 with the same inhalational agent. At the same time with induction, intravenous access was obtained. We took special precautions for positioning of the big head when compared with the body. Mask ventilation was not convenient in spite of airway device, so we had to administer 0.8 mg/kg rocuronium intravenously. 90 Seconds after the induction of muscle relaxant, we performed the first attempt at direct laringoscopy with a Miller size 0 blade. In the second attempt after the aspiration of blood, we intubated with a 3 mm tracheal tube without cuff. Intubation was really difficult and we could only see the tip of the epiglot. The view was proper with score 3 according to the Cormack Lehane scoring system. Oxygen saturation was 84% simultaneously. If this technique was proved unsuccessful, the backup plan was to perform video laryngoscopy. After intubation we gave our attention to the distended stomach of the child because of the mask ventilation. We administered 2 mg methylprednisolone intravenously because of edema, possibility of the vocal cords with the difficult intubation. We aspired the air in stomach with a nasogastric tube. Operation lasted nearly 90 minutes. Because of the difficult entubation and ventilation, a discussion took place about the potential role of sugammadex and the patient's age. We read with interest the report of Buchanan et al. [5] who reported sugammadex used successfully in a 7-monthold infant. We decided to administer 4 mg/kg sugammadex intravenously in the first instance, with the option to increase the dose if required. We administered 10 miligram of sugammadex intravenously, with rapid return of airway tone and

strong respiratory effort. Approximately 1,5 minute after administration of the drug, 3-month-old infant with Larsen syndrome was able to breathe adequately without airway adjuncts.

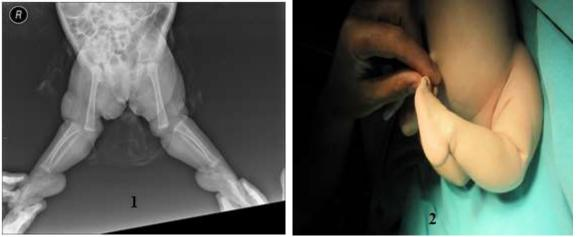

Fig. 1 and 2: The photos of 3-month-old child is taken by Onur Koyuncu in ortopedics operation room

DISCUSSION

Larsen syndrome is a rare congenital defect in collagen formation that occurs in 1 in 100000 births, with equal gender incidence. This syndrome inherited in either autosomal dominant or autosomal recessive patterns and alsopresent as sporadic cases [6, 7]. Generally it is characterized by joint dislocations (hip, knee, elbow), club foot, dwarfism, unusual face with flat faces, frontalbossing, depressed nasal bridge, widely spaced eyes and prominent forehead. Major respiratory malformations are tracheomalacia and bronchomalacia [6]. This syndrome includes spine anomalies like vertebral malformation in the form of failure of segmentation of vertebra and hypoplasia of cervical vertebra. Progressive kyphoscoliosis and cervical spine instability can be seen related to these deformities. Skeletal deformities like dislocations of multiple major joints and hand and feet abnormalities have been described in this syndrome. All these malformations may cause difficult ventilation and entubation situations [8].

Dysmaturity of collagen fibres and striking deficiency of dense mature collagen bundles may be the cause of cardiovascular anomalies like aortic dilatation, atrial septal defect, ventricular septal defect, patent ductus arteriosus, and mitral valve prolapsus. These cardiac defects necessiate a thorough clinical cardiac evaluation and an ECG. Prior history of cardiac defects or presence of a murmur requires cardiology consultation [9].

Sensitivity to non-depolarizing muscle relaxants is higher in infants than adults [10]. We preffered 0.8 mg/kg rocuronium for rapid muscle

relaxation. We had an advantage that the effect of neuromuscular blocker in children is shorter than in adults [11]. Sugammadex is a new reversal agent that encapsulates specifically rocuronium molecules into its cavity and this formation is excreted via kidneys [12]. European registration authorities (EMEA) accepted sugammadex in July 2008. Manufacturer recommended sugammadex that, for lack of safety data, should not be used in infants under 2 years of age [13]. But several studies have been reported until now. Buchanan et al. used sugammadex succesfully in a 7-month-old infant [5]. Our experience of using sugammadex was limited at that time to children above 2 years of age having received rocuronium, although we felt that the risks of airway edema, laryngo-tracheomalacia and also the side effects of anticholinesterases on heart justified its use in this case. Saricaoglu et al. reported a case of Larsen syndrome with cardiopulmonary resuscitation. They believed that the sudden hypotension and bradycardia in operation were cardiac complications of Larsen syndrome [14]. Meretoja et al. concluded that sugammadex does not affect heart rate or the corrected QT time, nor systolic or diastolic blood pressure [15]. When we compare the adverse effects of cholinesterase inhibitor neostigmine on heart, sugammadex was a better choice for reversal of muscle relaxation in Larsen syndrome infant.

A case report explained that after the extubations of Larsen syndrome children, a high incidence of croup due to airway edema and laryngo-tracheomalacia has been observed. We had non of these adverse effects after extubation [2].

CONCLUSION

In conclusion sugammadex is a safer choice for reversal of muscle relaxant in Larsen syndrome patients because it permits rapid recovery of respiratory effort and causes less side effects than neostigmine.

Learning points

- Larsen syndrome has issues pertinent to anesthesiology relating to the musculoskeletal, respiratory, cardiac and neurological systems.
- Sugammadex can be used effectively and safely in the infant age group.
- Sugammadex is good choice when the speed reverse of muscle relaxant needed.

REFERENCES

- 1. Larsen LJ, Schotstaedt ER, Bost FC. Multiple congenital dislocations associated with characteristic facial abnormality. J Pediatr. 1950;37(4):574–81.
- Malik P, Choudhry DK.; Larsen syndrome and its anaesthetic considerations. Paediatr Anaesth. 2002; 12(7): 632-636.
- Meretoja OA, Taivainen T, Raiha L, Korpela R, Wirtavuori K; Sevoflurane-nitrous oxide or halthane-nitrous oxide for pediatric bronchoscopy and gastroscopy. Br J Anaesth., 1996; 76(6): 767-777.
- 4. Holzman RS, Vander Velde ME, Kaus SJ, Body SC, Colan SD, Sullivan LJ *et al.*; Sevoflurane depresses myocardial contractility less than halothane during induction of anesthesia in children. Anesthesiology 1996; 85(6): 1260-1267.
- Buchanan CC , O'Donnell AM; Case report: sugammadex used to successfully reverse vecuronium-induced neuromuscular blockade in a 7-month-old infant. Paediatr Anaesth. 2011; 21(10):1077-1078.
- 6. Rock MJ, Green CG, Pauli RM,Peters ME; Tracheomalacia and bronchomalasia associated

with larsen syndrome. Pediatr Pulmonal., 1998; 5(1): 55-59.

- 7. Mostello D, Hoechstetter L, Bendon RW, Dignan PS, Oestreich AE, Siddiqi TA; Prenatal diagnosis of recurrent Larsen syndrome: further definition of a lethal variant. Prenatal Diag., 1991; 11(4): 215-225.
- Bowen JR, Ortega K, Ray S, MacEwen GD; Spinal deformities in Larsen syndrome. Clin Orthop., 1985; 197: 159-163.
- Sathy N, Krishamoorthy KM; Larsen syndrome with cardiac anomaly. Indian Pediatr., 1992; 29: 783-785.
- Fortier LP, Robitaille R, Donati F; Increased sensitivity to nondepolarizing neuromuscular blocking agents in young rat hemidiaphragms. Anesthesiology, 2001; 95(2): 478–484
- 11. Baykara N, Woelfel S, Fine GF, Solak M, Toker K, Brandom BW; Predicting recovery from deep neuromuscular block by rocuronium in children and adults. J Clin Anesth., 2002; 14(3): 214–217.
- Illman H, Antila H, Olkkola TK; Reversal of neuromuscular blockade by sugammadex does not affect EEG derived indices of depth of anesthesia. Journal of Clinical Monitoring and Computing, 2010; 24(5): 371-376.
- 13. Hemmerling TM, Zaouter C, Geldner G, Nauheimer D; Sugammadex- A short review and clinical recommendations fort he cardiac anesthesiologist. Annals of Cardiac Anaesthesia, 2010;13(3): 206-216.
- 14. Sarıcaoglu F, Dal D; Cardiac arrest in a patient with Larsen syndrome under sevoflurane anesthesia. Pediatric Anesthesia, 2004; 14(10): 889-892.
- 15. Meretoja OA; Neuromuscular block and current treatment strategies for its reversal in children. Pediatric Anesthesia, 2010; 20(7): 591-604.