Scholars Journal of Medical Case Reports

Sch J Med Case Rep 2015; 3(7):583-584 ©Scholars Academic and Scientific Publishers (SAS Publishers) (An International Publisher for Academic and Scientific Resources)

DOI: 10.36347/sjmcr.2015.v03i07.008

An Unexpected Diagnosis of Metastatic Mesothelioma of the Tunica Vaginalis in a Patient Presenting with a Hydrocoele: Case Report and Review of the Literature

Danny Rakesh Biju¹, Rachael Hutton¹, Samantha Sharkey², Tarik Amer^{1*}, Graham Hollins¹, Ross Clark¹ ¹Ayr Hospital, Urology Department, KA6 6DX, United Kingdom ²University of Glasgow, G12 8QQ, United Kingdom

*Corresponding author Tarik Amer Email: <u>tarik.amer@gmail.com</u>

Abstract: Mesothelioma of the tunica vaginalis is a rare cancer most often diagnosed intra-operatively. This case reports a 72 year old gentleman who presented with a hydrocele and was later diagnosed with mesothelioma of the tunica vaginalis. Unfortunately, the cancer in this case followed an aggressive course and there was evidence of pulmonary involvement on interval CT scans which was in keeping with metastatic disease. As clinical guidelines have not yet been suggested, the authors add this case to the literature and repeat previous recommendations of early radical inguinal orchidectomy and strict follow up.

Keywords: Mesothelioma of the tunica vaginalis, oncology, metastatic mesothelioma, hydrocoele.

INTRODUCTION

Mesothelioma of the tunica vaginalis is a rare but aggressive form of cancer which is managed byradical surgical resection [1]. Most studies report a median survival of 20-23 months. There are less than 230 cases reported in literature worldwide and only 80 of metastatic disease [2,3]. Owing to its non-specific presentation, wide age distribution and lack of tumour markers, most are diagnosed intraoperatively when performing procedures for benign conditions[1].We present the 81st such case; a 72 year old gentleman who presented with a hydrocoele which unfortunately followed a highly aggressive course and widely metastasised.

CASE REPORT

A 72 year-old was referred to urology clinic with a history of non-visible haematuria. Examination and ultrasound confirmed a right hydrocoele. As the hydrocoele was asymptomatic, conservative management was elected and he was discharged. Over the next four months hehad progressive right scrotal swelling with associated pain and was listed for a right hydrocoelectomy.

Intraoperatively, the scrotal sac was abnormal and thickened. A portion of the sac was excised and sent for histological examination. A malignant mesothelioma was diagnosed, confirmed by immunohistochemistry. CT Chest abdomen pelvis showed an indeterminate nodule along the posterior renal fascia on the right with no other evidence of metastatic disease. Subsequent PET scan was negative and he returned for a radical right inguinal orchidectomy. Histology showed a biphasic mesothelioma which was a circumferential tumour in the tunicawith invasion of the epididymis. In the distal spermatic cord, there were mesotheliallined small cysts with papillary proliferation and atypia suggesting the tunica vaginalis of the testis as the primary site.

A hemi-scrotectomy was performed with no evidence of further disease. Interval CT scan at 3 months showed a 4mm nodule in the right lung and unfortunately at 6 months there was evidence of progressive pulmonary lesions in keeping with metastatic disease. He has been referred to the oncology team for consideration of chemotherapy.

DISCUSSION

The tunica vaginalis comprises two layers of mesothelial cells. The majority of mesotheliomaarise in the pleura, but can also occur in the peritoneum, pericardium and tunica vaginalis[1].

Mesothelioma of the tunica vaginalis accounts for 0.2% to 5% of all cases, with fewer than230 cases reported in the literature[2]. The mean age of presentation is 60 years[1]. Asbestosexposure has been reported in 12.5 to 41% of cases[1], with trauma and longstanding hydrocoeles being cited as causal factors[5]. Macroscopically the tumour appears as multiple firm tan-to-white nodules, with 33% of patientspresenting with local invasion of adjacent structures. If one is fortunate enough to suspect the condition pre-operatively, the ultrasonographic appearances can mimic a hydrocele with additional paratesticular papillar excrescences[1]. Grossly, the appearance could easily be mistaken for a chronically inflamed and thickened sac wall as demonstrated in Fig-1.

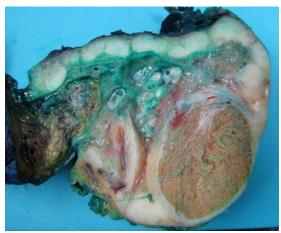

Fig. 1: Gross specimen illustrating unusual appearance of the mesothelioma of the tunica vaginalis

Once the diagnosis is established, radical orchidectomy is advocated[1, 3]. Staging should beperformed with CT and PET [1] with 15% of patients presenting with metastatic disease.Tumour recurrence is 53% at 2 years, with local recurrence ranging from

35.7% after simple hydrocoelectomy to 10.5% after a scrotal orchidetomy. Adjuvant radiotherapy and chemotherapy have not demonstrated improvement in remission rates [4, 5]. Median survival is less than 2 years with an overall mortality of 40%[1, 3].

CONCLUSION

In summary, this often fatal malignancy is as rare as it is difficult to diagnose. In this case thediagnosis came as a surprise, owing to an unusual hydrocoele sac being sent for histology. The lesson is that unusual appearances warrant histological examination as rare lesions do occur.

REFERENCES

- Boyum J, Wasserman N; Malignant mesothelioma of the tunica vaginalistesis. J Ultrasound Med, 2008; 27: 1249-1255
- Rajan V, Nandhakumar R, Shanmugasundaram S, Ravi R, Natarajan S, Mohan G, *et al.*; Paratesticular malignant mesothelioma - a rare case presentation. Indian JSurg, 2013;75(Suppl 1):174-6
- 3. Black P, Lange P, Takayama T; Extensive palliative surgery for advanced mesothelioma of the tunica vaginalis. Urology, 2003; 62(4):748
- 4. Plas E, Reid C,Pflüger H; Malignant mesothelioma of the tunica vaginalis testis: review of the literature and assessment of prognostic parameters. Cancer,1998; 83(12):2437-46
- 5. Gürdal M, Erol A; Malignant mesothelioma of tunica vaginalis testis associated with long-lasting hydrocele: could hydrocele be an etiological factor? Int Urol Nephrol, 2001;32(4):687-9.