Scholars Journal of Medical Case Reports

Sch J Med Case Rep 2015; 3(8):729-731 ©Scholars Academic and Scientific Publishers (SAS Publishers) (An International Publisher for Academic and Scientific Resources) **ISSN 2347-6559 (Online)** ISSN 2347-9507 (Print)

DOI: 10.36347/sjmcr.2015.v03i08.024

Anomalous origin of the left circumflex coronary artery from the right coronary artery presented as acute inferior myocardial infarction

Dr. Hüseyin Ede, Dr. Mehmet Ali Derya, Dr. İsa Ardahanlı, Dr. Onur Akgün, Dr. Yaşar Turan, Dr. Savaş Sarıkaya

Bozok University, the Faculty of Medicine, Cardiology Department, Yozgat, Turkey

*Corresponding author

Dr. Hüseyin EDE

Email: huseyinede@gmail.com

Abstract: An anomalously originated left circumflex coronary artery (LCX) from the proximal right coronary artery (RCA) or right sinus of Valsalva is a relatively common however its concurrence with acute myocardial infarction is rare. And all cases with acute MI reported in the literature have been treated with percutaneous coronary intervention. Here, we introduced a very rare case of LCX from the proximal RCA presented with acute inferior MI and treated with intravenous trombolytic therapy.

Keywords: Acute myocardial infarction; Coronary anomaly; The left circumflex artery.

INTRODUCTION

An anomalously originated coronary arteries are detected in about 0.16-1.30% of coronary angiography (CAG) [1-3]. An anomalously originated left circumflex coronary artery (LCX) from the proximal right coronary artery (RCA) or right sinus of Valsalva is a relatively common however its concurrence with acute myocardial infarction is rare. And all cases with acute MI reported in the literature have been treated with percutaneous coronary intervention. Here, we introduced a very rare case of LCX from the proximal RCA presented with acute inferior MI and treated with intravenous trombolytic therapy.

CASE HISTORY

A 42-year-old man without any cardiovascular risk factors except 20 pack-years smoking history addmitted to emergency department with acute-onset chest pain of two-hour in duration. Elecrocardiography (ECG) on admission revealed ST-segment elevation of more than 2 mm in leads II, III, and aVF (Figure 1).

Since the patient had no contraindication for thrombolytic therapy, he was immediately given 40 mg of tenecteplase intravenously over 5 seconds in accordance with 75-kg subject as indicated. Acetylsalicylic acid, klopidogrel, unfractionated heparin was given according to current guidelines. There was release of chest pain without ST-segment resolution of more than 50% in lead II at 90 minute, thus the patients was referred to our center for rescue percutenaous coronary intervention (PCI). Pre-CAG transthoracic echocardiography examination was normal except mild hypokinetic wall motion at inferior of the left ventricle. Serial cardiac enzyme measurements were in accordance with acute myocardial infarction treated with thrombolytic (Table 1).

Follow-up ECG at 3rd hour revealed complete resolution of ST-segment elevations (Figure 1). Since the patient did not give consent for the CAG, it was cancelled. The patient reported that he used the prescribed medication for only six months after the discharge and then quitted on his will. Two years later, he admitted to our department with troponin-negative chest pain. The patient was electively referred to CAG laboratory. The CAG of the left coronary system revealed normal left anterior descending artery without the LCX while the CAG of the right coronary system, an anomalously originated LCX from the proximal RCA without any obvious lesion on both coronary arteries was demonstrated (Figure 2).

Here, we considered thrombotic occlusion of the anomalous LCX which reperfused following thrombolytic treatment at follow-up. The patient was discharged with acetyl salicylic acid and statin treatment, and under follow-up without any symptom.

Available Online: https://saspublishers.com/journal/sjmcr/home

Table 1: Follow-up of cardiac ezyme values.

	CK (IU/L)	CKMB (ng/ml)	Troponin I (pg/ml)
	Normal range:26-165	Normal range:0-4.94	Normal range:0-0.3
Basal	55	24	0.1
6. hour	360	53.8	>25.0
24. hour	774	124.3	>25.0
48. hour	231	25.3	13.1
72. hour	121	6.03	6.7
96. hour	88	2.3	5.0
120. hour	39	1.5	2.4

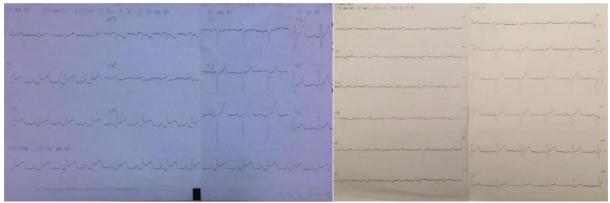

Fig 1: Beginning and third hour electrocardiography of the subject

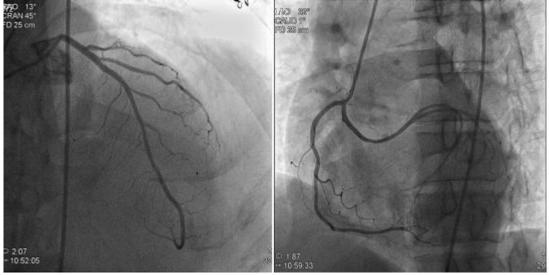

Fig 2: The coronary angiography images of the subject

DISCUSSION

Anomalous coronary arteries have been demonstrated in 0.16-1.30% of CAG [1-3]. Whether the presence of LCX anomalies themselves induce atherosclerosis is not clear but 71% of LCX anomalies had a significantly stenosed proximal LCX and 11% had significant atherosclerosis in this artery alone [4, 5]. In our case, the patient applied with acute inferior MI and treated with thrombolytic therapy but without any obvious lesion in the CAG performed two years later. The case was important since the literature has usually reported cases treated with PCI [6]. It is well known that the ostium of anomalous coronary arteries may be

difficult and time-consuming to be seated in the diagnostic procedures and also it is essential for prompt management, particularly in subjects undergoing for PCI and coronary surgery [7]. Here, we seated the ostium of the RCA with standard manipulation and right Judkins catheter but the ostium was located more inferoposteriorly. Thrombolytic thearpy is gold standard in absence of PCI facility. Its benefit has been proved especially first three hours of acute MI among patients without known contraindications. It can be extremely beneficial in acute MI with high-amount thrombus [8]. Here, tenecteplase with heparin was used. It suggested the underlying mechanism of thrombus-rich abrupt

occlusion of the coronary artery. Since both the RCA and The LCX did not have any obvious lesion, we couldn't differentiate the involving artery. However, the clinical outcome of the case made the matter meaningless.

CONCLUSION

We introduced the case with the LCX from the proximal RCA presented with acute inferior MI and treated with intravenous trombolytic therapy. Here, we aimed to emphasize the use of thrombolytic in patients with congenital abnormality of the coronary arteries.

REFERENCES

- 1. Tuncer C, Batyraliev T, Yilmaz R, Gokce M, Eryonucu B, Koroglu S; Origin and distribution anomalies of the left anterior descending artery in 70,850 adult patients: multicenter data collection. Catheter Cardiovasc Interv 2006; 68: 574-85.
- 2. Aydinlar A, Cicek D, Senturk T, Gemici K, Serdar OA, Kazazoglu AR *et al.*; Primary congenital anomalies of the coronary arteries: a coronary arteriographic study in Western Turkey. Int Heart J, 2005; 46: 97-103.
- 3. Ouali S, Neffeti E, Sendid K, Elghoul K, Remedi F, Boughzela E; Congenital anomalous aortic origins of the coronary arteries in adults: a Tunisian coronary arteriography study. Arch Cardiovasc Dis, 2009; 102(3): 201-8.
- 4. Wilkins CE, Betancourt B, Mathur VS, Massumi A, De Castro CM, Garcia E *et al.*; Coronary artery anomalies: review of over 10,000 patients from the Clayton Cardiovascular Laboratories. Tex Heart Inst J, 1988; 15: 166-73.
- 5. Page HL Jr, Engel HJ, Campbell WB, Thomas CS Jr; Anomalous origin of the left circumflex coronary artery. Recognition, angiographic demonstration and clinical significance. Circulation, 1974; 50: 768-73.
- 6. Karur S, Patra S, Shankarappa RK, Agrawal N, Math RS, Nanjappa MC; Percutaneous coronary intervention in patients with anomalous origin of coronary artery presenting with acute coronary syndrome: A case series. J Cardiovasc Dis Res, 2013; 4(3): 204-8.
- Gavrielatos G, Letsas KP, Pappas LK, Antonellis I, Kardaras F; Anomalous origin of the entire coronary system with separate ostia within the right sinus of valsalva: a rare congenital anomaly and a review of the literature. Cardiology, 2007; 107: 209-12.
- 8. Unlu M, Ozturk C, Demirkol S, Balta S, Malek A, Celik T, *et al.*; Thrombolytic therapy in a patient with inferolateral myocardial infarction after carbon monoxide poisoning. Hum Exp Toxicol, 2015 Mar 2. 0960327115577542.