Scholars Journal of Medical Case Reports

Sch J Med Case Rep 2016; 4(12):961-966 ©Scholars Academic and Scientific Publishers (SAS Publishers) (An International Publisher for Academic and Scientific Resources) ISSN 2347-6559 (Online) ISSN 2347-9507 (Print)

DOI: 10.36347/sjmcr.2016.v04i12.026

Endovascular treatment of anterior communicating artery aneurysms

Alejandro Rojas-Marroquín^{1, 2}*, Daniel Valencia^{3,4}, Carlos Sánchez Gómez ^{5,6}, Jharol Jair Rojas⁷

Dept. of Neurosurgery, Division of Endovascular Neurosurgery, Medilaser Clinic, Tunja, Colombia

Endovascular Neurosurgeon, Universidad Nacional Autónoma de México, México DF, México

Critical Care Unit, Medilaser Clinic, Tunja, Colombia.

Internist, Universidad Militar, Bogotá, Colombia.

Dept. of Anesthesiology, Medilaser Clinic, Tunja, Colombia.

Anesthesiologist, Universidad Javeriana, Bogotá, Colombia

Male Nurse, UDCA, Bogotá, Colombia

*Corresponding author

Alejandro Rojas-Marroquín Email: <u>alejorojasm@gmail.com</u>

Abstract: Neurological endovascular therapy (*coiling*) is nowadays presented as an excellent alternative to traditional *clipping* of cerebral aneurysms. Take into account this, the purpose of this article is to report 10 cases of ruptured aneurysms in the anterior communicating artery and that have been treated endovascularly in a tertiary Care Center in Tunja / Colombia from November 1, 2015 to September 31, 2016. In this report you can find a description of the age group, sex, Hunt and Hess and Fisher scales that are made at the patients' admission and also the complications are described.

Keywords: Aneurysms, anterior communicating artery, endovascular treatment.

INTRODUCTION

The anterior communicating artery is the most common place of cerebral aneurysms in most series and its rupture accounts for approximately 40% of subarachnoid hemorrhages in adults [1-4]. The aneurysms of the anterior communicating artery represent a great challenge from the neurosurgical point of view because of its frequent anatomical variations and the presence of perforators. In recent years, neurological endovascular therapy has emerged as an interesting alternative for the management of this kind of injury, thanks to advances in techniques and embolization devices [5, 6].

In this article, we will present our initial experience in 10 cases of ruptured aneurysms in the anterior communicating artery, at the same time as a description of the Hunt and Hess scale and Fisher scale at admission, including age group and complications.

CASE REPORT

A total of 10 patients were treated endovascularly, 100% of the patients were admitted to the emergency room with ruptured aneurysms, 60% of the cases were women, and 40% were men. The age range was between 36 and 79 years with a mean age of 51.4 years. At the time of admission to emergencies his Hunt and Hess scale and the Fisher scale were documented according to findings of brain CT Scan.

After the primary management in the ER, the patients were transferred to the angiographic suite of the Department of Endovascular Neurosurgery to perform endovascular occlusion of the aneurysm and were later managed in the Intensive Care Unit. In our study, we documented 40% of patients with Hunt and Hess II scales, 50% with Hunt and Hess III scales and 10% with Hunt Hess IV scales. As for the Fisher scale, 20% had a grade II, 50% grade III and 30% grade IV. In general, 30% of complications were present: 10% per stroke and 20% for vasospasm and 10% mortality.

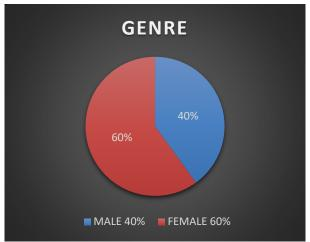

Table-1: 60% of the cases were women, and 40% were men.

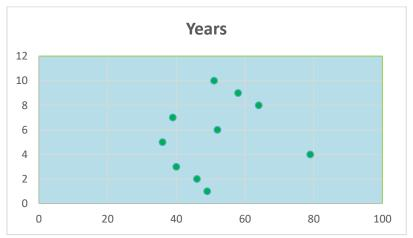

Table-2: The age range was between 36 and 79 years with a mean age of 51.4 years.

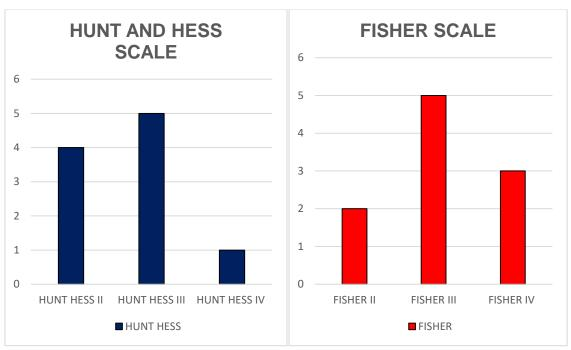

Table-3: H-H II Scale (40%), H-H III Scale (50%), H-H IV scale (10%) Table 4.20% had a grade II, 50% grade III and 30% grade IV (Fisher Scale).

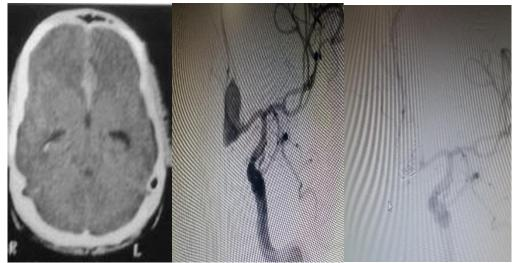

Fig-1A: Brain CT scan: subarachnoid hemorrhage in interhemispheric fissure, 1B: DSA (Digital subtraction angiography): Anterior communicating artery aneurysm. 1C: post embolization control)

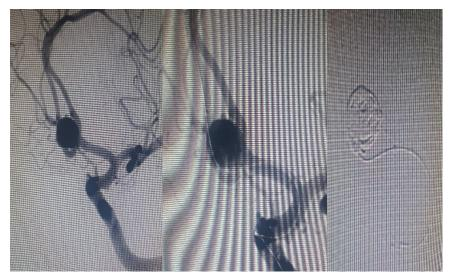

Figu-2A & 2B: DSA:Anterior communicating artery aneurysm. 2C: post embolization control

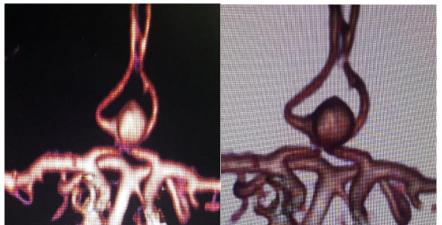

Fig-3A & 3B: Angio-CT with 3D reconstruction demonstrating Anterior communicating artery aneurysm

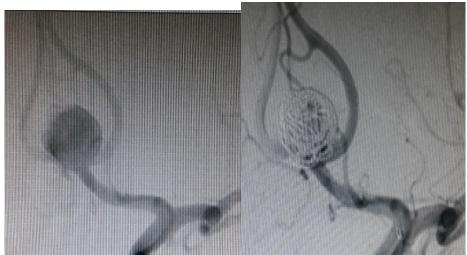

Fig-4A DSA: Anterior communicating artery aneurysm.4B: Post embolization control

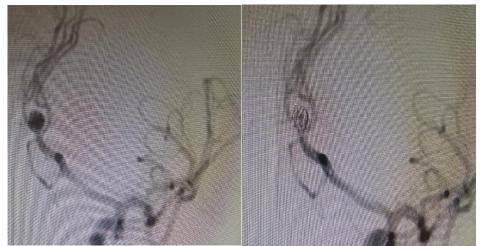

Fig-5A: DSA: Anterior communicating artery aneurysm.5B: Post embolization control

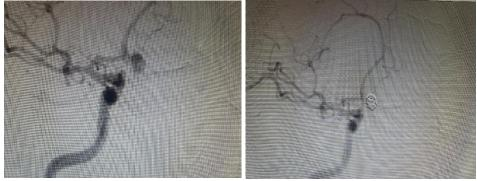

Fig-6A: Anterior communicating artery aneurysm.6B: Post embolization control

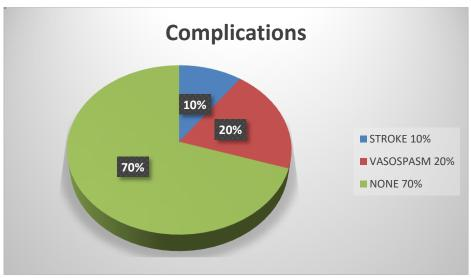

Table-5: In general, 30% of complications were present: 10% per stroke and 20% for vasospasm.

DISCUSSION

Neurological endovascular therapy emerged as an interesting alternative for the management of ruptured aneurysms of the anterior communicating artery complex, thanks to advancement of techniques and embolization devices. complications However. the associated embolization of ruptured aneurysms of the anterior communicating artery are not negligible [7]. There are, on many occasions, morphological limitations that include the direction of the dome, the angle, the size and the form of the aneurysm, that make the endovascular management of these lesions a great challenge [8]. In spite of this, with the introduction of 3D rotational angiography, it is possible to study the geometry of the aneurysm and the parental arteries by selecting the microcatheters that provide greater support and intra-aneurysmal stability during coil embolization or stent-assisted coil embolization or balloon-assisted coil embolization [9-11]. In our small series of cases we had 10% mortality due to stroke and 20% morbidity due to vasospasm. Thus, it is confirmed what reports in the world literature that Fisher's larger scale, greater scale of Hunt and Hess and the greater the patient's age, the greater the risk of complications.

CONCLUSION

The endovascular treatment of anterior communicating artery aneurysms is an important alternative to take into account in the management of these patients, with a significant rate of angiographic occlusion. However, the complications associated with embolization of ruptured anterior communicating artery aneurysms are not negligible.

SUMMARY OF FINDINGS

NOT

VASOSPASM

PATIENT AGE **GENRE FISHER HUNT HESS** COMPLICATION | ALIVE 49 F Ш NOT YES 2 46 F Ш Ш NOT YES 3 40 F Ш П NOT YES 4 IV IV **STROKE** NOT 79 M 5 36 F П П NOT YES Ш П 6 52 F NOT YES 7 IV Ш 39 M VASOSPASM YES 8 П Ш 64 M NOT YES

П

Ш

Ш

IV

Table-6: SUMMARY OF FINDINGS

REFERENCES

9

10

 Moret J, Pierot L, Boulin A, Castaings L, Rey A. Endovascular treatment of anterior communicating artery aneurysms using

58 M

51 F

Guglielmi detachable coils. Neuroradiology. 1996 Nov 1;38(8):800-5.

YES

YES

2. Guglielmi G, Viñuela F, Duckwiler G, Jahan R, Cotroneo E, Gigli R. Endovascular treatment of 306 anterior communicating

- artery aneurysms: overall, perioperative results: Clinical article. Journal of neurosurgery. 2009 May;110(5):874-9.
- Birknes JK, Hwang SK, Pandey AS, Cockroft K, Dyer AM, Benitez RP, Veznedaroglu E, Rosenwasser RH. Feasibility and limitations of endovascular coil embolization of anterior communicating artery aneurysms: morphological considerations. Neurosurgery. 2006 Jul 1;59(1):43-52.
- Gonzalez N, Sedrak M, Martin N, Vinuela F. Impact of anatomic features in the endovascular embolization of 181 anterior communicating artery aneurysms. Stroke. 2008 Oct 1;39(10):2776-82.
- 5. Johnson AK, Munich SA, Heiferman DM, Lopes DK. Stent assisted embolization of 64 anterior communicating artery aneurysms. Journal of neurointerventional surgery. 2013 Nov 1;5(Suppl 3):iii62-5.
- Finitsis S, Anxionnat R, Lebedinsky A, Albuquerque PC, Clayton MF, Picard L, Bracard S. Endovascular Treatment of ACom Intracranial Aneurysms Report on series of 280 Patients. Interventional Neuroradiology. 2010 Mar 1;16(1):7-16.
- Molyneux AJ, Kerr RS, Birks J, Ramzi N, Yarnold J, Sneade M, Rischmiller J, ISAT collaborators. Risk of recurrent subarachnoid haemorrhage, death, or dependence and standardised mortality ratios after clipping or coiling of an intracranial aneurysm in the International Subarachnoid Aneurysm Trial (ISAT): long-term follow-up. The Lancet Neurology. 2009 May 31;8(5):427-33.
- Rojas-Marroquín A. Endovascular Management of Pericallosal Artery Aneurysms: A Case Report. Open Journal of Modern Neurosurgery. 2015 Mar 30;5(02):49.
- 9. Proust F, Debono B, Hannequin D, Gerardin E, Clavier E, Langlois O, Fréger P. Treatment of anterior communicating artery aneurysms: complementary aspects of microsurgical and endovascular procedures. Journal of neurosurgery. 2003 Jul;99(1):3-14.
- Mira JM, Costa FA, Horta BL, Fabião OM. Risk of rupture in unruptured anterior communicating artery aneurysms: metaanalysis of natural history studies. Surgical neurology. 2006 Nov 30;66:S12-9.
- 11. Saatci I, Geyik S, Yavuz K, Cekirge S. X-configured stent-assisted coiling in the endovascular treatment of complex anterior communicating artery aneurysms: a novel reconstructive technique. American Journal of Neuroradiology. 2011 Jun 1;32(6):E113-7.