Scholars Journal of Medical Case Reports

Sch J Med Case Rep 2016; 4(3):159-161 ©Scholars Academic and Scientific Publishers (SAS Publishers) (An International Publisher for Academic and Scientific Resources)

ISSN 2347-6559 (Online) ISSN 2347-9507 (Print)

DOI: 10.36347/sjmcr.2016.v04i03.012

Case Presentation on Hashimoto's Thyroiditis (Maltoma) Dr Wangol Kiyam, Dr. G. Hemalatha, Dr. B. O. Parijatham

Department of Pathology, Sree Balaji Medical College and Hospital, Bharath University, Chennai Tamilnadu, India

*Corresponding author

Dr Wangol Kiyam Email: <u>wangolkiyam54@gmail.com</u>

Abstract: Primary thyroid lymphoma consisted of 5% of all thyroid malignancy and mucosa associated lymphoid tissue (MALT) is a subset of B cell non Hodgkin lymphoma though they have a better prognosis than non MALT lymphoma but proper diagnosis is require for the course of treatment. There is always a challenge in diagnosing hashimoto's thyroiditis as there is diffuse lymphocytic and plasma cells infiltration. In this case by FNAC it was reported as Hashimoto thyroiditis and due to increasing size thyroidectomy was done. But in histopathological examination it shows features of Hashimoto as well as lymphoma. Immunohistochemistry was done and it was Lambda –Kappa coaktail positive and additional complimentary marker was performed and were positive for CD20 and CD3 .The impression was Low grade diffuse lymphoma (MALTOMA) Immunohistochemistry plays a major role in differentiating the cases. Impression- Low grade diffuse lymphoma (MALTOMA).

Keywords: Lymphoma, Nodular hyperplasia, Lymphocytic infiltration, Hodgkin lymphoma, Hashimoto, Immunohistochemistry

INRODUCTION

Primary thyroid lymphoma is a very rare entity which needs to be differentiated from Hashimoto thyroiditis as for proper line of treatment. As we know there are diagnostic dilemmas in diagnosing the two diseases, in these case we have presented we have highlighted the use of immunohistochemistry for the final diagnosis. In our case we have applied various pathological approach like fine needle aspiration, histopathological examination (H&E), biochemical correlation and immunohistochemistry.

CASE REPORT

A 40 year old male came with complaints of swelling in front of neck for 4 years with the history of rapidly increasing in size. The swelling was painless and moves with deglutition

His general physical examination and vital signs were normal. Ultrasound shows heterogeneous echotexture and diffuse hypoechogenicity of the bilateral thyroid gland impression- Multinodular Goitre .Thyroid profile was normal.

An FNAC was done and reported as Nodular Hyperplasia of thyroid–Multinodular Goitre. Due to increasing size patient underwent Total thyroidectomy and histopathological examination was done on the specimen.

GROSS

Total thyroidectomy specimen with one lobe measuring $11 \ge 5 \ge 15$ cm and other lobe measuring $12 \ge 5 \ge 15$ cm. external surface was nodular, cut surface shows tan colour and nodular.

MICROSCOPY

Multiple sections from the thyroidectomy specimen shows lobules of thyroid aciniseparated by fibrous septa with diffuse destruction of follicles denselymphoplasmocytic infiltrate in the stroma. Follicles show hurthle cell metaplasia

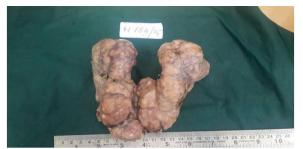

Fig.1: Nodular surface

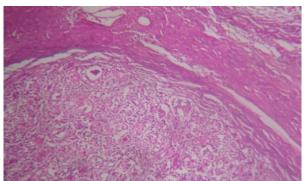

Fig. 2: Lobules of thyroid acini separated by fibrous septa

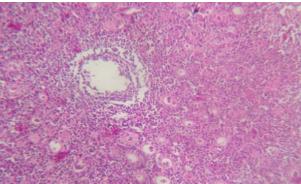

Fig.3: Diffuse destruction of follicles and dense lymphoplasmacytic infiltrate

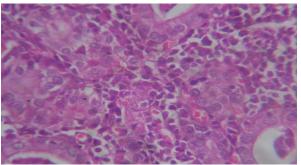

Fig.4: Follicles show Hurthle Cell metaplasia

DISCUSSION

About 5% of all thyroid malignancies consist of primary thyroid lymphoma which may be Hodgkin (HL)or Non Hodgkin(NHL) [1, 4]. Mucosa associated lymphoid tissue are subset of B cell NHLs[6, 1] which has a better prognosis then non MALT lymphoma[2]. MALT lymphomas are thought to develop from acquired lymphocytic tissue in condition like autoimmune process or chronic chronic infection [2].

Most MALT lymphoma occurs in people in their 60s can affect gastrointestinal, lungs, eyes, skin, thyroid breast etc. [3].When thy occurs in thyroid patient may present with rapidly growing thyroid mass and may causes hoarseness of voice, breathing problems if the mass is well large enough patient may have difficulties in swallowing, patient may also present with B syndromes like night sweating, fever, weigh loss or whole body itching.

Ultrasound **FNAC** and immunohistochemistry are the main modalities which is used to diagnosed lymphoma[4] All type of thyroid lymphoma are positive for CD 45, HL may be positive of CD 20 and CD15. There is homology between the lymphoplasmacytic infiltrate in hashimoto's thyroiditis and MALT lymphoma of thyroid, like lymphoma of mucosal sites and thyroid appears to be derived from parafollicular B cells, and high grade lymphoma of thyroid are appears to be derived from low grade tumours there is also close histological, immunohistological similarities[5]. There is also high risk of the patient which is known case of Hashimoto thyroiditis to transform in MALTOMAS of thyroid[4, 7].

Treatment of choice include hemi or total thyroidectomy ,chemotherapy, radiotherapy or combination chemo and radiotherapy both[8].Thyroid

lymphoma has good prognosis with overall survival rate of 5 to 10 years with regular follow up[9].

CONCLUSION

Mucosa associated lymphoid tissue is a subset of non Hodgkin lymphoma which are commonly occurs in patients with Hashimoto thyroiditis. This case stresses the role of immunohistochemistry in giving the definitive diagnosis.

REFERENCES

- 1. Latheef N, Shenoy V, Kamath MP, Hegde MC, Rao AR;Maltoma of thyroid: a rare thyroid tumour. Case reports in otolaryngology, 2013; 11.
- Wozniak R, Beckwith L, Ratech H, Surks MI;Maltoma of the thyroid in a man with Hashimoto's thyroiditis. The Journal of Clinical Endocrinology & Metabolism, 1999;84(4):1206-9.
- 3. Stephen M, Ansell SM, Grant CS; Primary thyroid lymphoma. SeminOncol., 1999;26:316-23.
- 4. Tan GH, Gharib H; Thyroid incidentalomas: management approaches to nonpalpable nodules discovered incidentally on thyroid imaging. Annals of internal medicine, 1997;126(3):226-31.
- 5. Walsh S, Lowery AJ, Evoy D, McDermott EW, Prichard RS; Thyroid lymphoma: recent advances in diagnosis and optimal management strategies. The oncologist, 2013;18(9):994-1003.
- 6. Hyjek E, Isaacson PG; Primary B cell lymphoma of the thyroid and its relationship to Hashimoto's thyroiditis. Human pathology, 1988;19(11):1315-26.
- 7. Widder S, Pasieka JL; Primary thyroid lymphomas. Current treatment options in oncology, 2004;5(4):307-13.
- Alzouebi M, Goepel JR, Horsman JM, Hancock BW; Primary thyroid lymphoma: the 40 year experience of a UK lymphoma treatment centre. International journal of oncology, 2012; 40(6):2075-80.
- Onal C, Li YX, Miller RC, Poortmans P, Constantinou N, Weber DC, Atasoy BM, Igdem S, Ozsahin M, Ozyar E; Treatment results and prognostic factors in primary thyroid lymphoma patients: a rare cancer network study. Annals of Oncology, 2011;22(1):156-64.