Scholars Journal of Medical Case Reports

Sch J Med Case Rep 2016; 4(6):435-437 ©Scholars Academic and Scientific Publishers (SAS Publishers) (An International Publisher for Academic and Scientific Resources) ISSN 2347-6559 (Online) ISSN 2347-9507 (Print)

DOI: 10.36347/sjmcr.2016.v04i06.023

A Case Report of Granuloma Pyogenicum

Rajajee KTSS¹, Sridhar Reddy Erugula², Sudhir Kumar Vujhini³, Jesudass govada⁴, Dilip Kumar Singaraju⁵, Ayesha Sameera⁶.

¹Reader, Dept of Pedodontics, Anil Neerukonda Institute of Dental Sciences, Visakhapatnam, Andhra Pradesh, India. ²Senior lecturer, Department of Oral Pathology, MNR Dental College and Hospital, Sangareddy, Telangana, India. ³Associate Professor, Transfusion Medicine, Nizam's Institute of Medical Sciences, Hyderabad, India.

⁴Associate Professor, Department of Pedodontics and Preventive Dentistry, Government Dental College and Hospital, RIMS, Kadapa, Andhra Pradesh, India.

*Corresponding author

Sudhir Kumar Vujhini

Email: vujhini07@yahoo.com

Abstract: Granuloma pyogenicum or Pyogenic granuloma is an inflammatory hyperplasia affecting the oral tissues. It is a tumour-like growth of the oral cavity, which usually arises in response to nonspecific infection, irritation, physical trauma or hormonal factors. The condition is frequently associated with periodontal pain and discomfort, in some cases interfering with mastication and creating esthetic problems. The condition is frequently associated with recurrence, and has more predilections towards females. We report a case of pyogenic granulomaof gingiva in 12 years old male. **Keywords:** Pyogenic granuloma, Hyperplasia, granuloma pyogenicum.

INTRODUCTION:

Pyogenic granuloma is a kind of inflammatory hyperplasia found in oral cavity considered to be non neoplastic in nature[1,2]. Hullihen was first to describe the case of pyogenic granuloma in English literature[3]. In 1904, Hartzell[4] gave the current term of "pyogenic granuloma" or "granuloma pyogenicum[3,4]. Pyogenic granuloma also known as a "Eruptive hemangioma" "Granulation tissue-type hemangioma", "Granuloma gravidarum", "Lobular capillary hemangioma" and "Pregnancy tumor".

Pyogenic granuloma predominantly occurs in young females in the second decade of life, possibly because of a vascular effect due to hormonal changes[4]. It is a hyperactive benign inflammatory lesion commonly seen in the oral cavity with gingiva being the most common affected site followed by buccal mucosa, tongue and lips. It usually arises in response to various stimuli such as lowgrade local irritation, traumatic injury, hormonal factors, or certain kinds of drugs. It appears as an elevated, pedunculated or sessile mass with a smooth or lobulated surface. It is deep red or reddish-purple in colour, and the surface may be ulcerated. It also has tendency to bleed, either spontaneously or on provocation with slight trauma. We here report one such case in 12 years old boy.

CASE HYSTORY:

A 12 years old boy was referred to the department of pedodontics with a complaint of growth over the gum in the left upper front teeth since 2 years.

The growth was small in size and was stable for 1½ years, but was increasing in size slowly since past six months. The patient had not taken any treatment and had no relevant medical history. The patient brushed his teeth once daily consumed a mixed diet.

On Intraoral examination, the growth was seen in the gingiva in relation to maxillary right central incisor which was painless. The growth was 0.7×0.8 cms in size, roughly oval in shape, reddish, ulcerated, soft and was associated with bleeding on Probing. The growth covered approximately 2/3 of the crown. The oral hygiene status was fair and width of attached gingiva was adequate. The over jet was decreased and overbite was increased. Intra oral periapical radiograph revealed mild marginal bone loss. Blood examination was normal. The treatment comprised of oral prophylaxis and surgical excision of the growth under local anesthesia and the biopsy was sent for histopathilogical examination.

⁵Assistant Professor, Department of Medicine, Shri Satyasai Medical College and Research Institute, Tamilnadu, India.

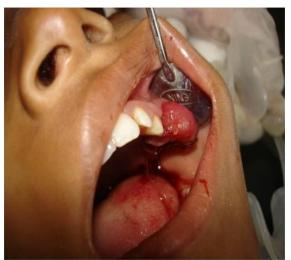

Fig-1: Lobulated growth (pre-surgical)

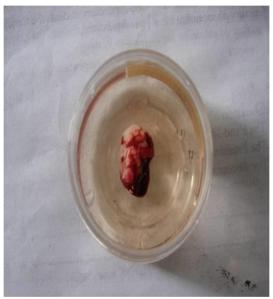

Fig-2: Gross image

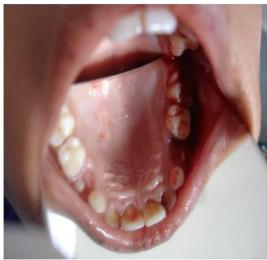

Fig-3: Post-operative image

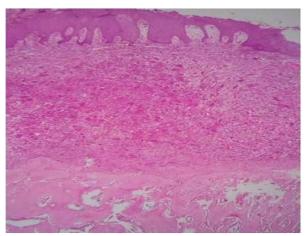

Fig-4: Histology showing vascular channels and inflammatory cells in a connective tissue stroma.

Grossly, the mass was greyish pink to dark red in color and was measuring 1x0.8x0.6 cms. Histological examination of the growth revealed stratified squamous orthokeratinized epithelium covering cellular connective tissue. The epithelium shows area of ulceration below which can be seen inflammation in the connective tissue stroma comprising of lymphocytes and plasma cells. Stroma also shows proliferatingg fibroblasts and endothelial lined cappilaries. There was no evidence of atypia or malignancy. The clinical and histopathological findings confirmed it to be a case of pyogenic granuloma.

DISCUSSION:

The pyogenic granuloma is a relatively common, tumor like, exuberant tissue in response to localized irritation or trauma. The name pyogenic granuloma is a misnomer since the condition is not associated with pus and does not represents a granuloma histologically[5]. It is a reactive inflammatory process filled with proliferating vascular channels, immature fibroblastic connective tissue, and scattered inflammatory cells. The surface usually is ulcerated, and the lesion exhibits a lobular architecture. The pyogenic granuloma most frequently develops on the buccal gingiva in the interproximal tissue between teeth. Three quarters of all oral pyogenic granulomas occur on the gingiva, with the lips, tongue (especially the dorsal surface), and buccal mucosa also affected. A history of trauma is common in extragingival sites, whereas most lesions of the gingiva are a response to irritation. Individuals with poor oral hygiene and chronic oral irritants (eg, overhanging restorations, calculus) most frequently are affected. Females are far more susceptible than males because of the hormonal changes that occur in women during puberty, pregnancy, and menopause. The pyogenic granuloma has been called a "pregnancy tumor" and does occur in 1% of pregnant women. When possible, wait until after delivery to remove the lesion in pregnant women because of a greater tendency for recurrence during pregnancy. In a number of cases, mastication on the

lesion causes bleeding and pain and requires surgical intervention before parturition. Some pyogenic granulomas regress after childbirth without surgical intervention. Pyogenic granulomas occur at any age, but they most frequently affect young adults. Early lesions bleed easily due to extreme vascularity. Pyogenic granulomas can have a rapid growth pattern that can cause alarm. If left alone, most pyogenic granulomas undergo fibrous maturation and resemble and/or become fibromas. The typical lesion involves the interproximal gingiva and increases in size to cover a portion of the adjacent teeth. The maxillary gingiva (especially in the anterior region) is involved more frequently than the mandibular gingiva; the facial gingiva is involved more than the lingual gingiva.A numbers of lesions affect both the facial and lingual gingivae.

Pyogenic granulomas usually present as smooth or lobulated red-to-purple 1masses that may be either pedunculated or sessile. As lesions mature, the vascularity decreases and the clinical appearance are more collagenous and pink. Pyogenic granulomas vary in size from a few millimeters to several centimeters and are painless. These tumors are soft to palpation A history of trauma is common in extragingival sites, whereas most lesions of the gingiva are a response to irritation Individuals with poor oral hygiene and chronic oral irritants (eg, overhanging restorations, calculus) most frequently are affected. Histologic examination reveals sectioned soft tissue consisting of a lesion composed of ulcerated mucosa covering a core of cellular fibrous connective tissue admixed with proliferating vascular channels and mixed a inflammatory infiltrate. This lesion reactive/inflammatory process.

The treatment of choice is conservative surgical excision. For gingival lesions, excising the lesion down to the periosteum and scaling adjacent teeth to remove any calculus and plaque that may be a source of continuing irritation is recommended. Pyogenic granuloma occasionally recurs, and a reexcision is necessary. The recurrence rate is higher for pyogenic granulomas removed during pregnancy. The only outpatient care is observation of the surgical healing 1 week after removal. Prevention consists of routine dental cleanings and home care, especially during pregnancy. No complications are anticipated with removal of this lesion other than the chance of a cosmetic gingival defect. The prognosis is excellent, and the lesion usually does not recur unless inadequately removed. Lesions removed during pregnancy may have a higher recurrence rate.

CONCLUSION:

Pyogenic granuloma can be managed well with surgical resection and the chances of recurrence are minimal if properly removed. Clinically, diffential diangnoses are many for intra-oral swellings and only the histological study will help to attain the correct diagnosis and proper management.

REFERENCES:

- 1. Neville BW, Damm DD, Allen CM, Bouquot JE; Oral and Maxillofacial Surgery. 2nd ed. Philadelphia: Saunders; 2002. p. 447-9.
- Vilmann A, Vilmann P, Vilmann H; Pyogenic granuloma: Evaluation of oral conditions. Br J Oral Maxillofac Surg 1986;24:3
- 3. Chavda DM, Lagdive DS, Sharma D; Oral pyogenic granuloma: A case report. Indian journal of basic and applied medical research. 2014;4:375-9.
- 4. Hartzell MB; Granuloma pyogenicum. J Cutan Dis Syph, 1904;22:520-5.
- 5. Regezi JA, Sciubba JJ, Jordan RCK; Oral pathology: clinical pathology considerations. 4th ed, WB Saunders, Philadelphia, 2003; 115-116.

437