# **Scholars Journal of Medical Case Reports**

Sch J Med Case Rep 2017; 5(2):76-78 ©Scholars Academic and Scientific Publishers (SAS Publishers) (An International Publisher for Academic and Scientific Resources)

## ISSN 2347-6559 (Online) ISSN 2347-9507 (Print)

DOI: 10.36347/sjmcr.2017.v05i02.003

## Paradoxical Embolism: An Unusual Cause of Acute Limb Ischemia

Adama SAWADOGO<sup>1</sup>, Momar Sokhna DIOP<sup>1</sup>, Modibo DOUMBIA<sup>1</sup>, Ndèye Fatou SOW<sup>1</sup>, Magaye GAYE<sup>1</sup>, Papa Adama DIENG<sup>1</sup>, Amadou Gabriel CISS<sup>1</sup>, Assane NDIAYE<sup>1</sup>, Mouhamadou NDIAYE<sup>1</sup>

<sup>1</sup>Department of Thoracic and Cardiovascular Surgery, University Hospital of Fann, Dakar Senegal

#### \*Corresponding author

Dr. Adama SAWADOGO Email: <u>adamsaw2000@yahoo.fr</u>

**Abstract:** The authors report a clinical case of paradoxical embolism in a 22 years old female patient who has been admitted in hospital with acute left lower limb ischemia. In her previous medical history, we noticed 3 times early miscarriage. While investigating for etiologies, Trans Thoracic Echocardiogram (TTE) showed atrial septal defect (ASD) with right-to-left shunt, thrombus in the right atrium and severe pulmonary stenosis. We performed embolectomy and the patient was transferred to the cardiology unit for pulmonary dilatation before performing surgical ASD repair later. **Keywords:** paradoxical embolism - acute ischemia - atrial septal defect - thrombosis.

#### INTRODUCTION

Paradoxical embolism (PE) is most often defined as the passage of a thrombus from the venous circulation to the arterial circulation by right-to-left shunt through a patent oval foramen (PFO) [10]. In young patients, PFO is often reported as the cause of transient ischemic accident or stroke [2] but is rarely suspected in peripheral vascular ischemia [4]. We report a case of acute ischemia of the left lower limb by paradoxical embolism in a 22-year-old patient with atrial septal defect (ASD) and pulmonary stenosis.

## THE CASE

Miss OD is a 22-year-old patient with a previous medical history of 3 early spontaneous miscarriages in whom anti-phospholipid syndrome was suspected without confirmation. She was hospitalized 3 months earlier in cardiology for severe pulmonary stenosis with right ventricle (RV) systolic dysfunction, RV thrombus associated with multiple venous thromboses: left lower limb and brachiocephalic venous thrombosis up to jugular vein. ECG showed extreme sinus tachycardia at 125 bpm and RV hypertrophy. Chest angioCT did not show pulmonary embolism. Then she was given a medical treatment including furosemide, captopril and acenocoumarol. Later she was urgently admitted in our department for acute pain of the left foot rising to the leg; there was edema with trophic disorders in the big toe and the second toe. The clinical examination found a syndrome of the left lower limb acute ischemia as it was pulseless and cold. On cardiac auscultation, there was a systolic murmur at the pulmonic valve area. The rest of the physical examination was normal. Complete blood count was normal; INR was 2.05, prothrombin 36.1% and platelets normal. We could not perform Angio-scan of the aorta so we decided for surgical revascularization. The

common femoral artery was completely blocked by emboli and Fogarty embolectomy yielded to multiple fibro-cruroric thrombi of different ages (Fig. 1) leading to good flow and back flow of both femoral artery and deep artery of the thigh. In the early post-operative course there was a good revascularization of the left lower limb.

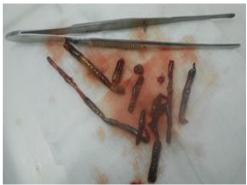

Fig-1: blood clots of different ages.

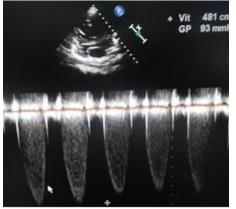

Fig-2: Pulmonary stenosis (mean gradient 93 mm Hg)

However at day 6 after surgery, the worsening of oxygen saturation down to 76% indicated a TTE which confirmed the pulmonary valve stenosis with a right RV – PA mean gradient of 93 mm Hg (Fig. 2) in addition to dilated right cavities with preserved RV systolic function, moderate tricuspid regurgitation, thrombus in the right atrium at the roof of SVC (Fig. 3), and ASD of 24 mm diameter with an exclusive right – to left shunt (Fig. 4). LVEF was decreased to 40%.

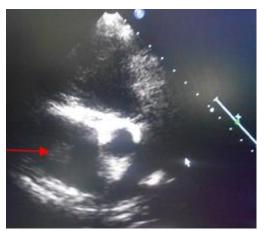

Fig-3: thrombus in the right atrium

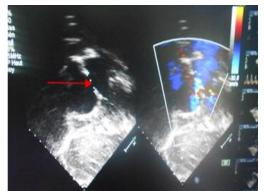

Fig-4: atrial septal defect with right - to - left shunt.

The patient was transferred to cardiology where medical treatment including oxygen was continued. Evolution was good and the patient discharged at month 1 with a plan to undergo pulmonary dilation in cardiology prior surgical repair of the ASD.

## DISCUSSION

The PE was first reported by Cohnheim in 1877 [10] who described the path of an embol through a heart septal defect. It accounts for less than 2% of all arterial embolisms [3]. This etiology was not suspected at the admission as the diagnosis of PE is randomly made. In order to facilitate the etiological presumption, Meister [8] proposed four diagnostic criteria: unexplained embolism in arterial territory, venous thrombosis (excluding pulmonary veins), cardiac septal defect and right – to left shunt. Our patient presented all these 4 criteria and the stated the diagnosis. In clinical practice, diagnosis is facilitated by TOE which is 3 times more sensible than TTE to detect both intracardiac thrombi and shunt [1]. Likewise our patient, other authors have reported the association of ASD and severe pulmonary stenosis [5, 12]. In this situation, the risk of PE is increased due to pulmonary hypertension reversing ASD shunt [12]. Arterial embolism in the lower limbs is very rare. According to Juglar et al. [6] this location represents 25% of PE cases far less than cerebral localization which is between 37 to 50% of the cases. In our patient and the majority of studies [4, 9-11], the embolus were fibrino-cruroric. Nevertheless, fatty, air or amniotic emboli are described [6]. DVT is not common in young patients. In our patient the antiphospholipid syndrome was mentioned as the source of thrombosis although specific antibody was not detected [7]. The extent of the embolism outside the left femoral localization could not be developed exhaustively. Similarly, the decrease in left ventricular systolic function observed in our patient is often associated with coronary embolism and indicates coronary angiography or a coronary scan [5, 7]. However, admission ECG showed no evidence of progressive coronary ischemia.

## CONCLUSION

Paradoxical embolism represents a small proportion of the etiologies of ischemia of the lower limbs. Nevertheless, in the absence of obvious cause, this diagnosis is to suspect and require seeking for four clinical and echographic criteria.

## REFERENCES

- 1. Chaikof EL, Campbell BE, Smith RB. Paradoxical embolism and acute arterial occlusion: rare or unsuspected?. Journal of vascular surgery. 1994 Sep 30; 20(3):377-84.
- 2. Chant H, McCollum C. Stroke in young adults: the role of paradoxical embolism. Thrombosis and haemostasis. 2001; 85(1):22-9.
- Gouëffic Y, Piffeteau T, Patra P. Acute leriche syndrome due to paradoxical embolism. European journal of vascular and endovascular surgery. 2007 Feb 28; 33(2):220-2.
- Hugl B, Klein-Weigel P, Posch L, Greiner A, Fraedrich G. Peripheral ischemia caused by paradoxical embolization: an underestimated problem?. The Mount Sinai journal of medicine, New York. 2005 May; 72(3):200-6.
- 5. Jamiel A, Alsaileek A, Ayoub K, Omran A. Paradoxical embolism in acute myocardial infarction in a patient with congenital heart disease. Heart views: the official journal of the Gulf Heart Association. 2012 Jul; 13(3):111.
- 6. Juglard R, Elfikri A, Paoletti H, Colineau X, Tourrette JH, Solacroup JC. Embolie paradoxale: une cause inhabituelle d'ischémie cérébrale.
- 7. Lagattolla NR, Sandison AJ, Smith K, Cochrane GM, Chambers J, Taylor PR. Acute limb ischaemia due to paradoxical embolism from a long-term central venous catheter. European journal of

vascular and endovascular surgery. 1998 Oct 31; 16(4):365-6.

- Meister SG, Grossman W, Dexter L, Dalen JE. Paradoxical embolism: diagnosis during life. The American journal of medicine. 1972 Sep 1; 53(3):292-8.
- Ménager C, Bui HT, Rubin S, Nazeyrollas P, Metz D. Embolies coronaires secondaires à un thrombus adhérent de l'oreillette droite par un foramen ovale perméable. InAnnales de Cardiologie et d'Angéiologie 2013 Dec 31 (Vol. 62, No. 6, pp. 438-441). Elsevier Masson.
- Miller S, Causey MW, Schachter D, Andersen CA, Singh N. A case of limb ischemia secondary to paradoxical embolism. Vascular and endovascular surgery. 2010 Oct; 44(7):604-8.
- Rigatelli G, Giordan M, Braggion G, Aggio S, Chinaglia M, Zattoni L, Milan T, Cardaioli P. Incidence of extracerebral paradoxical embolisms in patients with intracardiac shunts. Cardiovascular Revascularization Medicine. 2007 Dec 31; 8(4):248-50.
- 12. Babu MS, Verma AK, Gupta BK, Jain V. Incremental epidural anaesthesia for emergency caesarean section in a patient with ostium secundum atrial septal defect and severe pulmonary stenosis with right to left shunt. Indian journal of anaesthesia. 2016 May; 60(5):363.