# **Scholars Journal of Medical Case Reports**

Sch J Med Case Rep 2017; 5(6):372-375 ©Scholars Academic and Scientific Publishers (SAS Publishers) (An International Publisher for Academic and Scientific Resources)

DOI: 10.36347/sjmcr.2017.v05i06.005

# ALK negative Anaplastic Large Cell Lymphoma with granulomatous reaction in a pediatric patient: Report of a rare case

Dr. Rajeev Sen<sup>1</sup>, Dr. Sumiti Gupta<sup>1</sup>, Dr. Sakshi Dahiya<sup>1</sup>, Dr. Gajender Singh<sup>1</sup>, Dr. Veena Gupta<sup>1</sup>, Dr. Alka

Yadav<sup>2</sup>

<sup>1</sup>Department of Pathology, Pt B.D Sharma PGIMS (Post Graduate Institute of Medical Sciences), Rohtak, Haryana, India.

<sup>2</sup>Department of Pediatrics, Pt B.D Sharma PGIMS (Post Graduate Institute of Medical Sciences), Rohtak, Haryana, India.

\*Corresponding author

Dr. Sakshi Dahiya Email: <u>drsakshi2007@gmail.com</u>

**Abstract:** Anaplastic Large Cell Lymphoma (ALCL) represents a generally recognized group of large cell lymphomas. Defining features consist of a proliferation of predominantly large lymphoid cells with strong expression of the cytokine receptor CD30 and a characteristic growth pattern. Granulomatous reaction is a rare presentation in NHL (Non Hodgkin's Lymphoma)-ALCL type. Here, we present a rare case of ALK (Anaplastic Lymphoma Receptor Tyrosine Kinase) negative ALCL with granulomatous reaction in a pediatric patient.

**Keywords:** ALCL (Anaplastic large cell lymphoma); ALK (anaplastic lymphoma receptor tyrosine kinase); granuloma; pediatric

#### **INTRODUCTION**

During the last 25 years, anaplastic large cell lymphoma (ALCL) has evolved from a tumor often misdiagnosed as metastatic carcinoma, melanoma, or malignant histiocytosis to a distinct molecular pathologic entity.[1]ALCL (Anaplastic Large Cell Lymphoma) accounts for <5% of all lymphomas. ALCL is 20-50% of all large cell Incidence of lymphomas in children and they occur as 2-8% cases of all NHL(Non Hodgkin Lymphoma) in adults. Peak incidence is in childhood, accounting for approximately 40% cases of NHLs with a male predominance. Broadly, there are two main clinical forms: primary cutaneous variant and systemic variant and two main groups: ALK positive with good prognosis and ALK negative with worse prognosis. Most of the ALCLs in children are ALK-positive.

ALK expression is caused by chromosomal translocations, most commonly t (2; 5). ALK positive ALCLs are NHLs of T cell lineage having broad spectrum of histologic features and expression of CD 30(Ki-1) and ALK. ALCL cases positive for ALK predominantly affects young male patients and, if treated with chemotherapy, has a favorable prognosis. ALK negative patients have a far worse prognosis. [2]

Epithelioid cell granuloma has been reported in association with a wide range of neoplasms including malignant lymphomas. Among lymphomas, this occurs more often in Hodgkin's disease and T cell derived Non-Hodgkin's Lymphoma where a granulomatous reaction is probably evoked by aberrant cytokine production in the tumor cells or other cells composing the tumor background.[3]However, not many reports are available in literature on the association of granuloma with ALCL, especially in our part of geographical location.

#### CASE REPORT

A three and a half year old boy was brought to our hospital with chief complaints of fever, difficulty in breathing and two episodes of hematemesis.

History dates back to 2 months when child started having fever, which was of moderate grade, not associated with rigor and chills and without diurnal variation. He also developed cough which was non productive and not associated with hemoptysis. There was no history of significant weight loss. On examination, the child had bilateral, multiple ,discrete, non tender cervical lymph nodes varying in size from 0.5 to 1.2 cm. Patient was kept on intravenous fluids, antipyretics and antibiotics. Still, his condition kept on deteriorating from date of admission. Relevant investigations were as follows:

Peripheral blood film showed 10% atypical or activated lymphocytes and on flow cytometry they presented as lymphocytes predominantly T cells. Bone marrow aspiration and biopsy revealed atypical or activated lymphocytes (CD 3, CD 5 and CD 30 positive) and epithelioid cell granulomas. Lymph node aspiration was done and it showed ill formed epithelioid cell granulomas and atypical cells (CD 3, CD 5 and CD 30 positive) which was confirmed on lymph node biopsy. Immunohistochemistry panel was applied which revealed that the atypical cells were positive for CD 3, CD 5 and CD 30 while they were negative for CD 15, ALK and CD 68.

After all the investigations, immunohistochemistry and other relevant diagnostic tests, the final diagnosis was rendered as Non- Hodgkin lymphoma (anaplastic large cell type) with granulomatous reaction. Patient was given treatment but despite that he died 7 months after the initial diagnosis.

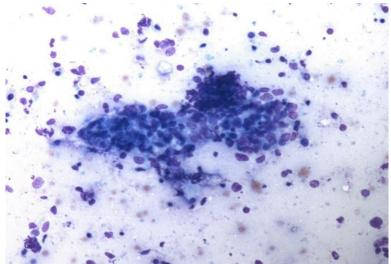

Fig-1: FNAC cervical lymph node showing ill formed granuloma and atypical cells in the Background

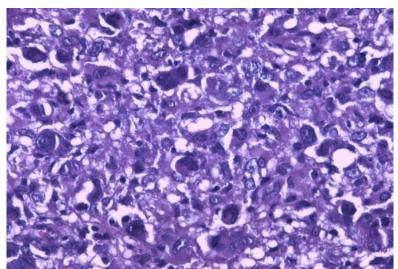

Fig-2: Large pleomorphic atypical cells with high N:C ratio, multinucleation and horse shoe shaped nuclei

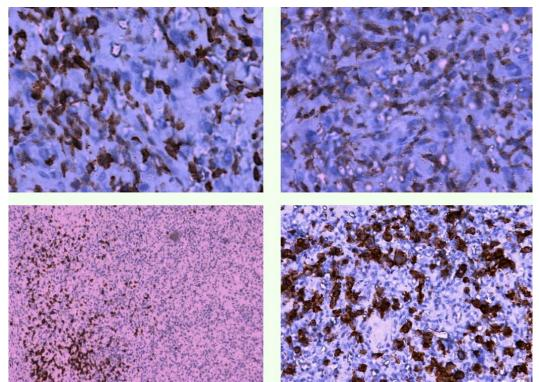

Fig-3: Clockwise from above left corner: CD 3 and CD 5 positive in atypical cells; CD 20 positive in residual cells; CD 30 positive in tumor cells.

## DISCUSSION

Ana plastic large cell lymphoma is most common in children and young adults but has a bimodal distribution and can occur age in older adults.[4]Anaplastic large cell lymphoma represents approximately 10% to15% of pediatric/adolescent non-Hodgkin lymphomas, as compared to 2% of adult non-Hodgkin lymphomas and 30% to 40% of pediatric large cell lymphomas. The median age at diagnosis for pediatric patients is approximately10.2 to 11.0 years, 26-28 and ALCL rarely occurs in infants. [5] Approximately 60% to 70% of patients have advanced stage III/IV disease due to peripheral and abdominal lymphadenopathy. Mediastinal adenopathy is present in approximately 5% to 40% of patients. Extra nodal disease is frequent with skin, bone, and soft tissue being the most common sites. [6]

ALCL, named after its morphologic variant first recognized by Stein et al, [7] includes a variety of histologic appearances that have in common the presence of a variable proportion of hallmark anaplastic large tumor cells and the expression of CD30 (Ki-1) and ALK.ALK expression aids in the differential diagnosis with other types of lymphoma and inflammatory lesions and permits recognition of tumors with an unusual phenotype as a part of this same category of disorders. It's prognosis depends on the ALK marker positivity. Cases with ALK translocation positive have a more favorable prognosis and survival rate. Immuno phenotyping and cytogenetic characterization largely eliminates much of the confusion for us and helps to make a final diagnosis.

ALCL is characterized by sheets of largelymphoid cells with large, somewhat eccentric, chromatin-poor horseshoe-shaped nuclei containing multiple nucleoli[2]. Cells with these cytologic features have been called hallmark cells because they are encountered in all ALCL variants, including the small cell and lymphohistiocytic variants. Multinucleated large cells (often wreathlike) are frequently present and can have larger, more eosinophilic nuclei, thus resembling Reed-Sternberg cells. The cytoplasm is abundant and often has denser focal staining in the perinuclear, Golgi region of the cytoplasm[1]. Diagnosis of ALK+ ALCL of the common type has become straightforward owing to the widespread availability of reliable anti-ALK antibodies.

ALCL has been clinically subdivided into a primary form (de novo) and a secondary form (anaplastic transformation from another lymphoma). Among the primary ALCLs, systemic and cutaneous categories have been recognized both in immunocompetent patients and in HIV-positive patients (rarely). Primary systemic ALCL is the most frequent sub form, accounting for 2% to 8% of non-Hodgkin lymphomas in adults [8] and approximately 20%-30% of large cell lymphomas in children[9].

Our patient was a young child who presented with lymphadenopathy. Numerous investigations were performed and he was finally diagnosed with ALK negative ALCL. This usually is a rare occurrence in children and has a very bad prognosis.

Sarcoid-like granulomas may occur in association with Hodgkin's disease and Non-Hodgkin's Lymphoma [10]. The granulomas may be concomitant and so extensive that they may obscure the malignant process. In addition, a sarcoidosis-lymphoma syndrome has been described in which there appears to be a relationship between sarcoidosis and the development of a lymphoproliferative disorder[11]. However, this patient had no diagnostic clinical evidence of sarcoidosis. But granuloma formation was found in the FNAC of lymph node. The relationship between the exuberant epithelioid granulomas and the underlying neoplastic lymphoid proliferation is not clear [10]. Regardless of whether it represents a distinct clinic pathological entity, recognition of this remarkable association has important practical implications since the lesions may be erroneously interpreted by the pathologist.

ALCL is a less frequently occurring type of NHL which is a diagnostic challenge for clinicians and pathologists. Granulomatous reaction is also a rare occurrence in this tumor but if florid can obscure the entire malignant picture and it is mostly due to aberrant cytokine production. Although the first description of ALCL and it' sub forms was done about 15 years ago, there are still a lot of unanswered questions about the disease and it's presentation. The answers to those will definitely go a long way in improving diagnosis and therapeutic out comes for patients.

## REFERENCE

- Marsha KC, Russell HA, Edward MA. Ana plastic large cell lymphoma 25 years of discovery. Arch Pathol Lab Med—Vol 135;2011.19-43
- Stein H, Foss HD, Dürkop H, Marafioti T, Delsol G, Pulford K, Pileri S, Falini B. CD30+ anaplastic large cell lymphoma: a review of its histopathologic, genetic, and clinical features. Blood. 2000 Dec 1;96(12):3681-95.
- 3. Basu D, Bundele M. Angioimmunoblastic T-cell lymphoma obscured by concomitant florid epithelioid cell granulomatous reaction: A case report. Indian J Pathol Microbial 2005;48:500-2.
- 4. Gascoyne RD, Aoun P, Wu D, et al. Prognostic significance of anaplastic lymphoma kinase (ALK) protein expression in adults with anaplastic large cell lymphoma. Blood. 1999;93(11):3913–3921.
- Kinney MC, Collins RD, Greer JP, Whitlock JA, Sioutos N, Kadin ME. A small-cell-predominant variant of primary Ki-1 (CD30)+ T-cell lymphoma. Am J Surg Pathol. 1993;17(9):859–868.
- Savage KJ, Harris NL, Vose JM, Ullrich F, Jaffe ES, Connors JM, Rimsza L, Pileri SA, Chhanabhai M, Gascoyne RD, Armitage JO. ALK– anaplastic large-cell lymphoma is clinically and immunophenotypically different from both ALK+ ALCL and peripheral T-cell lymphoma, not

otherwise specified: report from the International Peripheral T-Cell Lymphoma Project. Blood. 2008 Jun 15;111(12):5496-504.

- Stein H, Mason DY, Gerdes J, et al. The expression of Hodgkin's disease associated Ki-1 antigen in reactive and neoplastic lymphoid tissues: evidence that Sternberg-Reed cells and histiocytic malignancies are derived from activated lymphoid cells. *Blood.* 1985;66:848-858.
- The Non-Hodgkin's Lymphoma Classification Project. A clinical evaluation of the InternationalLymphoma Study Group classification of non-Hodgkin's lymphoma. Blood. 1997;89:3909.
- Mora J, Filippa DA, Thaler HAT, Polyak T, Cranor ML, Wollner N. Large cell non Hodgkin lymphoma of childhood: analysis of 78 consecutive patients enrolled in 2 consecutive protocols at the Memorial Sloan-Kettering Cancer Center. Cancer. 2000;88:186.
- Braylan RC, Long JC, Jaffe ES, Greco FA, Orr SL, Bernard CW. Malignant lymphoma obscured by concomitant extensive epithelioid granulomas: Report of three cases with similar clinic pathologic features. Cancer 1977;39:1146-55.
- 11. Dunphy CH, Panella MJ, Grosso LE. Low-grade B-cell lymphoma and concomitant extensive sarcoidlik granulomas: A case report and review of the literature. Arch Pathol Lab Med 2000; 124:152-6.