Scholars Journal of Medical Case Reports (SJMCR)

Abbreviated Key Title: Sch. J. Med. Case Rep.

©Scholars Academic and Scientific Publishers (SAS Publishers)

A United of Scholars Academic and Scientific Society, India

ISSN 2347-6559 (Online) ISSN 2347-9507 (Print)

A Rare Intra-Abdominal Rhabdomyosarcoma in a Child (Case Report and Review of Literature)

Driss Hanine*, Zakaria Aboulam, Meryam Ramzi, Rachid Oulahyane, Mounir Kisra

Visceral Pediatric Surgery Department «A» Children Hospital - Chu Ibn Sina Rabat, Morocco

*Corresponding author Driss Hanine

Article History

Received: 13.10.2018 Accepted: 23.10.2018 Published: 30.10.2018

DOI:

10.36347/sjmcr.2018.v06i10.030



Abstract: Rhabdomyosarcoma is the most common soft tissue sarcoma in infants and children. Commonly, it arises from the head and neck, genitor-urinary system, trunk and extremities. Rhabdomyosarcoma arising in the mesentery is extremely rare and only few cases were reported in the literature. This is a case report of a rhabdomyosarcoma of the mesentery in an 8-year-old girl.

Key words: Rhabdomyosarcoma, mesentery, child.

INTRODUCTION

Rhabdomyosarcoma originates from undifferentiated mesenchymal cells and can arise at any site in the body. The most common sites are the head and neck, genitourinary system, trunk and extremities [1, 2]. Rhabdomyosarcoma was also reported at other unusual sites including the duodenum, fallopian tubes, skin, extraheptic bile ducts, diaphragm and ampulla of Vater [1-9]. Primary rhabdomyosarcoma arising from the mesentery is extremely rare with only one case reported in the literature in a child [10]. We report a case of rhabdomyosarcoma of the mesentery in a 8 year-old girl.

MATERIALS & METHODES

Through our study, we report the case of an 8-year-old girl with no personal or familial pathological antecedents and who presented an abdominal mass in the left hypochondrium of recent onset (1 month) after a minor trauma revealing of a fall of its height during a game.

The rest of the clinical examination was perfectly normal. Ultrasound showed an abdominal mass in the left flank of major axis of 11cm whose etiology could not be determined.

A computed Tomodensitometry (Figure 1) was completed: an intra-peritoneal lesion process, intensely and heterogeneously enhanced after injection, delineating necrosis zones without calcification and including large vessels with left uretero-hydronephrosis.

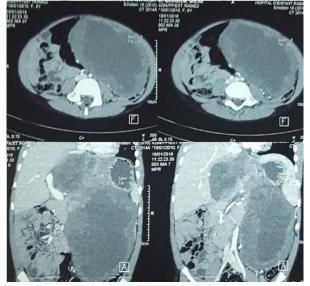

Fig-1: CT scan of the initial tumor before chemotherapy

Then an extension assessment made of standard chest radiograph initially and a thoraco-abdominopelvic computed tomography were performed and returned normal.

The alpha-foeto protein, beta-HCG and urinary catecholamine dosages also returned negative. The

medullogram and the osteomedullary biopsy are without particularities.

This motivated an echo-guided biopsy after discussing with pediatric oncologists and before the diagnostic doubt, which confirms the diagnosis of a rhabdomyosarcoma. After receiving chemotherapy adapted to this invasive tumor, there is a reduction of almost 40% of the tumor. (Figure 2)

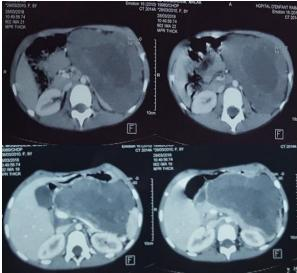

Fig-2: CT appearance of the tumor after net reduction under chemotherapy

After long discussions in a multidisciplinary staff, the decision was made to operate despite the fact that the tumor invades the large vessels in the scanner.

RESULTS

Surgical exploration, conducted by transverse left supraumbilical approach, having objectified an enormous lobulated and hard retro-peritoneal mass, infiltrating and sticking to the IVC, the VP and the celiac trunk, the liver, the duodenum and the transverse colon, the stomach (Figure 3).

Cannot resect the bulk mass, we first perform a resection of 70% of the mass initially after dissection and after section ligation of the various vascular connections between the mass and the large vessels that fed it; before starting the resection of the remainder of the mass to be oncological. Postoperative CT showed no tumor residue. Anatomo-pathological study confirmed the diagnosis of abdominal rhabdomyosarcoma (retroperitoneal).

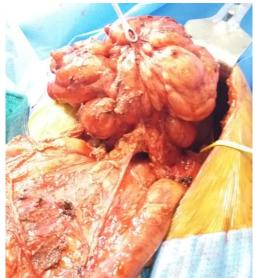

Fig-3: Intraoperative appearance of a retroperitoneal lobulated mass

DISCUSSION

Rhabdomyosarcoma is a common tumor in infants and children with a reported annual incidence of 4.5 cases per 1 million children younger than 14 years of age [11]. It represents approximately 3.5% of all malignancies in children aged 0 to 14 years [12]. Rhabdomyosarcoma commonly arise in four major sites which include the head and neck (35 to 40%), genitourinary tract (20%), extremities (15 to 20%) and the trunk (10 to 15%). It has also been reported to arise from and metastasize to nearly all body organs, but intraperitoneal rhabdomyosarcoma usually results from secondary involvement during the course of the disease. In a series of 55 children with rhabdomyosarcomas, the incidence of intraperitoneal involvement was reported as high as 11% over the course of the disease [13]. Cecchetto et al. [14] on the other hand, in a large series of 161 patients with nonmetastatic abdominal rhabdomyosarcomas, reported 32 intraperitoneal, 42 retroperitoneal, 75 pelvic and 12 not otherwise specified.

The exact site of origin of the intraperitoneal rhabdomyosarcoma was not however specified. Rhabdomyosarcomas at these sites is considered part the as of intracavitory rhabdomyosarcoma (intraabdominal and intrathoracic rhabdomyosarcoma). Primary rhabdomyosarcoma arising in the mesentery is extremely rare. Only three cases of primary rhabdomyosarcoma of the mesentery were reported before. Agarwal et al. [10] reported the only child with a primary embryonal (botryoid) rhabdomyosarcoma of the mesentery. Petit et al. [15] on reported primary alveolar other hand rhabdomyosarcoma of the mesentery occurring in a 68 year-old male. Seenu et al. [16] reported an alveolar rhabdomyosarcoma of the omentum in a 45 year-old male who presented with pyrexia. Kaplan et al. [17] reported an intra-abdominal embryonal rhabdomyosarcoma in a 57 year-old women but surgical exploration failed to specify the exact site of origin of the tumor. Our patient is one of the rarest cases of primary rhabdomyosarcoma of the mesentery to be reported in a child. There are four main histological types of rhabdomyosarcomas. These include embryonal, alveolar, pleomorphic and undifferentiated or anaplastic [1]. The botryoid is considered a subtype of embryonal rhabdomyosarcoma arising in mucosal lined body cavities such as the vagina, the urinary bladder, nasopharynx and extrahepatic bile ducts [1, 5, 6, 18, 19, 20]. In our patient as well as that reported by Agarwal et al. [10], the histology of the rhabdomyosarcoma was of botryoid type. This is unusual as these tumors are known to arise in mucosal lined body cavities, but on rare occasions they arise from unusual sites such as the conjunctiva and middle ear [1, 21, 22]. An interesting feature in our patient was the presence of four small satellite tumors in the mesentery. All showed the same histological features as the primary tumor. It is however, difficult to be certain whether these represent

secondary seedings from the original tumor or they are actually multifocal tumors all arising from the mesentery. One point in favour of the multifocal origin is the absence of metastatic disease at any other sites including adjacent lymph nodes. Complete surgical excision of mesenteric rhabdomyosarcoma is the treatment of choice. This will obviate the need for local radiotherapy. In our patient, we have achieved complete excision. Regional lymph node sampling is also required.

CONCLUSION

In conclusion, rhabdomyosarcoma is one of the common tumors seen in infants and children. Rhabdomyosarcoma arising from the mesentery on the other hand is rare and should be included in the differential diagnosis of malignant primary intraperitoneal neoplasms in infants and children.

Their severity is due to an often late diagnosis due to the complacency of the space in which they develop. A complete imaging assessment including ultrasound, CT and often MRI is necessary preoperatively to determine the relationship with the various organs. The preoperative biopsy puncture is to be discussed in CPR.

The definitive diagnosis is based on surgery, which is also the most effective treatment and can be extended to neighboring organs.

Surgical treatment may be associated in case of advanced tumor with radiotherapy and chemotherapy. The high frequency of recurrence requires surveillance over several years.

Conflict d'interet

Les auteurs déclarent ne pas avoir de conflit d'intérêt et ont tous contribué à la rédaction de ce travail.

REFERE NCES

- 1. Parham DM, Ellison DA. Rhabdomyosarcomas in adults and children: an update. Archives of pathology & laboratory medicine. 2006 Oct;130(10):1454-65.
- Ruymann FB. Rhabdomyosarcoma in children and adolescents: a review. Hematology/oncology clinics of North America. 1987 Dec 31;1(4):621-54
- 3. Midorikawa Y, Kubota K, Mori M, Koyama H, Aihara N, Makuuchi M, Kajiura N. Rhabdomyosarcoma of the diaphragm: report of an adult case. Japanese journal of clinical oncology. 1998 Mar 1;28(3):222-6.
- Federici S, Casolari E, Rossi F, Ceccarelli PL, Zanetti G, Mancini A. Rhabdomyosarcoma of the diaphragm in a 4-year-old girl. Zeitschrift für Kinderchirurgie. 1986 Oct;41(05):303-5.

- Sassi SH, Charfi L, Abbes I, Mrad K, Dhouib R, Hamida NB, Oubiche F, Barsaoui S, Romdhane KB. Cholestasis caused by a choledochal botryoid rhabdomyosarcoma in a 22-month-old boy. InAnnales de pathologie 2008 Feb (Vol. 28, No. 1, pp. 45-48).
- Zampieri N, Camoglio F, Corroppolo M, Cecchetto M, Ornis S, Ottolenghi A. Botryoid rhabdomyosarcoma of the biliary tract in children: a unique case report. European journal of cancer care. 2006 Dec;15(5):463-6.
- 7. Caty MG, Oldham KT, Prochownik EV. Embryonal rhabdomyosarcoma of the ampulla of Vater with long-term survival following pancreaticoduodenectomy. Journal of pediatric surgery. 1990 Dec 1;25(12):1256-8.
- 8. Khairy-Shamel ST, Shatriah I, Adil H, Zunaina E, Bakiah S, Rohaizan Y, Hasnan J. Orbital rhabdomyosarcoma in an HIV positive child. Orbit. 2008 Jan 1;27(5):388-90.
- 9. Chang Y, Dehner LP, Egbert B. Primary cutaneous rhabdomyosarcoma. The American journal of surgical pathology. 1990 Oct;14(10):977-82.
- 10. Agarwal K, Kulshrestha R, Pahuja S, Chadha R. Botryoid rhabdomyosarcoma of mesentery--a case report. Indian journal of pathology & microbiology. 2003 Jul;46(3):457.
- Ries LA, Harkins D, Krapcho M, Mariotto A, Miller BA, Feuer EJ, Clegg LX, Eisner MP, Horner MJ, Howlader N, Hayat M. SEER cancer statistics review, 1975-2003.
- 12. Cohen MD. Imaging of children with cancer. Mosby Elsevier Health Science; 1992.
- Chung CJ, Fordham L, Little S, Rayder S, Nimkin K, Kleinman PK, Watson C. Intraperitoneal rhabdomyosarcoma in children: incidence and imaging characteristics on CT. AJR. American journal of roentgenology. 1998 May;170(5):1385-7.
- 14. Cecchetto G, Bisogno G, Treuner J, Ferrari A, Mattke A, Casanova M, Dall'Igna P, Zanetti I, Volpato S, Siracusa F, Scarzello G. Role of surgery for nonmetastatic abdominal rhabdomyosarcomas: a report from the Italian and German Soft Tissue Cooperative Groups Studies. Cancer: Interdisciplinary International Journal of the 2003 American Cancer Society. Apr 15;97(8):1974-80.

- 15. Petit ML, Leteurtre E, Truant S, Herjean M, Triboulet JP, Lecomte-Houcke M. Alveolar rhabdomyosarcoma: apropos of a rare location. InAnnales de pathologie 2001 Feb (Vol. 21, No. 1, pp. 51-54).
- Seenu V, Misra MC, Parshad R, Prakash MB. Omental rhabdomyosarcoma presenting with pyrexia. Indian journal of gastroenterology: official journal of the Indian Society of Gastroenterology. 1995 Jan;14(1):27-8.
- 17. Kaplan AM, Creager AJ, Livasy CA, Dent GA, Boggess JF. Intra-abdominal embryonal rhabdomyosarcoma in an adult. Gynecologic oncology. 1999 Aug 1;74(2):282-5.
- 18. Arndt CA, Donaldson SS, Anderson JR, Andrassy RJ, Laurie F, Link MP, Raney RB, Maurer HM, Crist WM, Soft Tissue Sarcoma Committee of the Children's Oncology Group representing the Children's Oncology Group. What constitutes optimal therapy for patients with rhabdomyosarcoma of the female genital tract?. Cancer. 2001 Jun 15;91(12):2454-68.
- 19. Arndt C, Rodeberg D, Breitfeld PP, Raney RB, Ullrich F, Donaldson S. Does bladder preservation (as a surgical principle) lead to retaining bladder function in bladder/prostate rhabdomyosarcoma? Results from Intergroup Rhabdomyosarcoma Study IV. The Journal of urology. 2004 Jun 1;171(6):2396-403.
- 20. Spunt SL, Lobe TE, Pappo AS, Parham DM, Wharam Jr MD, Arndt C, Anderson JR, Crist WM, Paidas C, Wiener E, Andrassy RJ. Aggressive surgery is unwarranted for biliary tract rhabdomyosarcoma. Journal of pediatric surgery. 2000 Feb 1;35(2):309-16.
- 21. Hawkins DS, Anderson JR, Paidas CN, Wharam MD, Qualman SJ, Pappo AS, Scott Baker K, Crist WM, Intergroup Rhabdomyosarcoma Study Group of the Children's Oncology Group. Improved outcome for patients with middle ear rhabdomyosarcoma: a children's oncology group study. Journal of clinical oncology. 2001 Jun 15;19(12):3073-9.
- 22. Polito E, Pichierri P, Loffredo A, Lasorella G. A case of primary botryoid conjunctival rhabdomyosarcoma. Graefe's Archive for Clinical and Experimental Ophthalmology. 2006 Apr 1;244(4):517-9.